

# Blood Vessel Anatomy



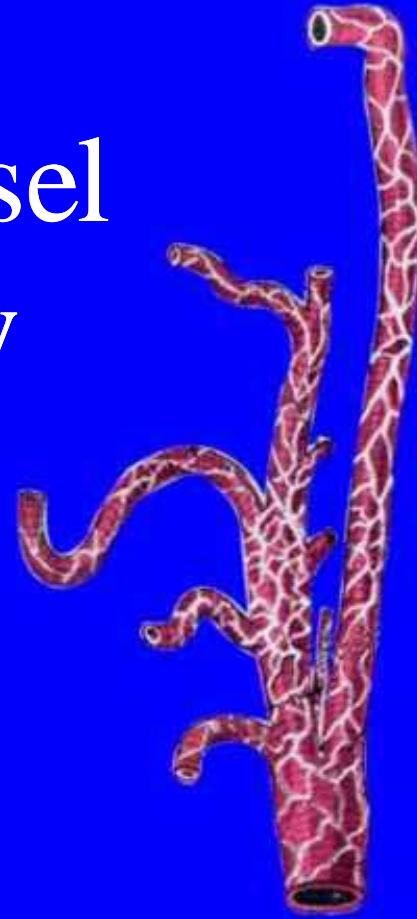

Menu



# Common Carotid Artery



Menu



# External Carotid Artery



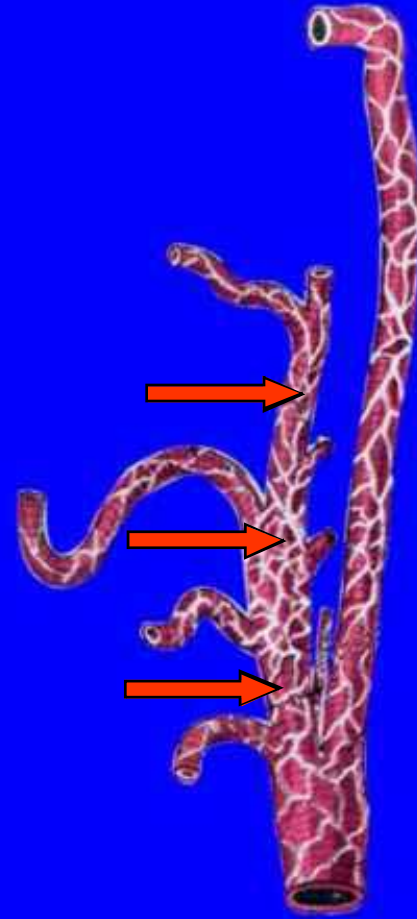

Menu



# Internal Carotid Artery



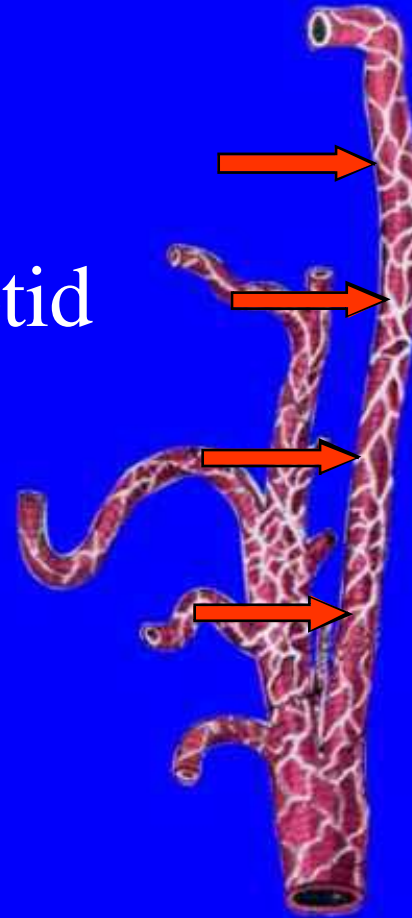

Menu



# Sub- mandibular Gland



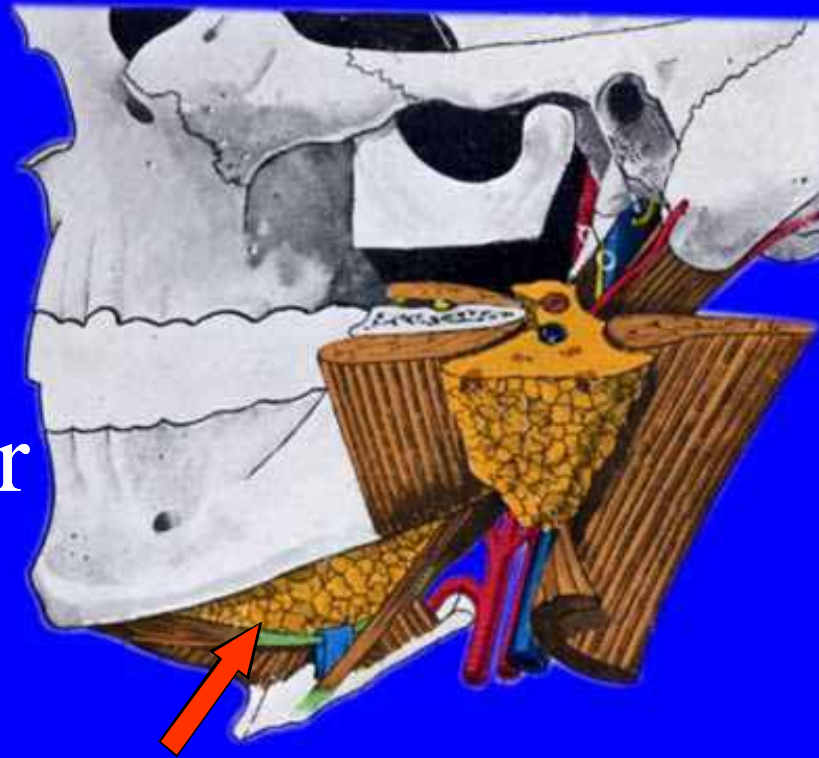

Menu



# Hyoid Bone



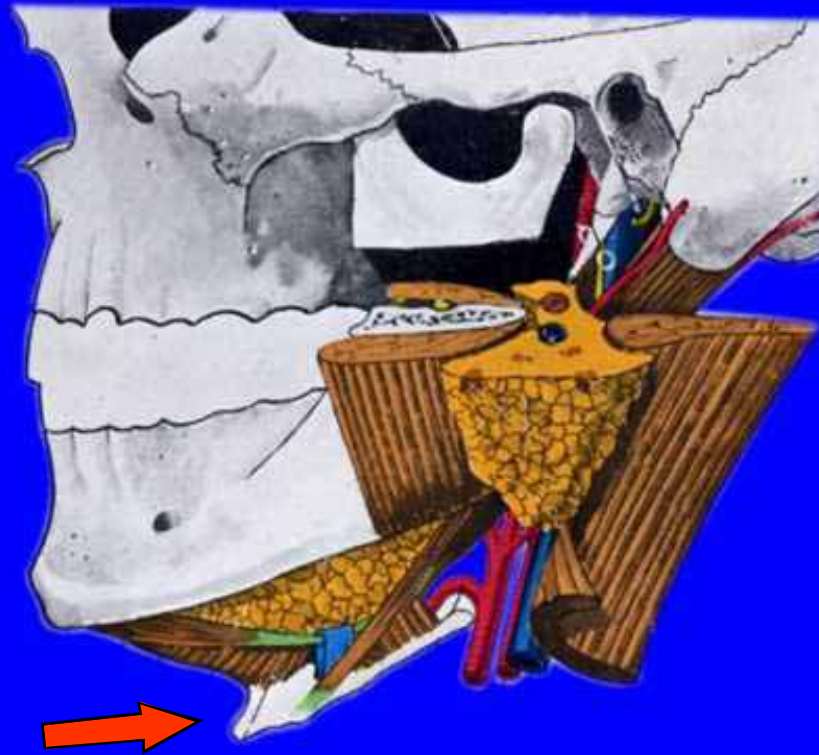

Menu



# Masseter Muscle



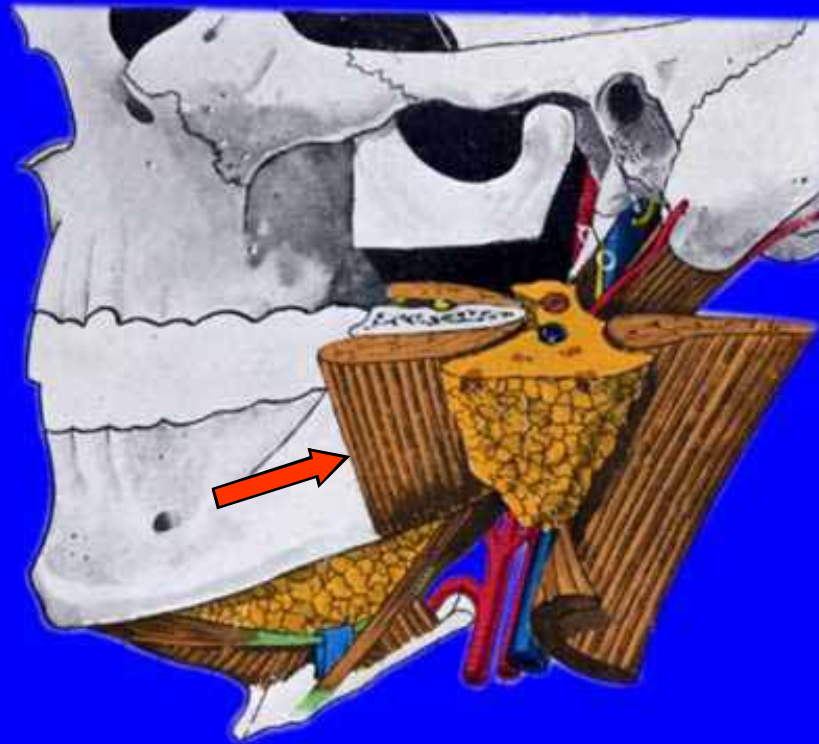

Menu



# Parotid Gland



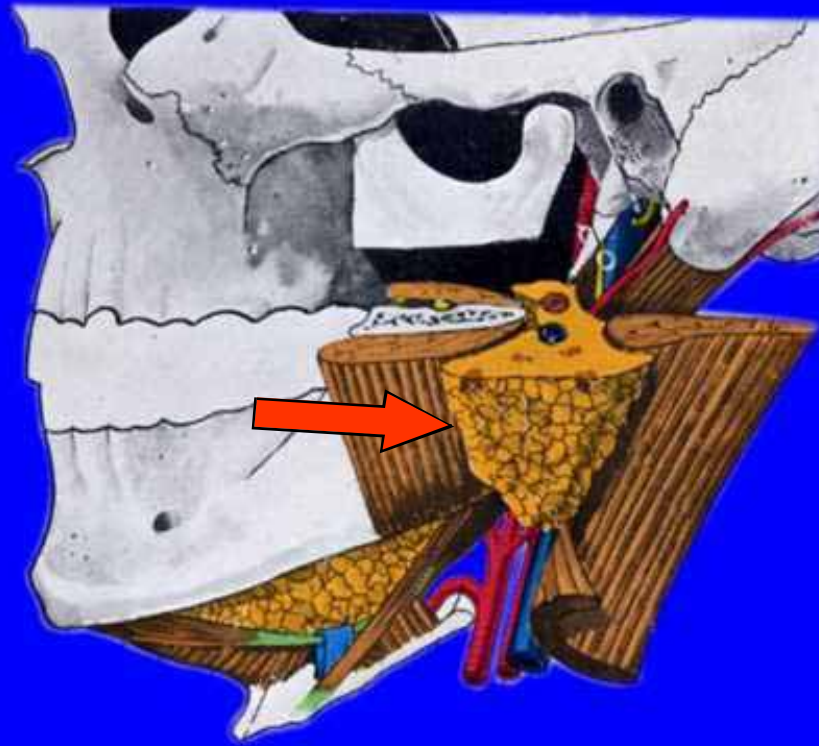

Menu



# Sterno- mastoid Muscle



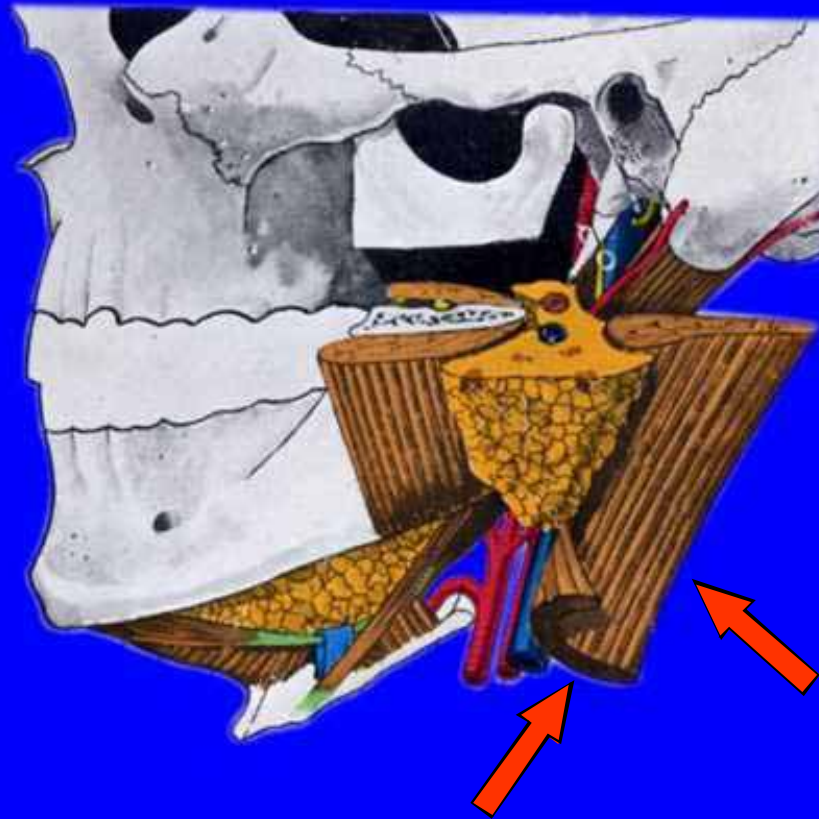

Menu



# External Carotid Artery



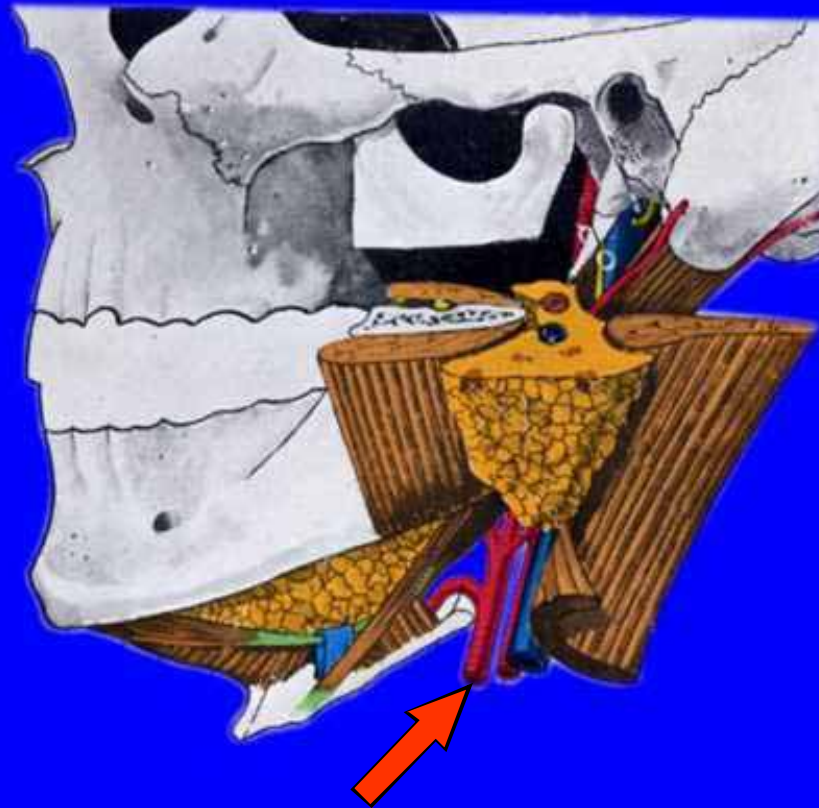

Menu



# External Carotid Artery



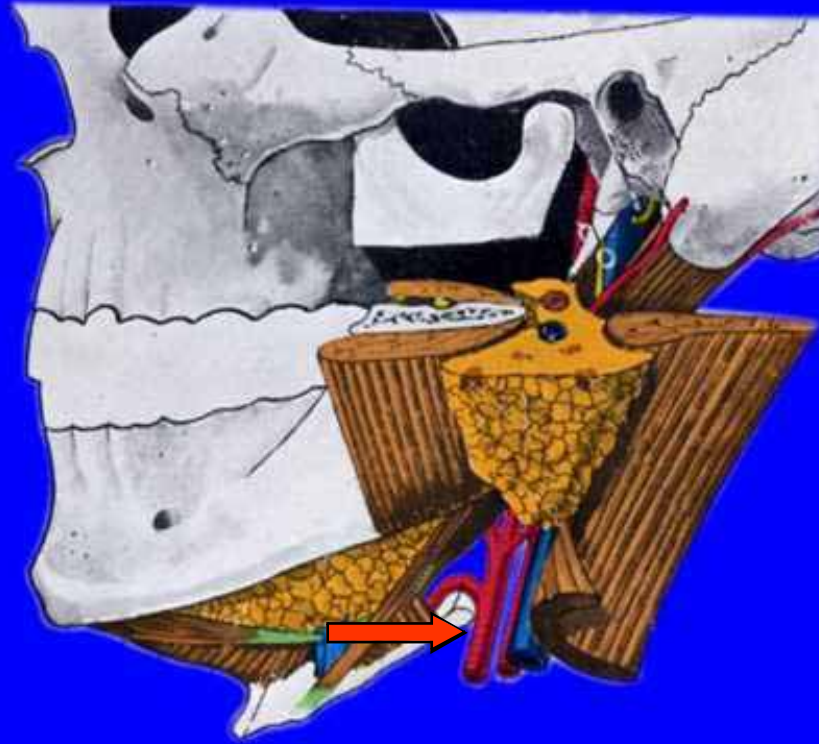

Menu



# External Carotid Artery



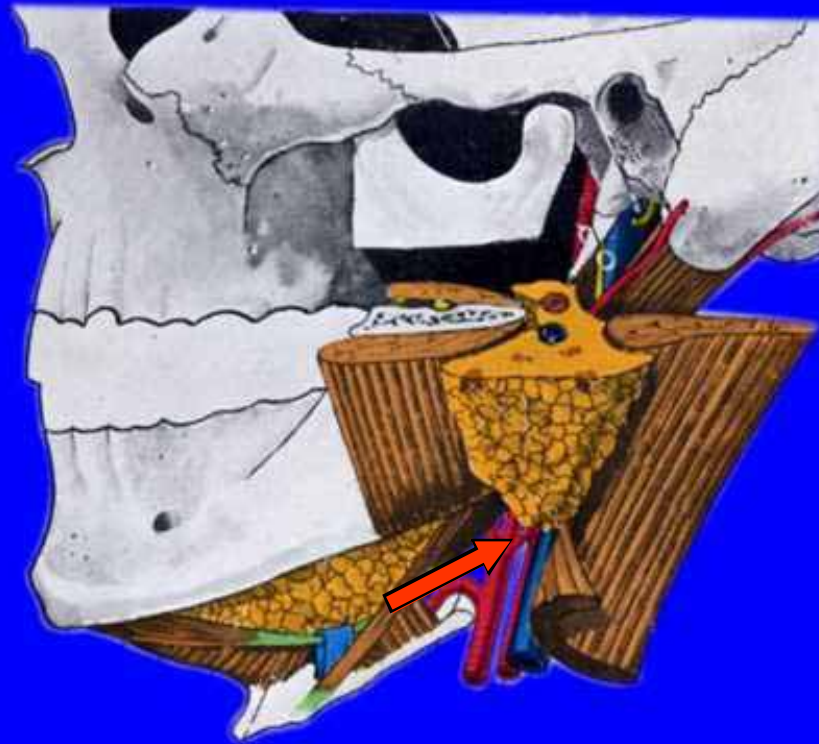

Menu



# External Carotid Artery



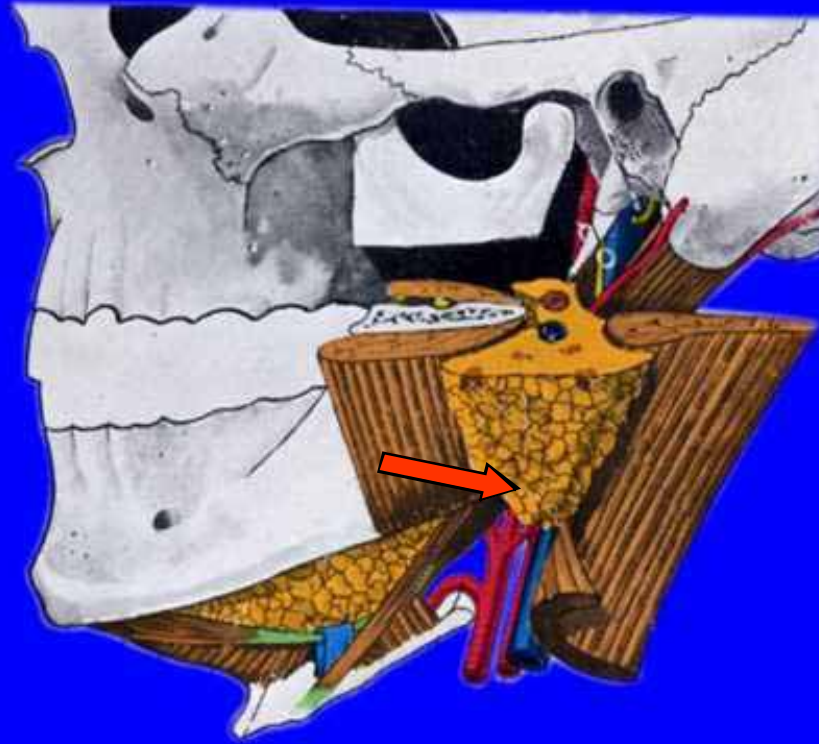

Menu



# External Carotid Artery



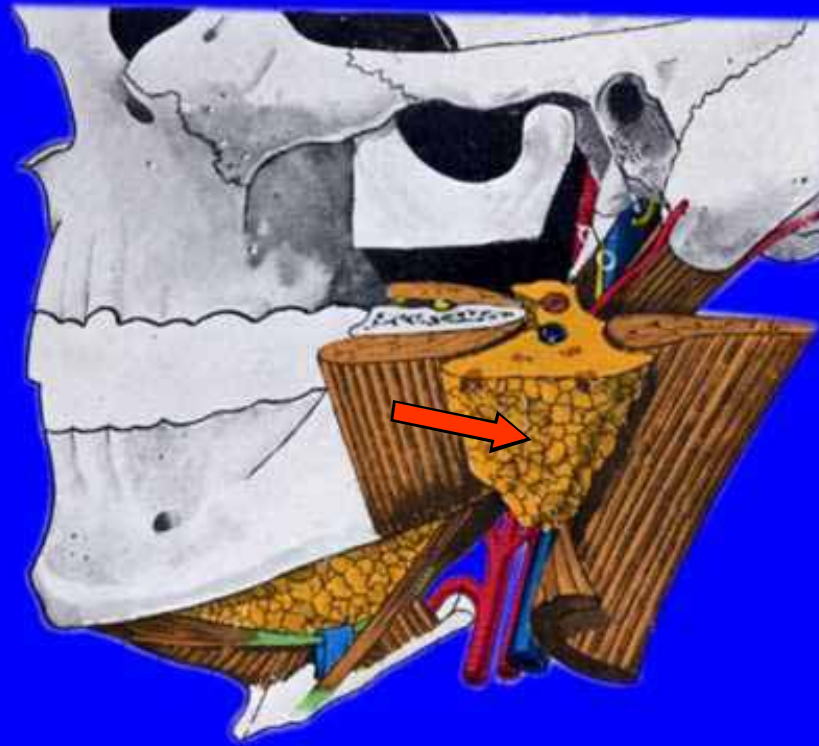

Menu



# External Carotid Artery



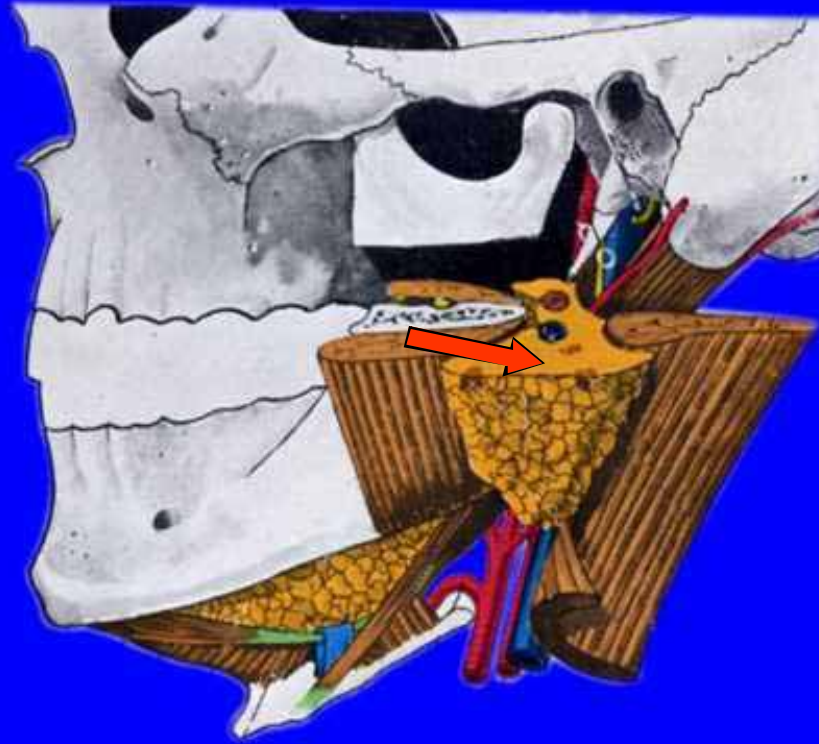

Menu



# External Carotid Artery



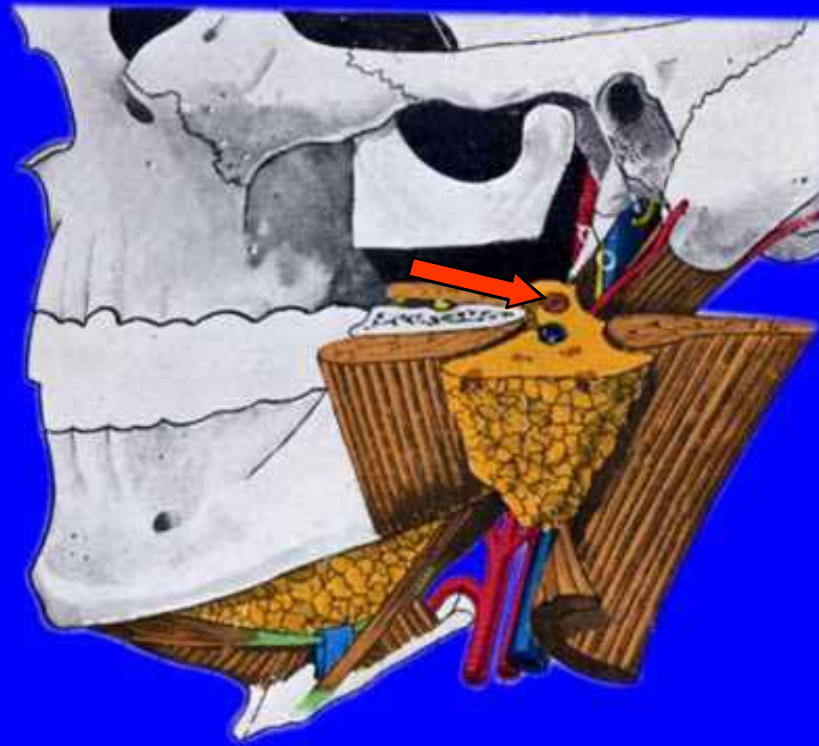

Menu



# Internal Carotid Artery



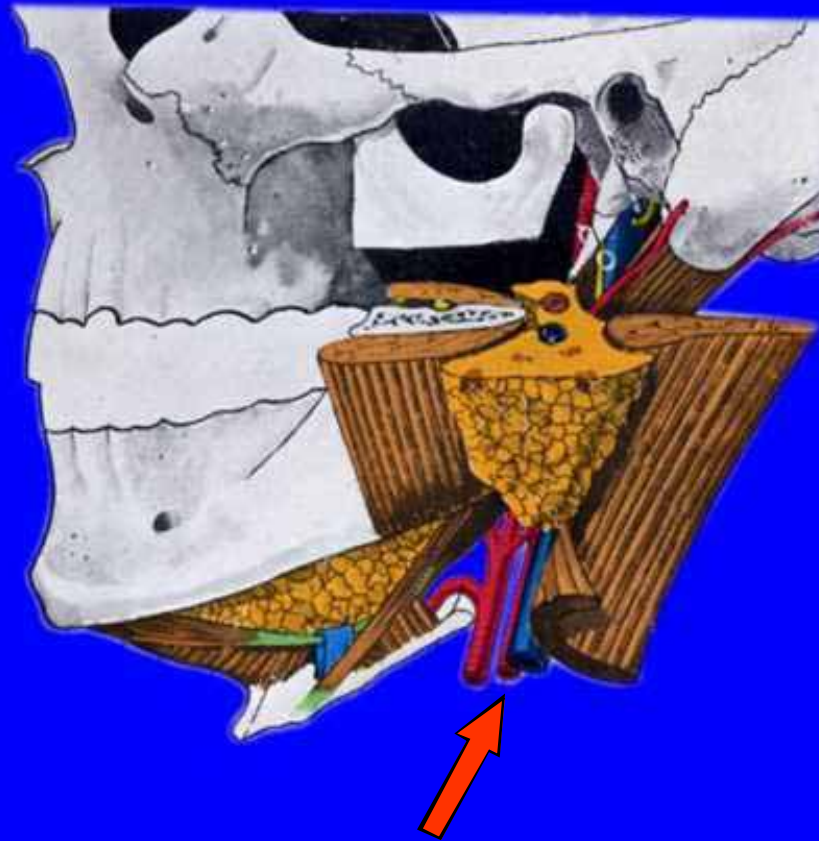

Menu



# Internal Carotid Artery



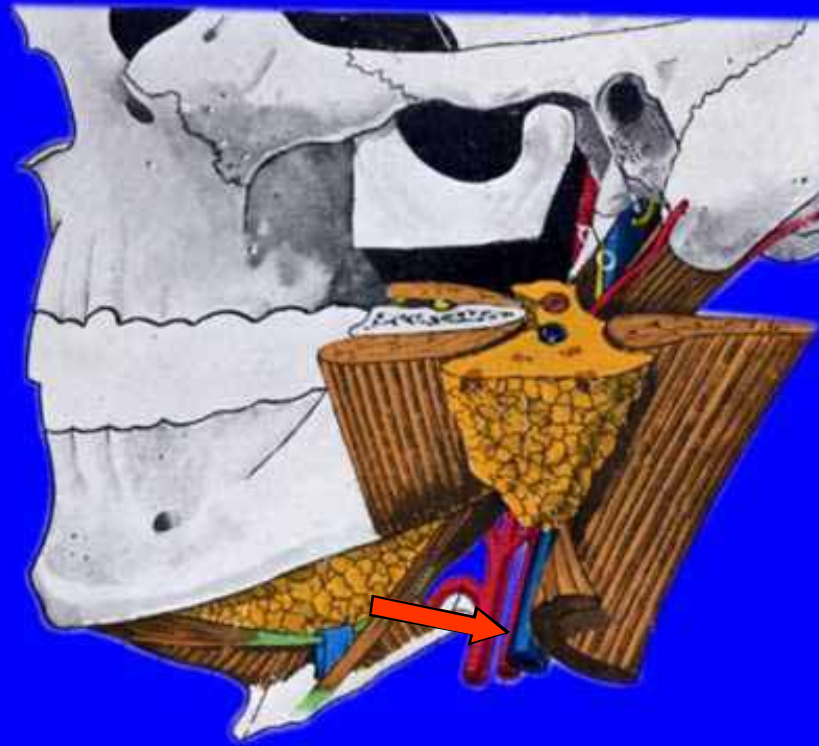

Menu



# Internal Carotid Artery



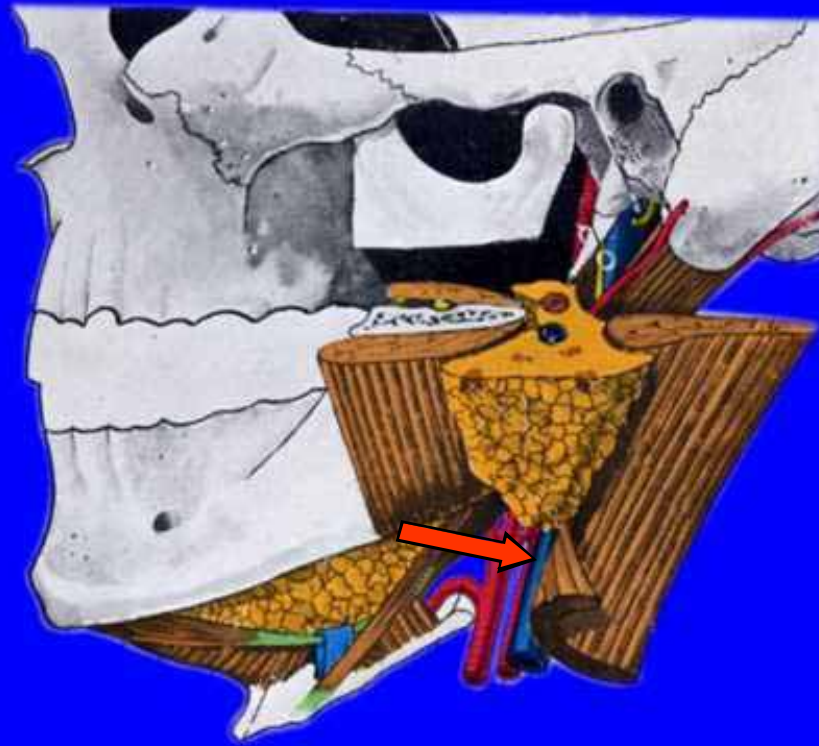

Menu



# Internal Carotid Artery



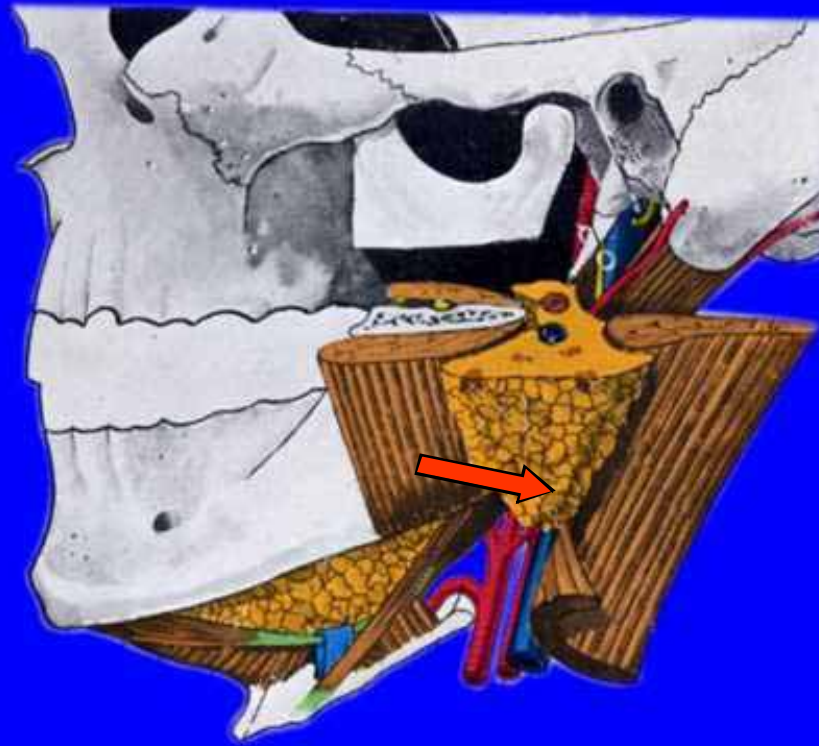

Menu



# Internal Carotid Artery



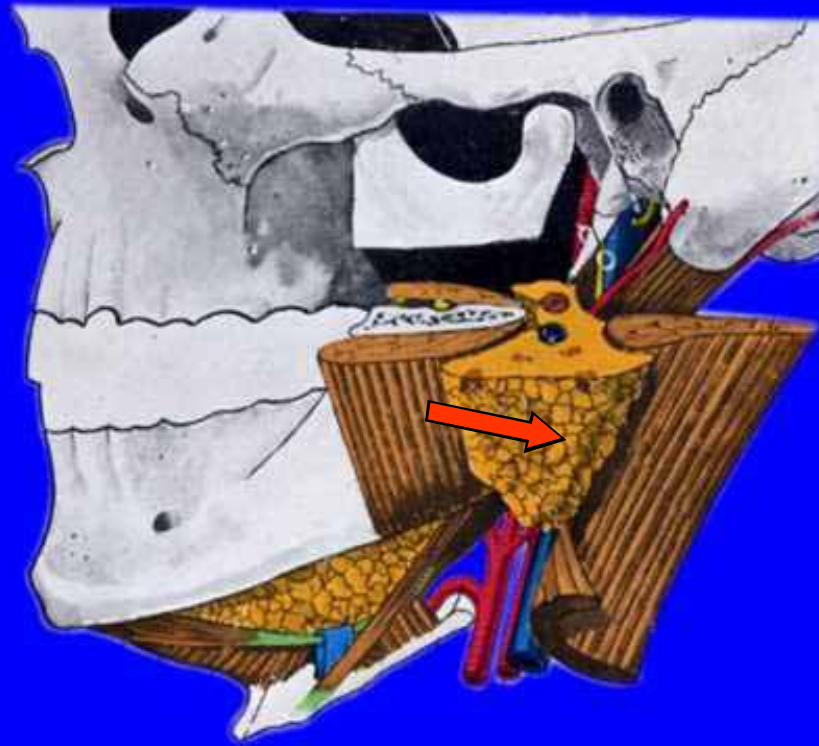

Menu



# Internal Carotid Artery



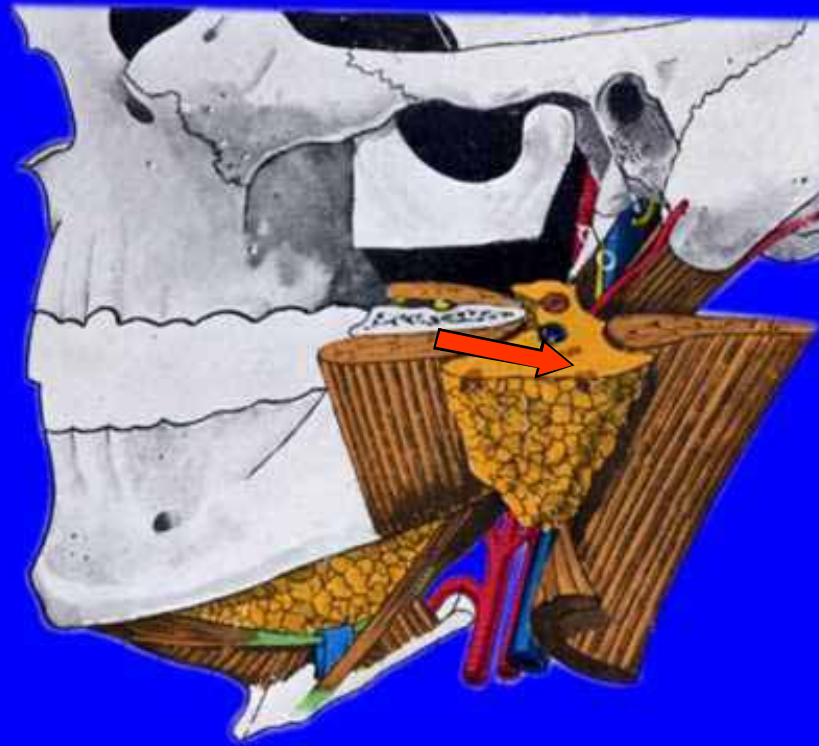

Menu



# Internal Carotid Artery



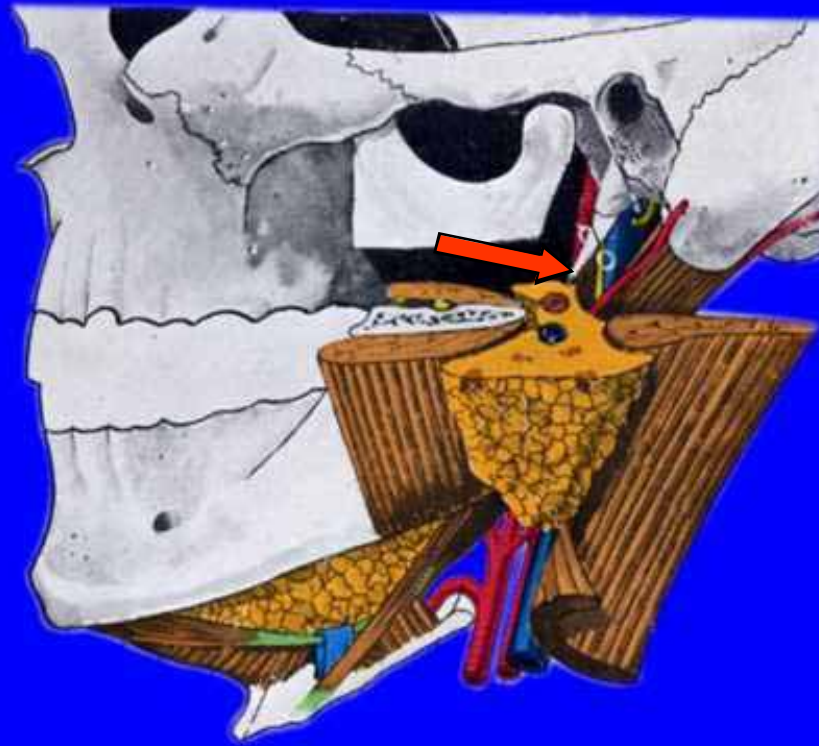

Menu



# Internal Carotid Artery



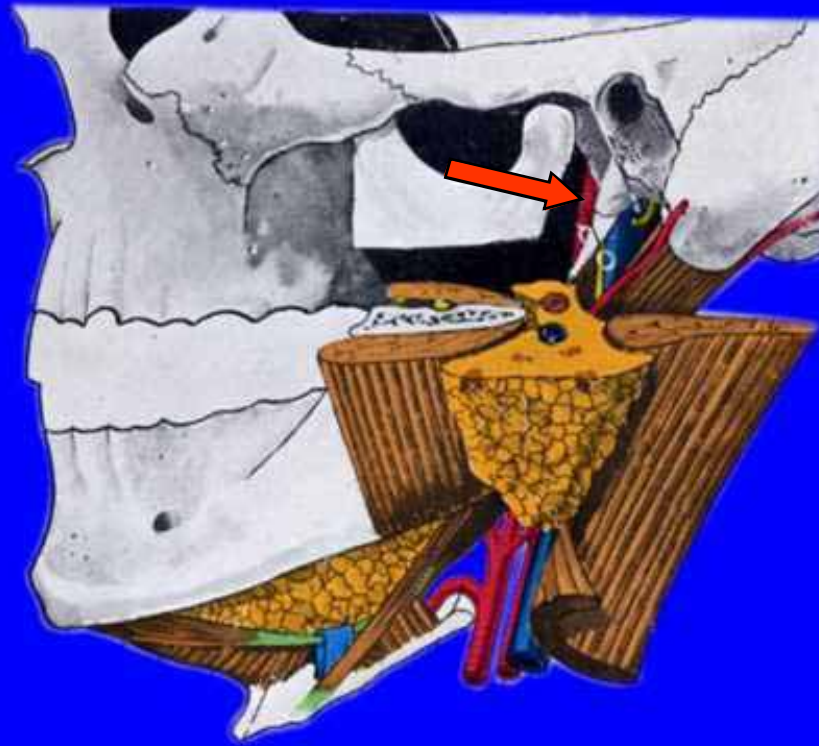

Menu



# Jugular Vein



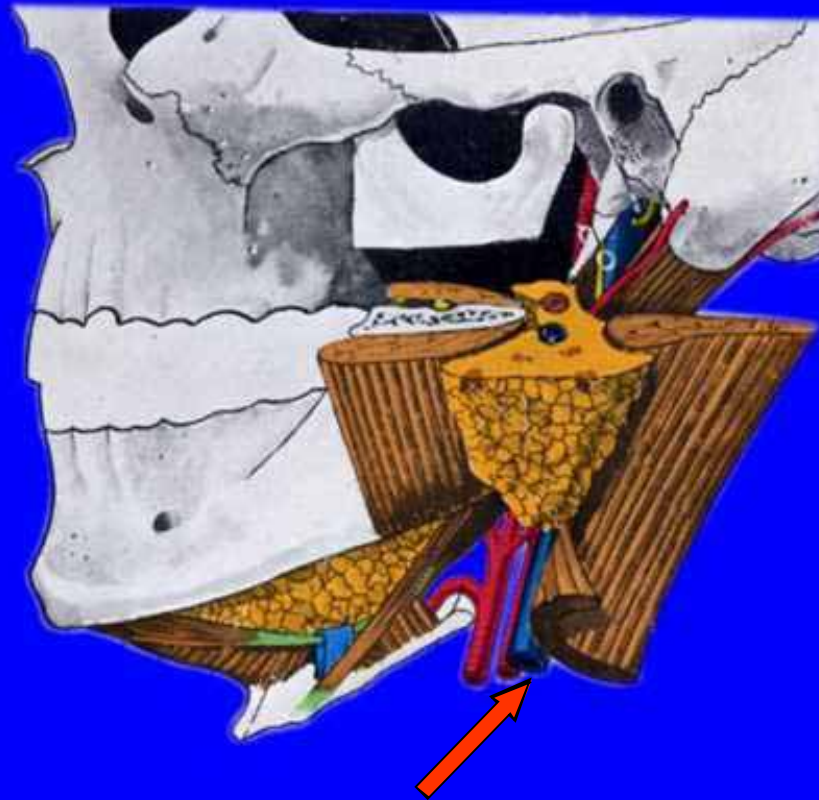

Menu



# Common Carotid Artery



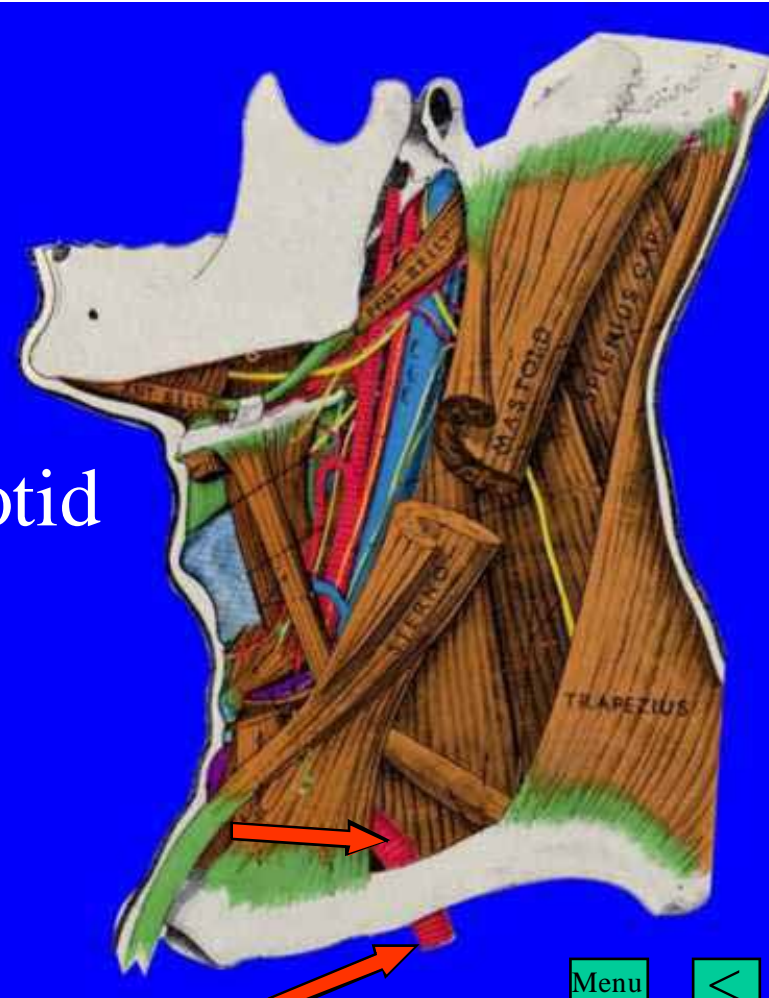

# Common Carotid Artery



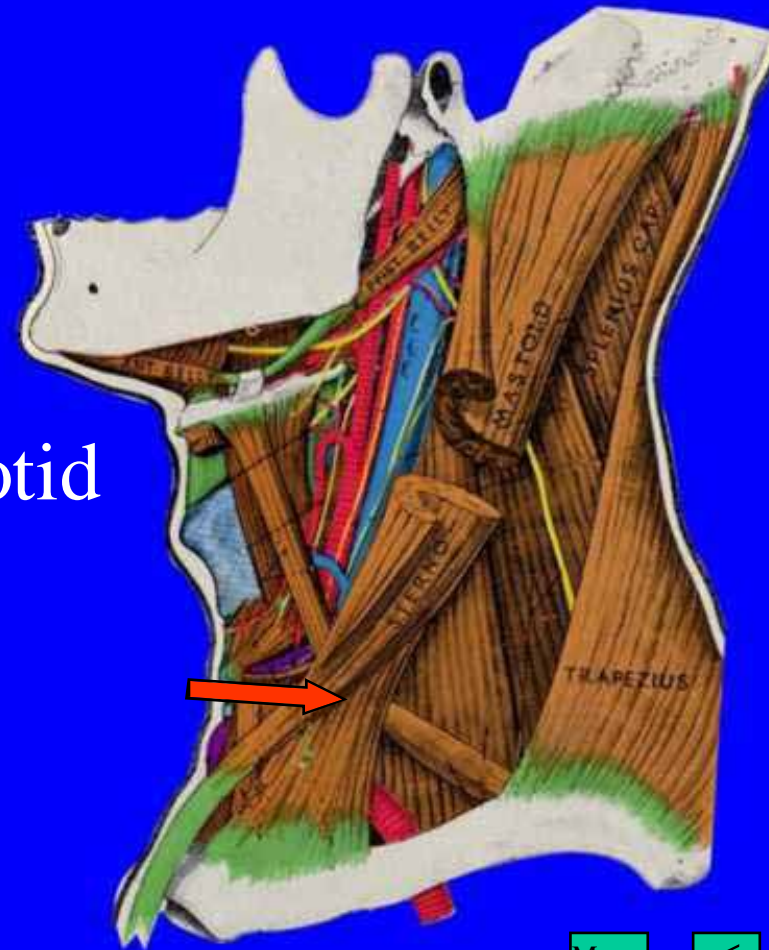

Menu



# Common Carotid Artery



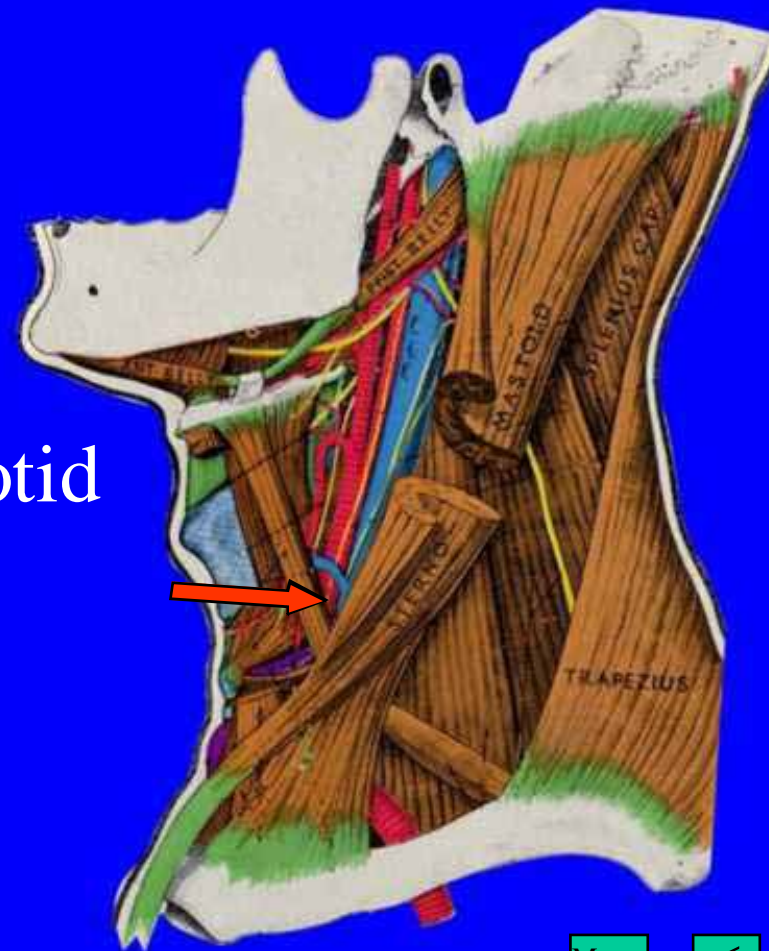

Menu



# Common Carotid Artery



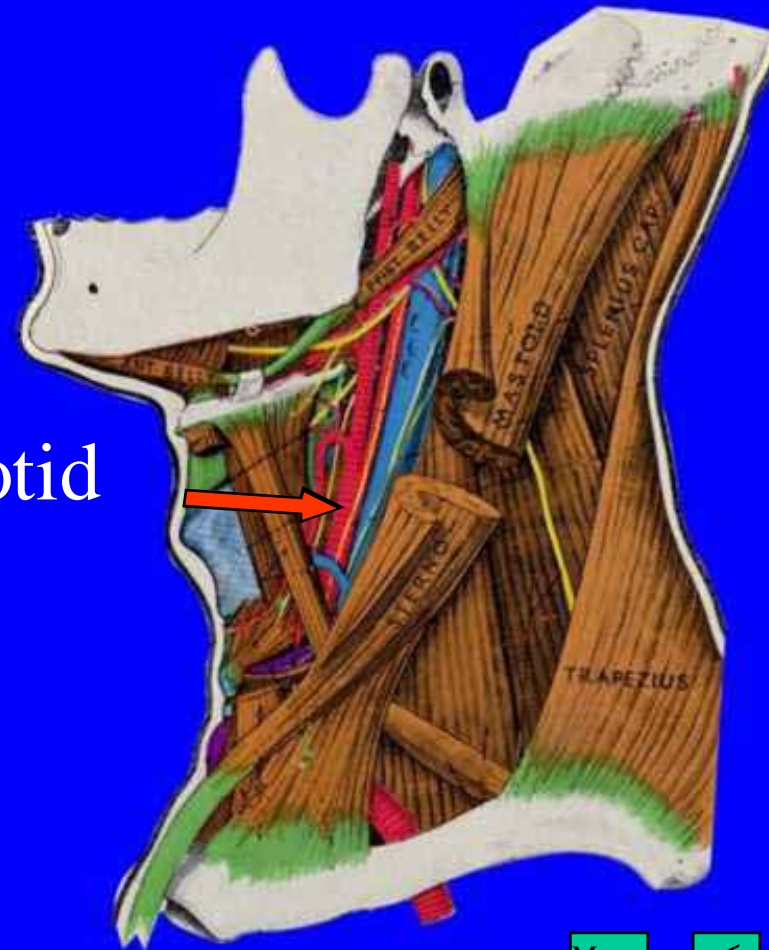

Menu



# Common Carotid Artery



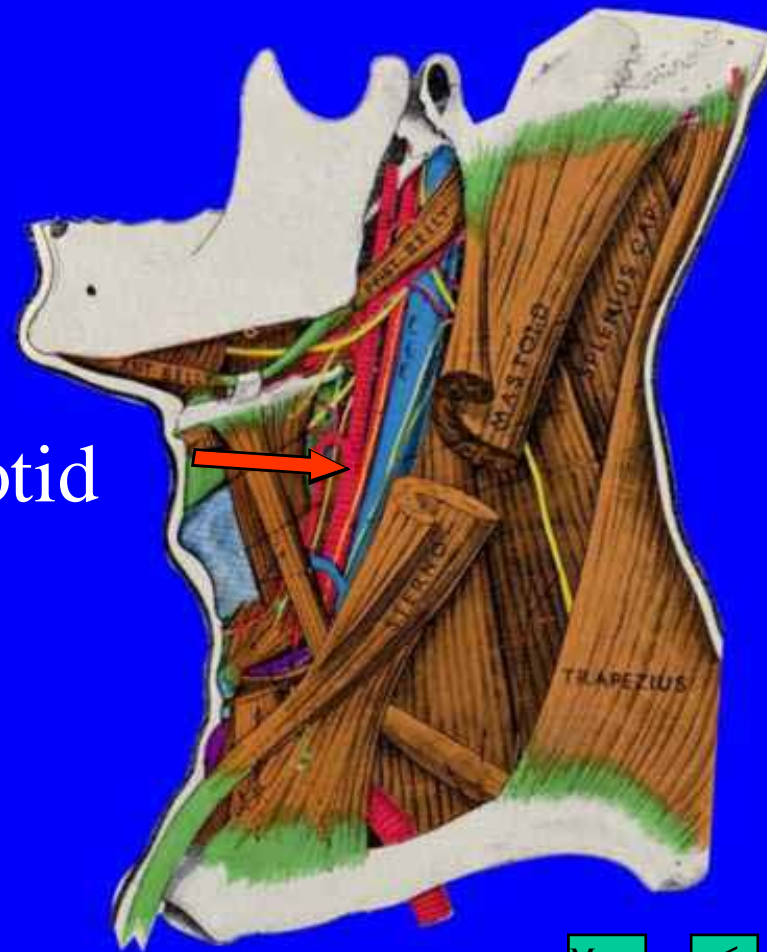

Menu



# Superior Thyroid Artery



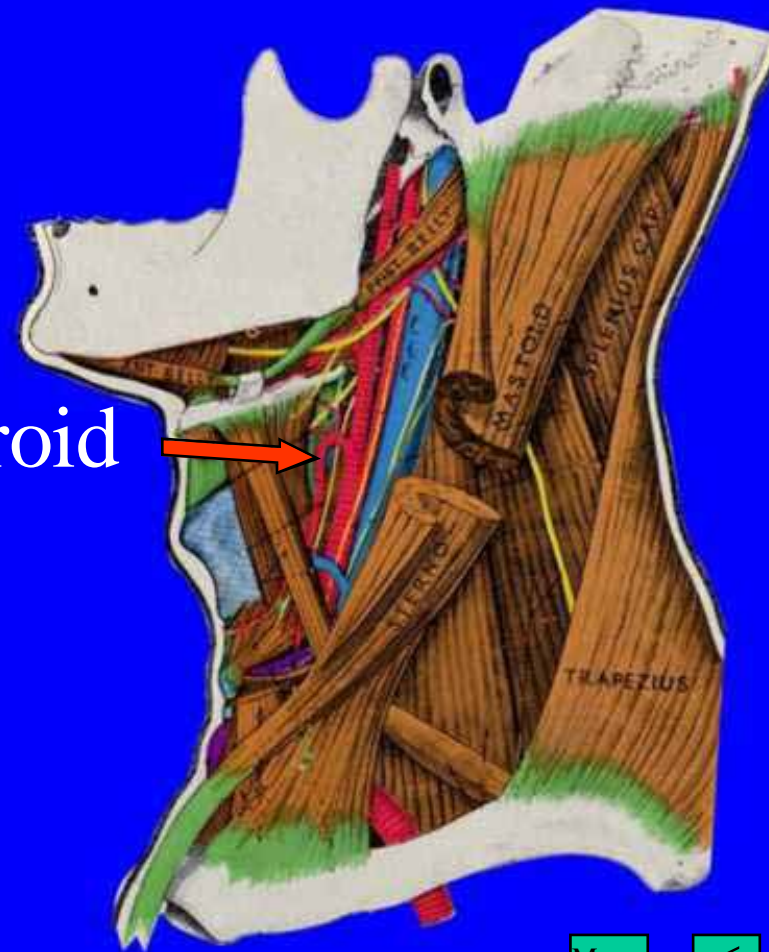

Menu



# External Carotid Artery



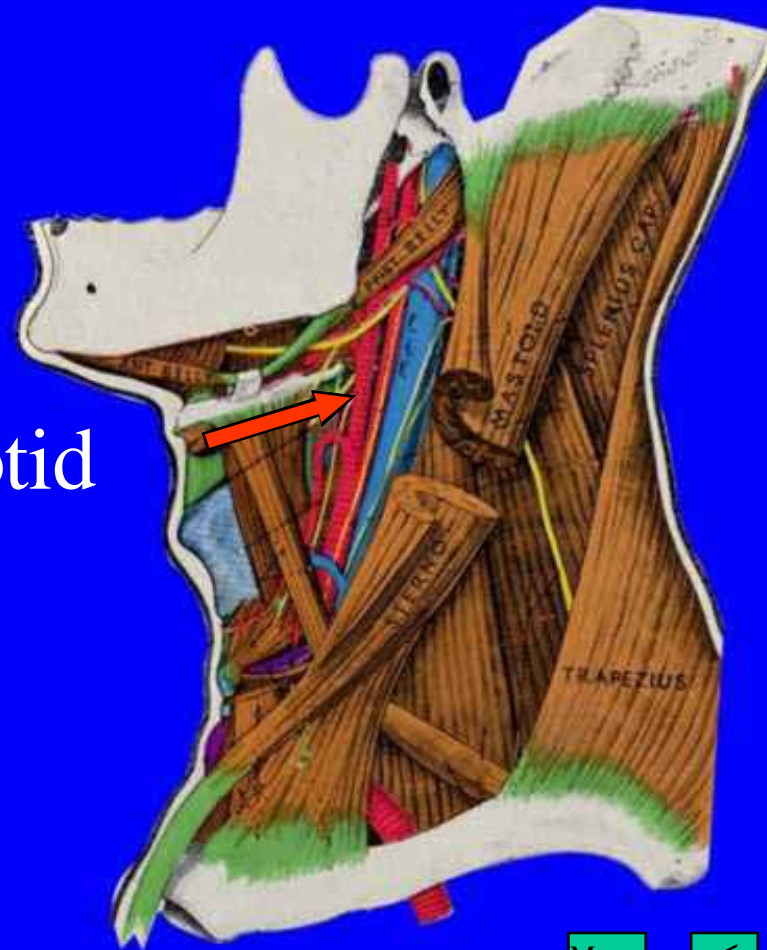

Menu



Lingual Artery



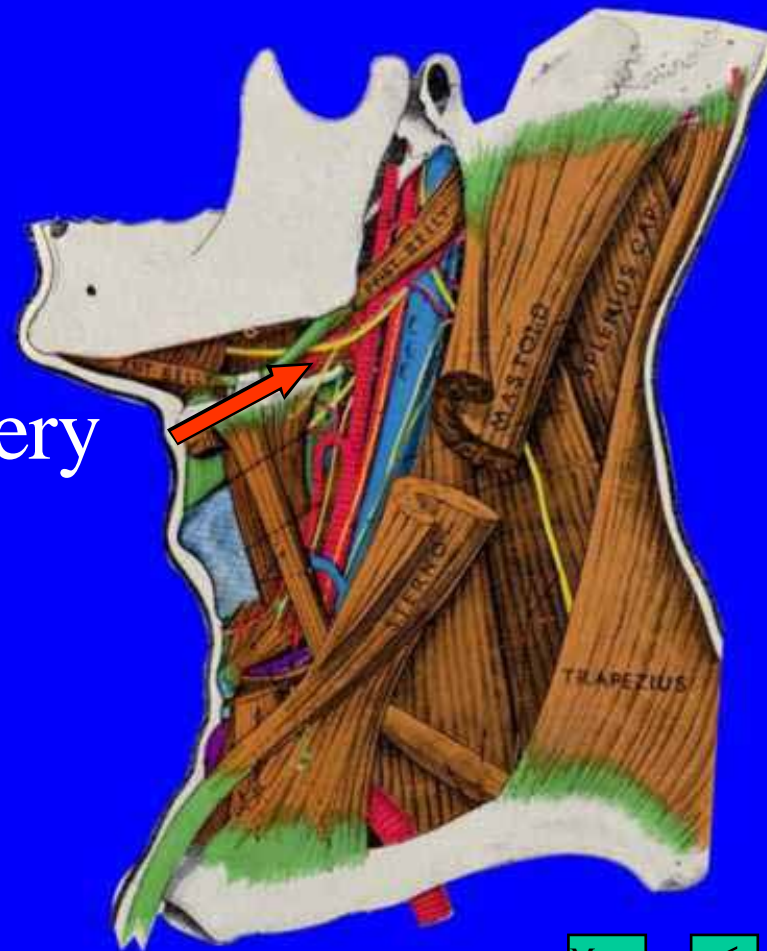

Menu



# Facial Artery



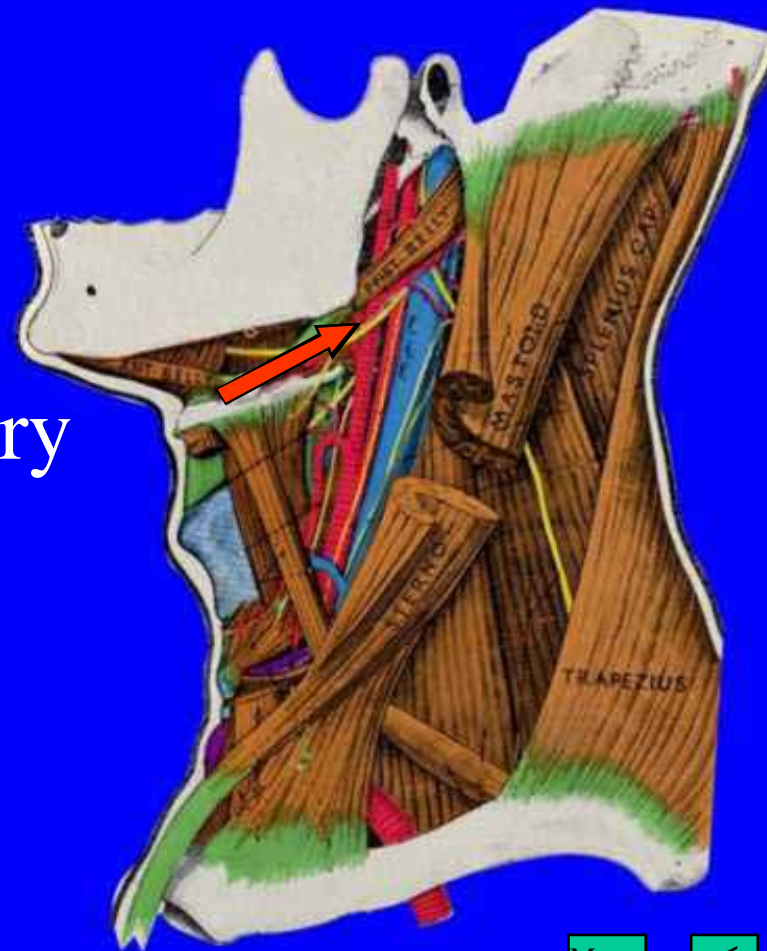

Menu



# External Carotid Artery



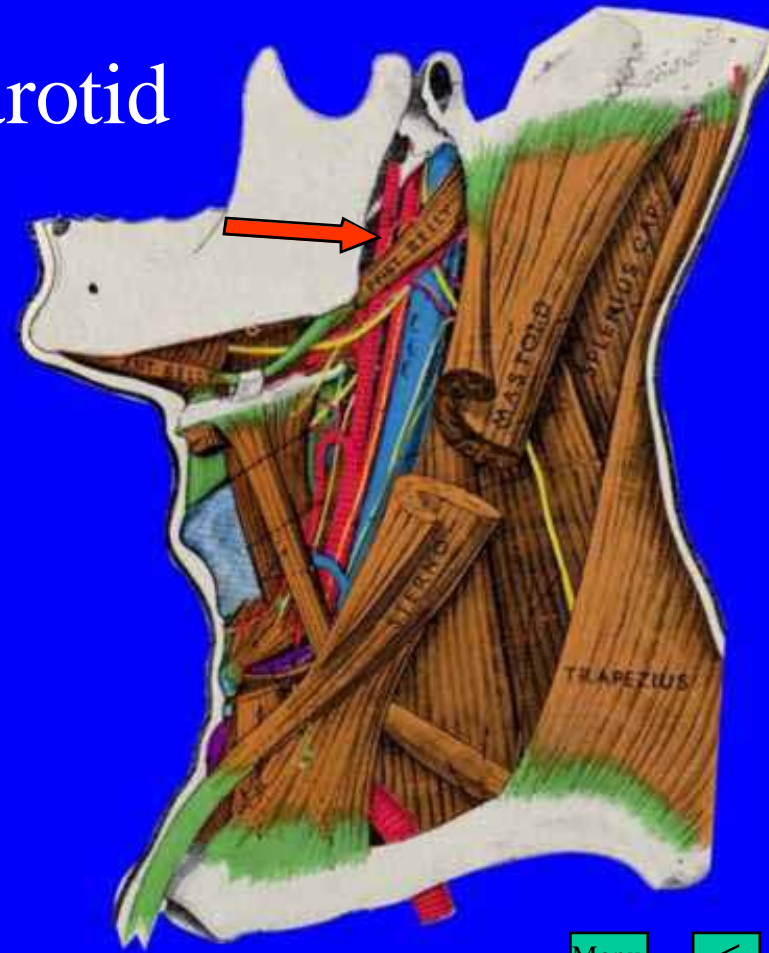

Menu



# Internal Carotid Artery



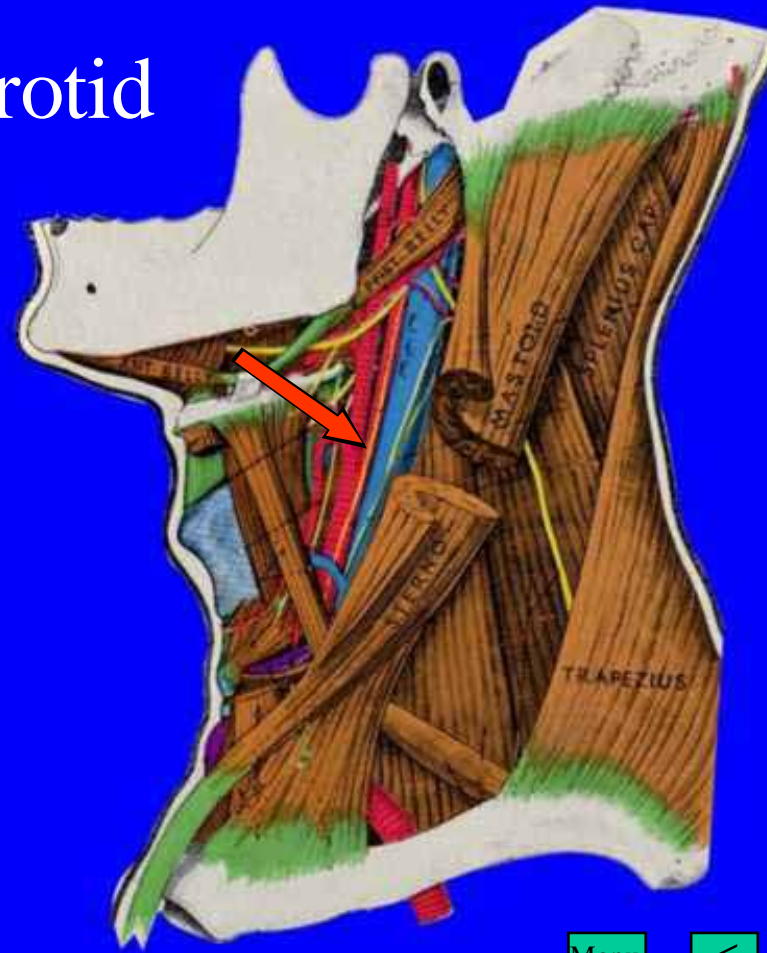

Menu



# Internal Carotid Artery



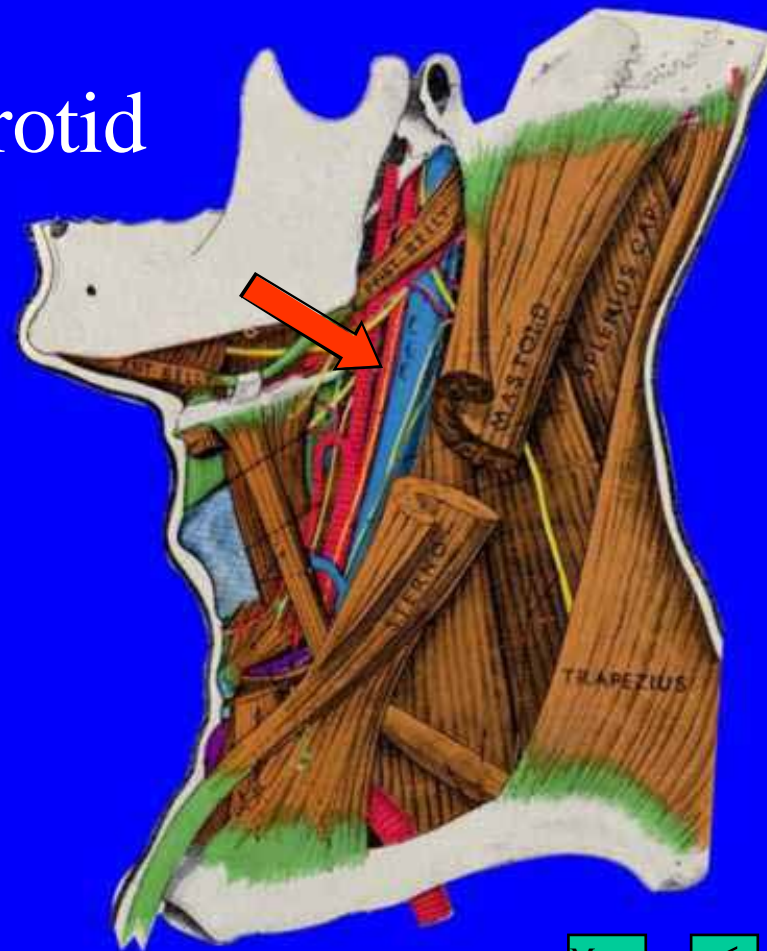

Menu



# Internal Carotid Artery



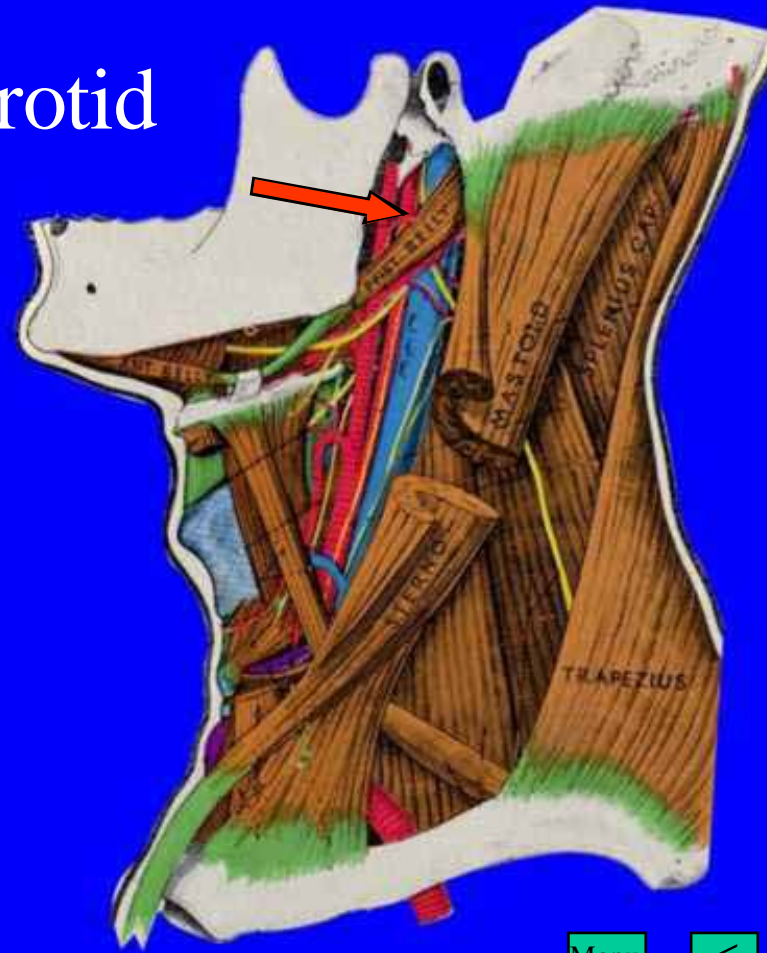

Menu



# Lingual Artery



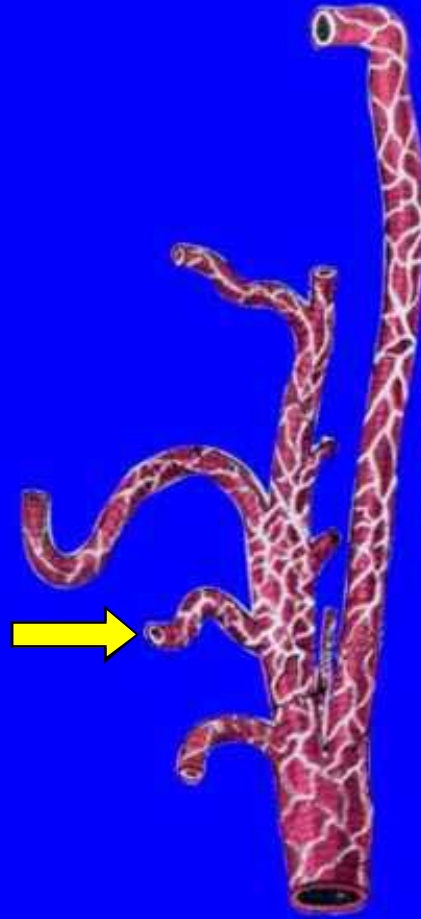

Menu



# Lingual Artery



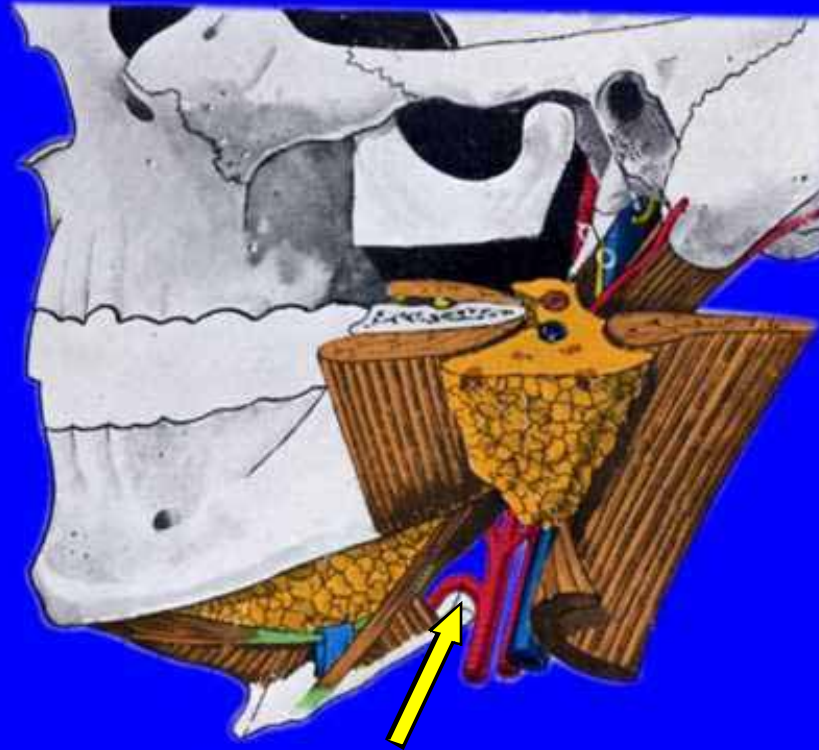

Menu



# Lingual Artery



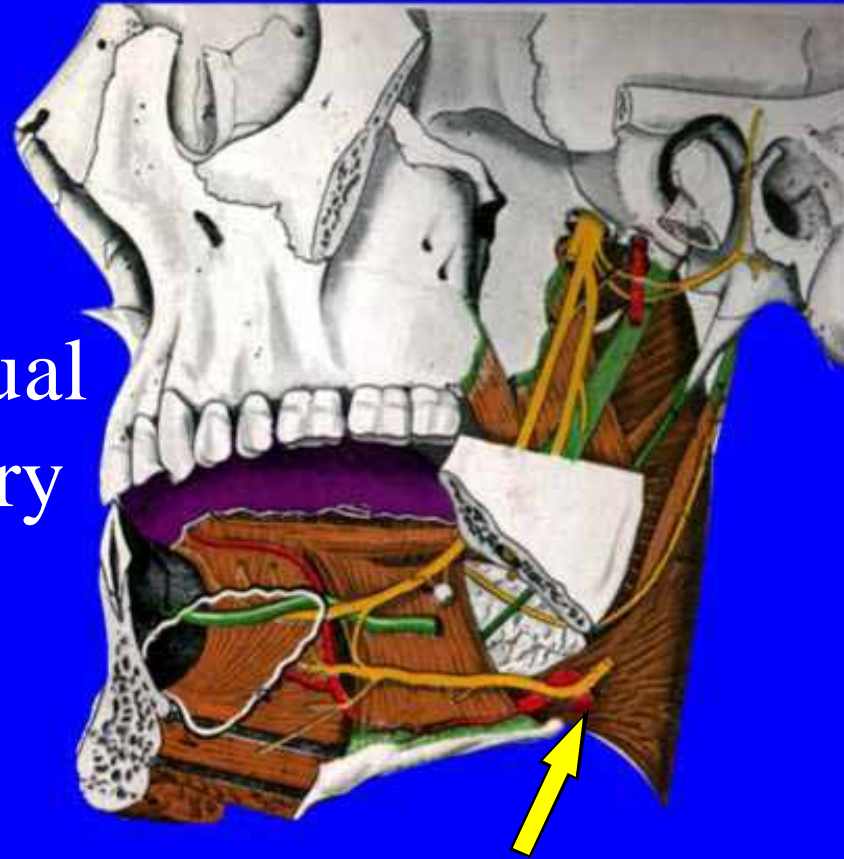

Menu



Lingual  
Artery



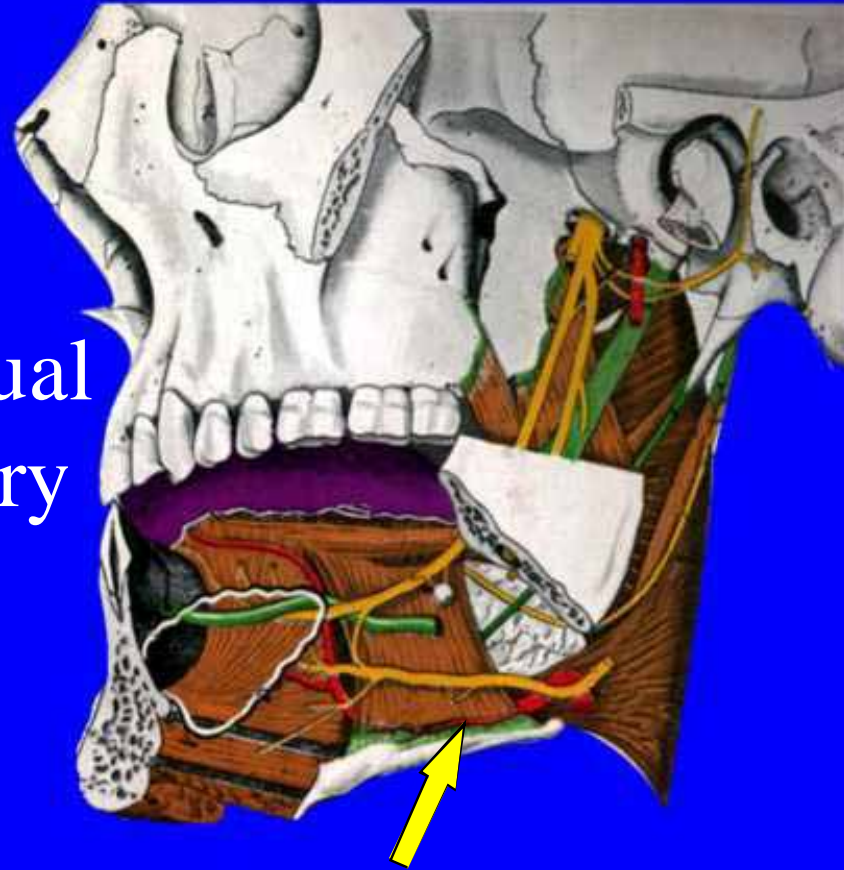

Menu



Lingual  
Artery



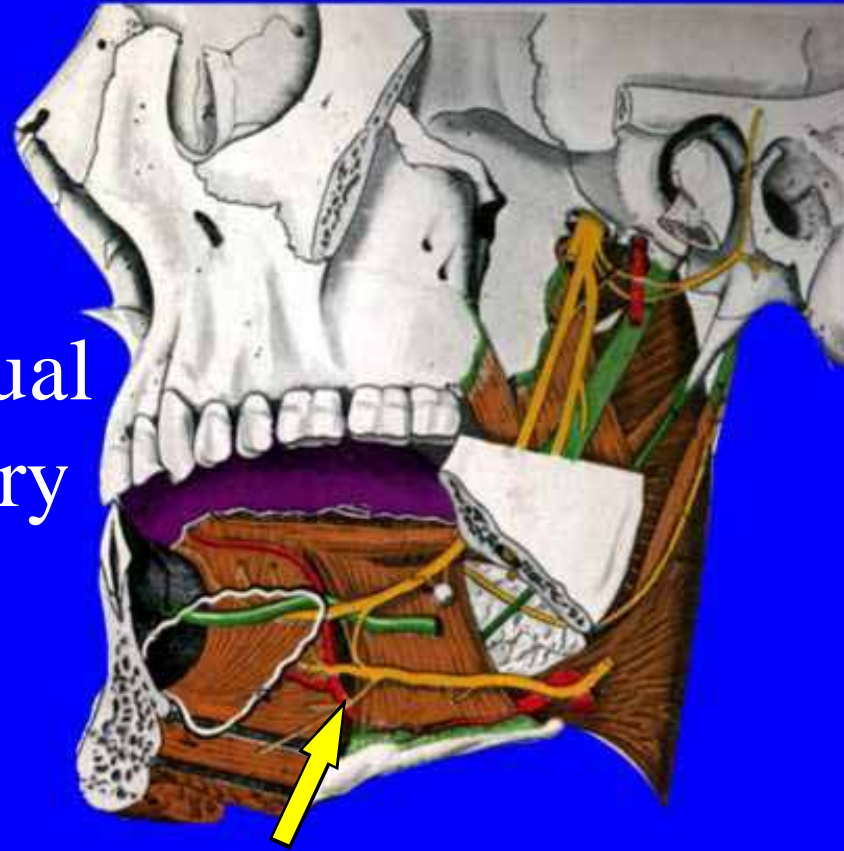

Menu



Lingual  
Artery



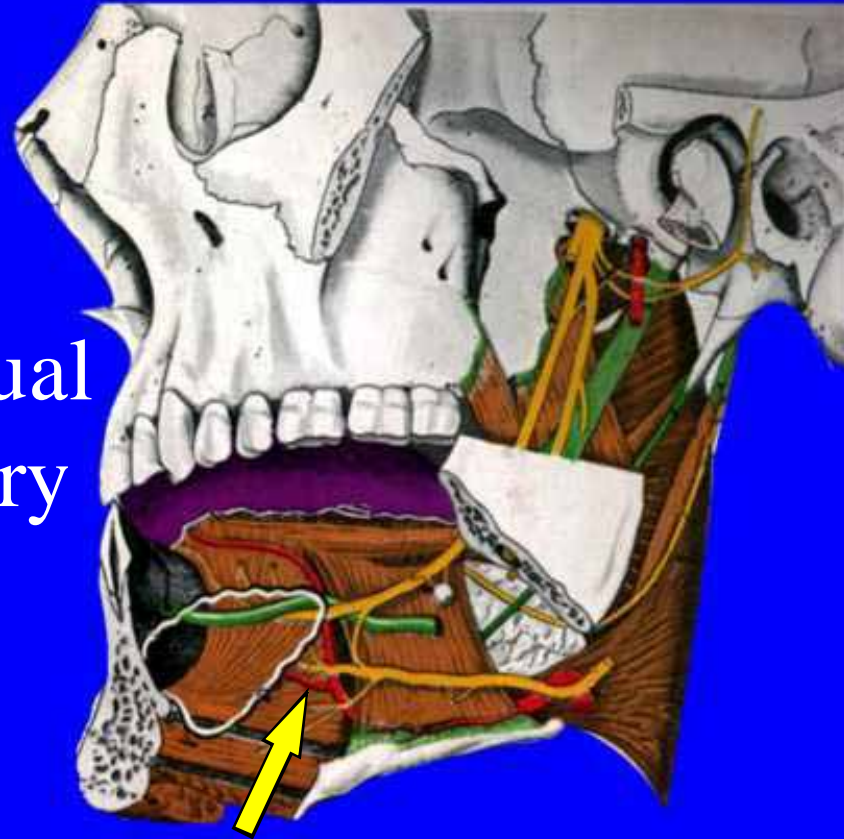

Menu



Lingual  
Artery



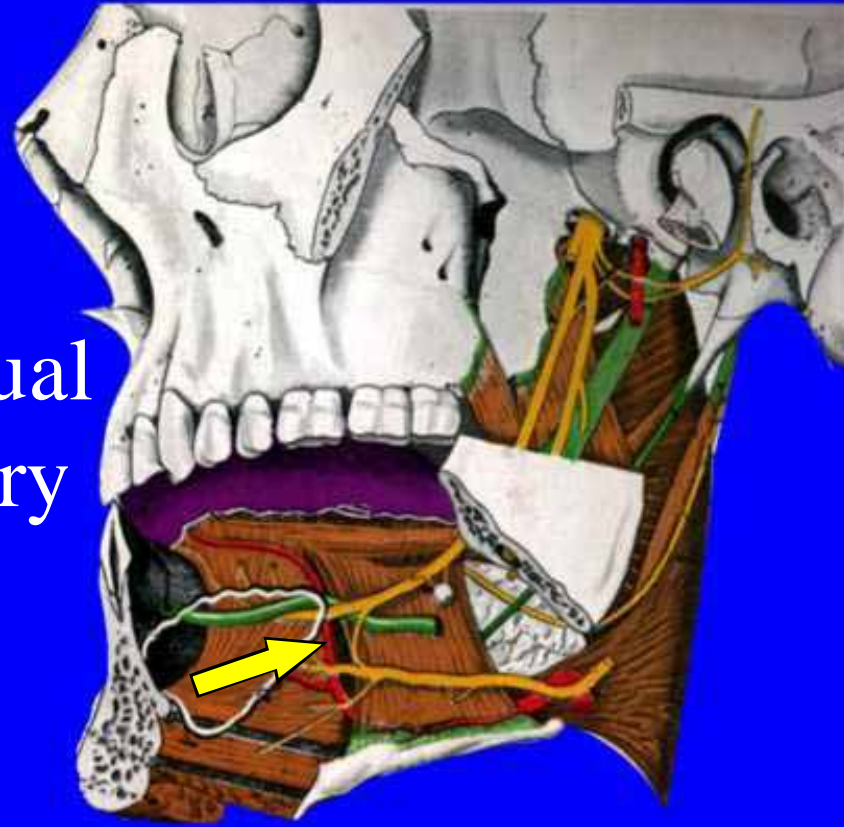

Menu



Lingual  
Artery



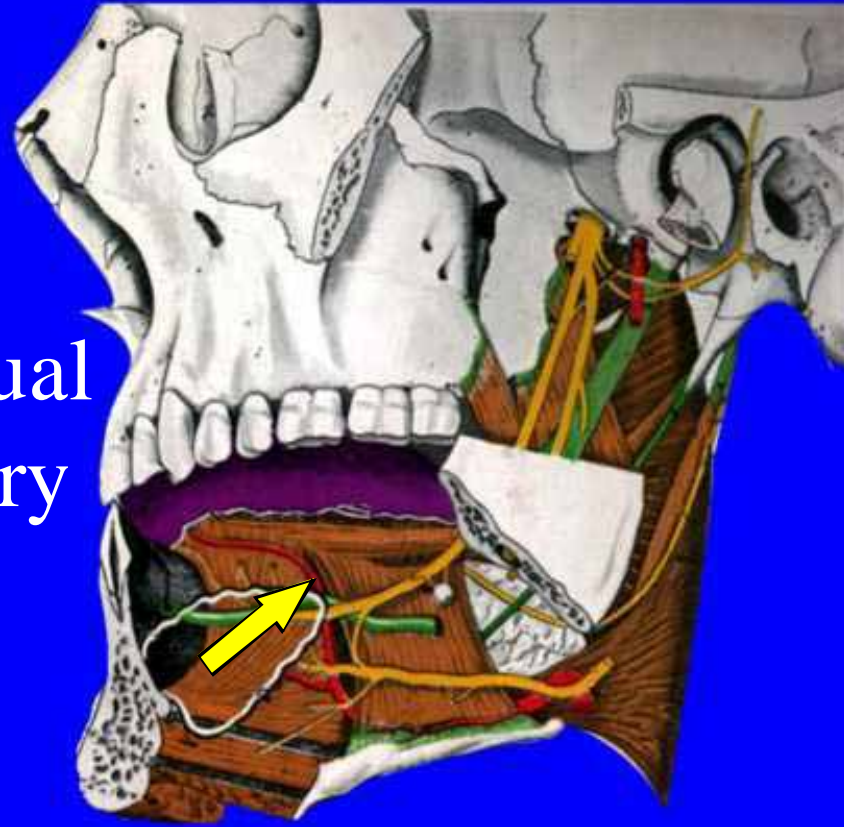

Menu

Lingual  
Artery



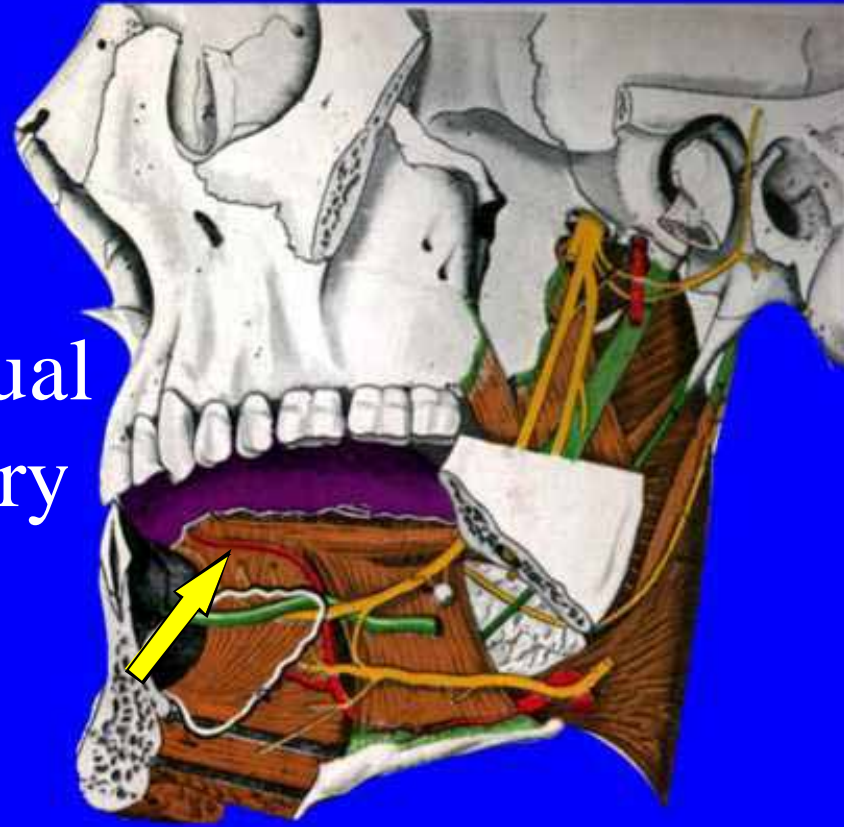

Menu





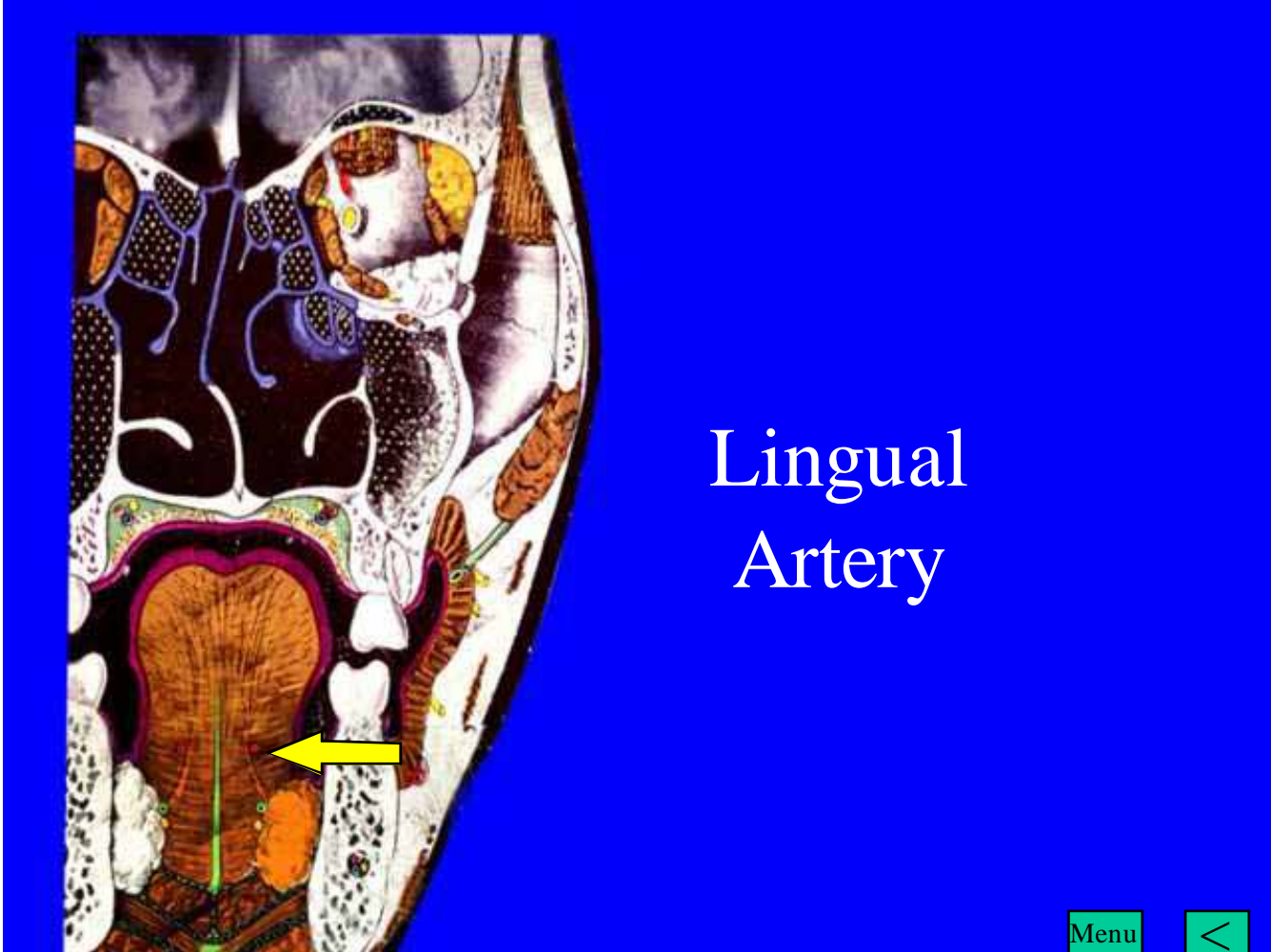

# Lingual Artery

Menu



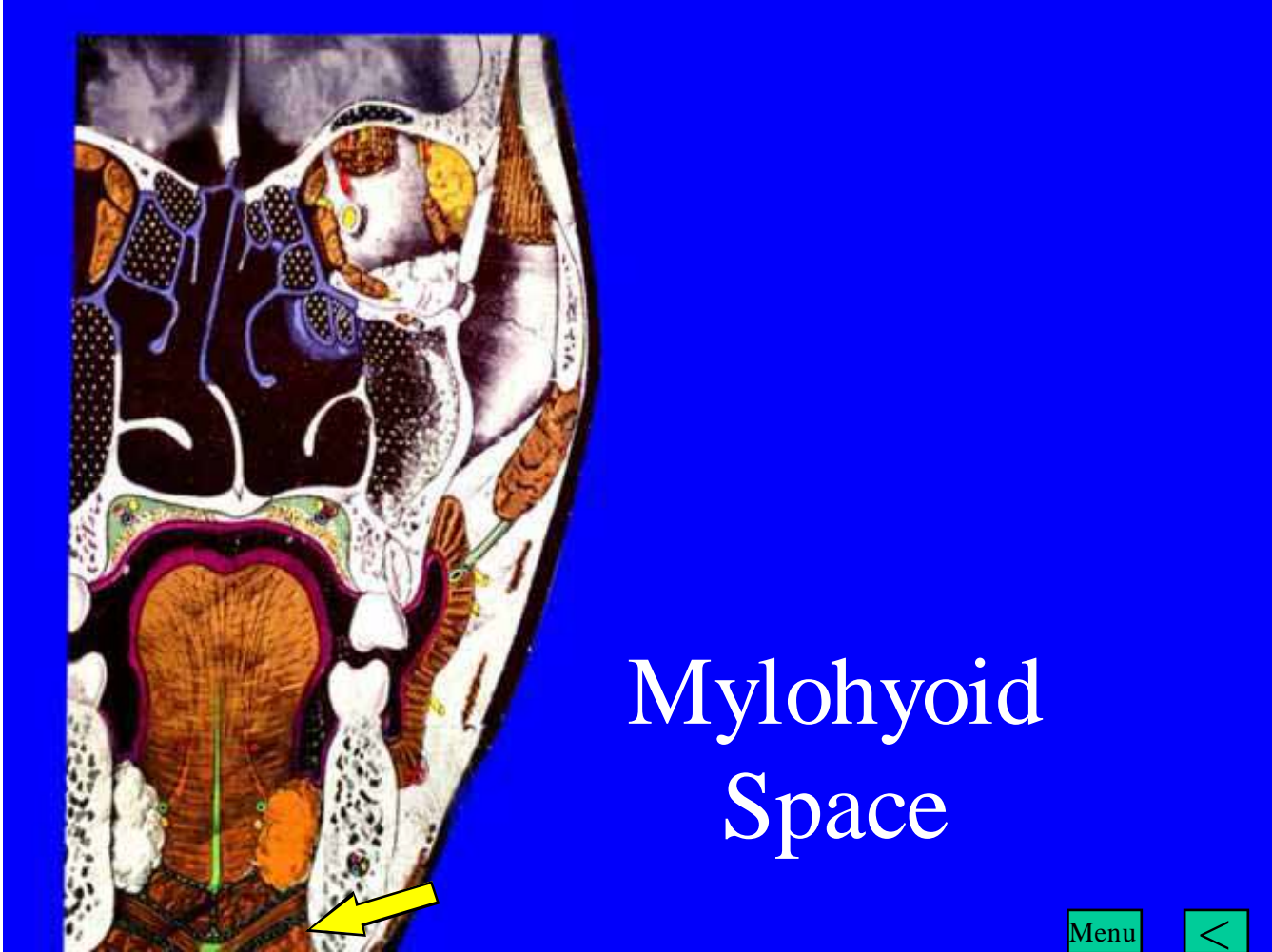

# Mylohyoid Space

Menu



Facial Artery



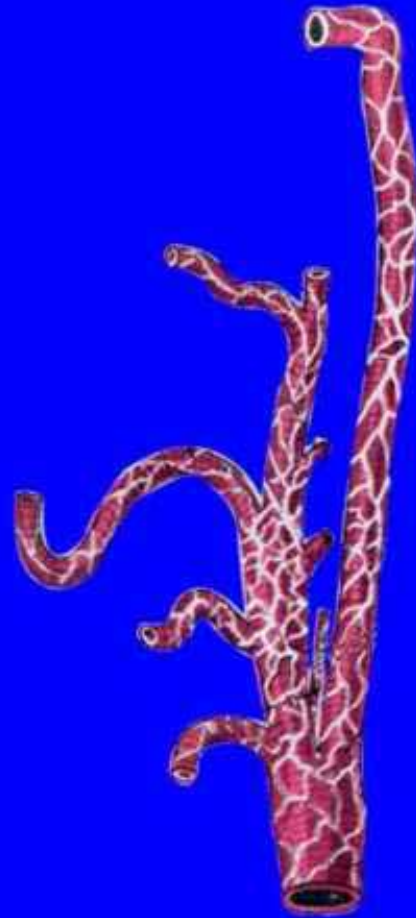

Menu



# External Carotid Artery



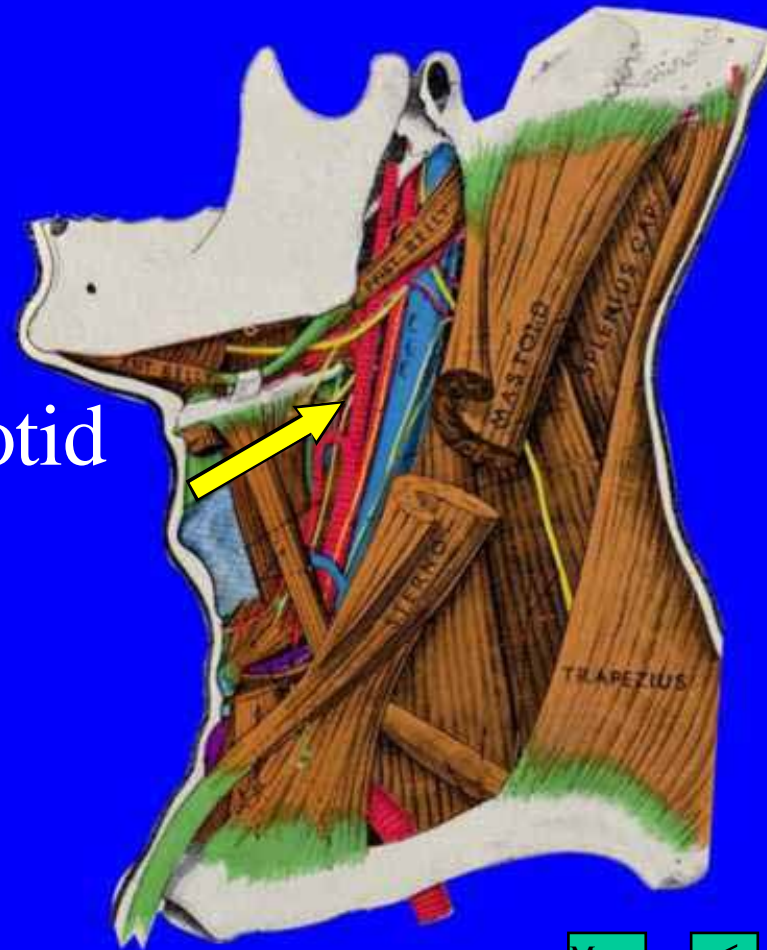

Menu



# Facial Artery



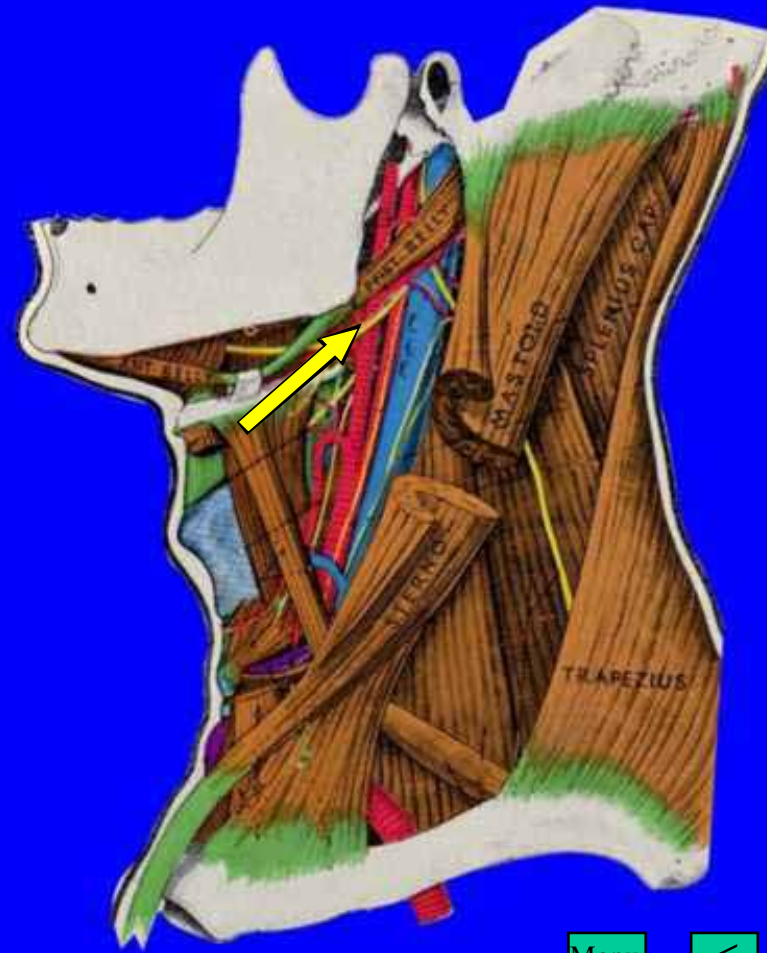

Menu



Facial  
Artery



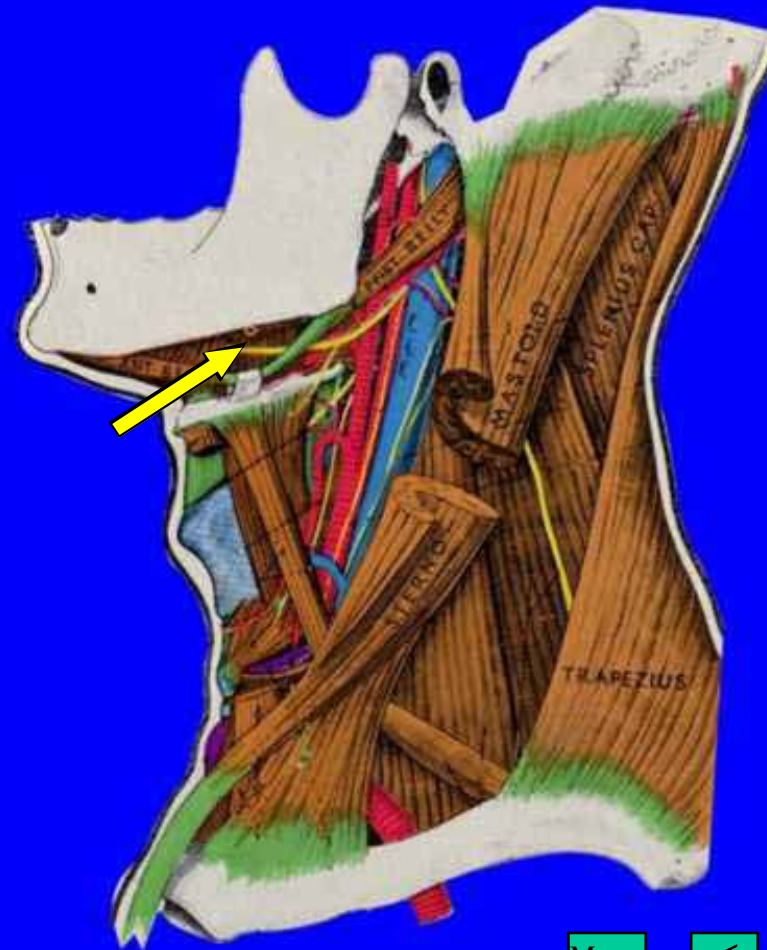

Menu



Facial  
Artery



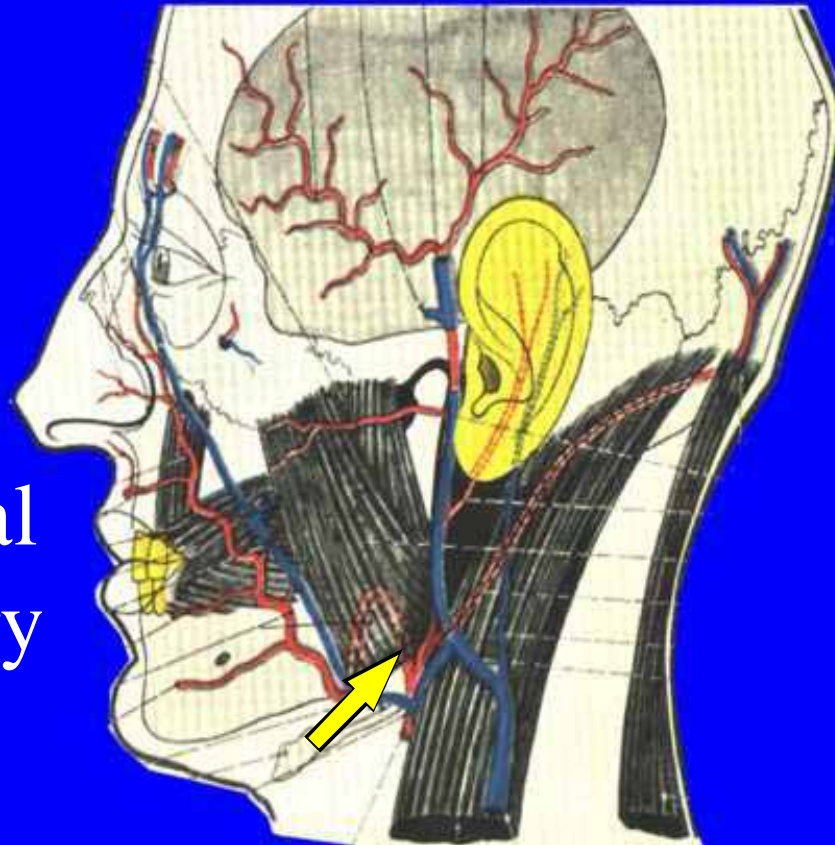

Menu



Facial  
Artery



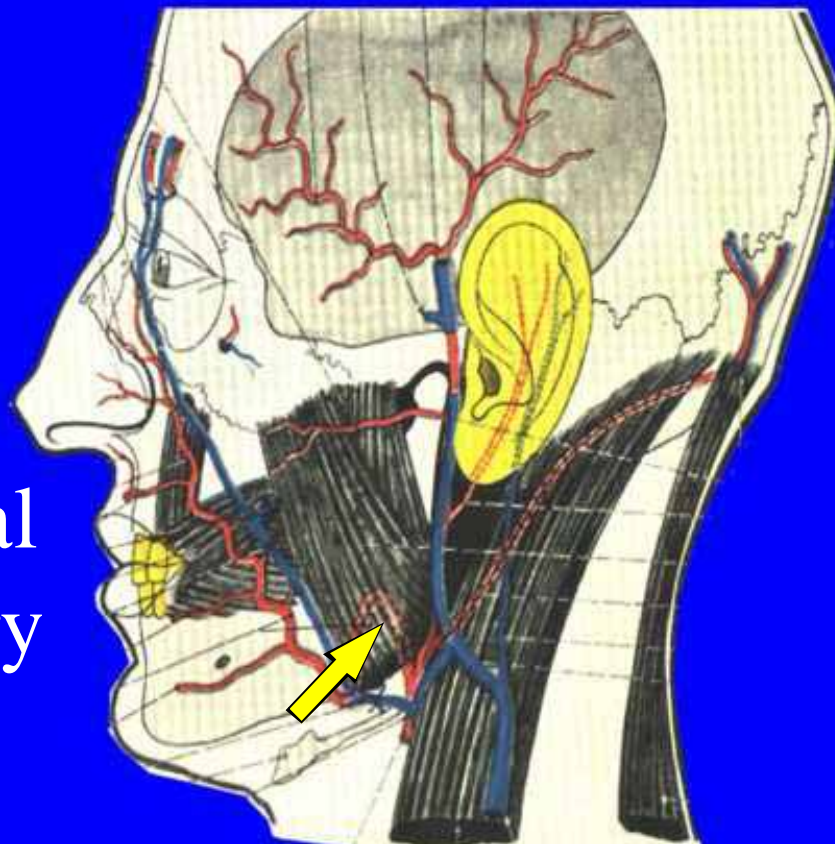

Menu



Facial  
Artery



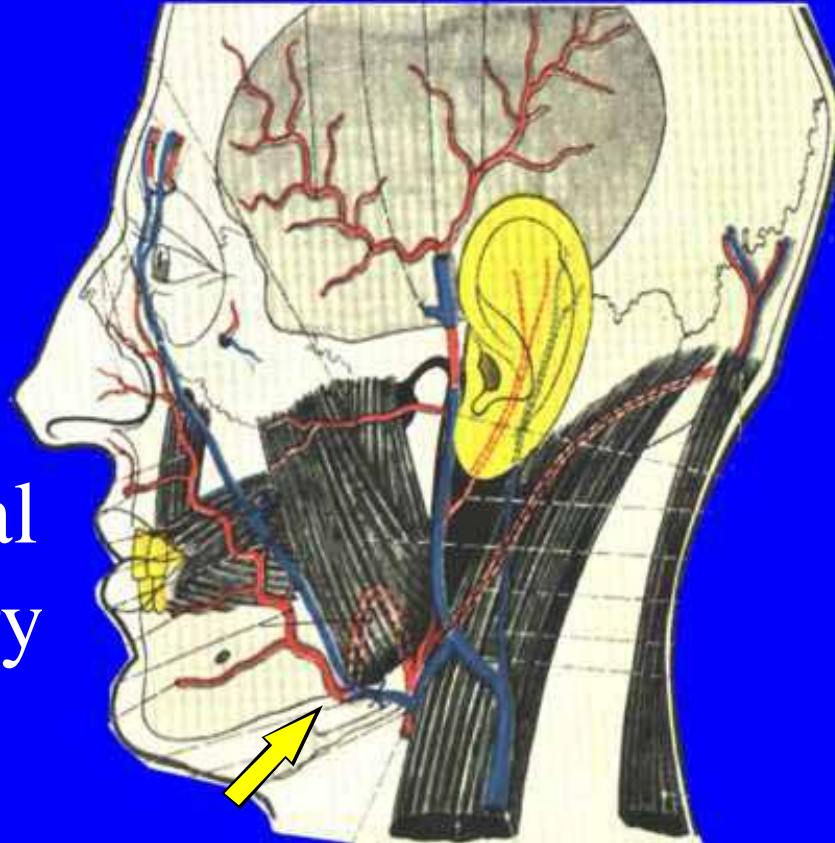

Menu



Facial  
Artery



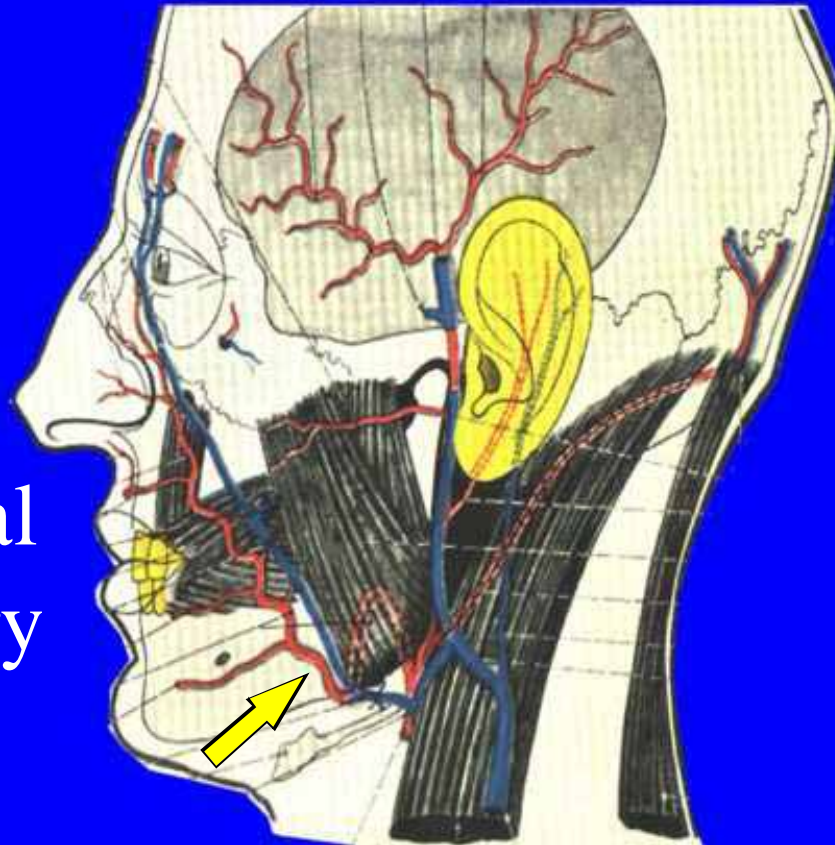

Menu



Facial  
Artery



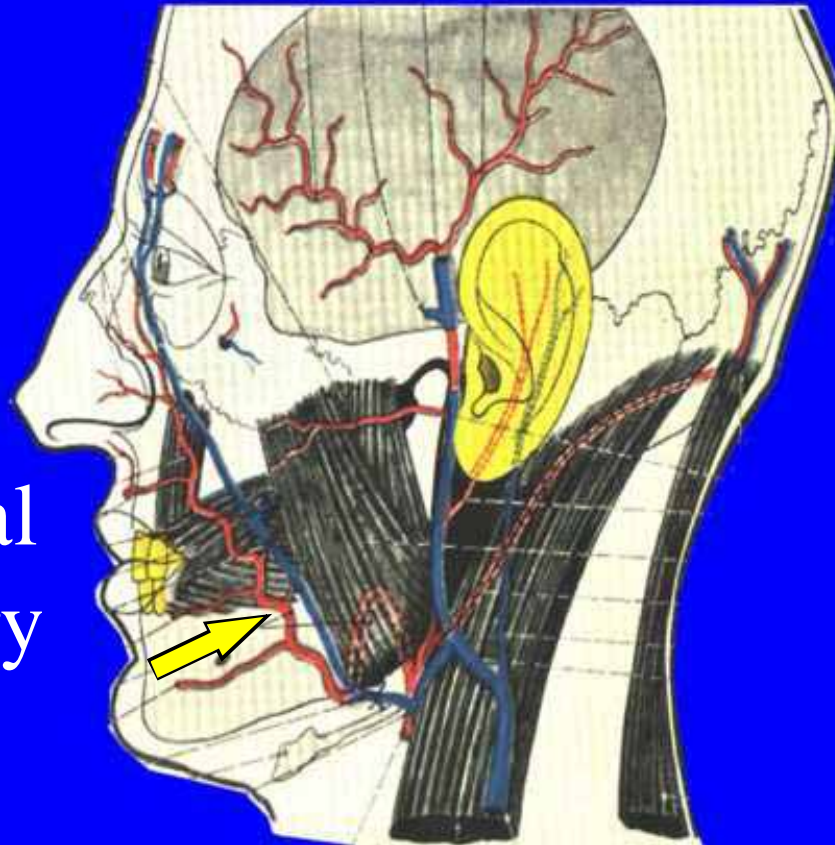

Menu



Facial  
Artery



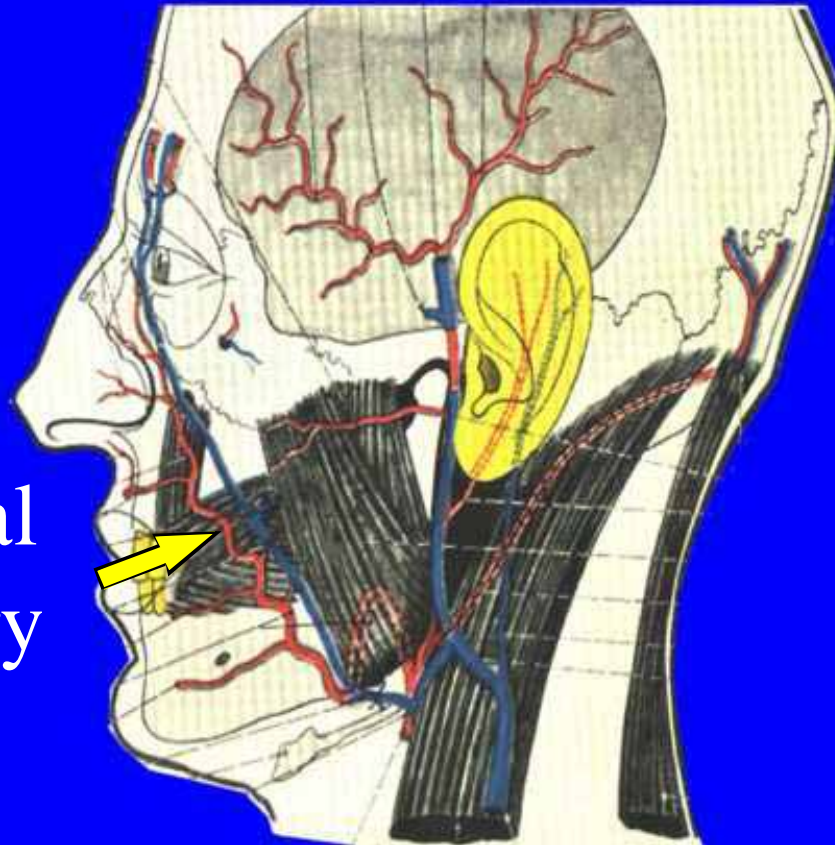

Menu

# Facial Artery



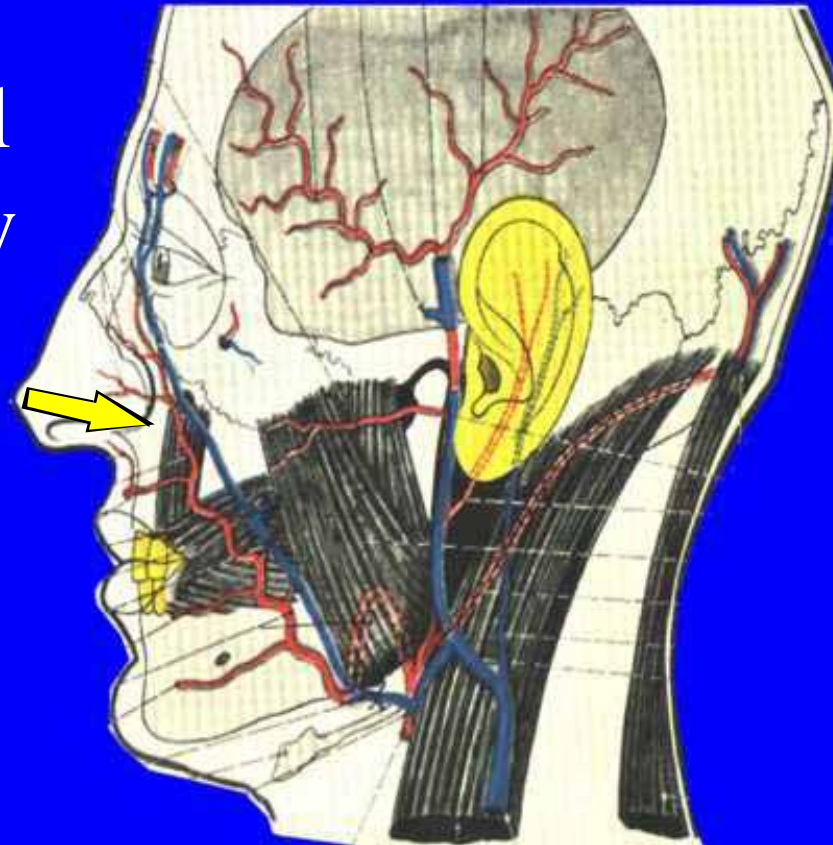

Menu



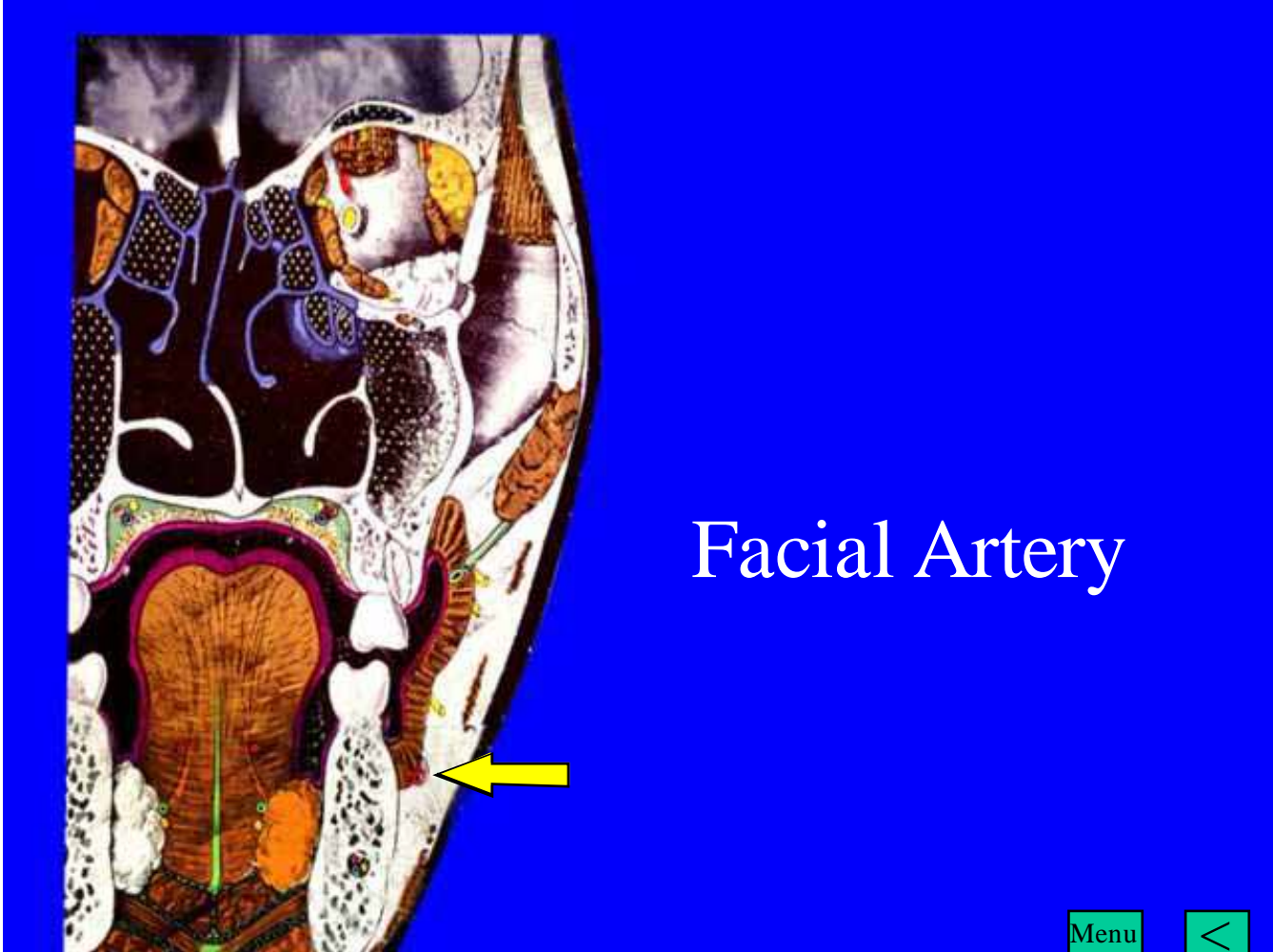

Facial Artery

Menu



Palpate the Facial Artery  
along the Lower Border  
of the Mandible



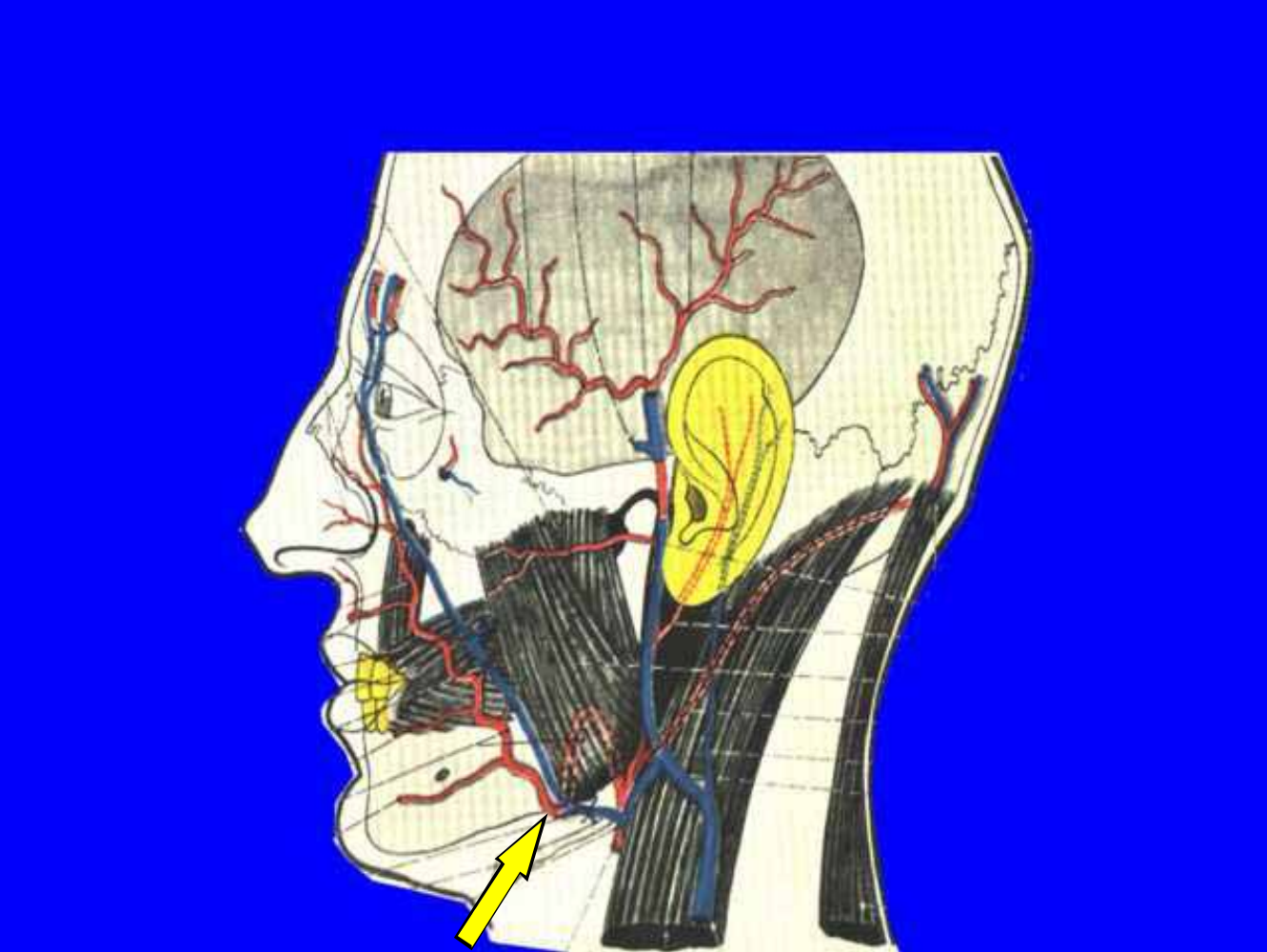

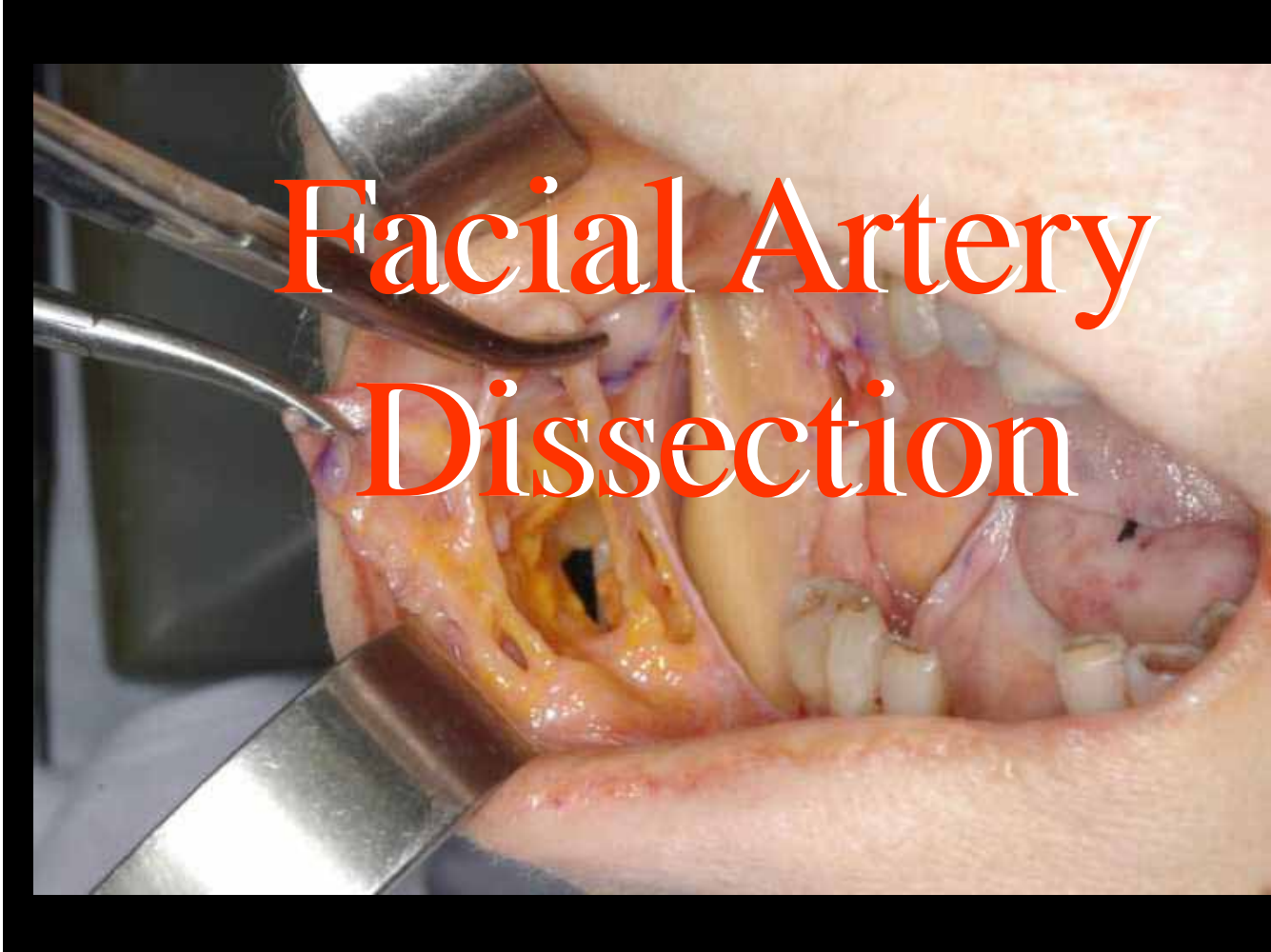

Facial Artery  
Dissection

Feeling along the Lower Border  
for the Facial Artery



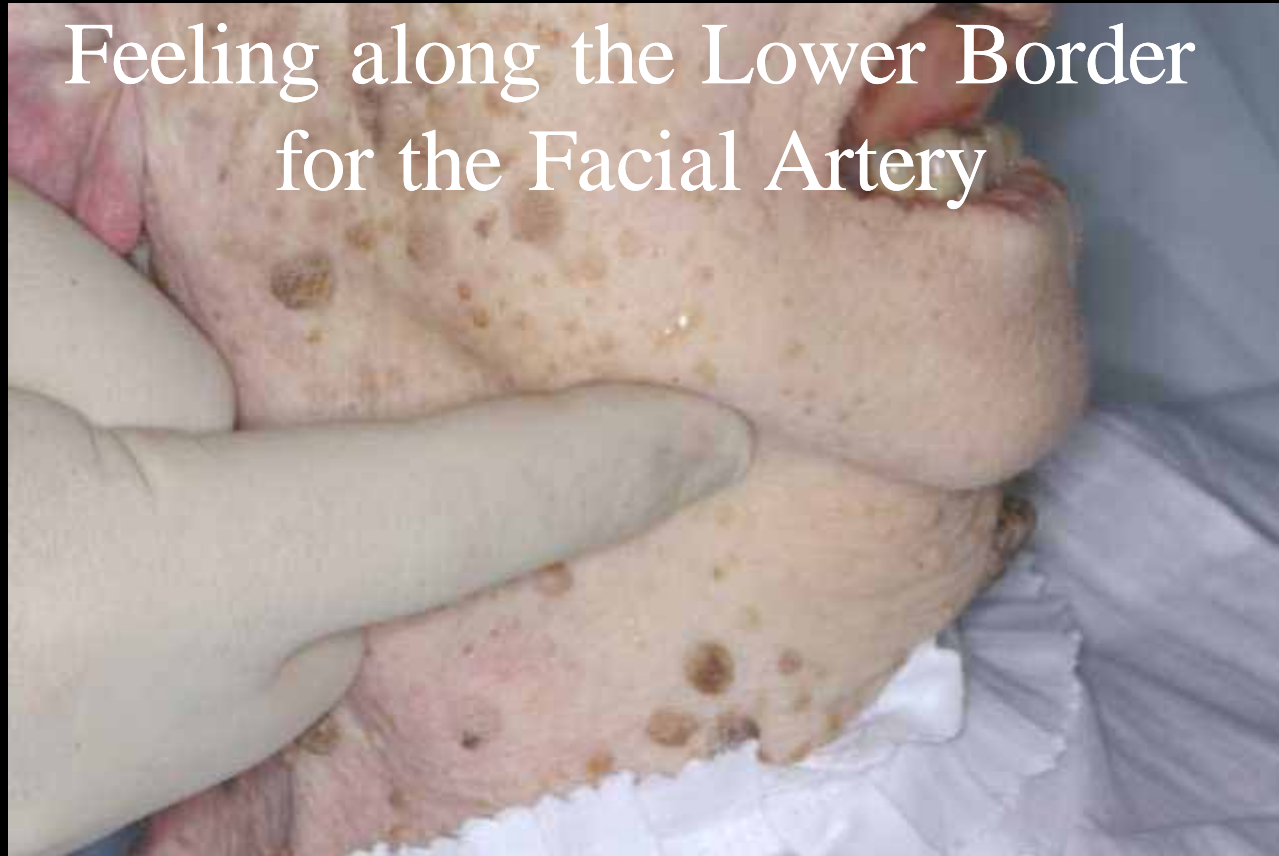

Feeling along the Lower Border  
for the Facial Artery



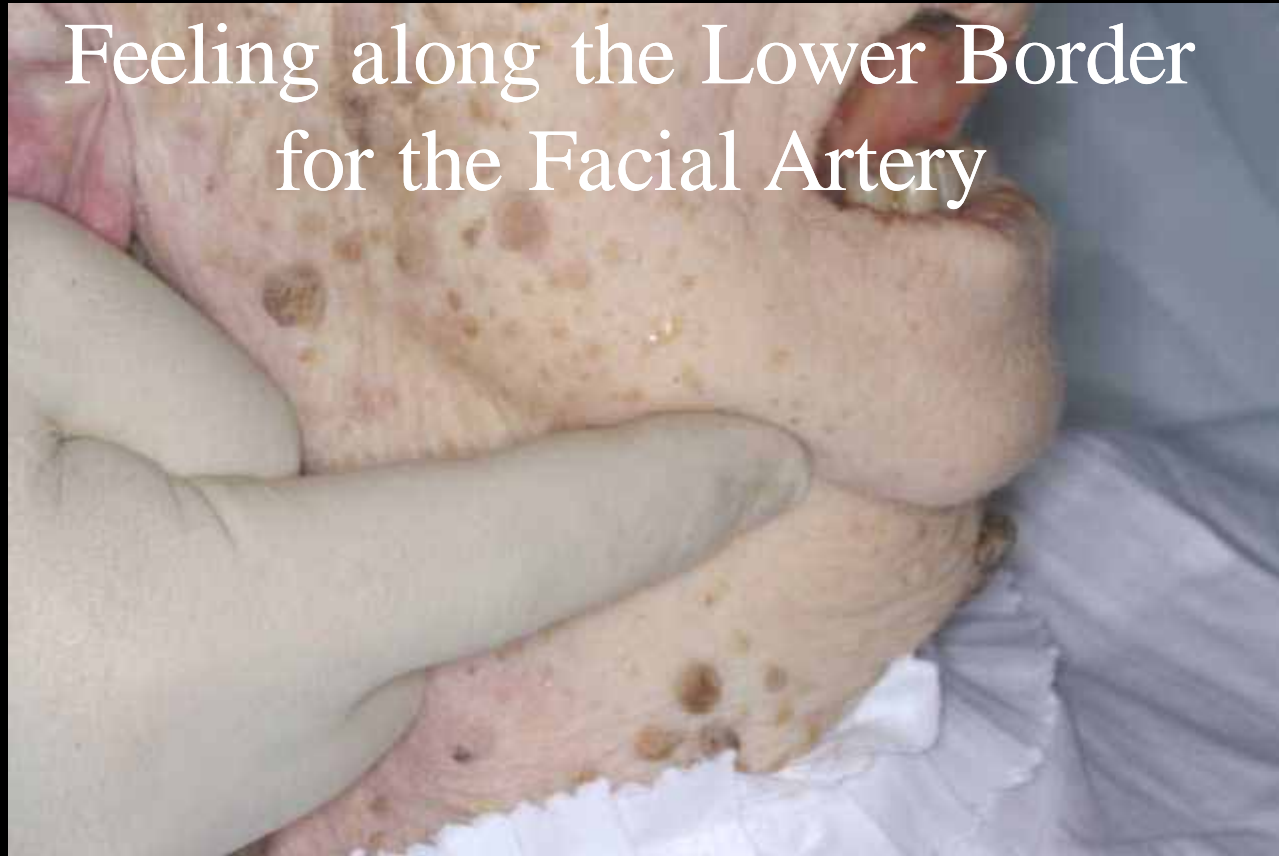

Feeling along the Lower Border  
for the Facial Artery



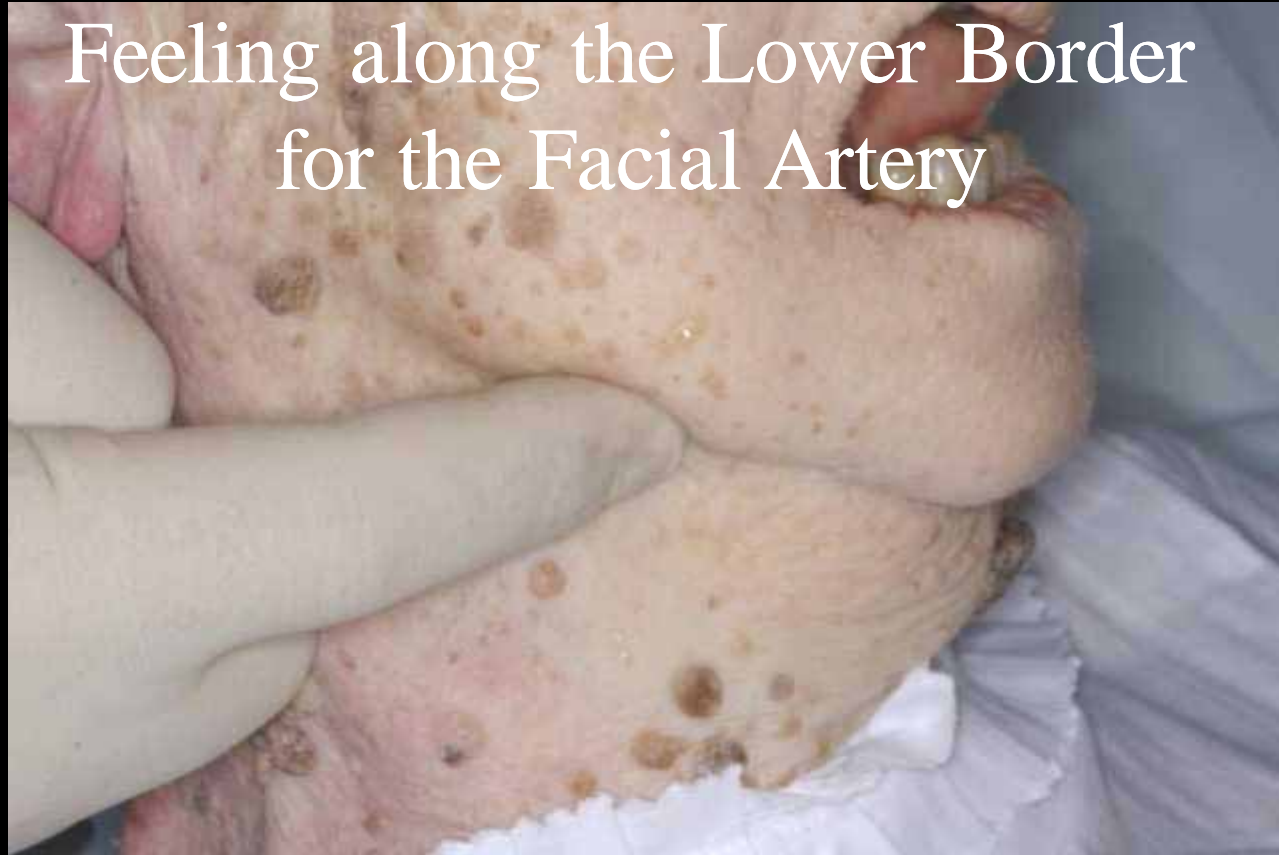

Feeling along the Lower Border  
for the Facial Artery



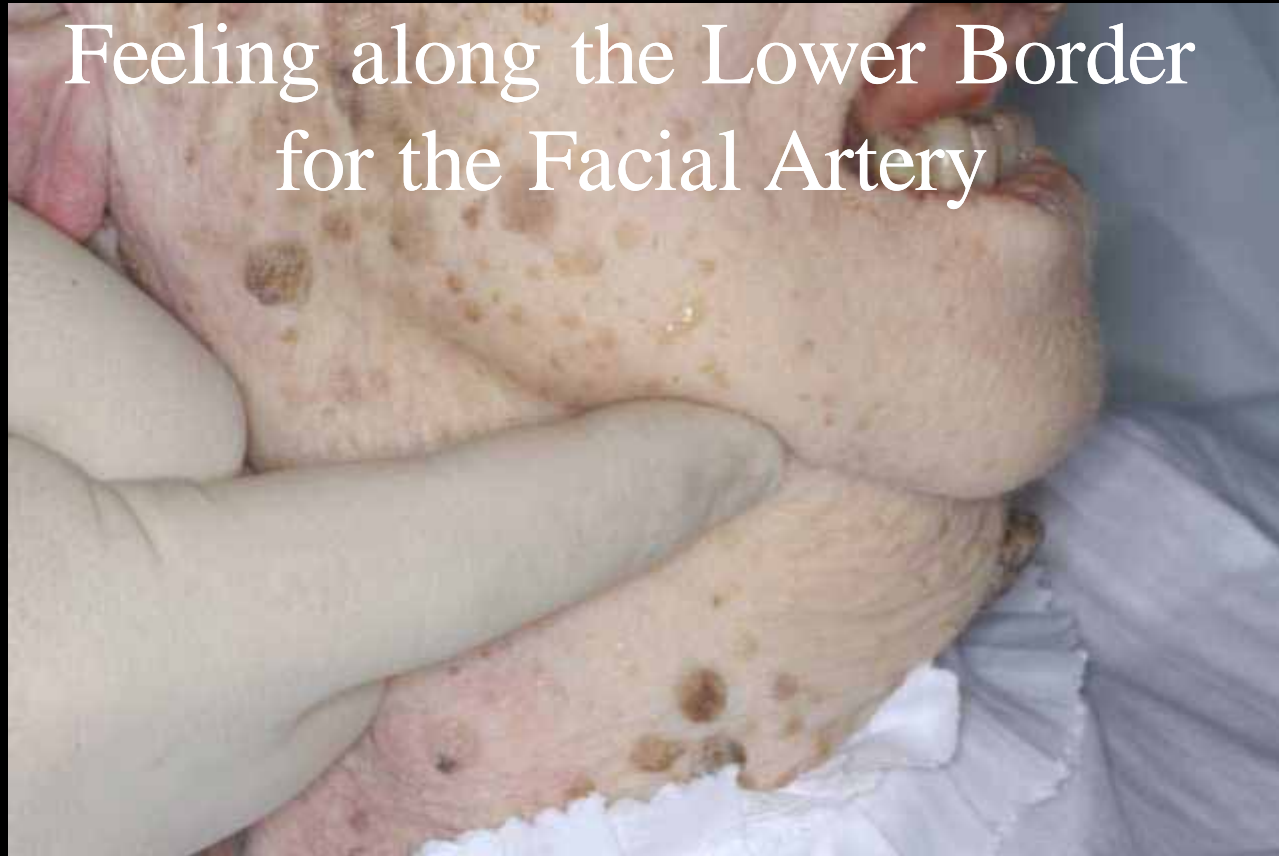

# Making a Superficial Incision



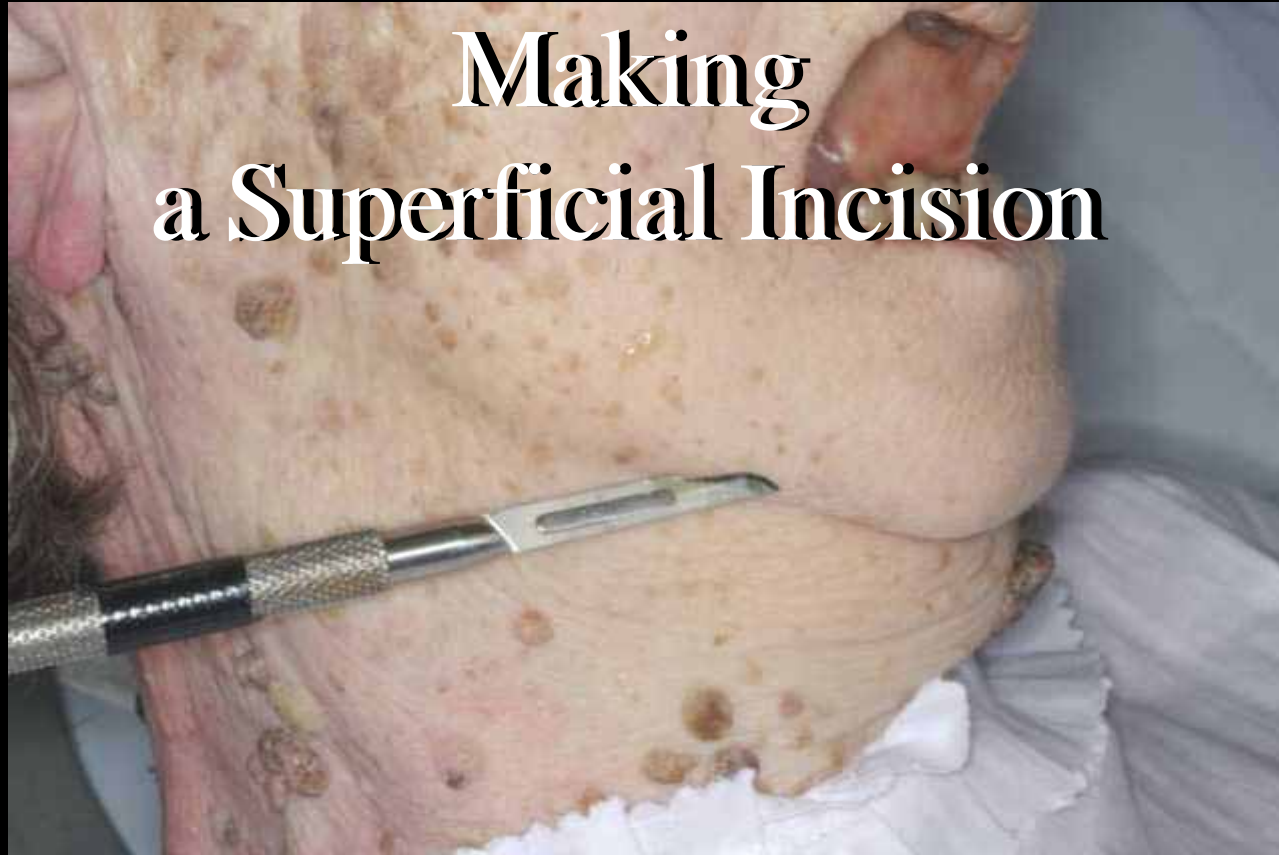

# Making a Superficial Incision



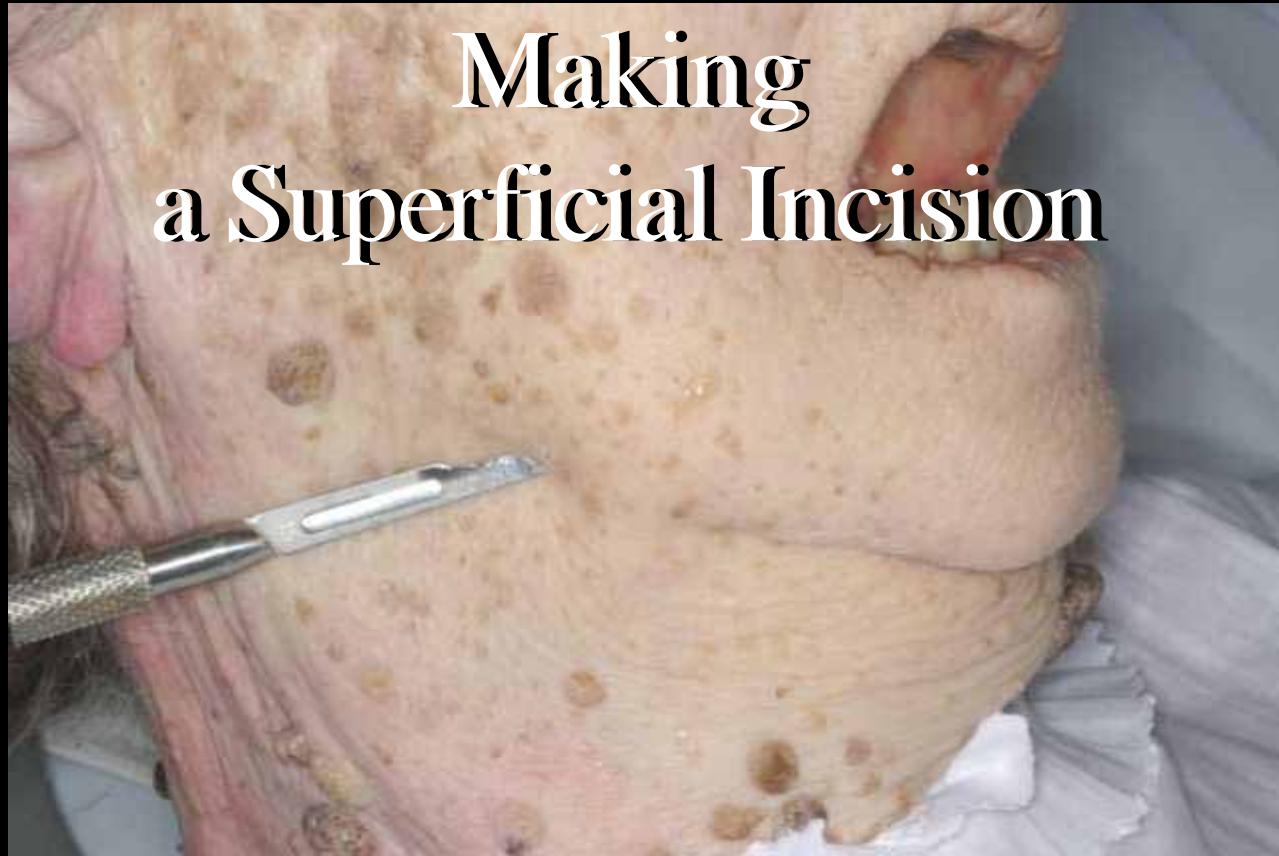

# Stretching the Incision apart



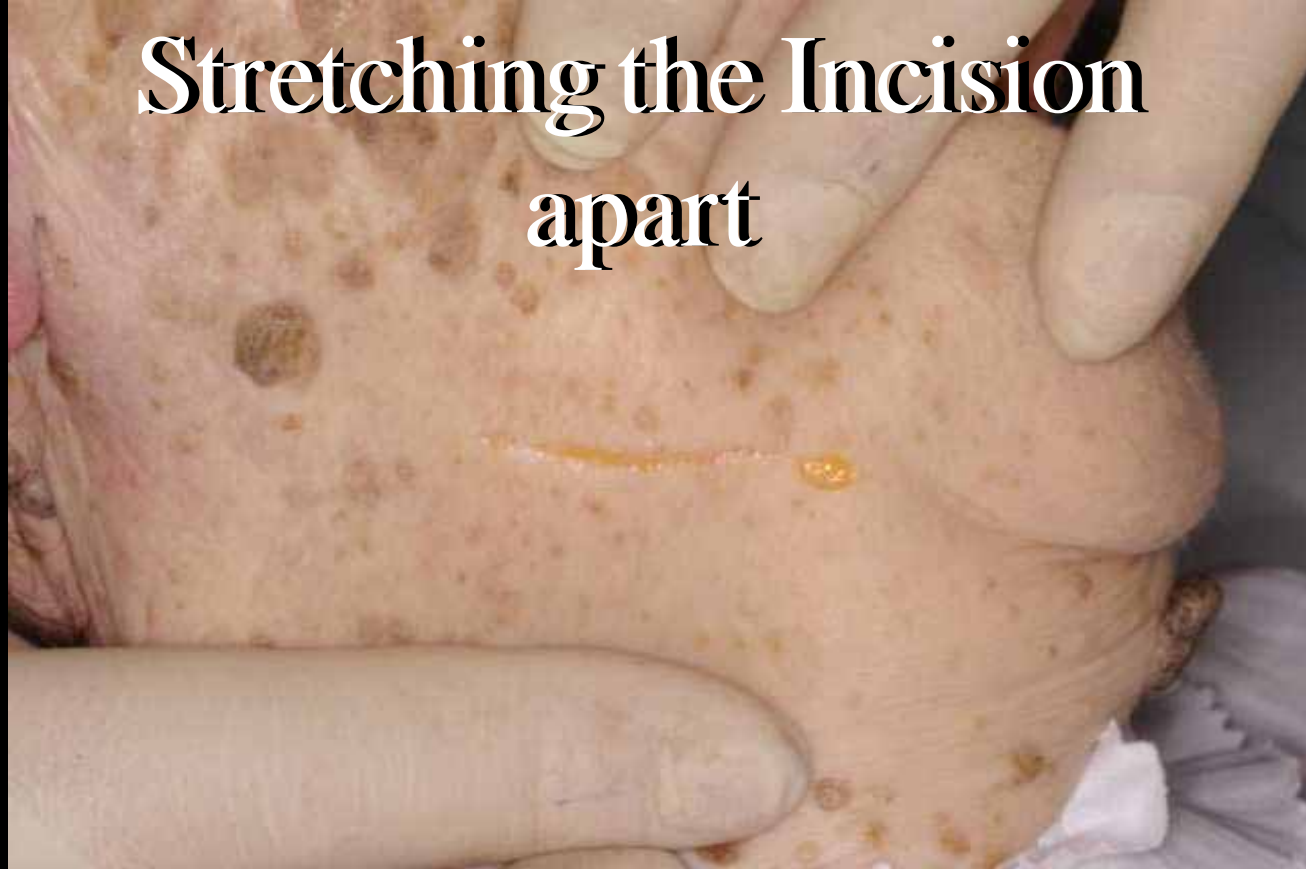

# Blunt Dissecting



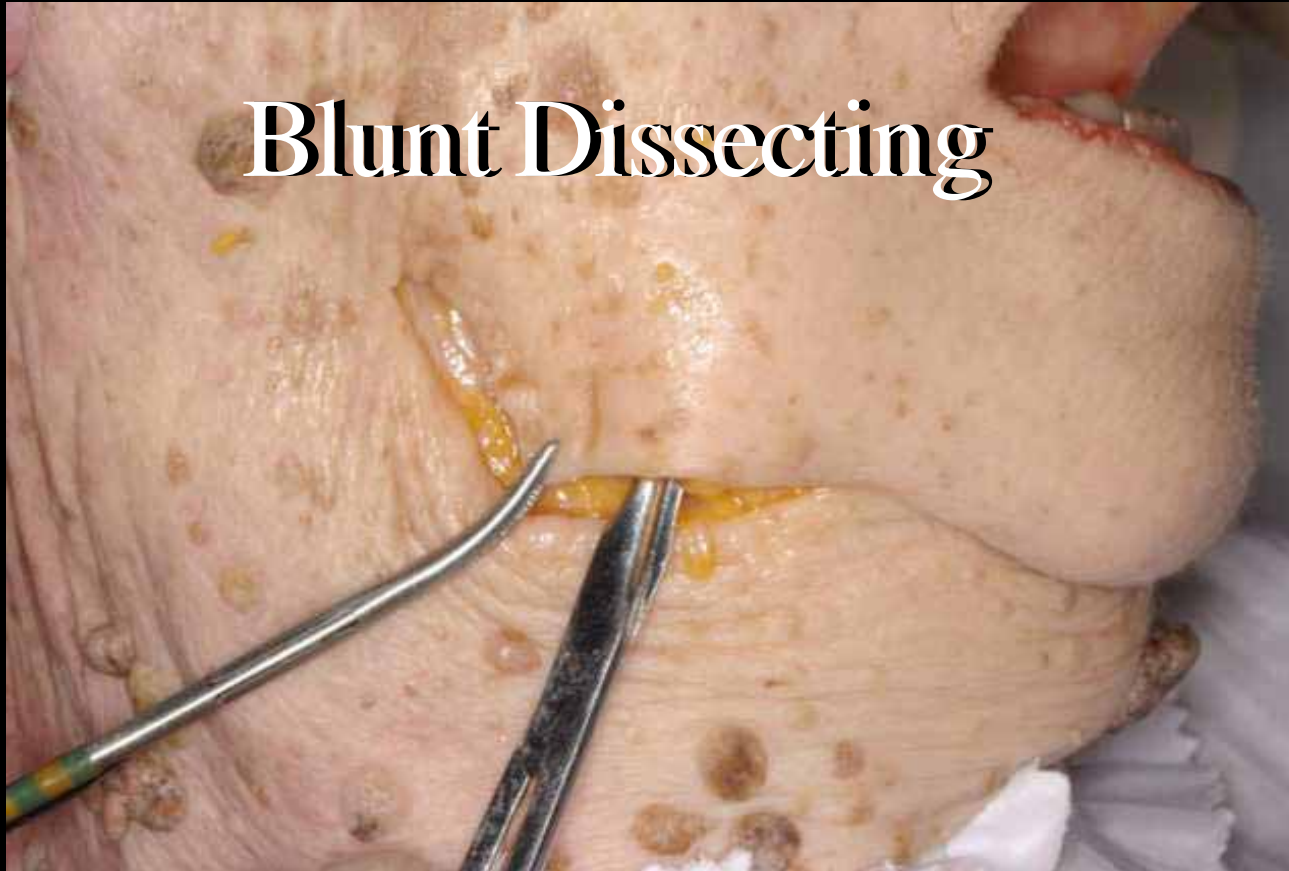

# Blunt Dissecting



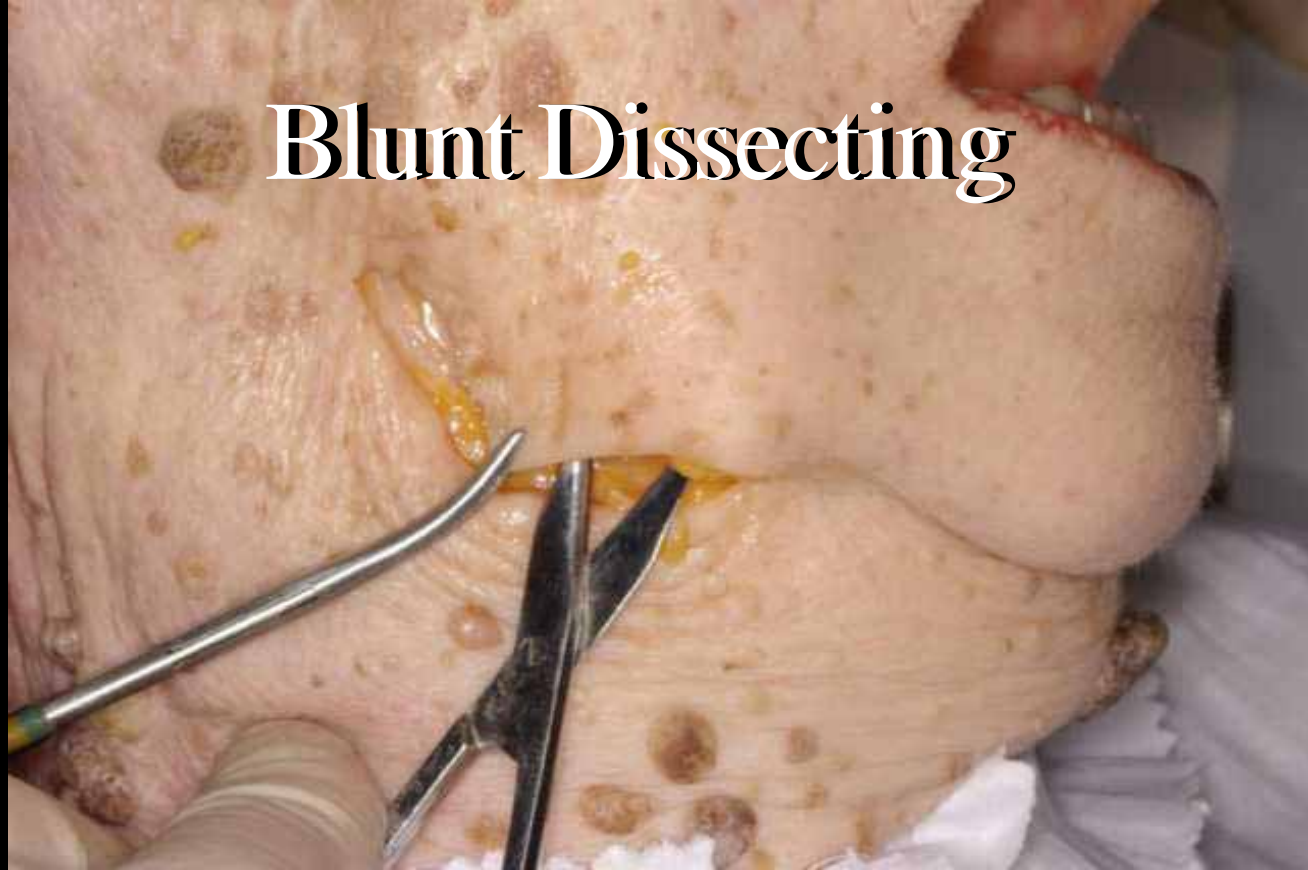

# Blunt Dissecting



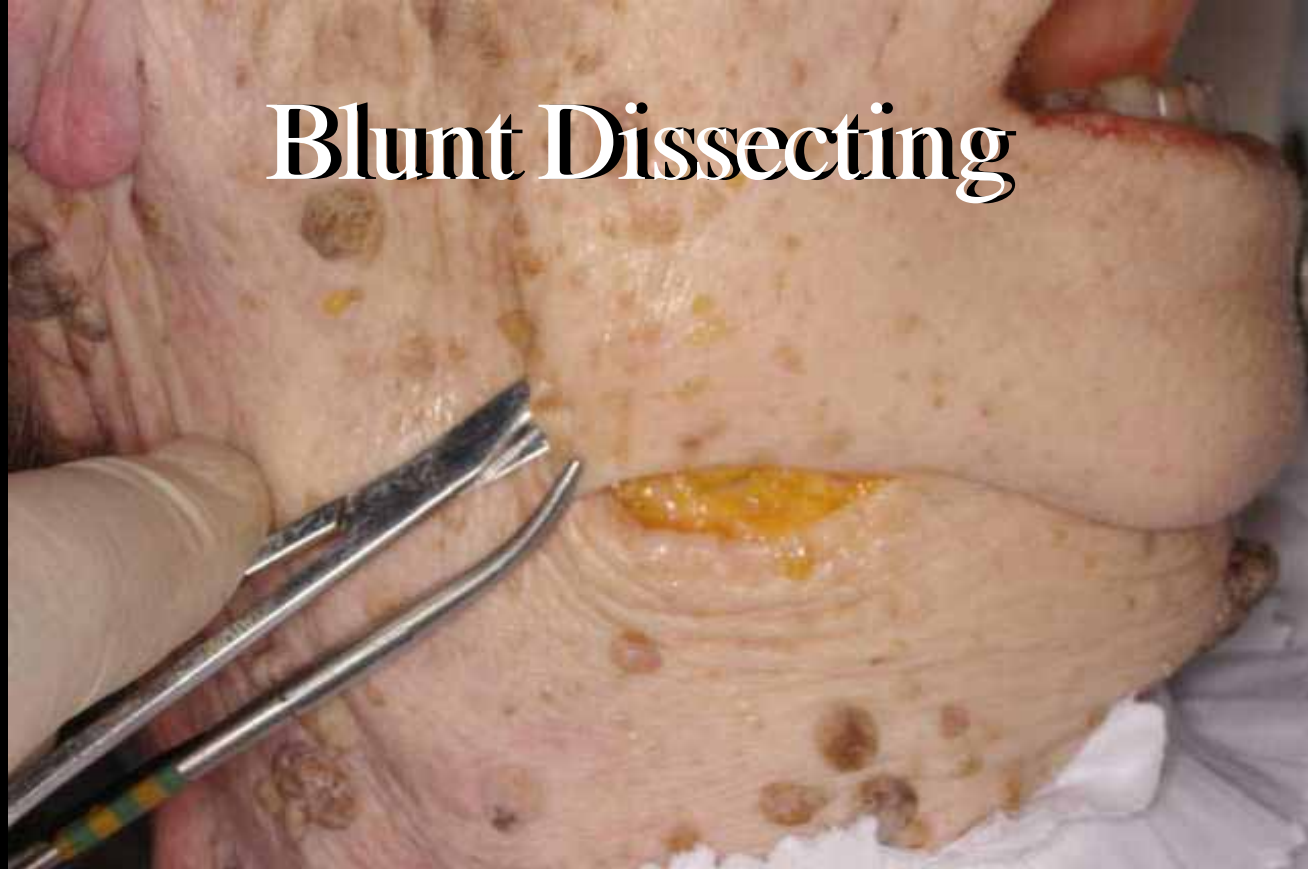

# Blunt Dissecting



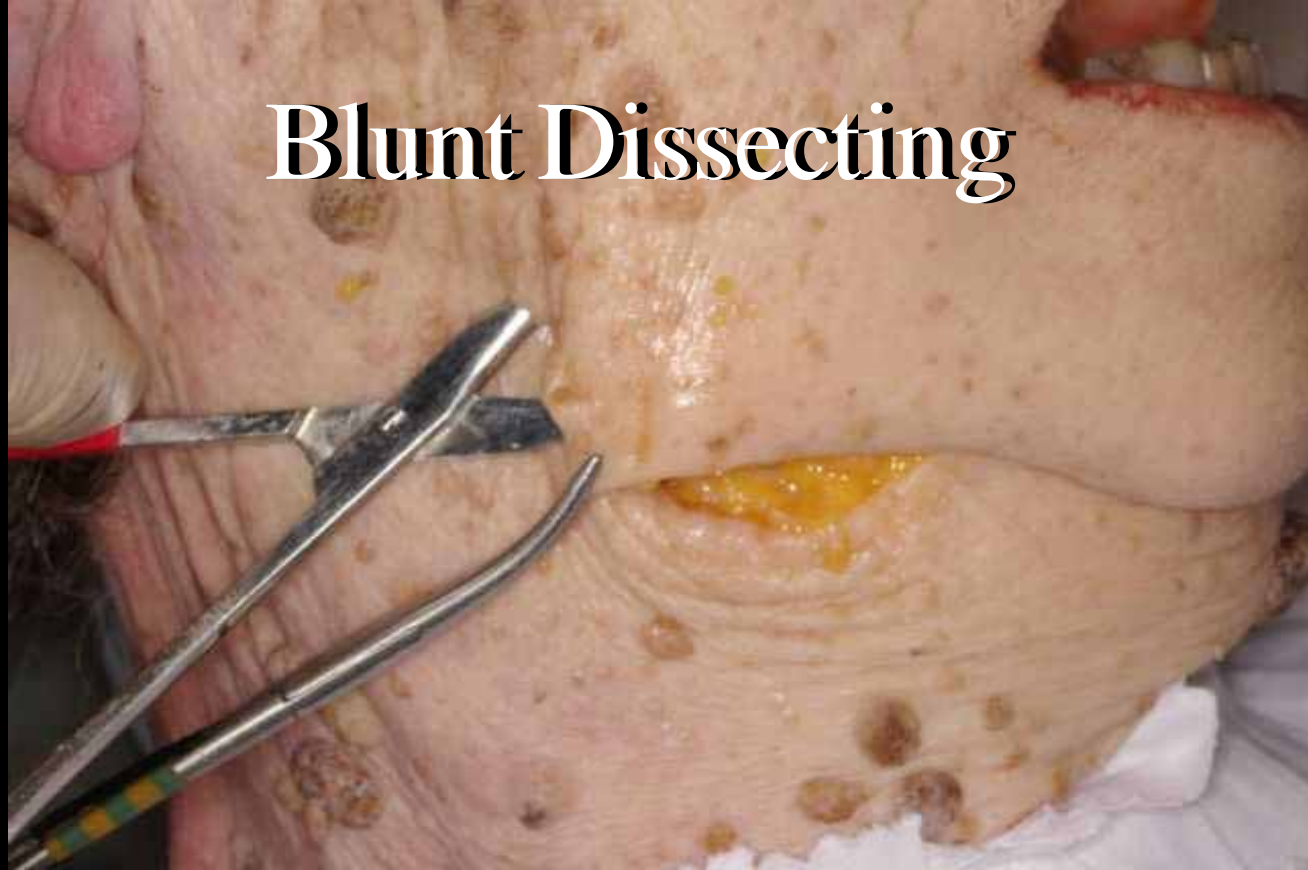

# Blunt Dissecting



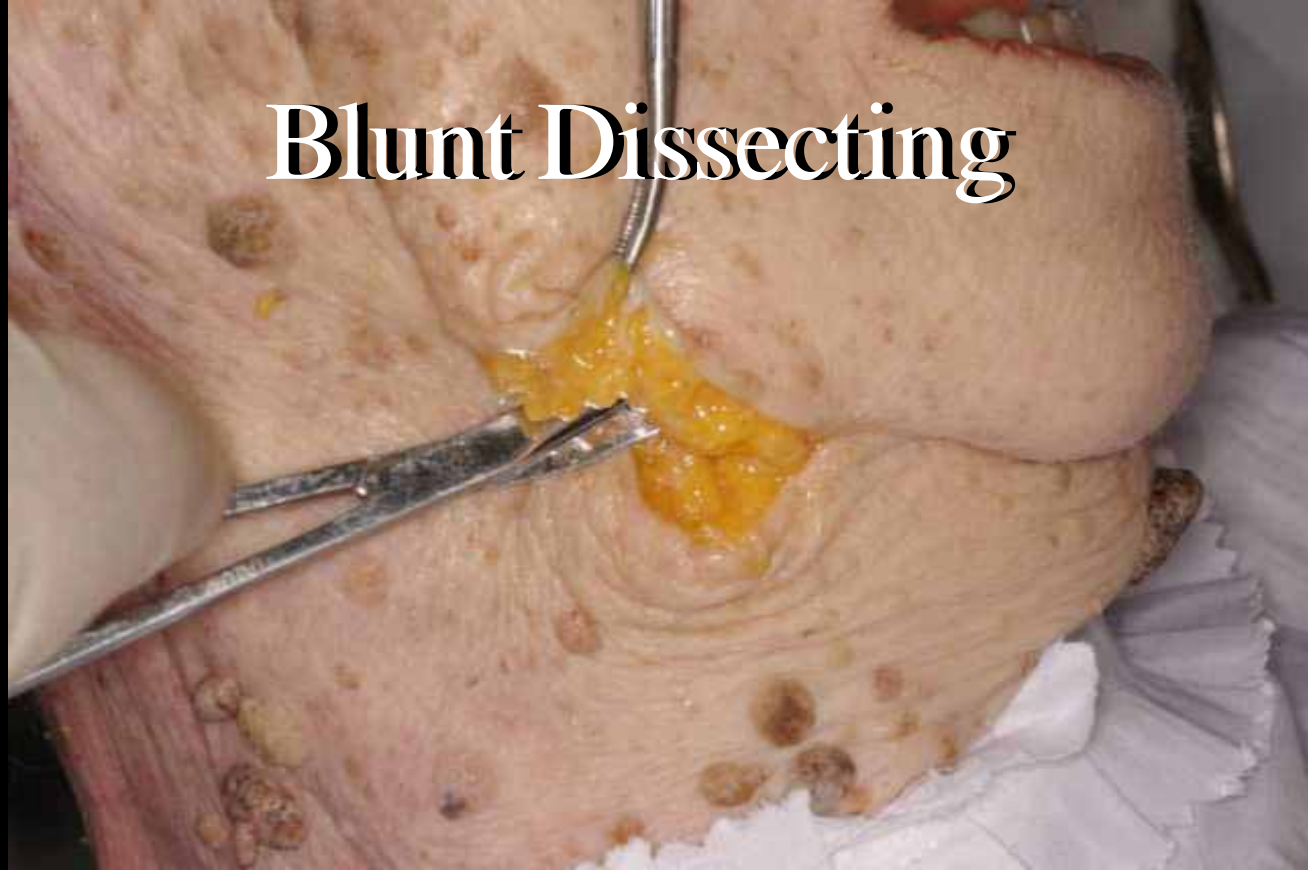

# Blunt Dissecting



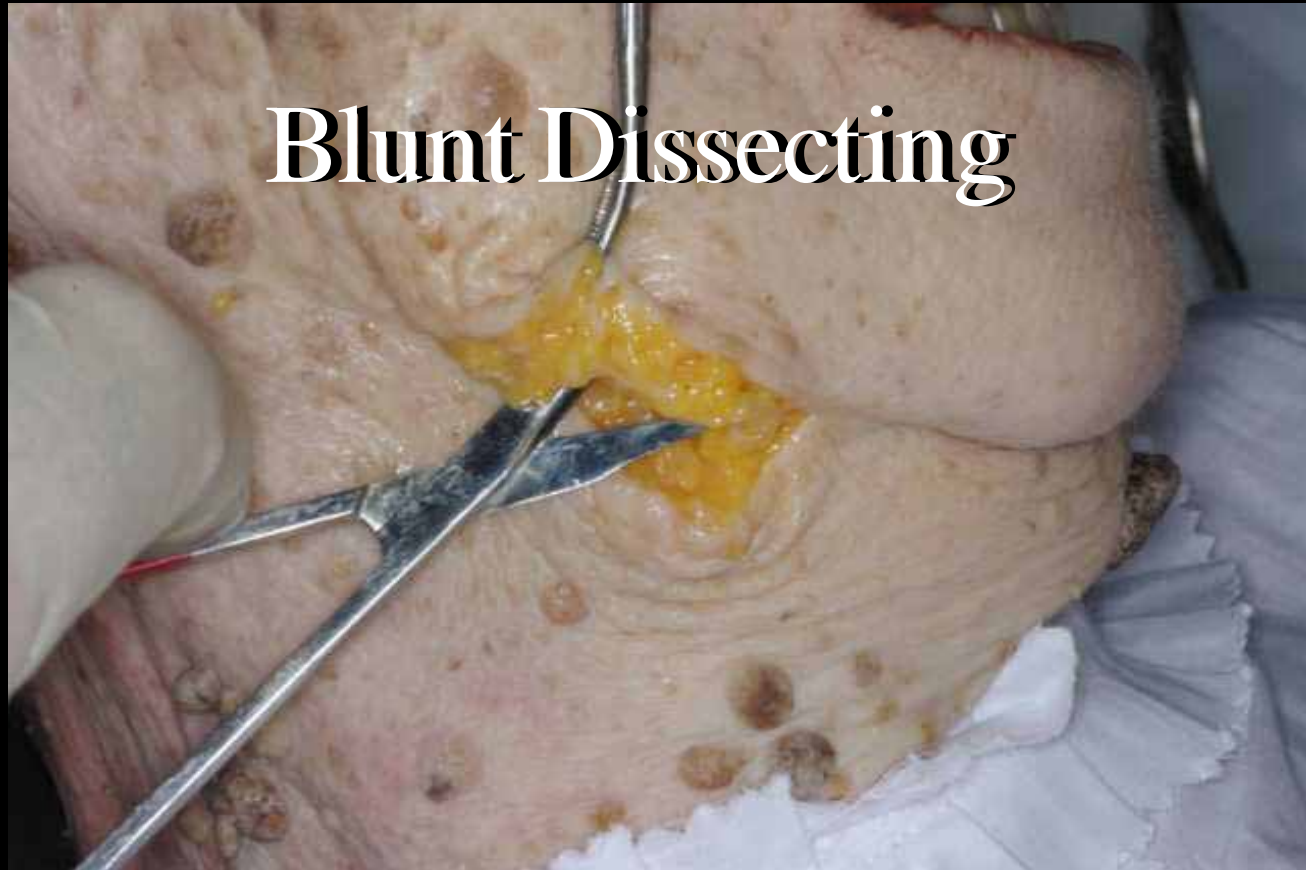

# Blunt Dissecting



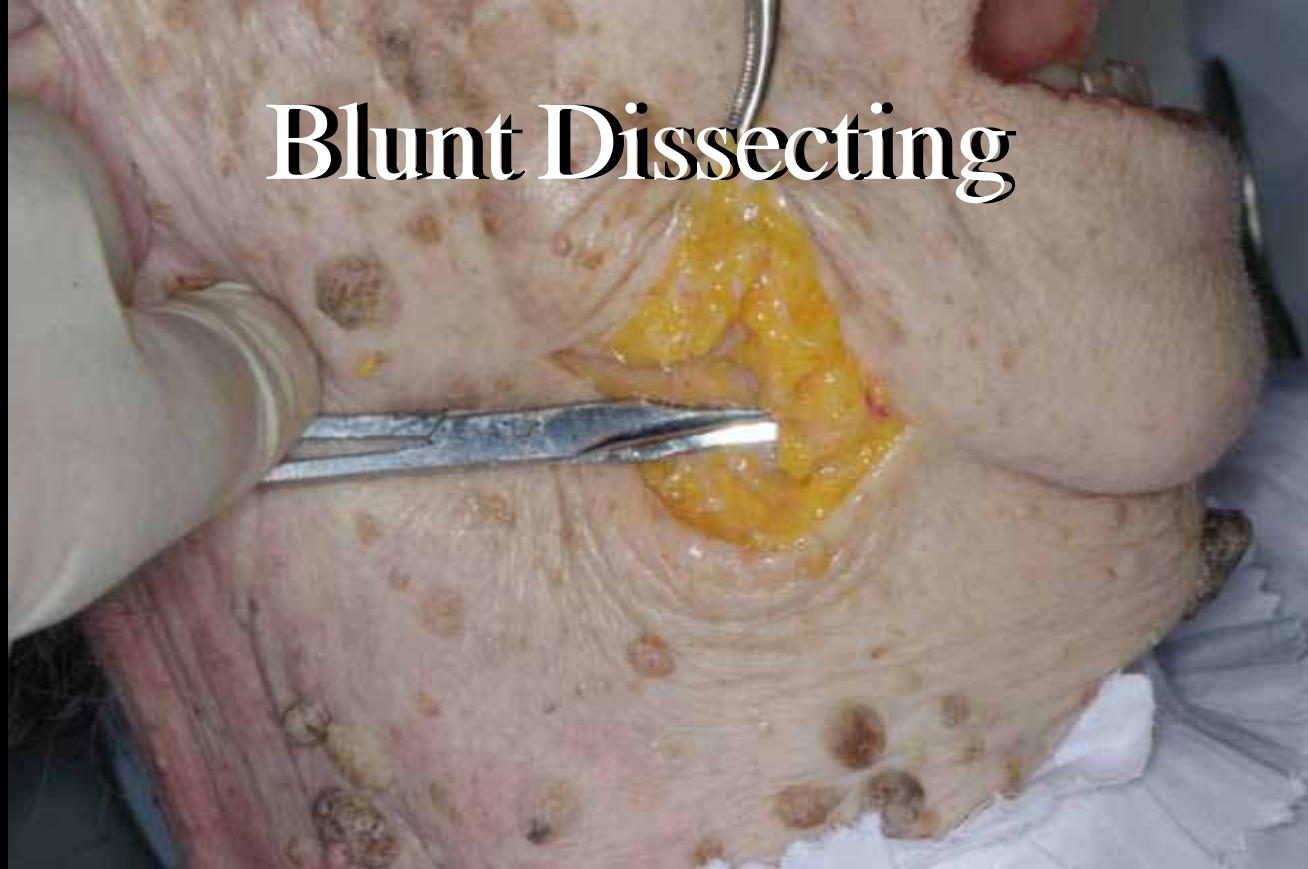

# Blunt Dissecting



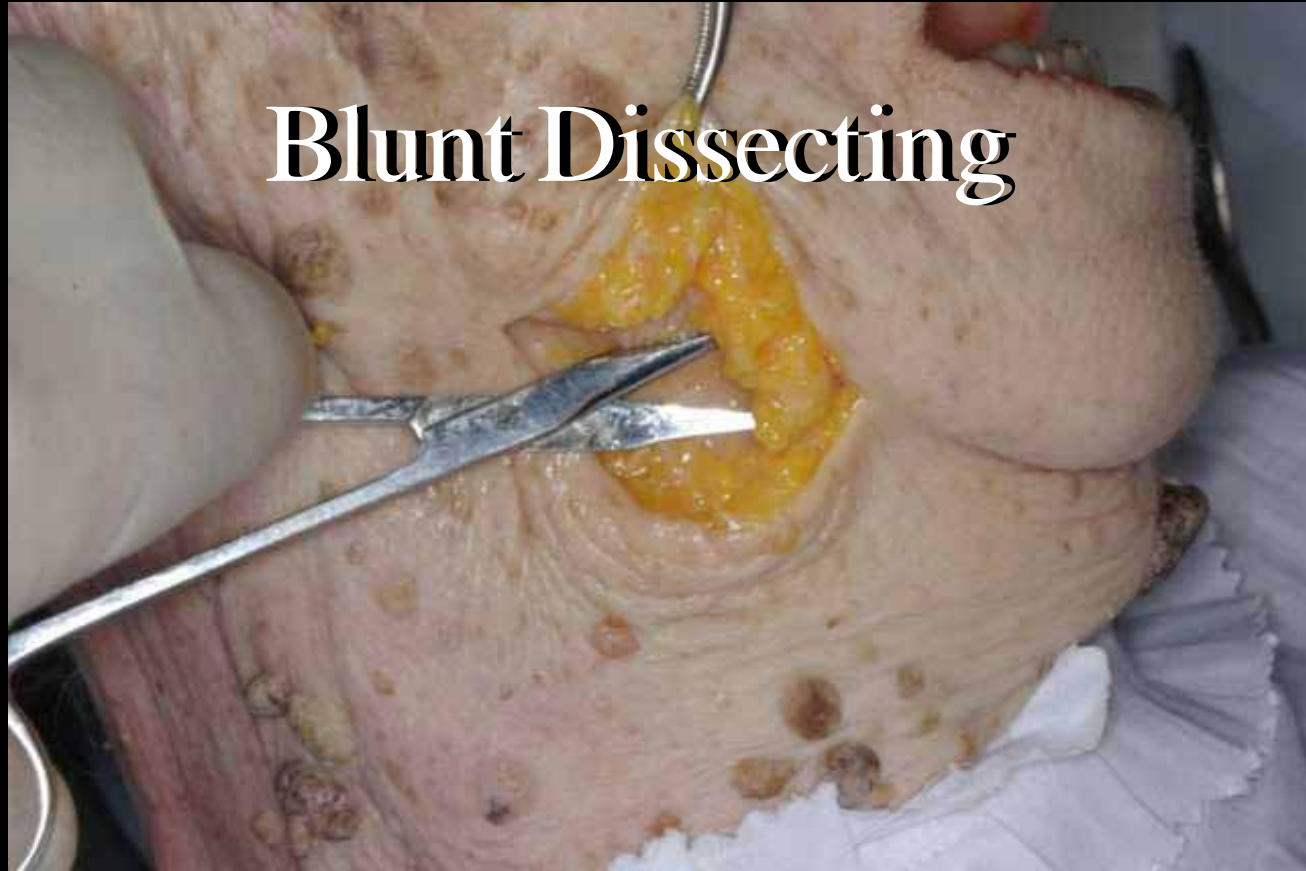

# Blunt Dissecting



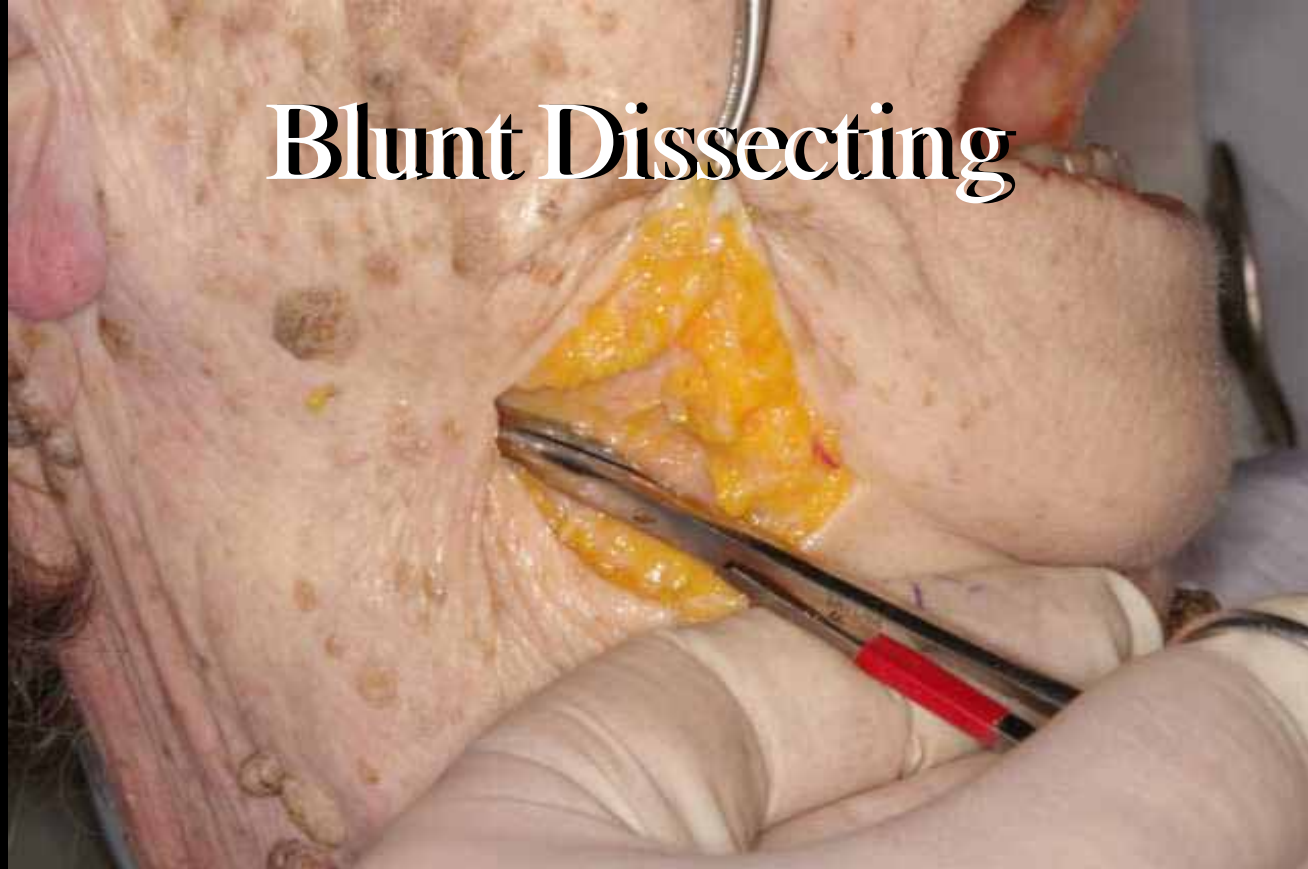

# Blunt Dissecting



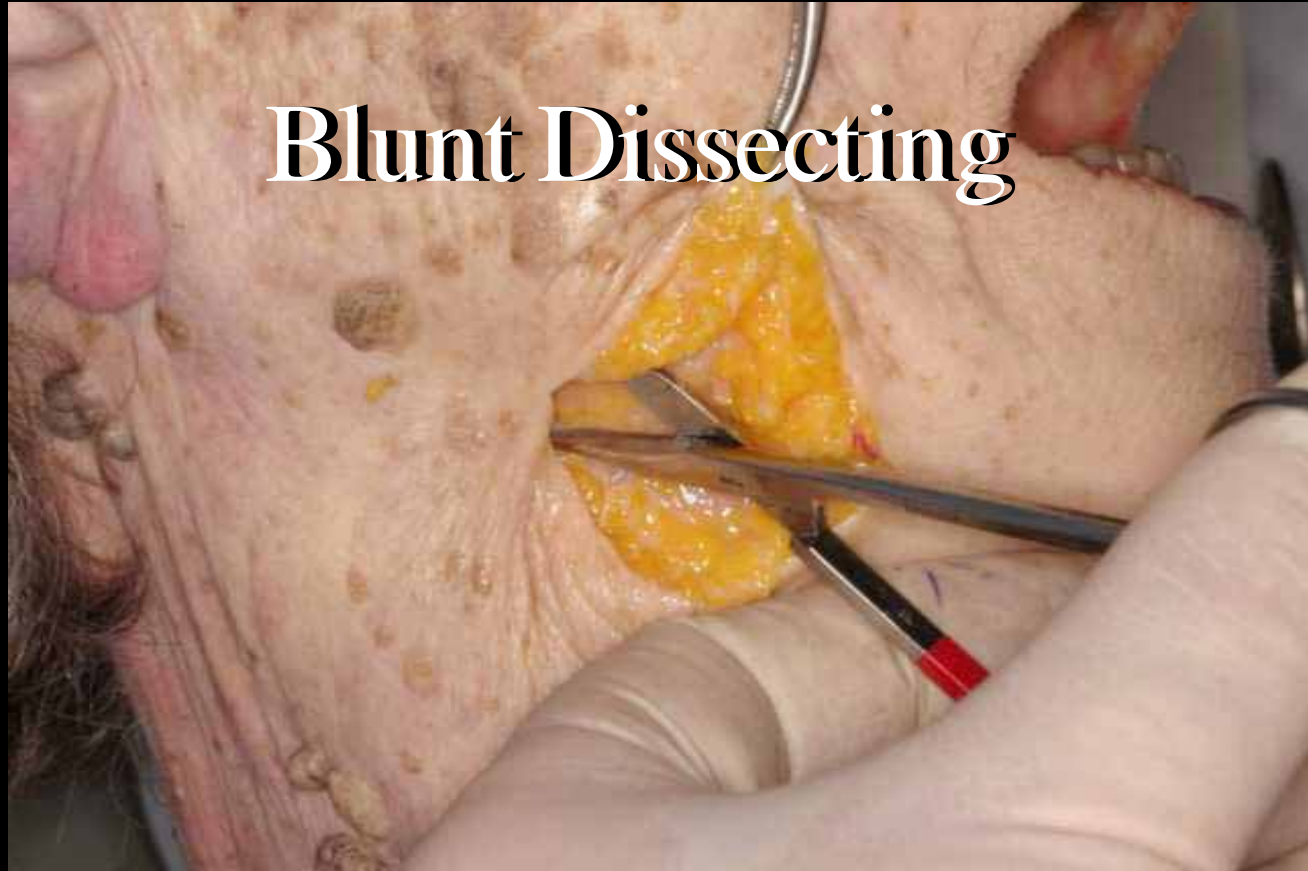

# Palpating the Facial Artery



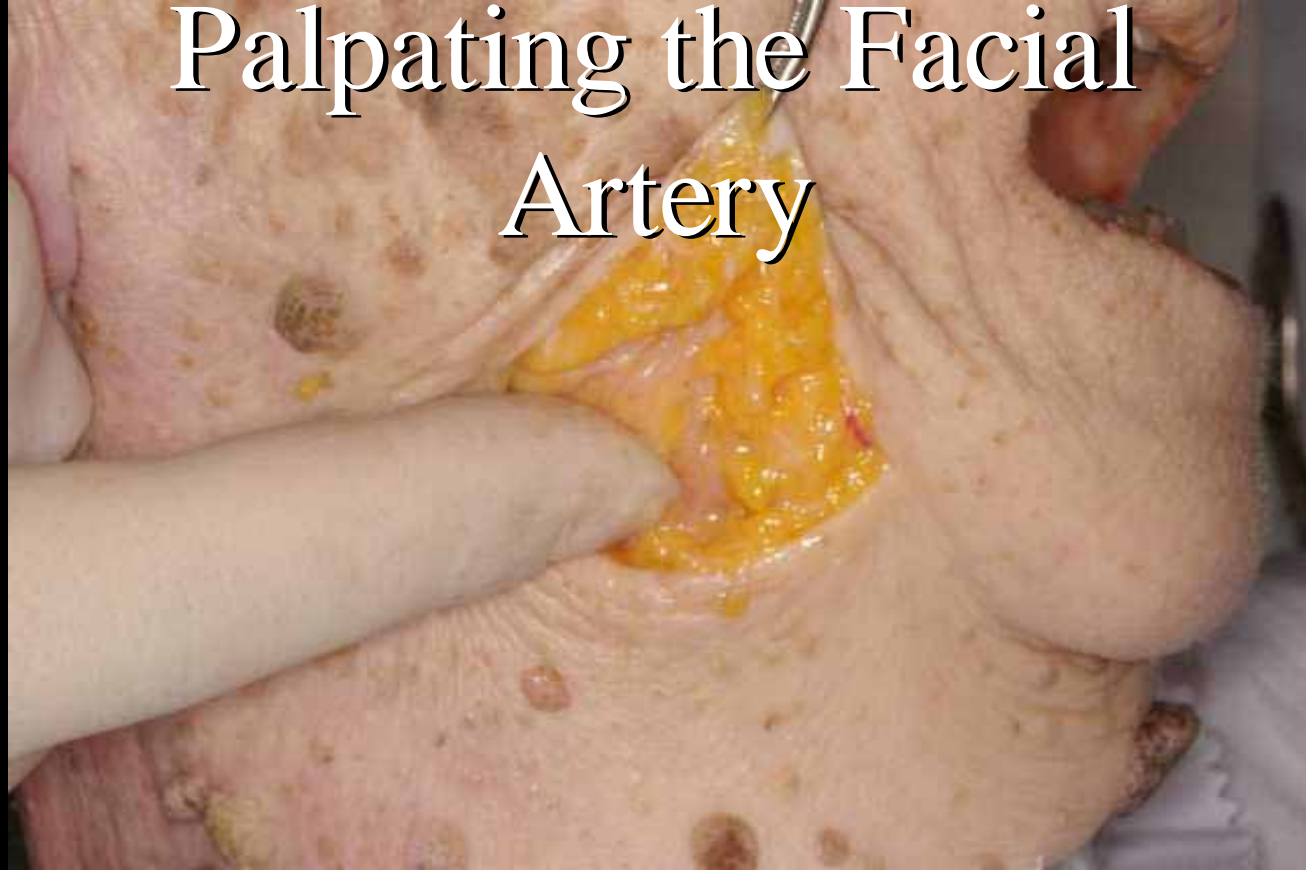

# Facial Artery

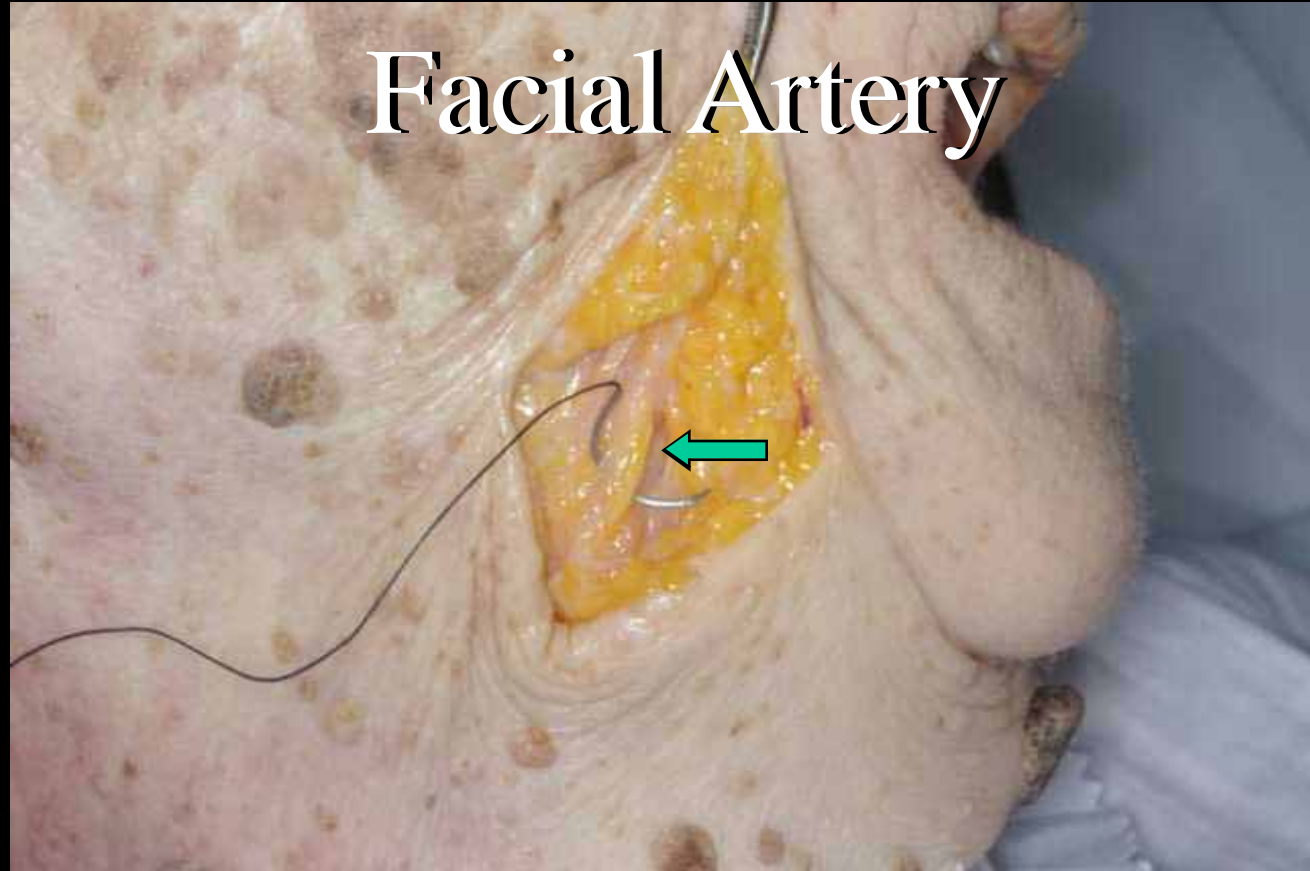

# Facial Artery



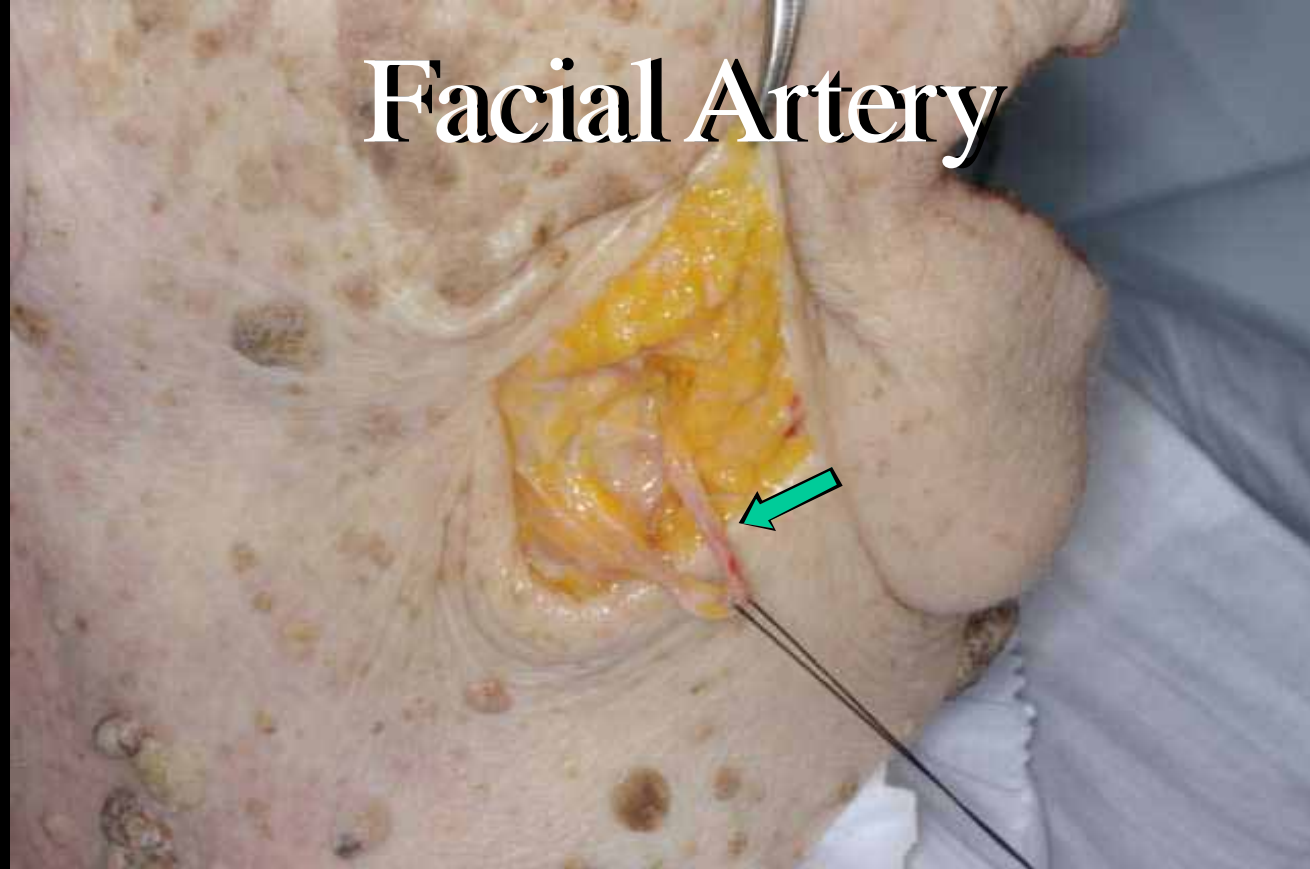

# Exposing the Facial Artery Intra-orally



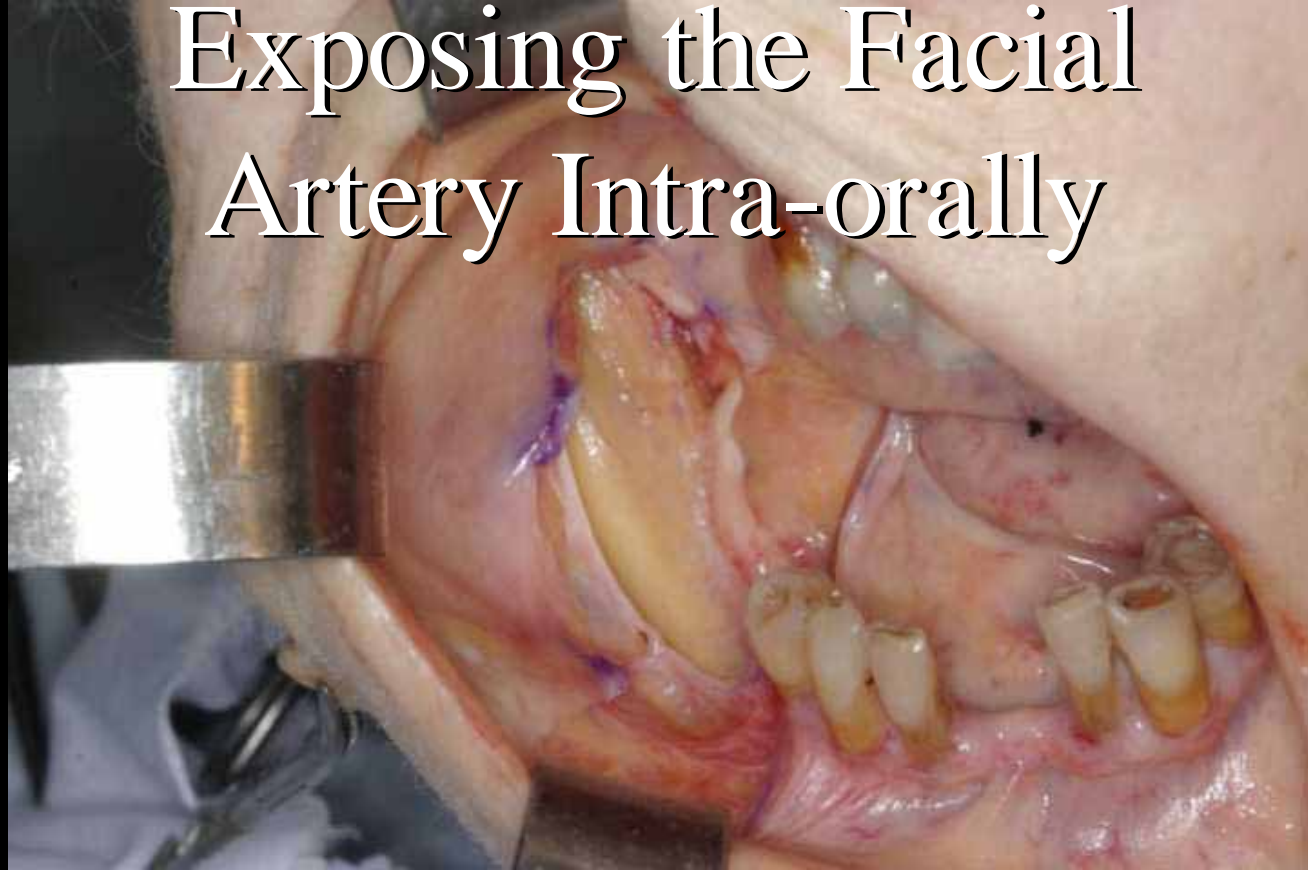

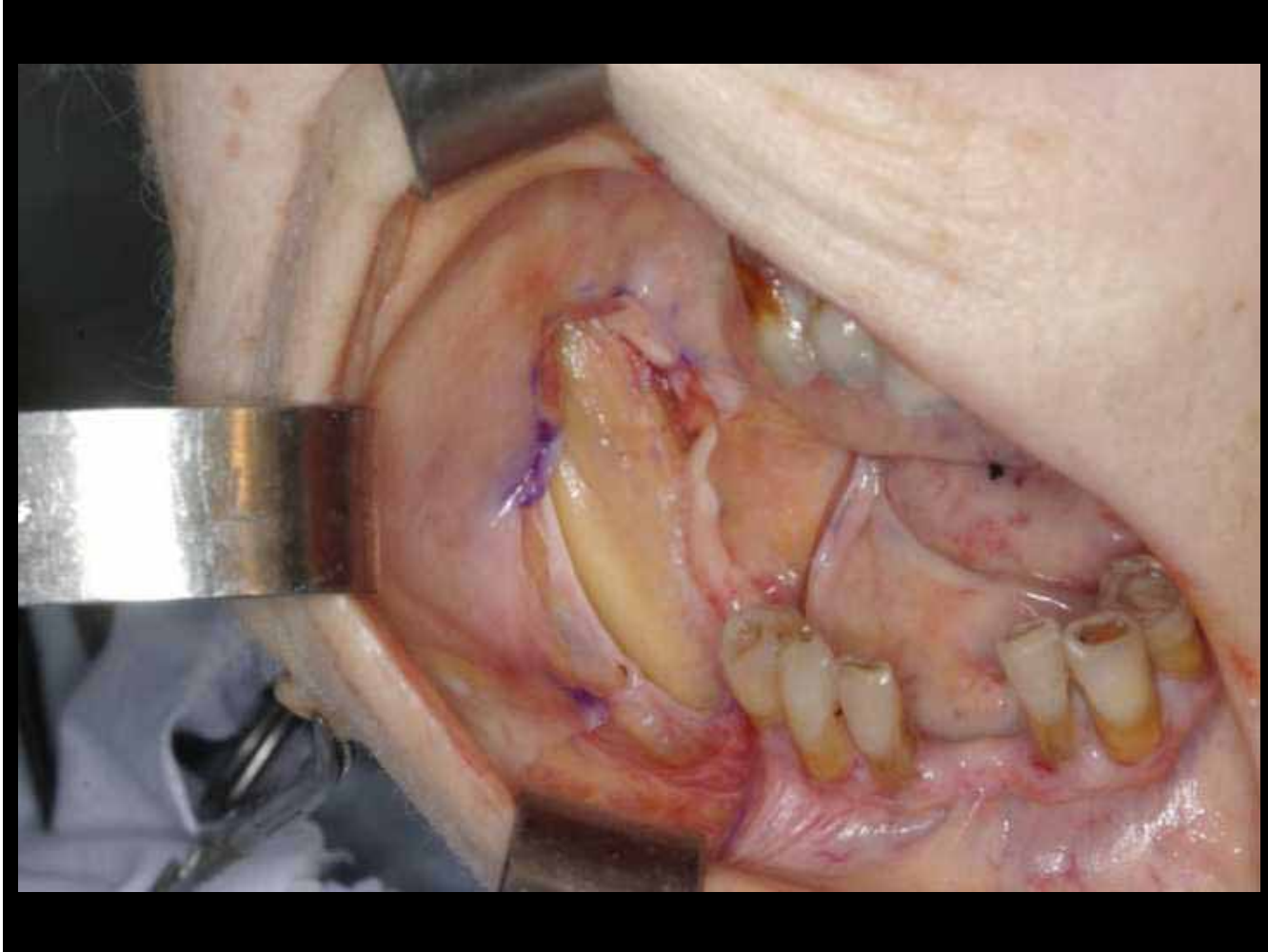

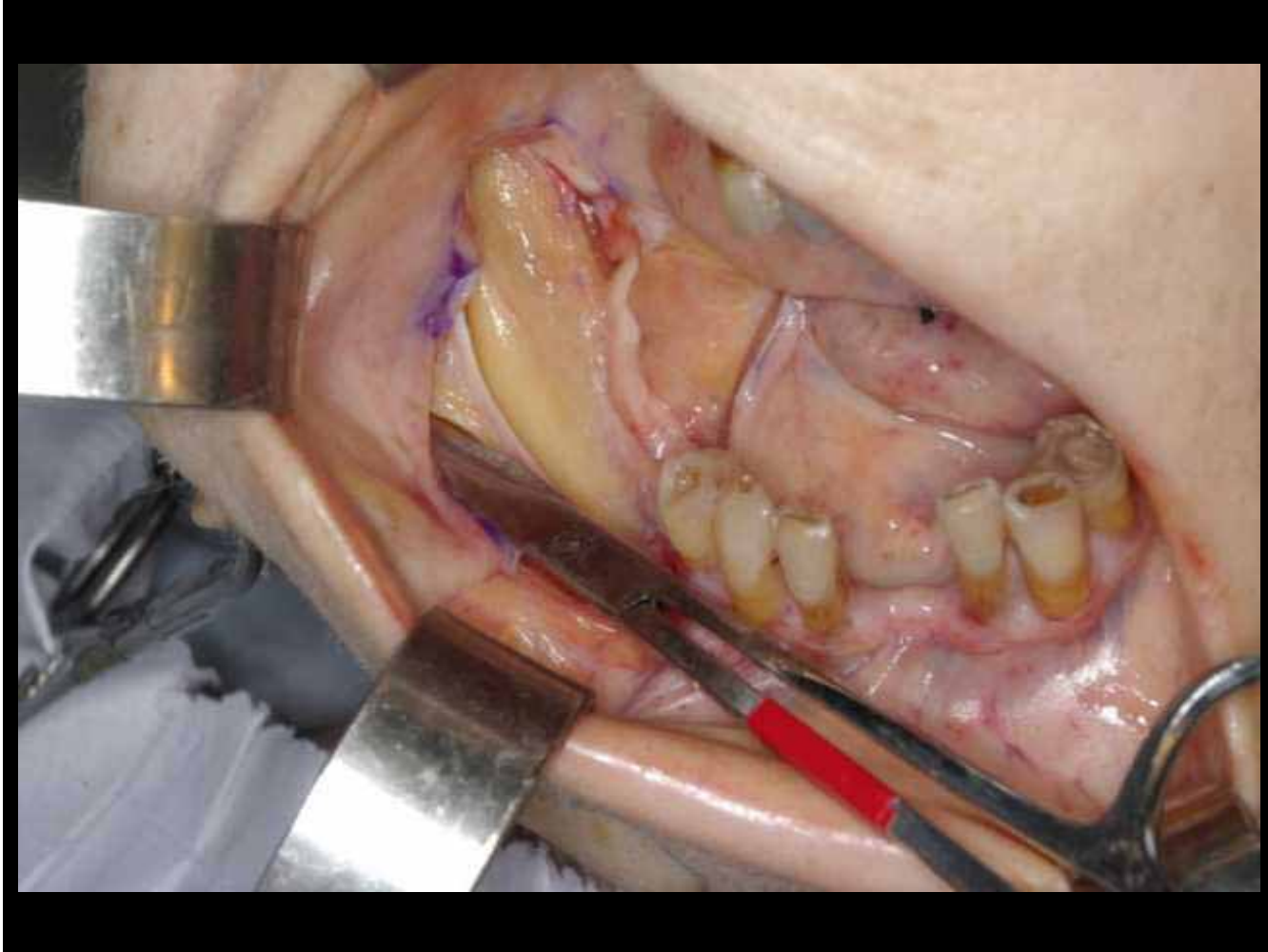

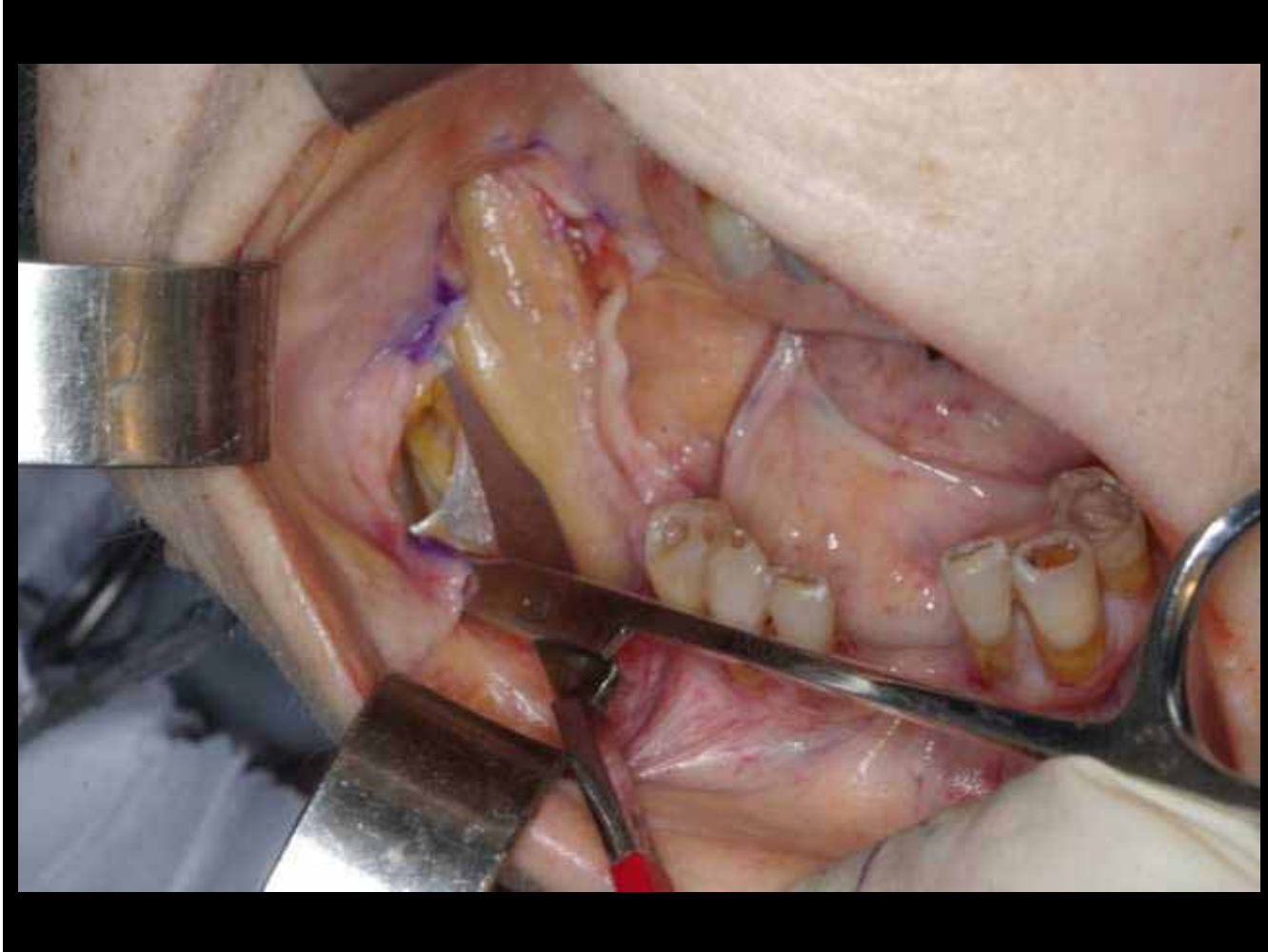

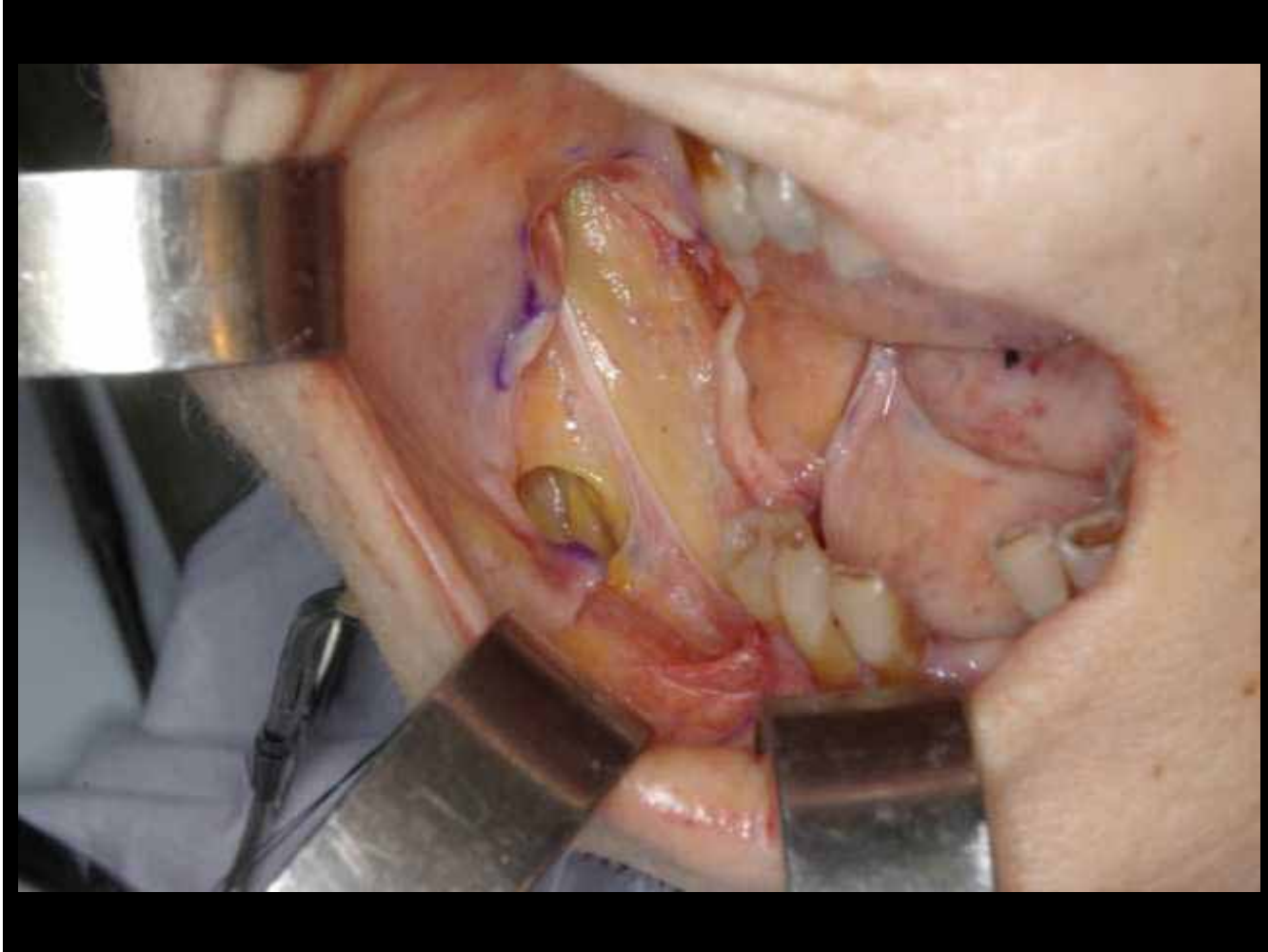

# Pulling the Facial Artery through

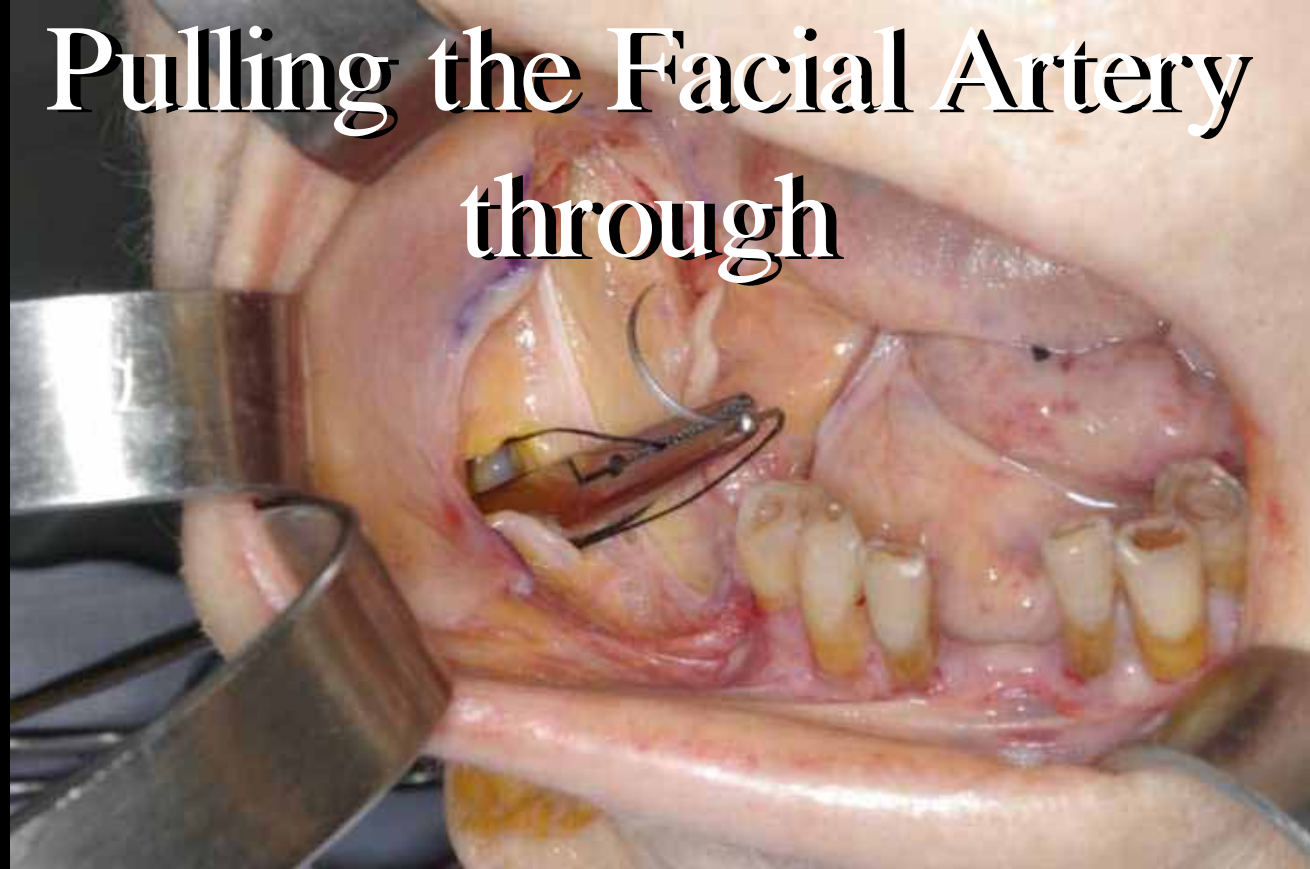

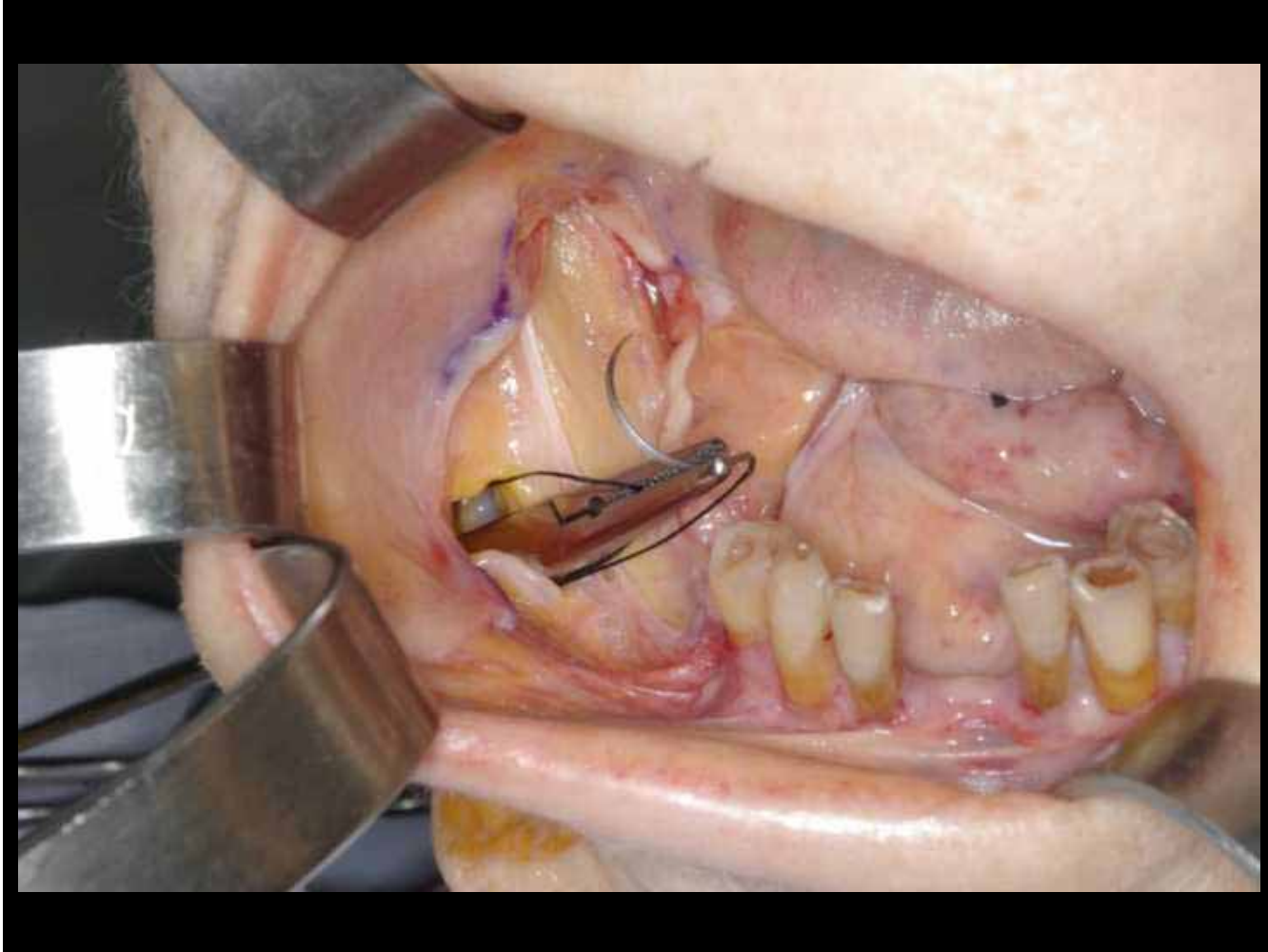

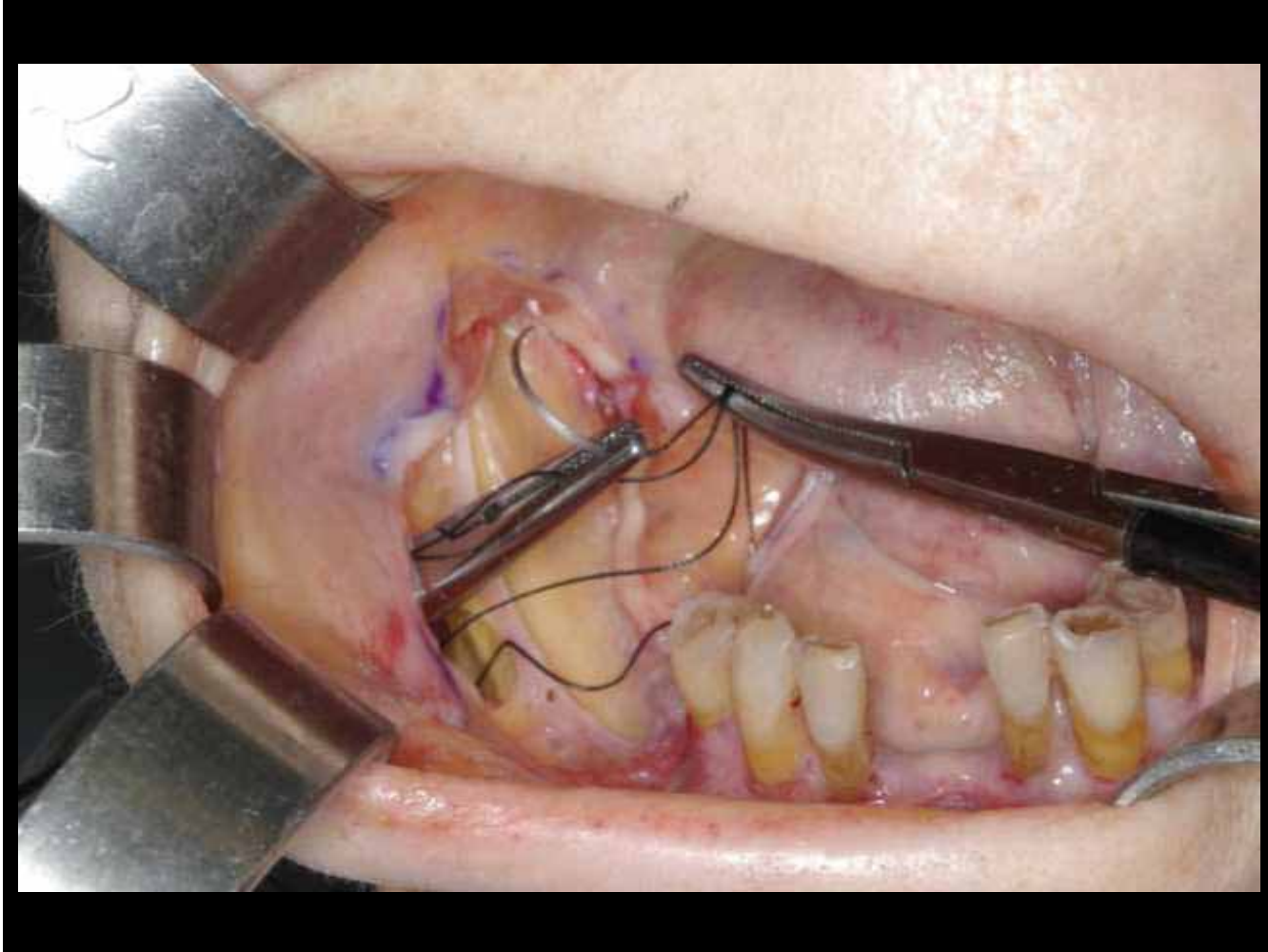

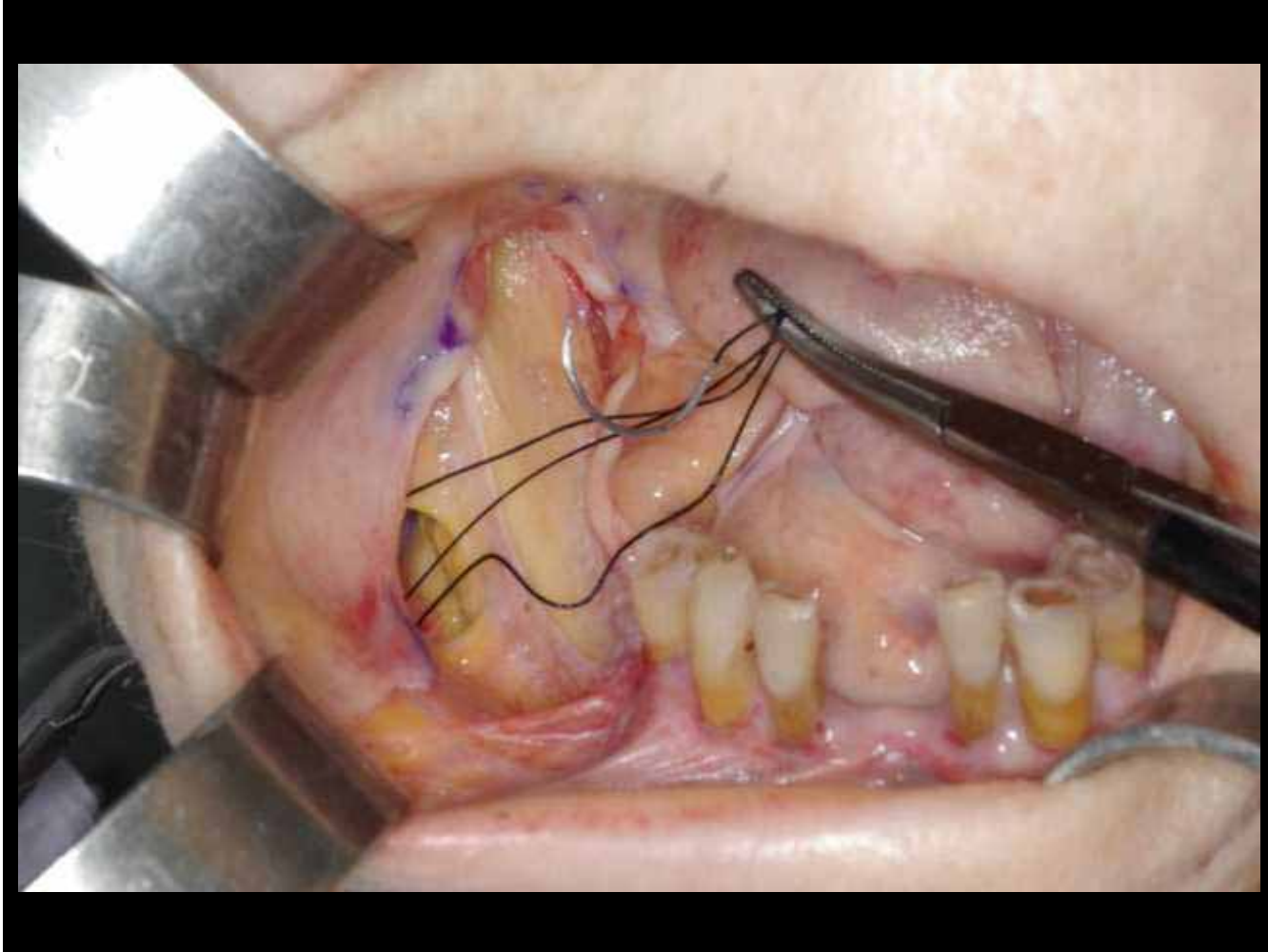

# Facial Artery



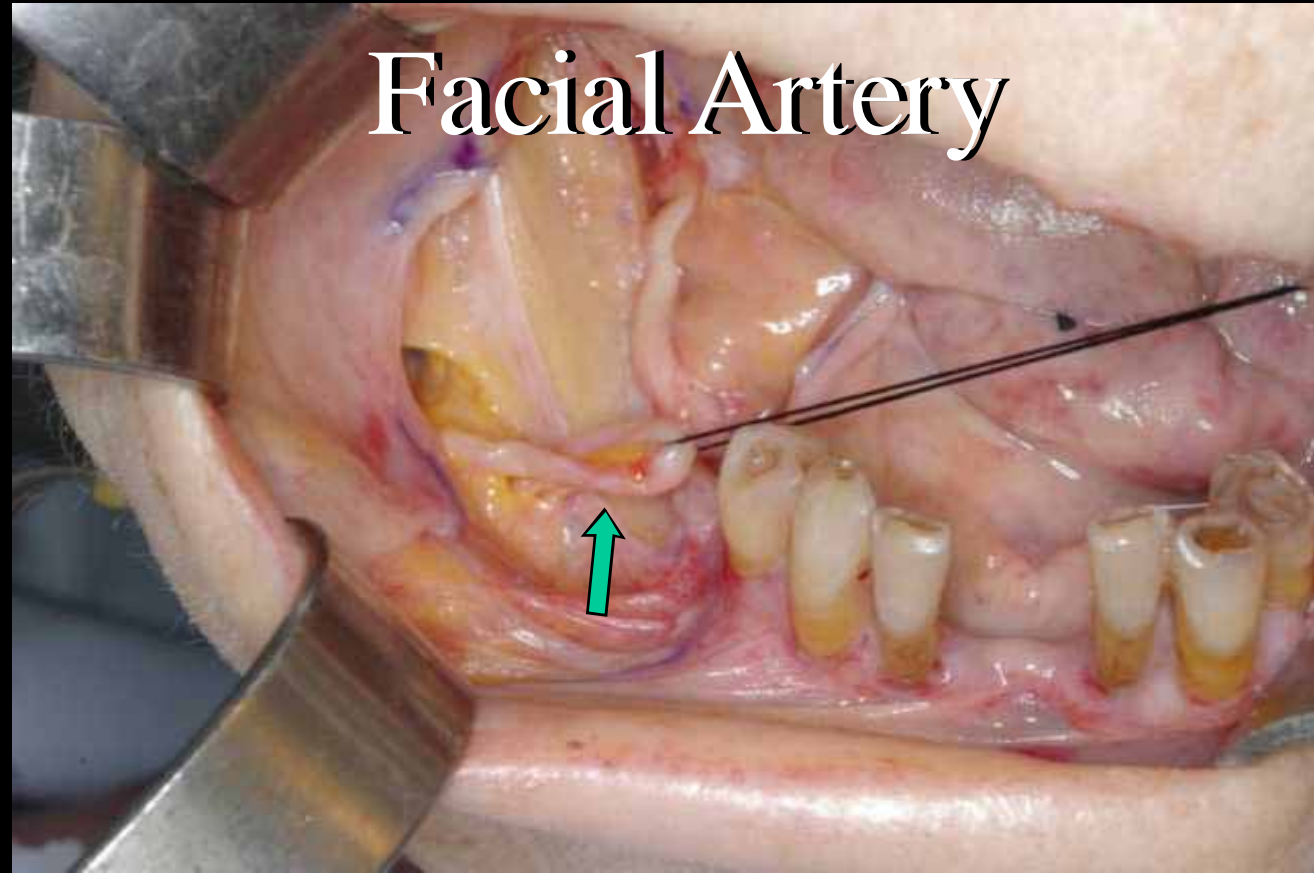

# Facial Artery



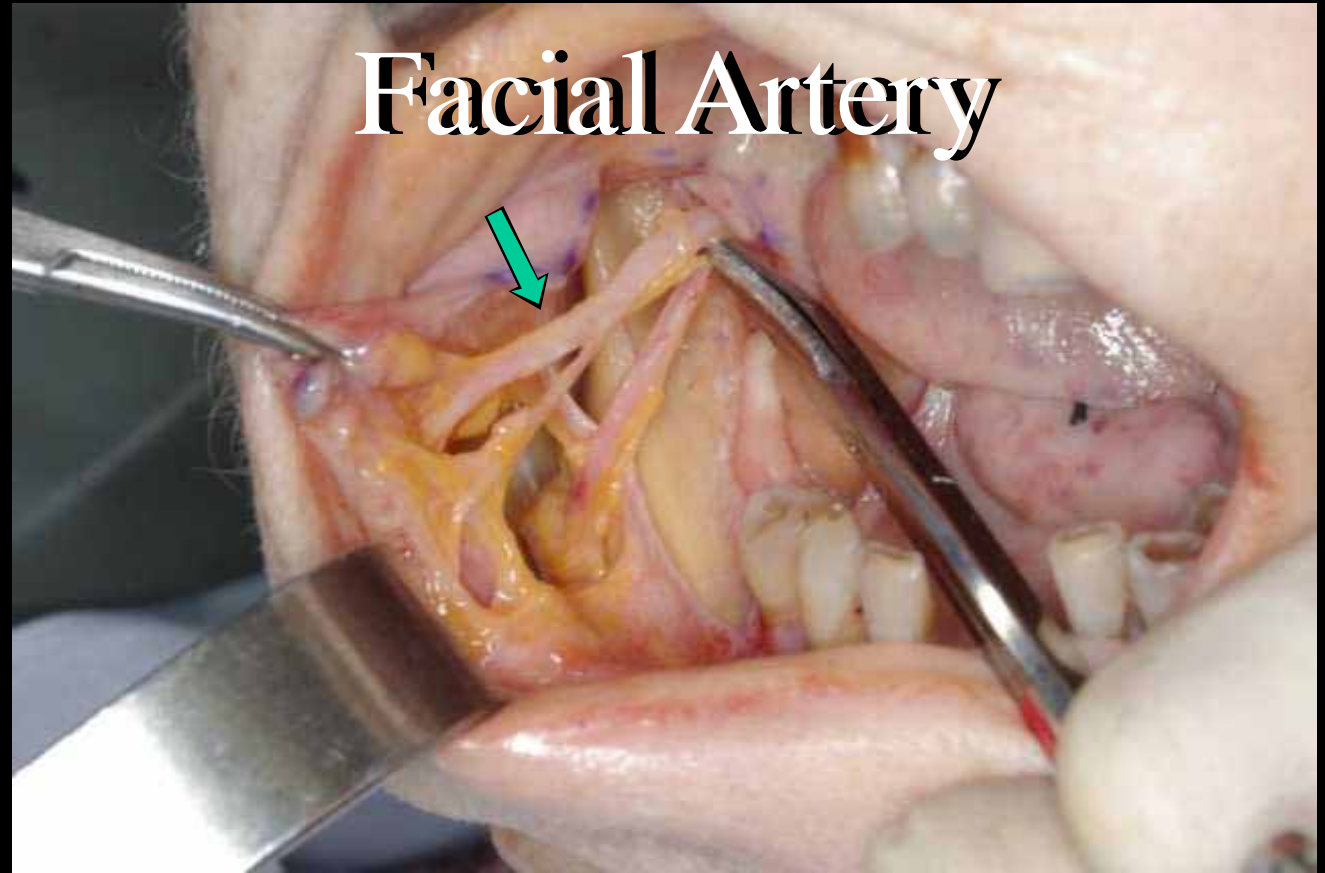

# Facial Artery



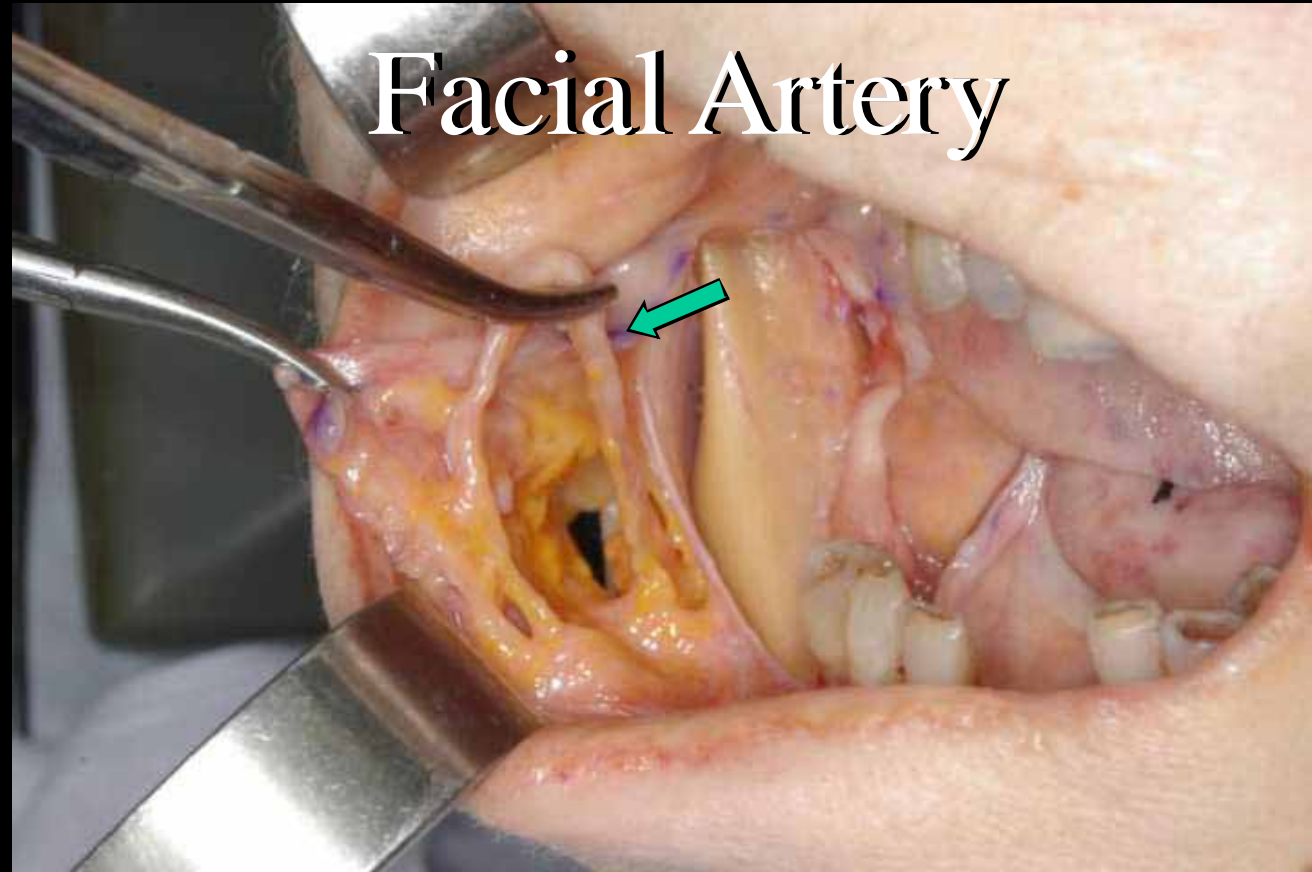

# Suturing the Facial Artery



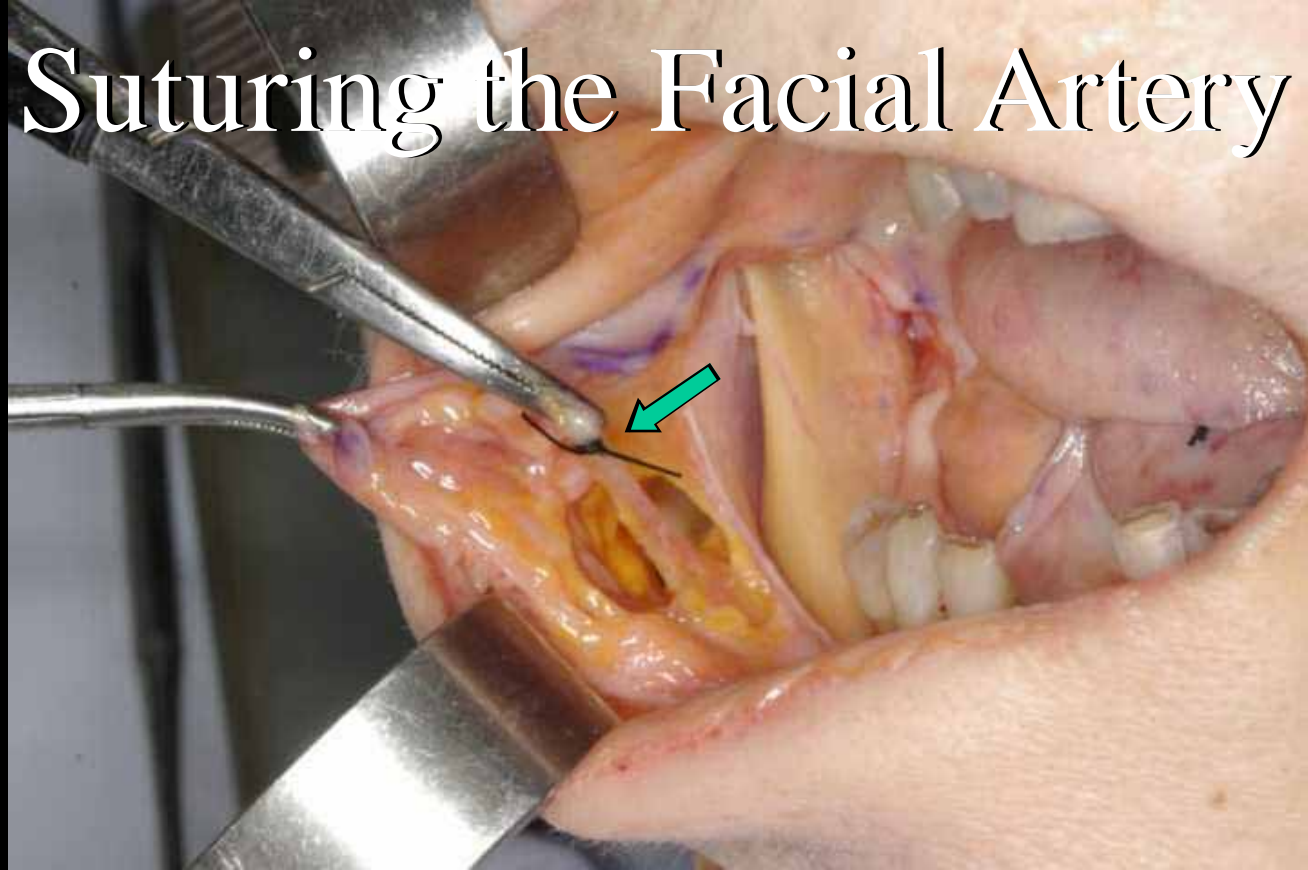

# Another Example



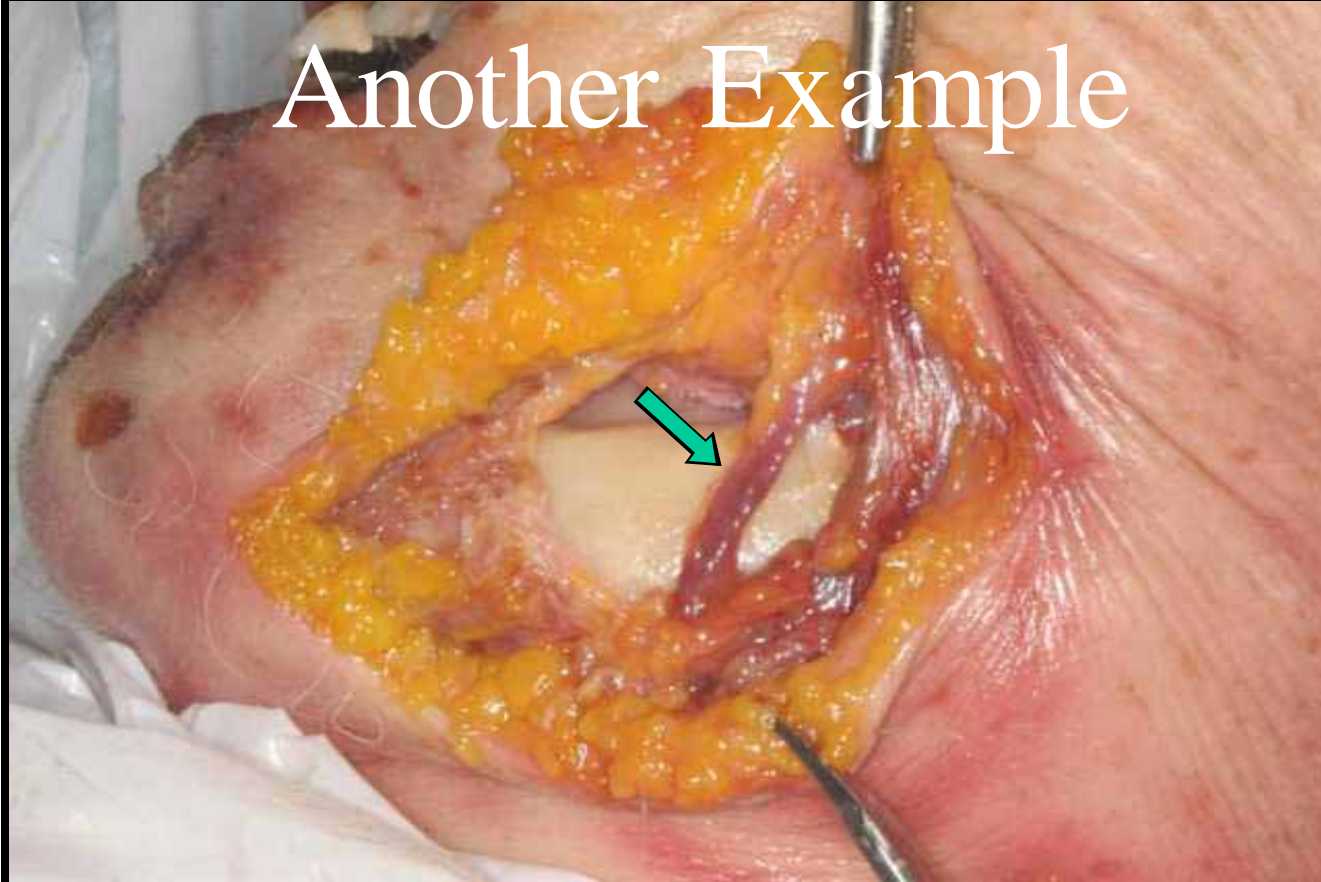

# Another Example



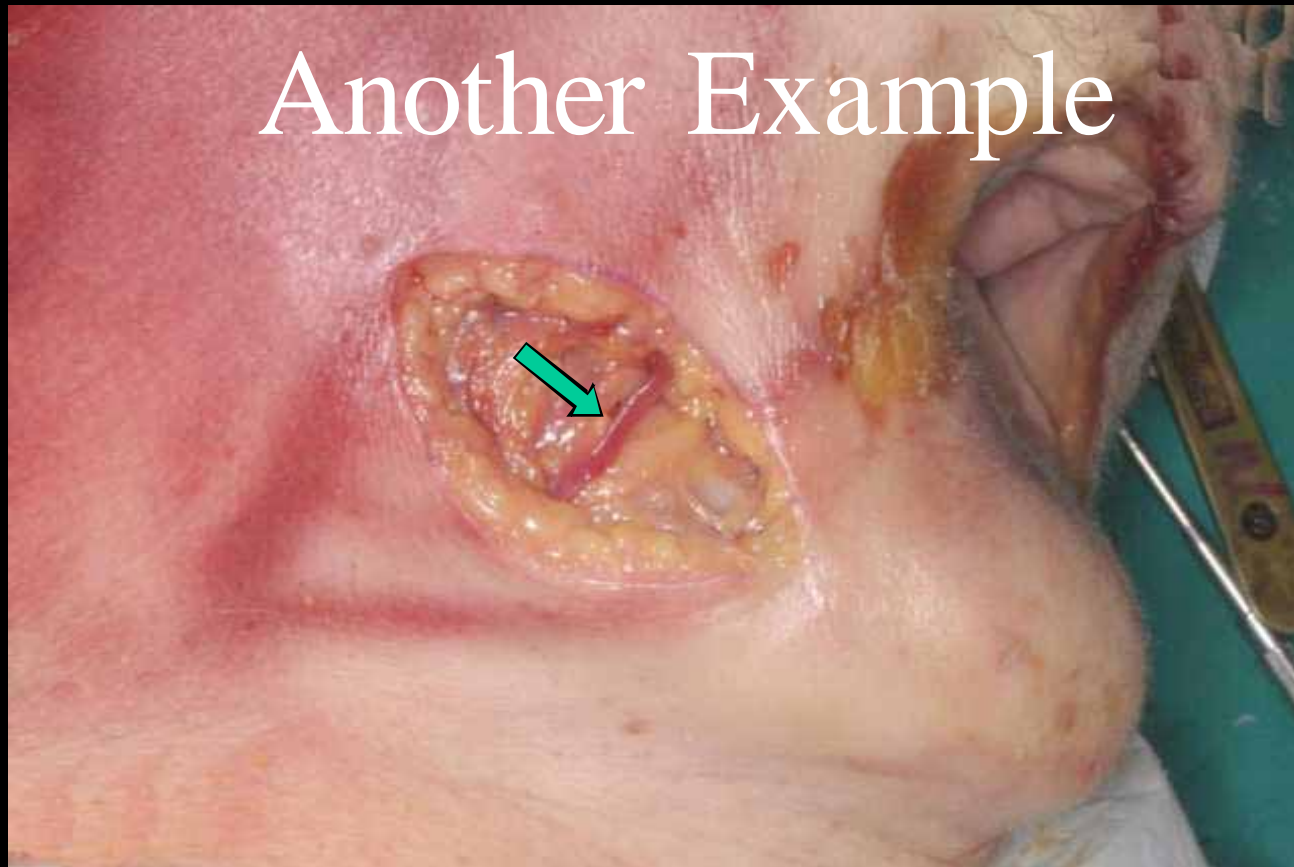

# Another Example

