Menu

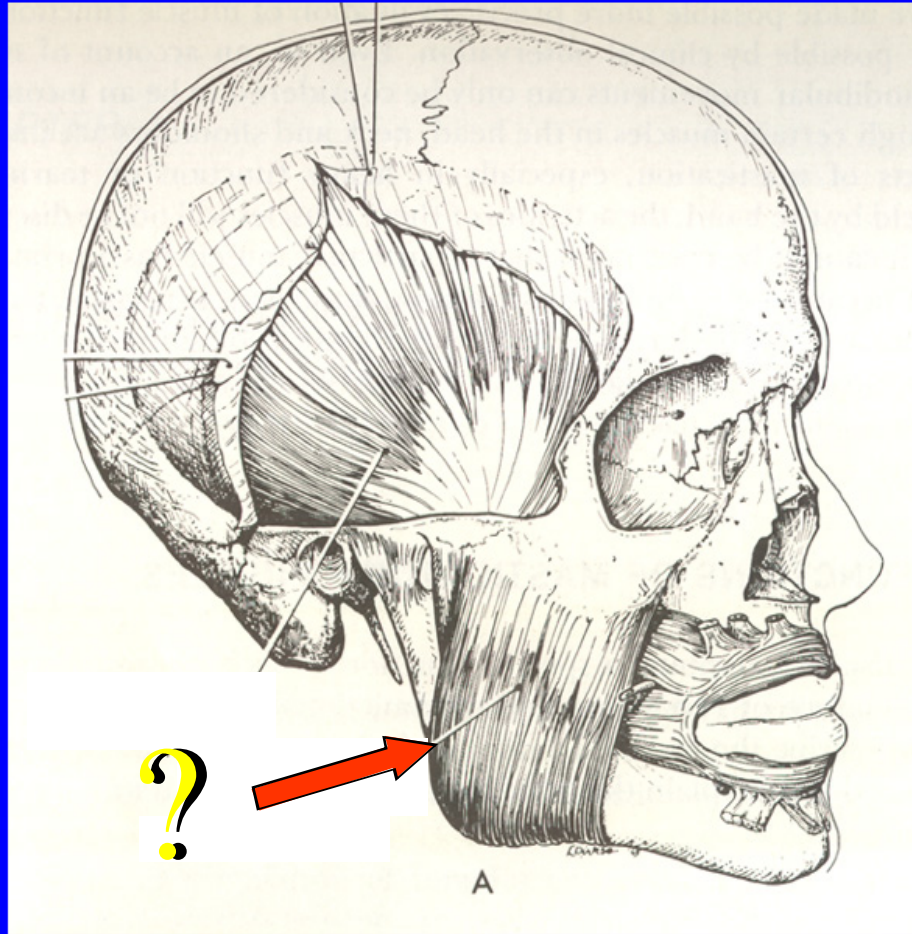

Menu

# Masseter Muscle



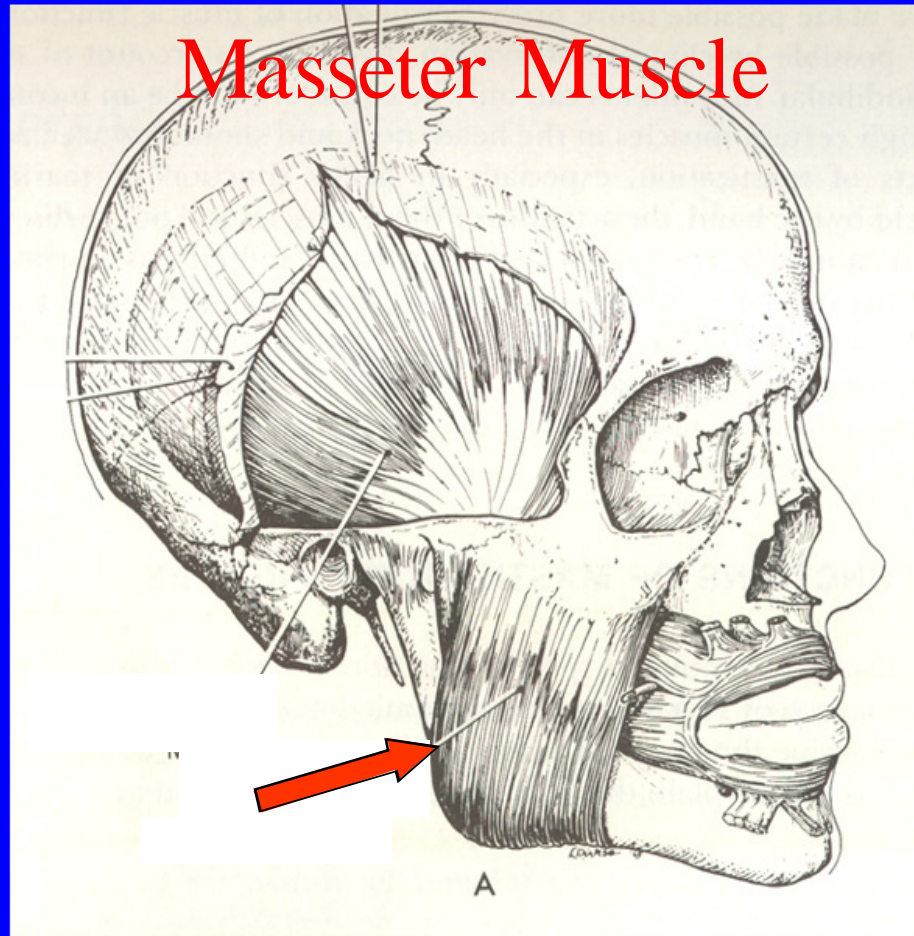

Menu

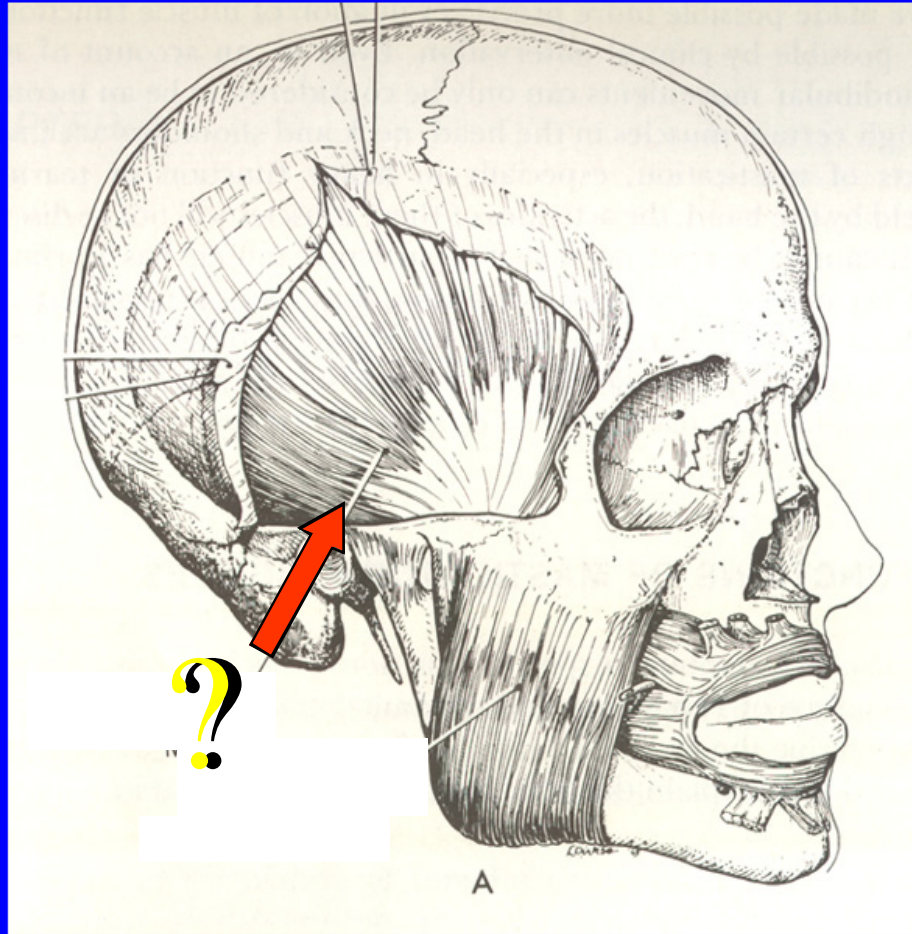

Menu

# Temporalis Muscle



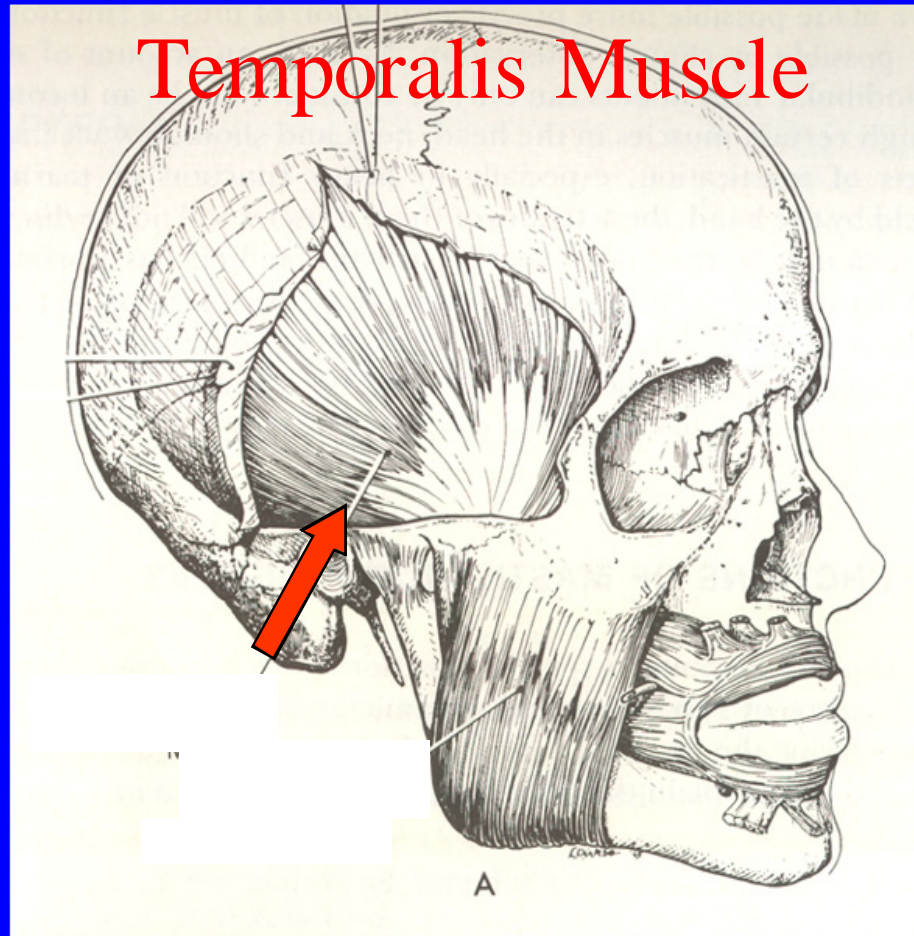

Menu

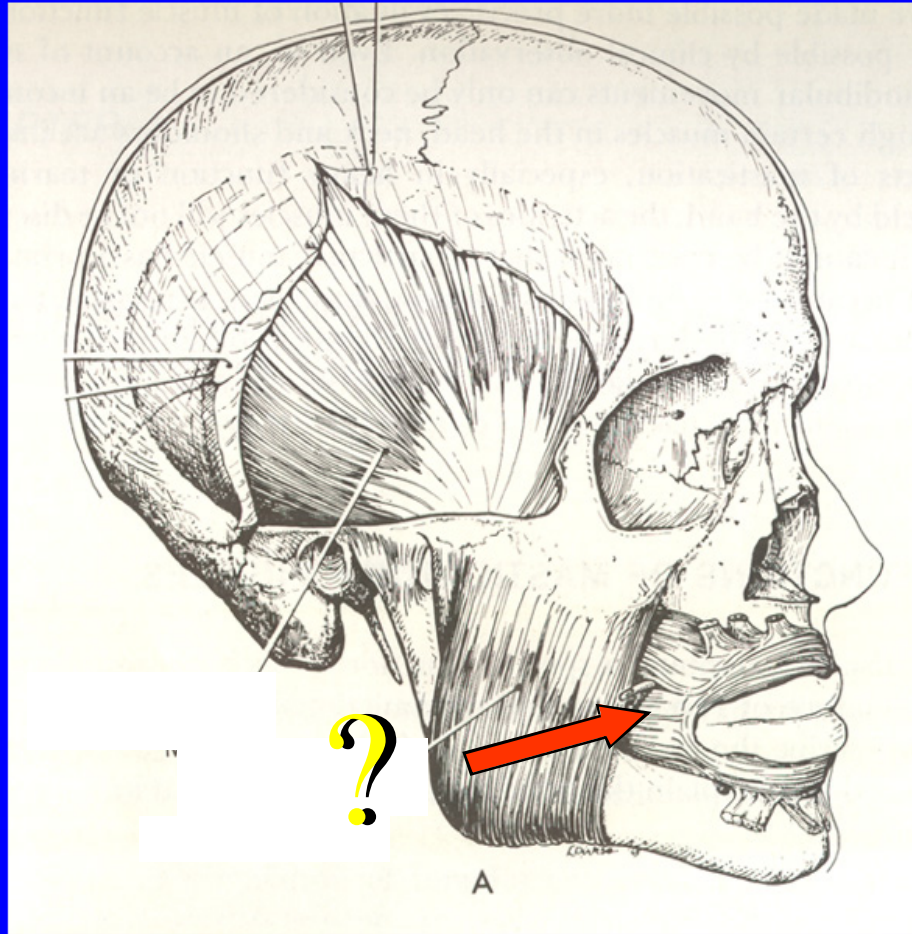

Menu

# Buccinator Muscle



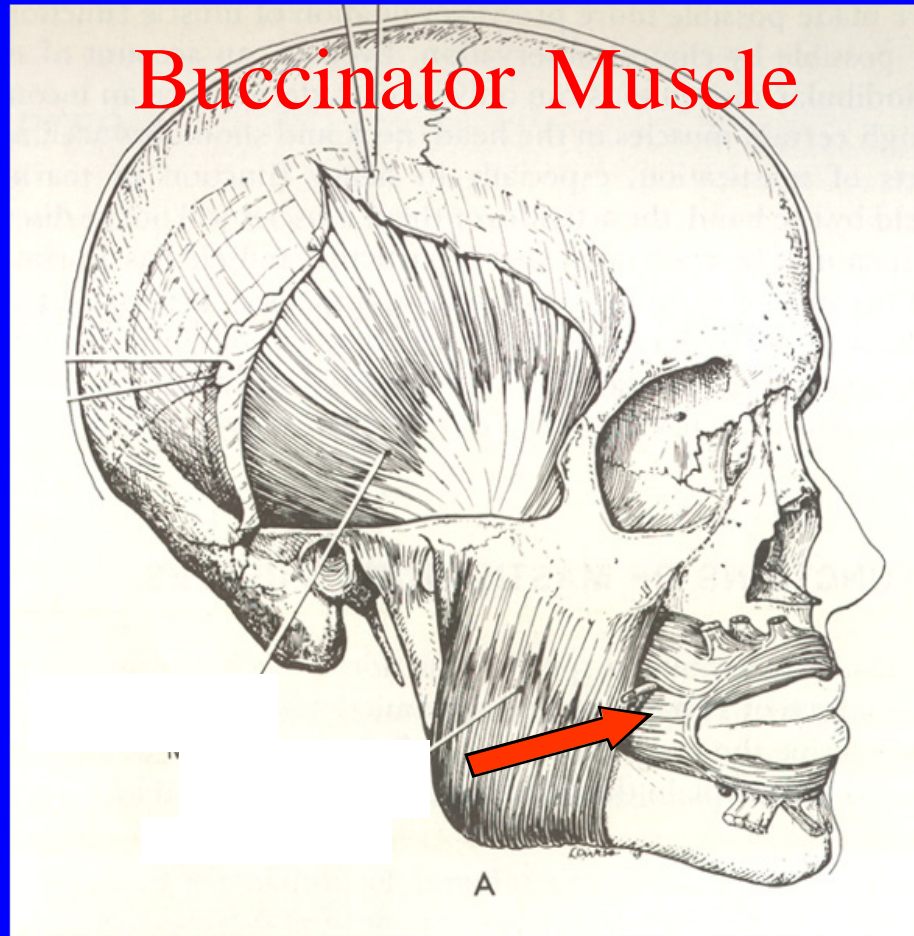

Menu

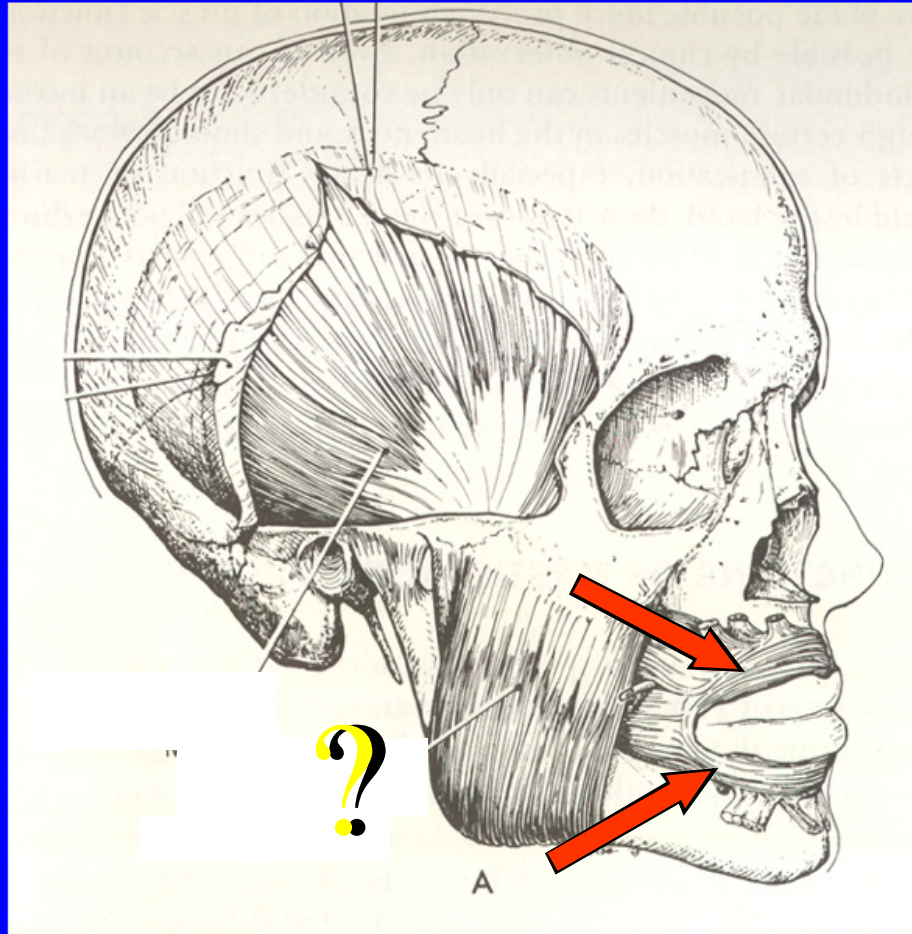

Menu

# Orbicularis Oris Muscle



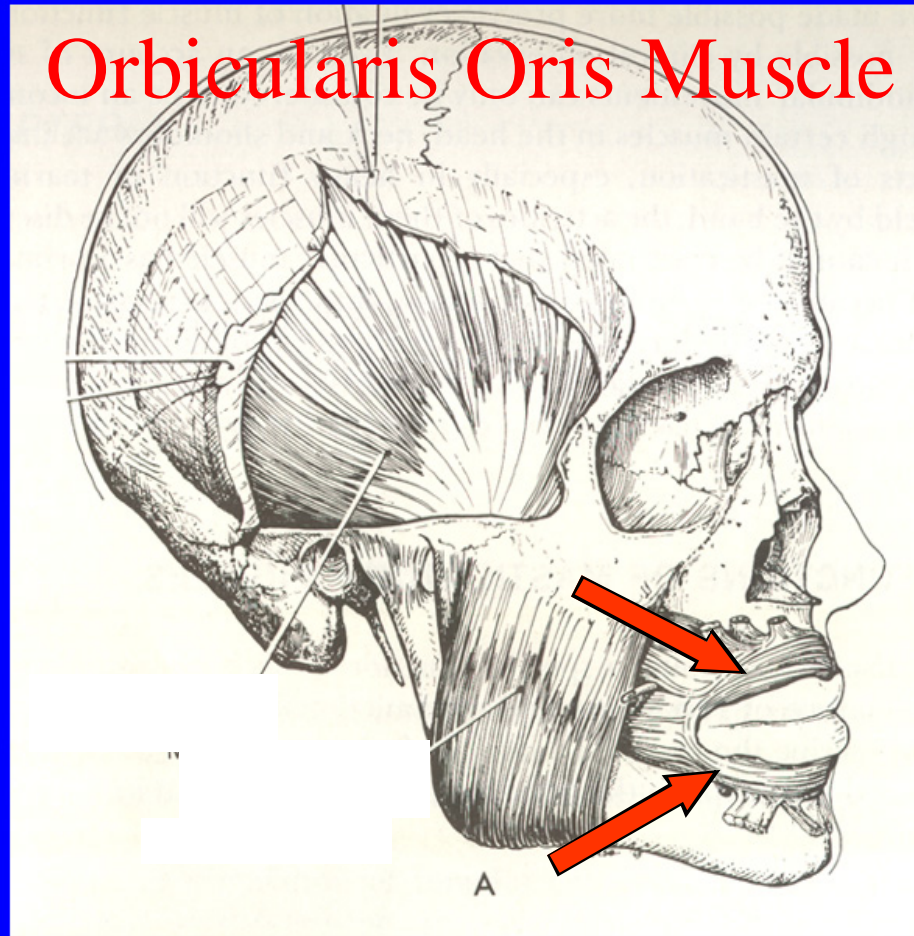

Menu

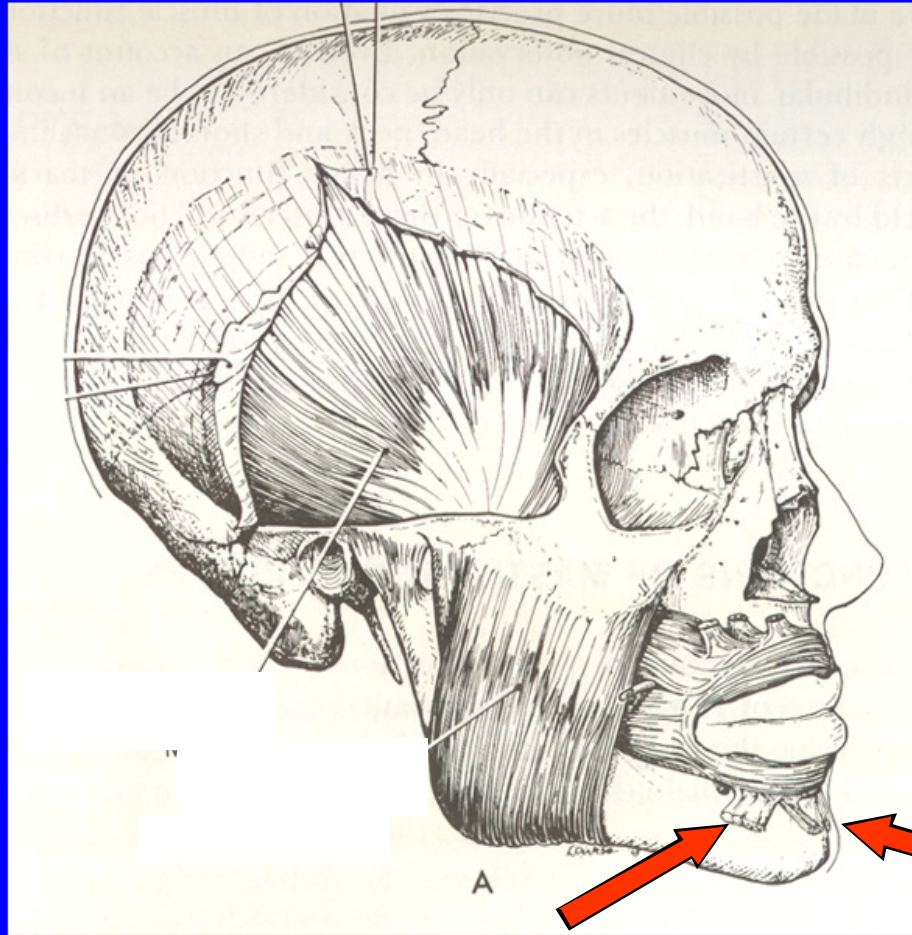

Menu

# Mentalis Muscle



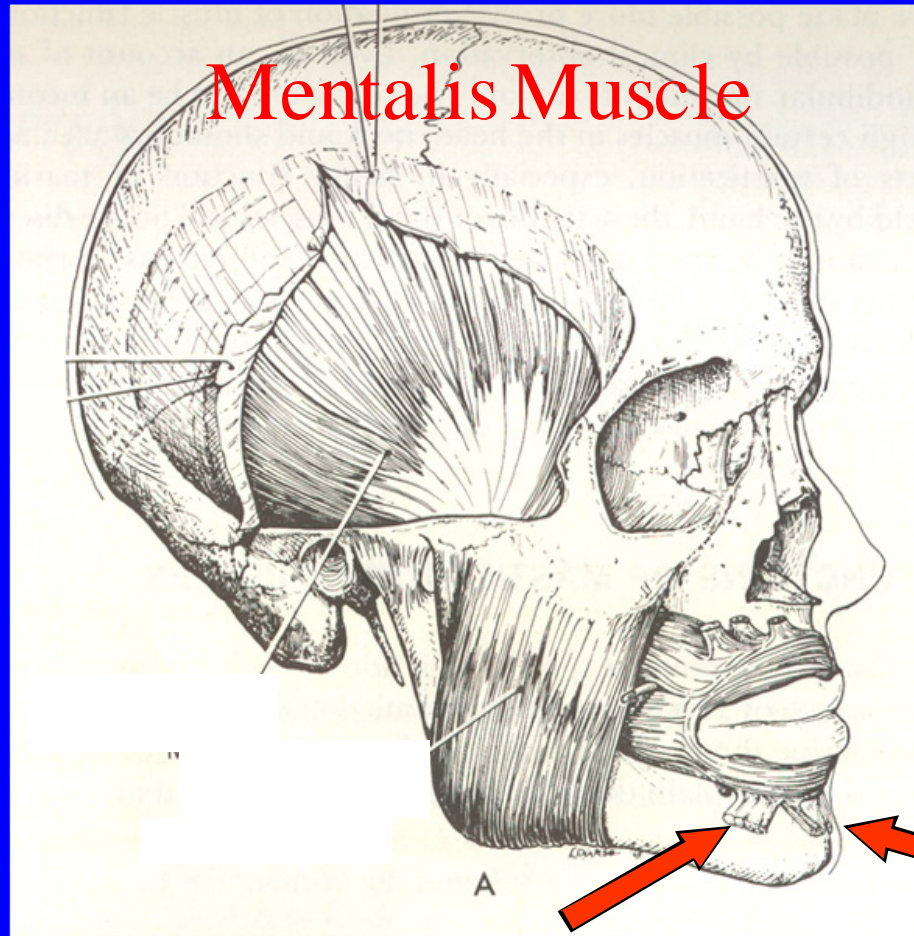

Menu

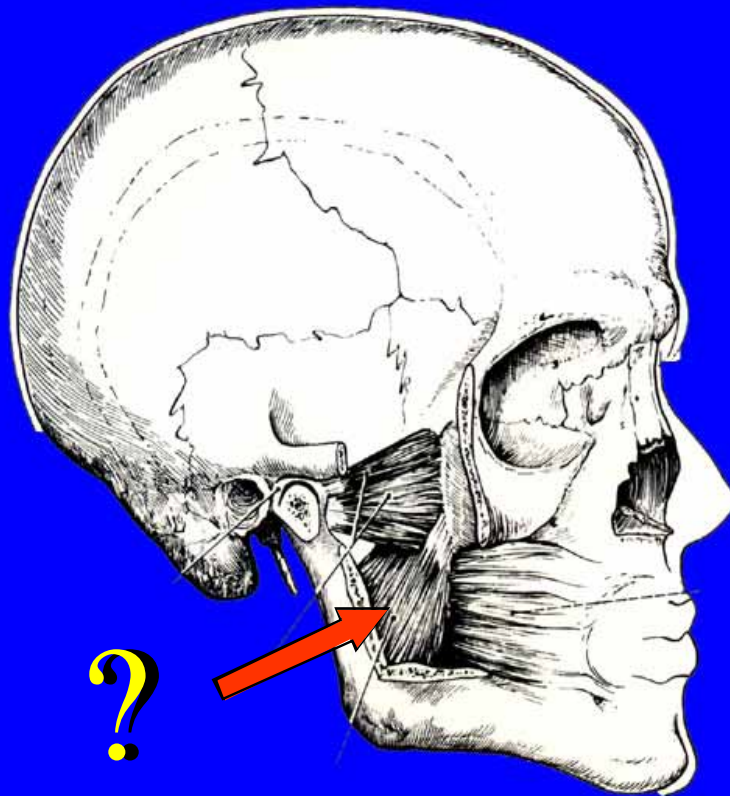

Menu

# Medial Pterygoid Muscle



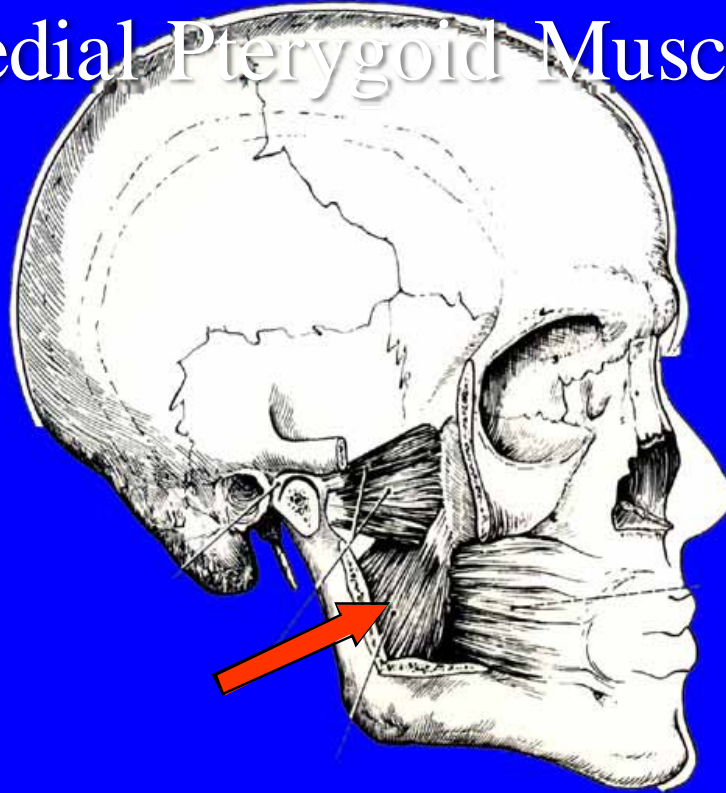

Menu

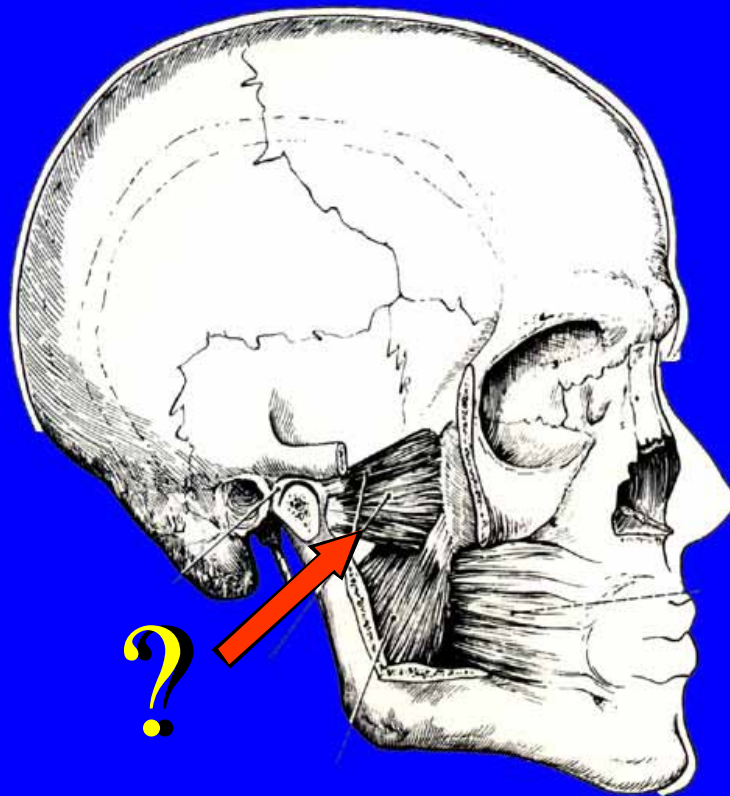

Menu

# Lateral Pterygoid Muscle



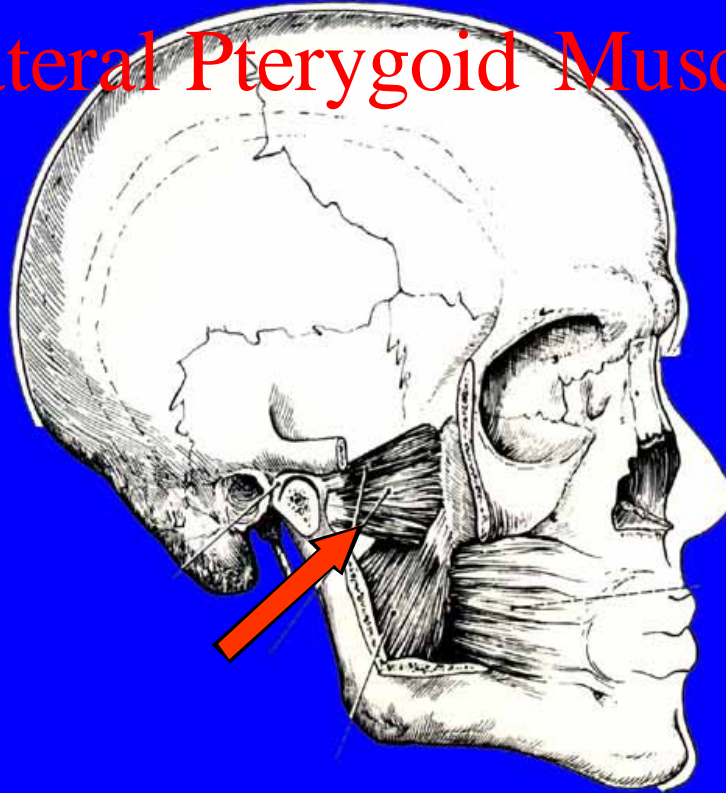

Menu

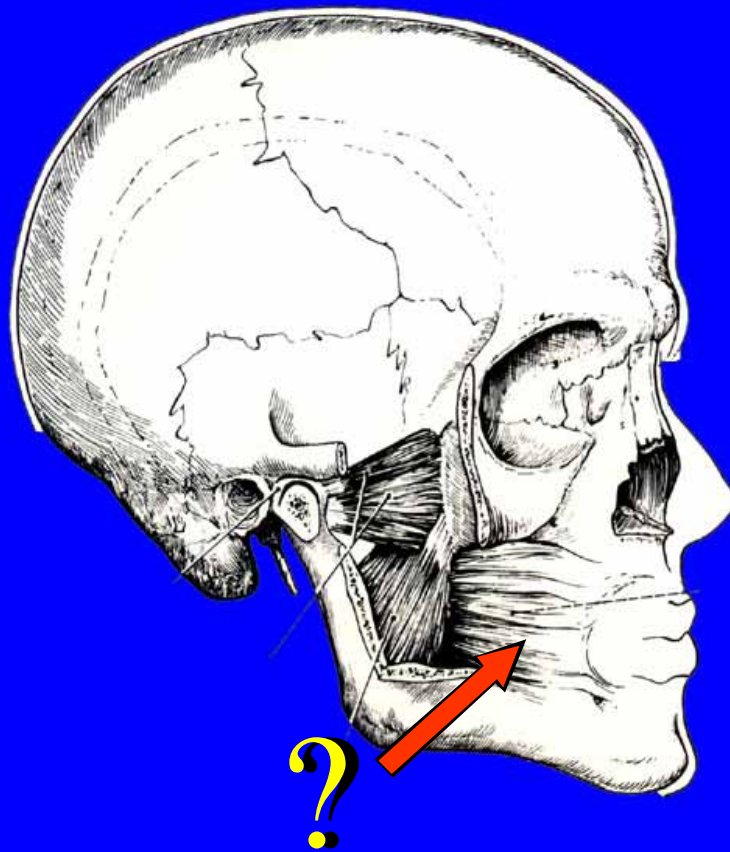

Menu

# Buccinator Muscle



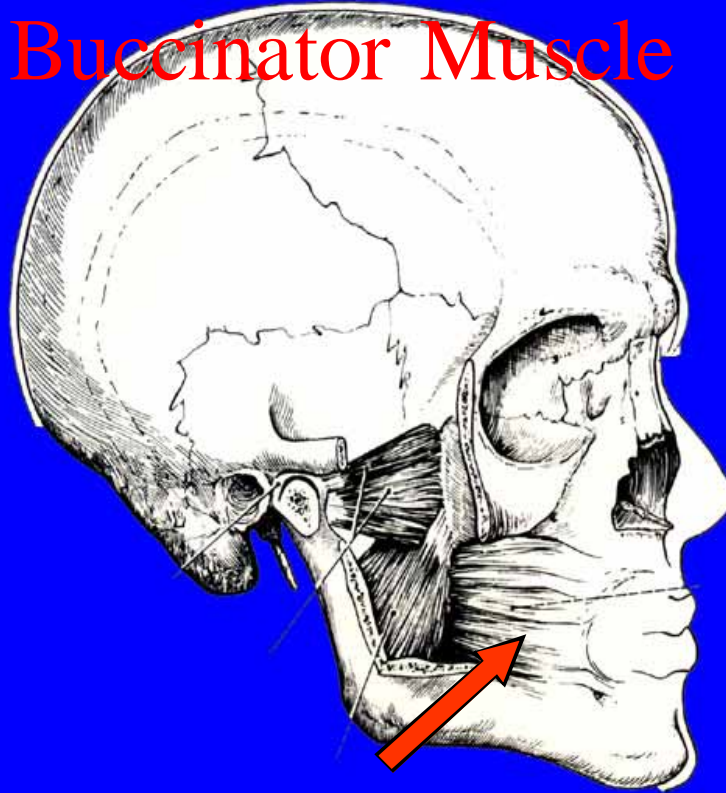

Menu

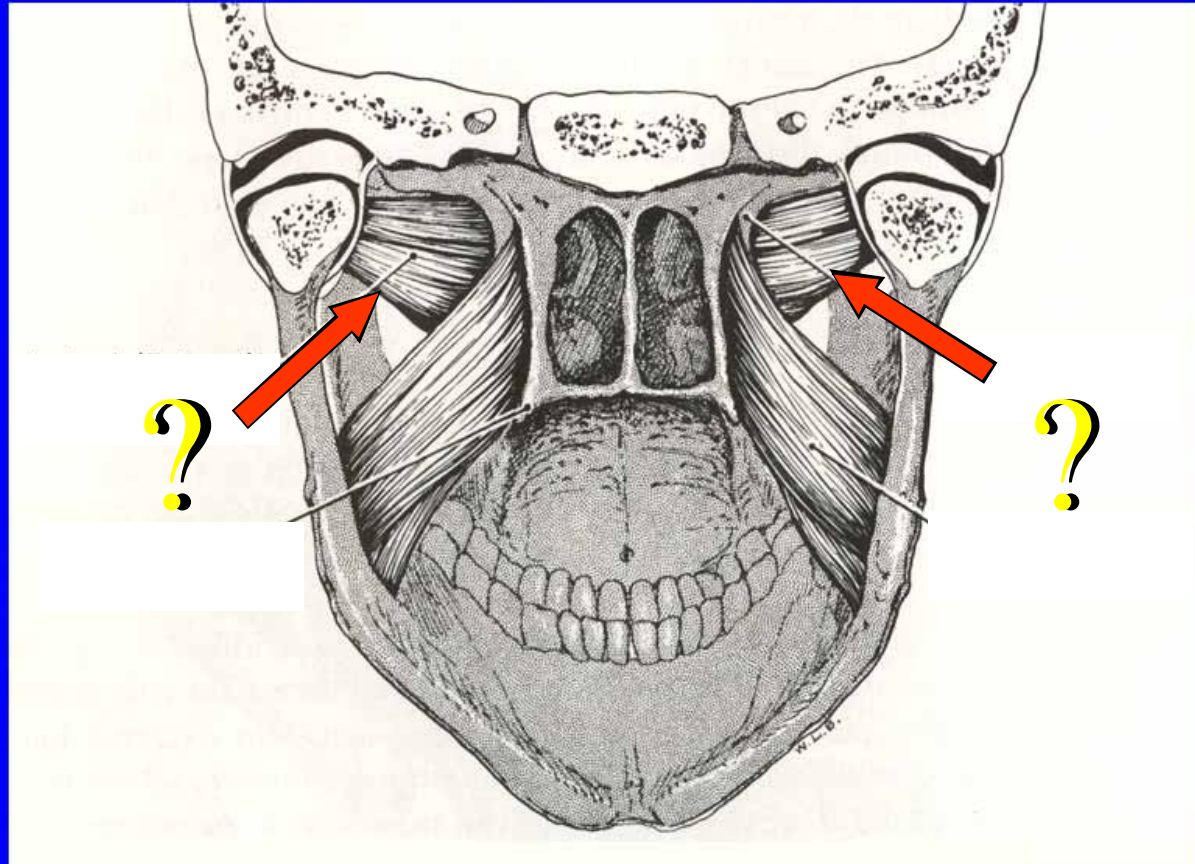

Menu

# Lateral Pterygoid Muscles



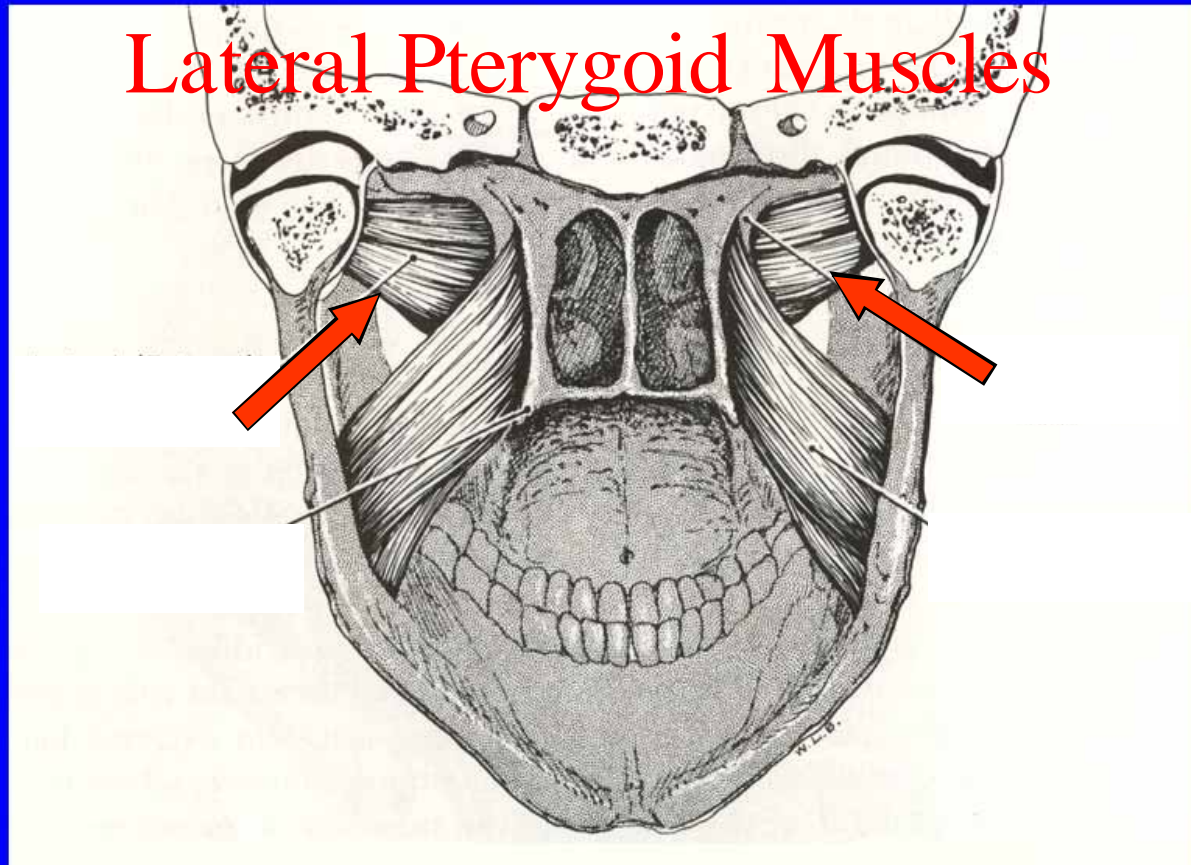

Menu

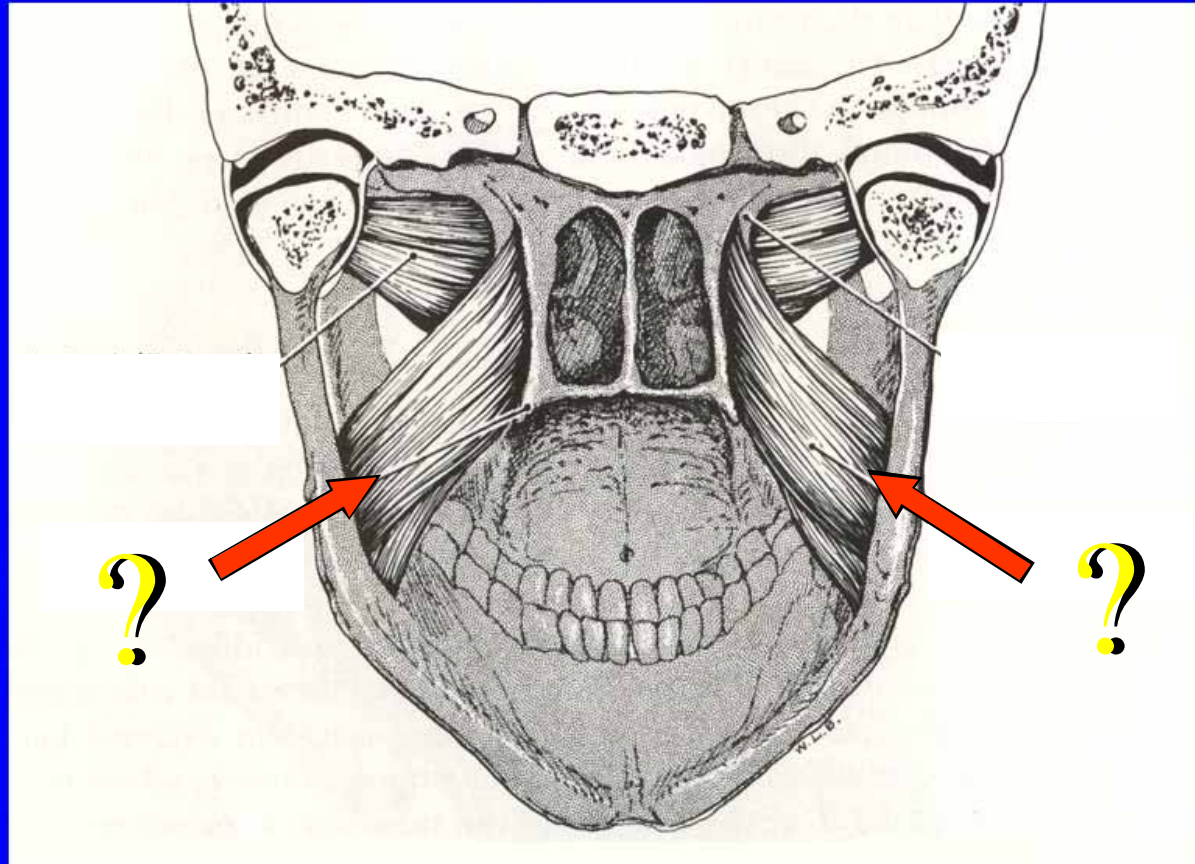

Menu



# Medial Pterygoid Muscles

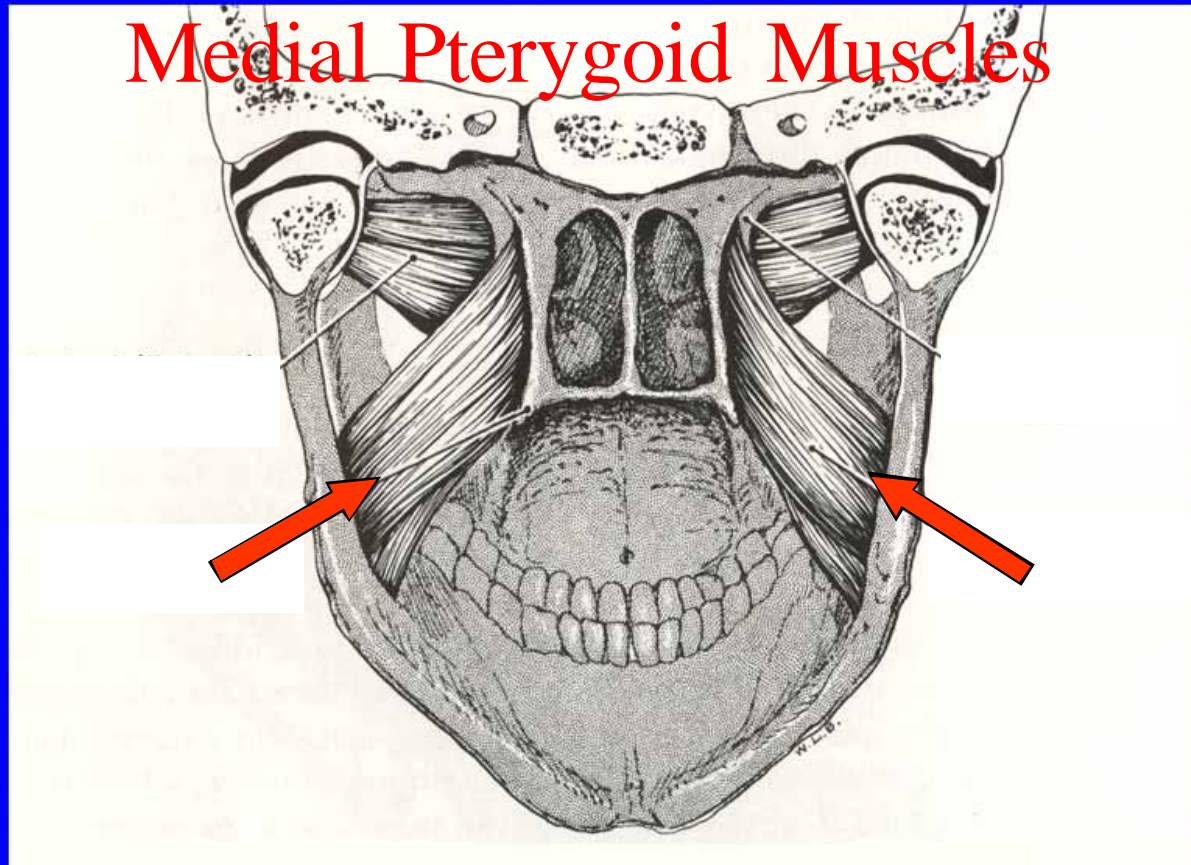

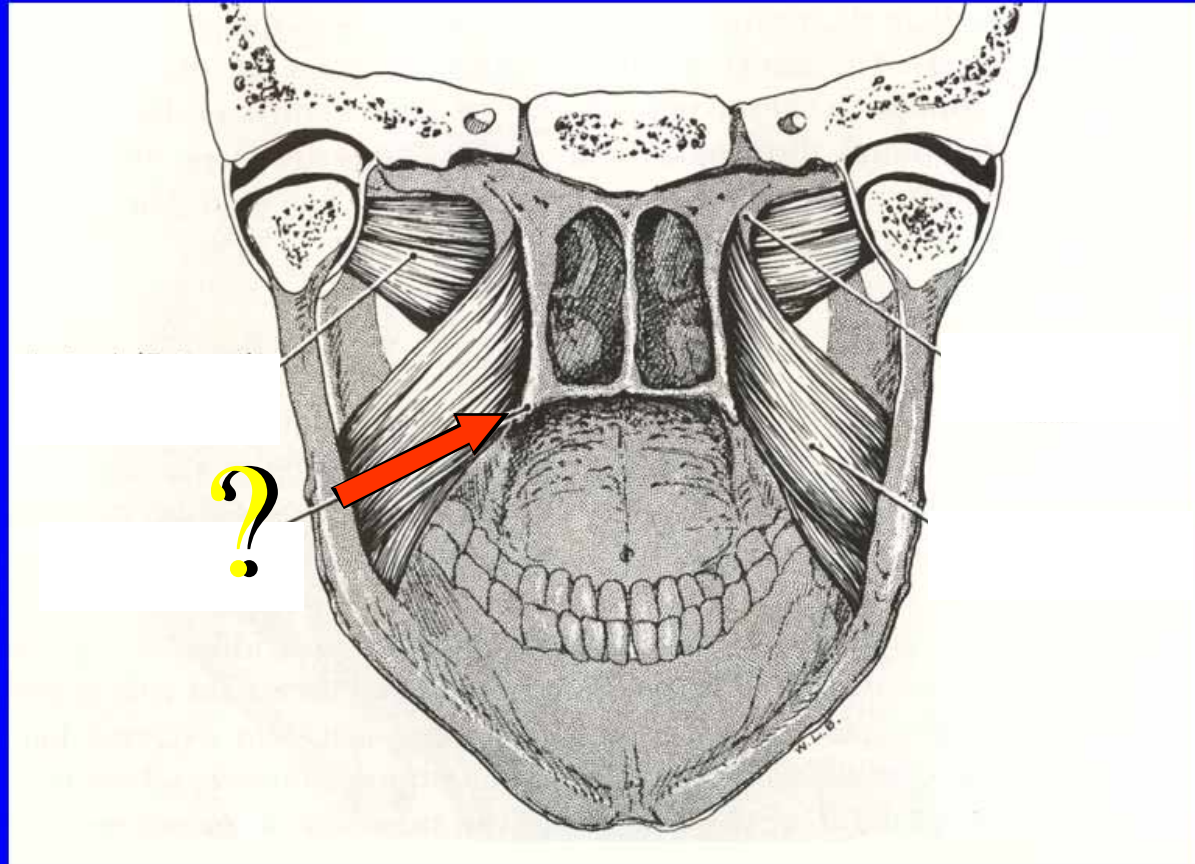

Menu

# Pterygoid Hamuli



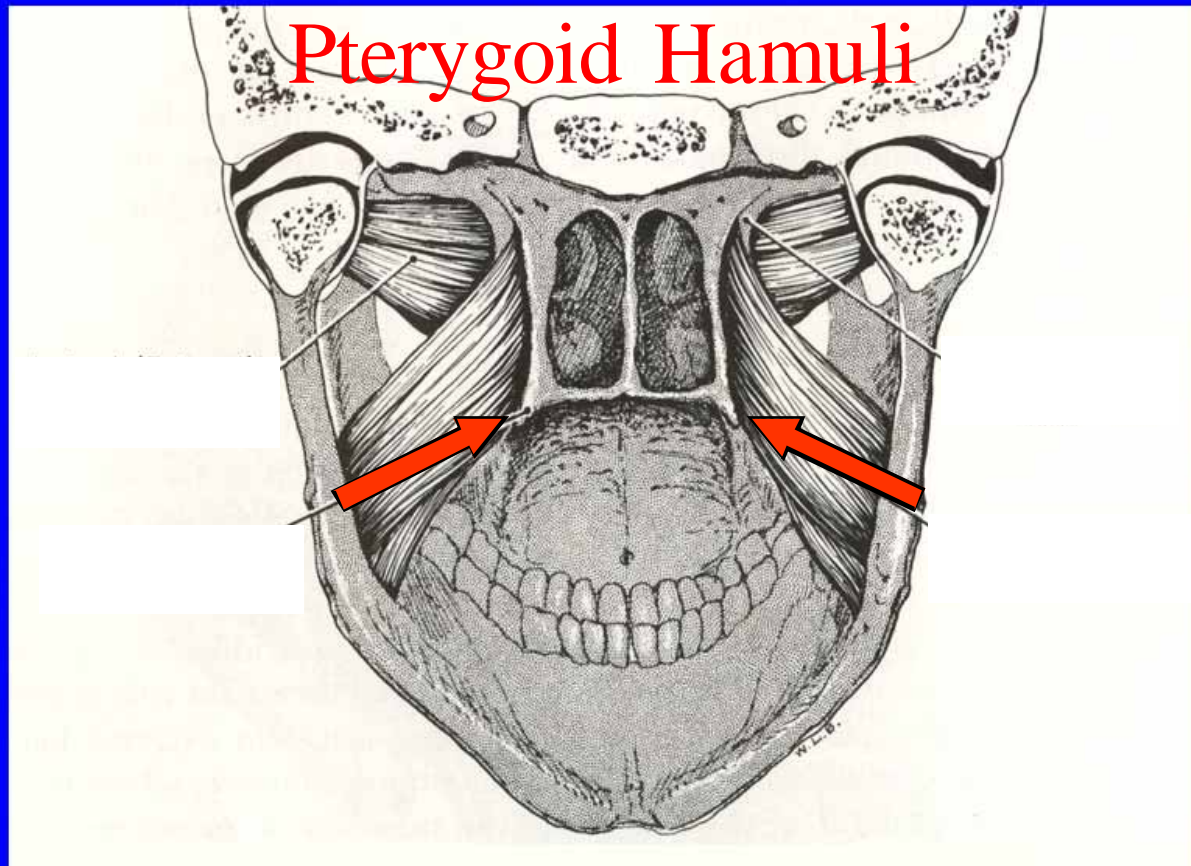

Menu

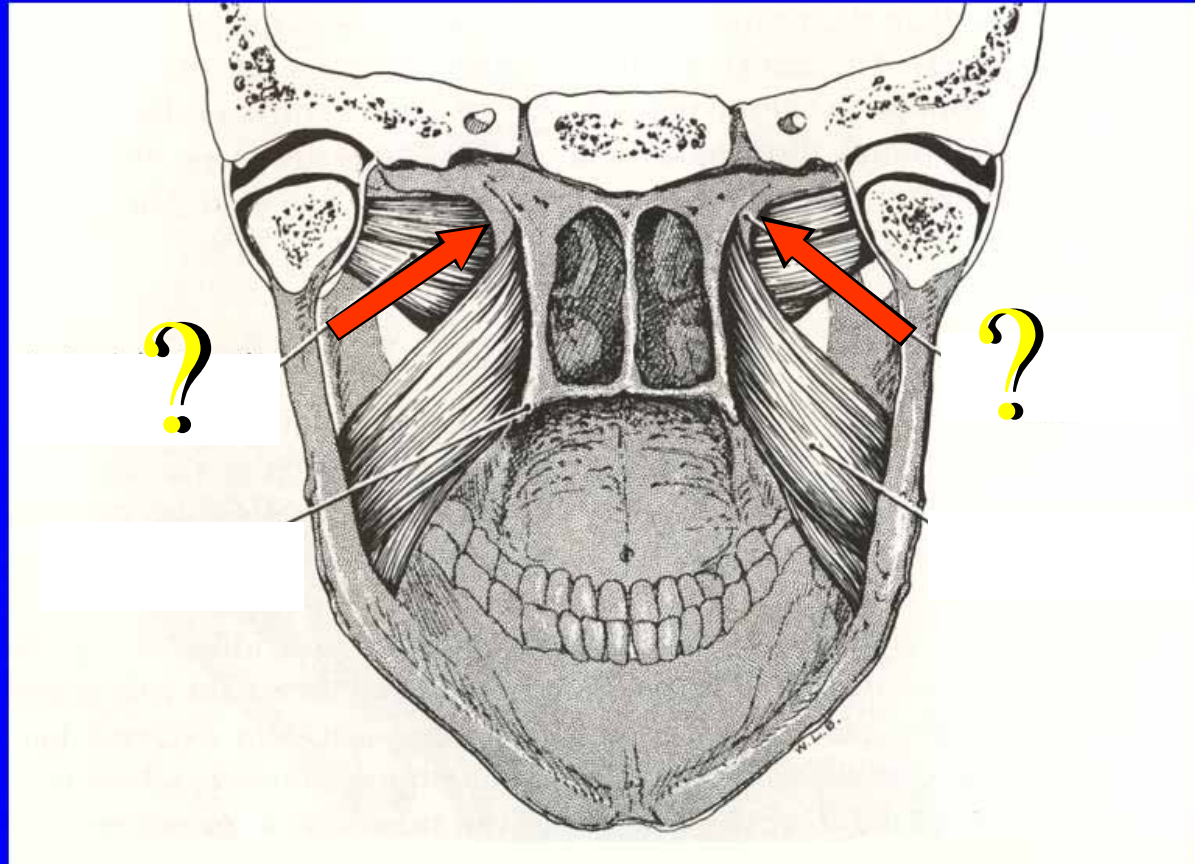

Menu

# Lateral Pterygoid Plates



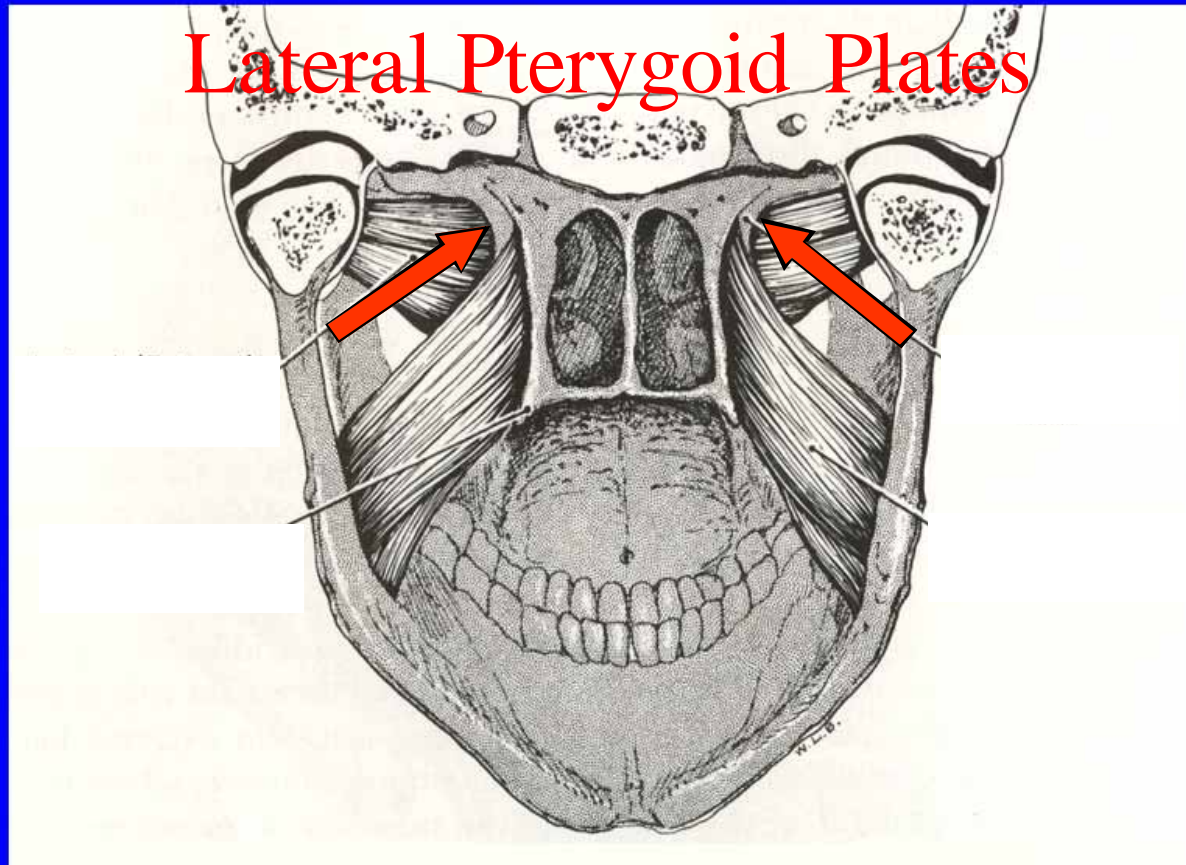

Menu

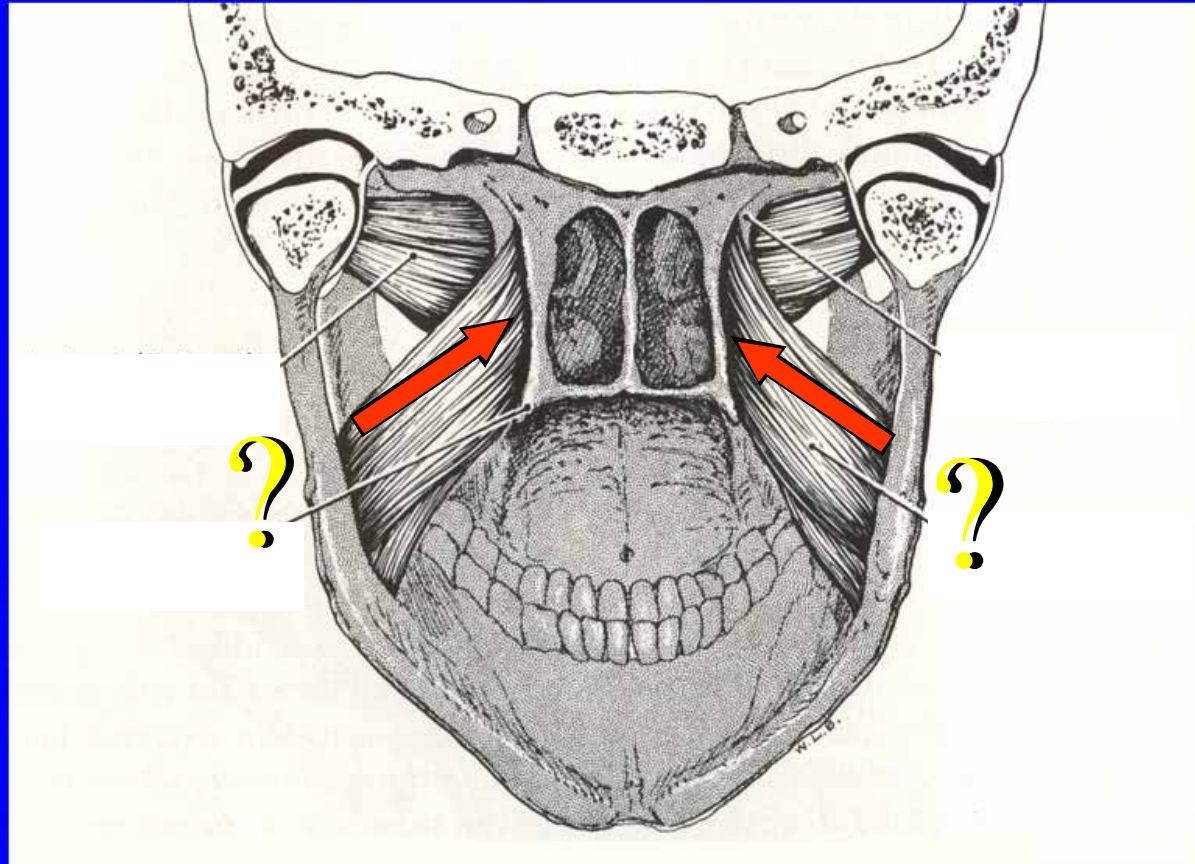

Menu

# Medial Pterygoid Plates



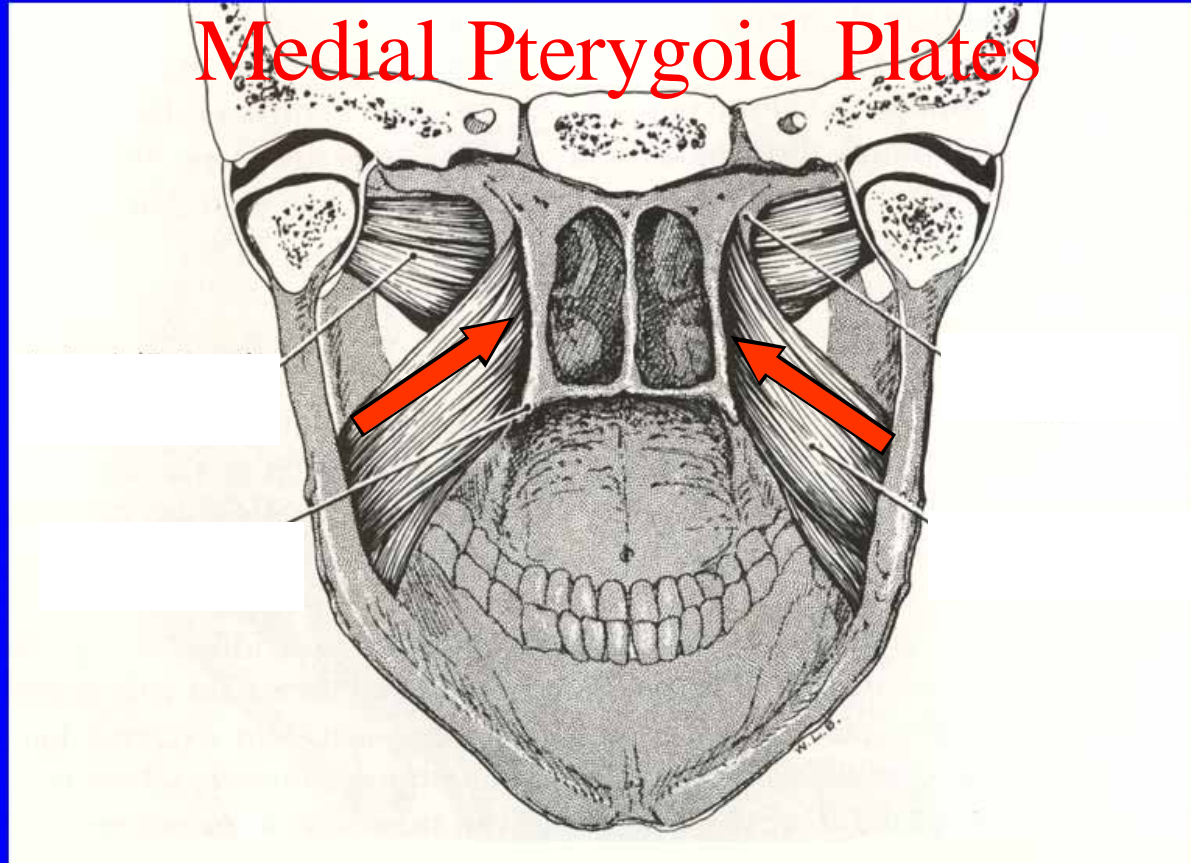

Menu





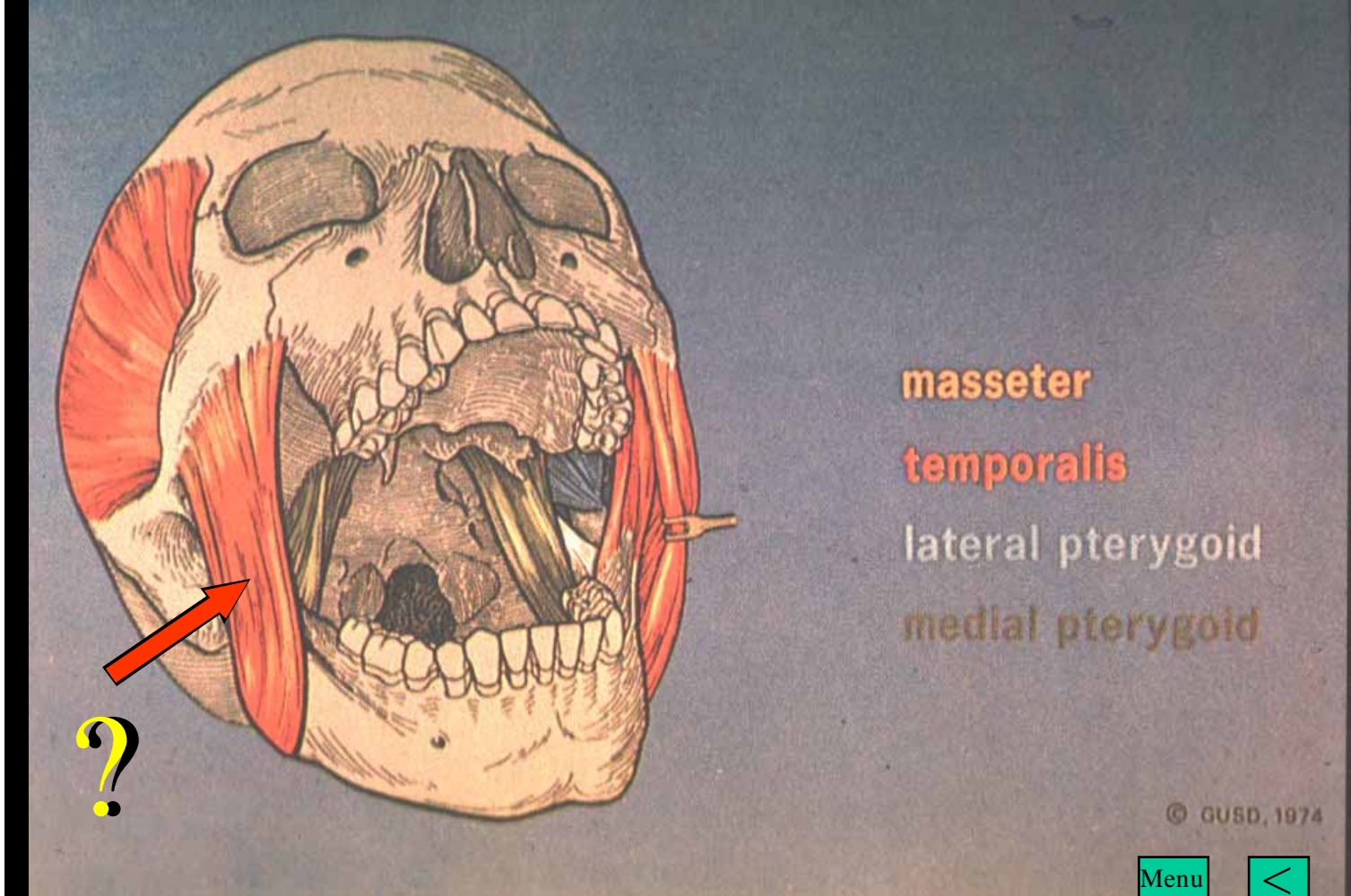

masseter

temporalis

lateral pterygoid

medial pterygoid

© GUSD, 1974

Menu



?



# Masseter Muscle



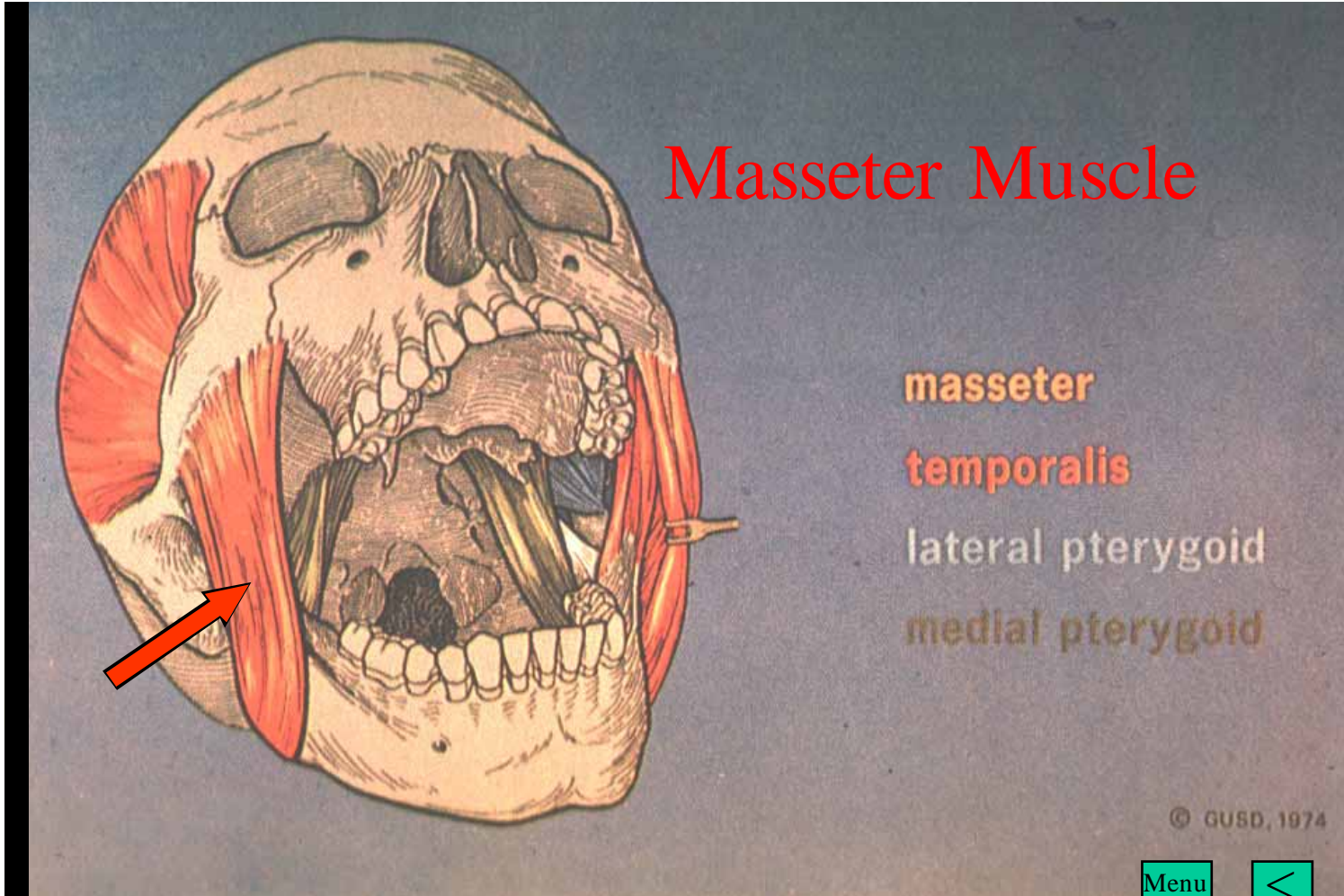

masseter

temporalis

lateral pterygoid

medial pterygoid

© GUSD, 1974

Menu





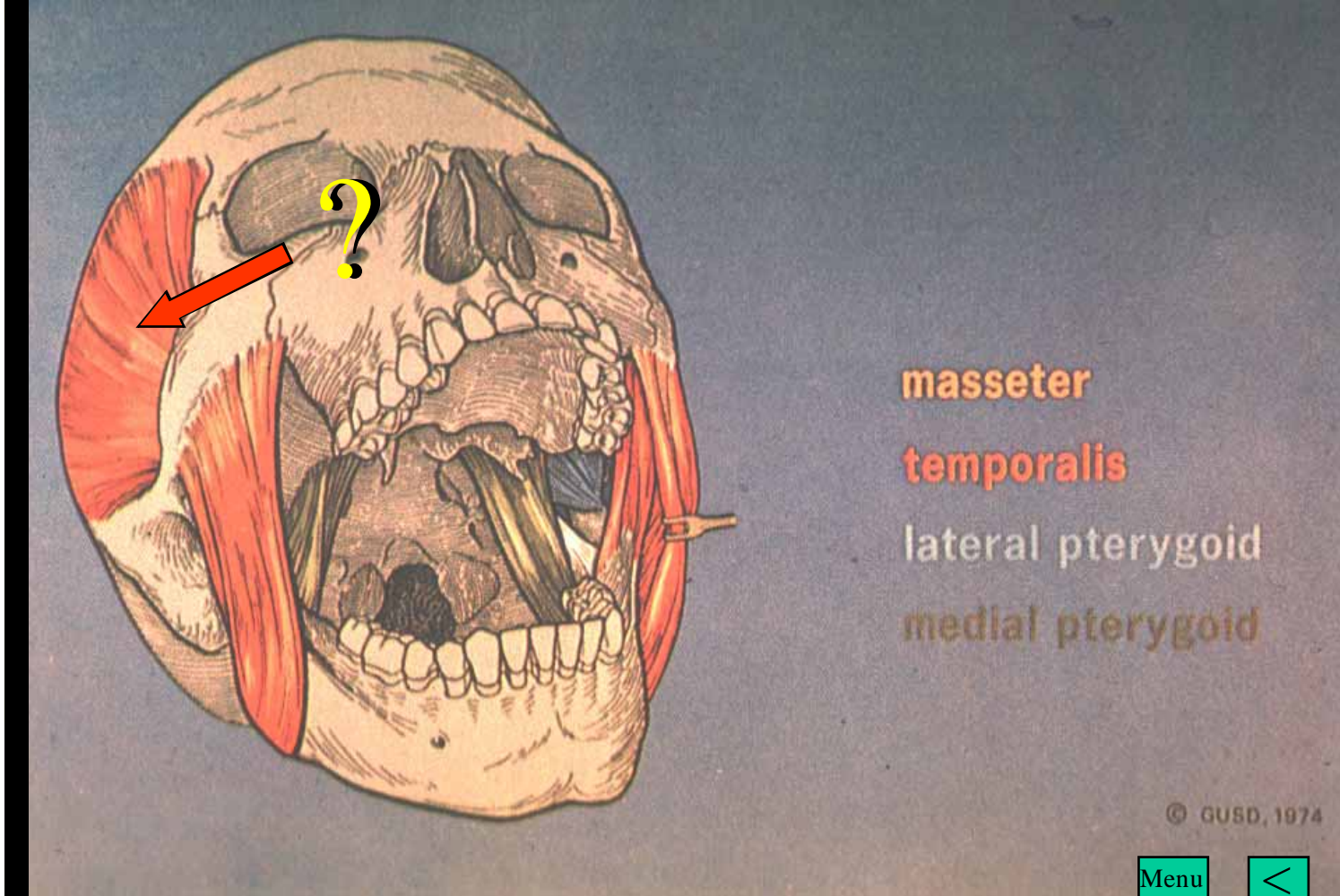

masseter

temporalis

lateral pterygoid

medial pterygoid

© GUSD, 1974

Menu



# Temporalis Muscle



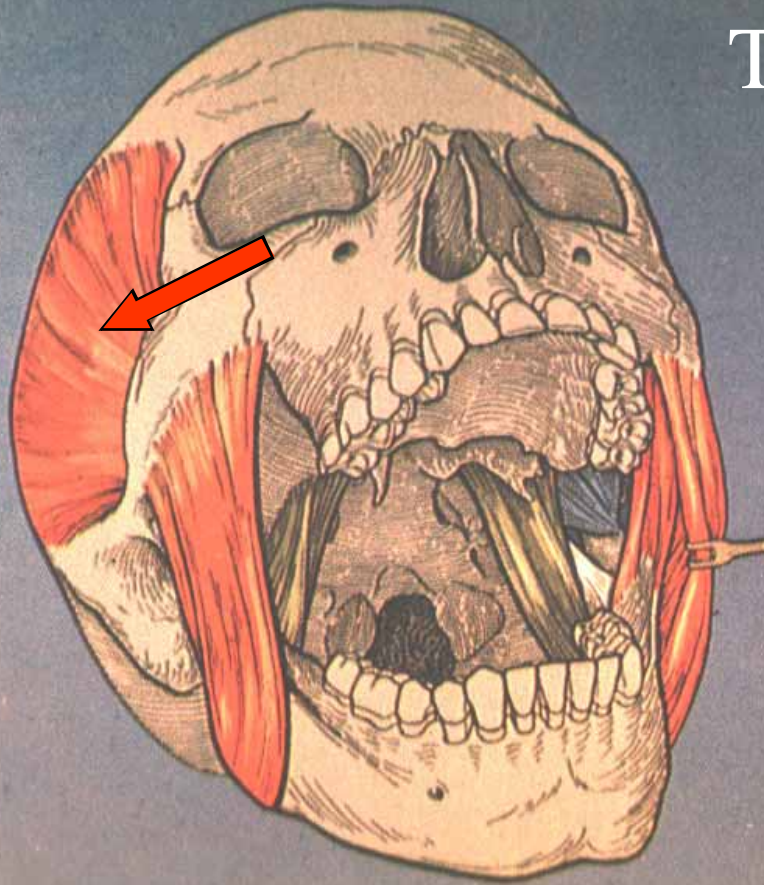

masseter

temporalis

lateral pterygoid

medial pterygoid

© GUSD, 1974

Menu





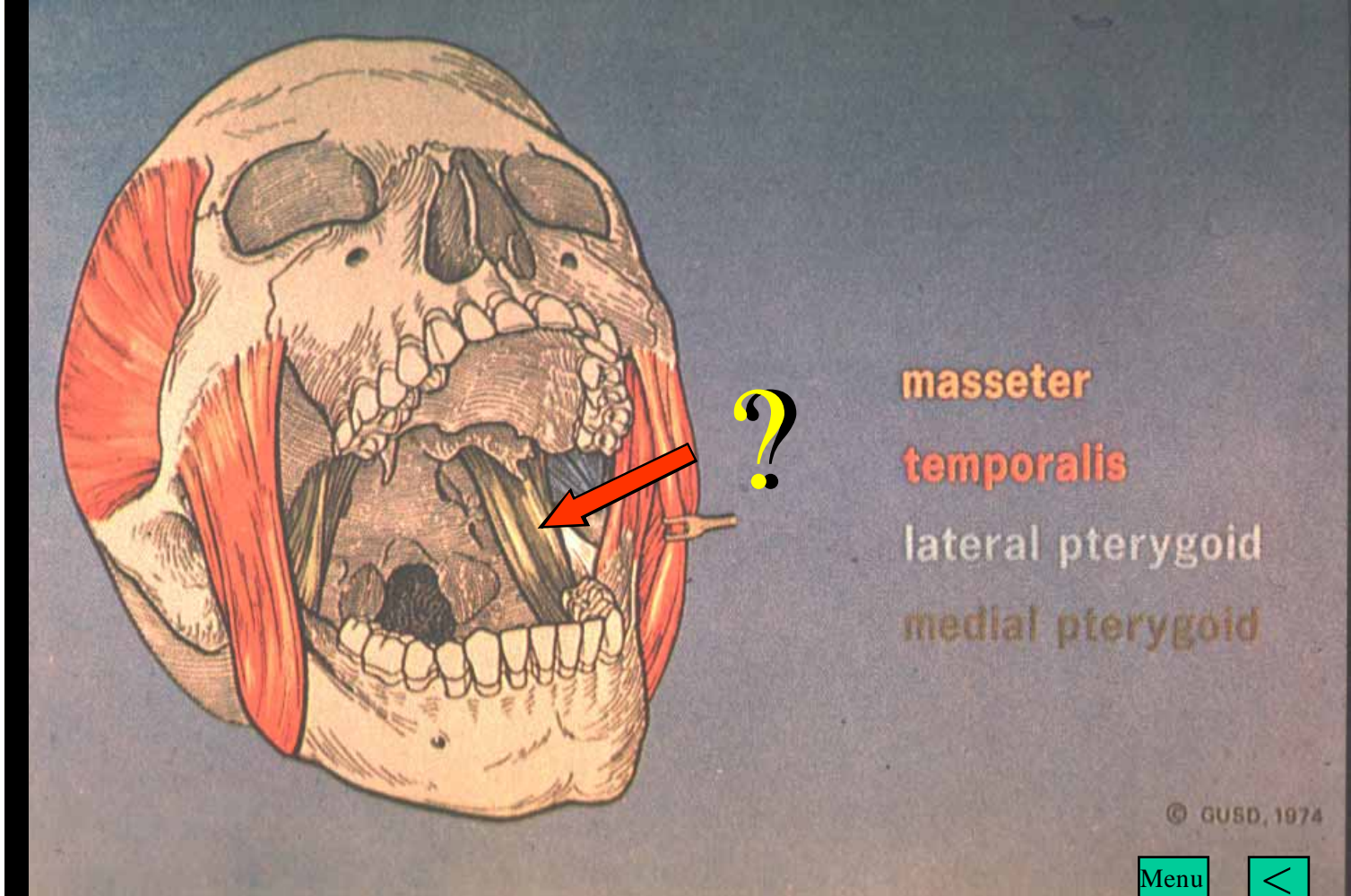

masseter

temporalis

lateral pterygoid

medial pterygoid

© GUSD, 1974

Menu



# Medial Pterygoid Muscle



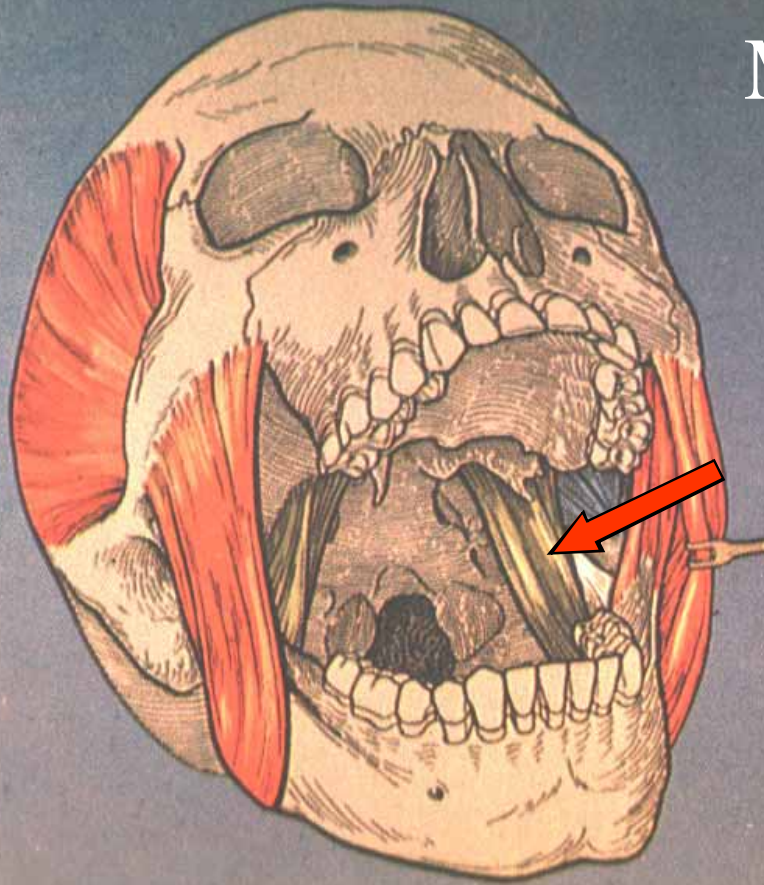

masseter

temporalis

lateral pterygoid

medial pterygoid

© GUSD, 1974

Menu





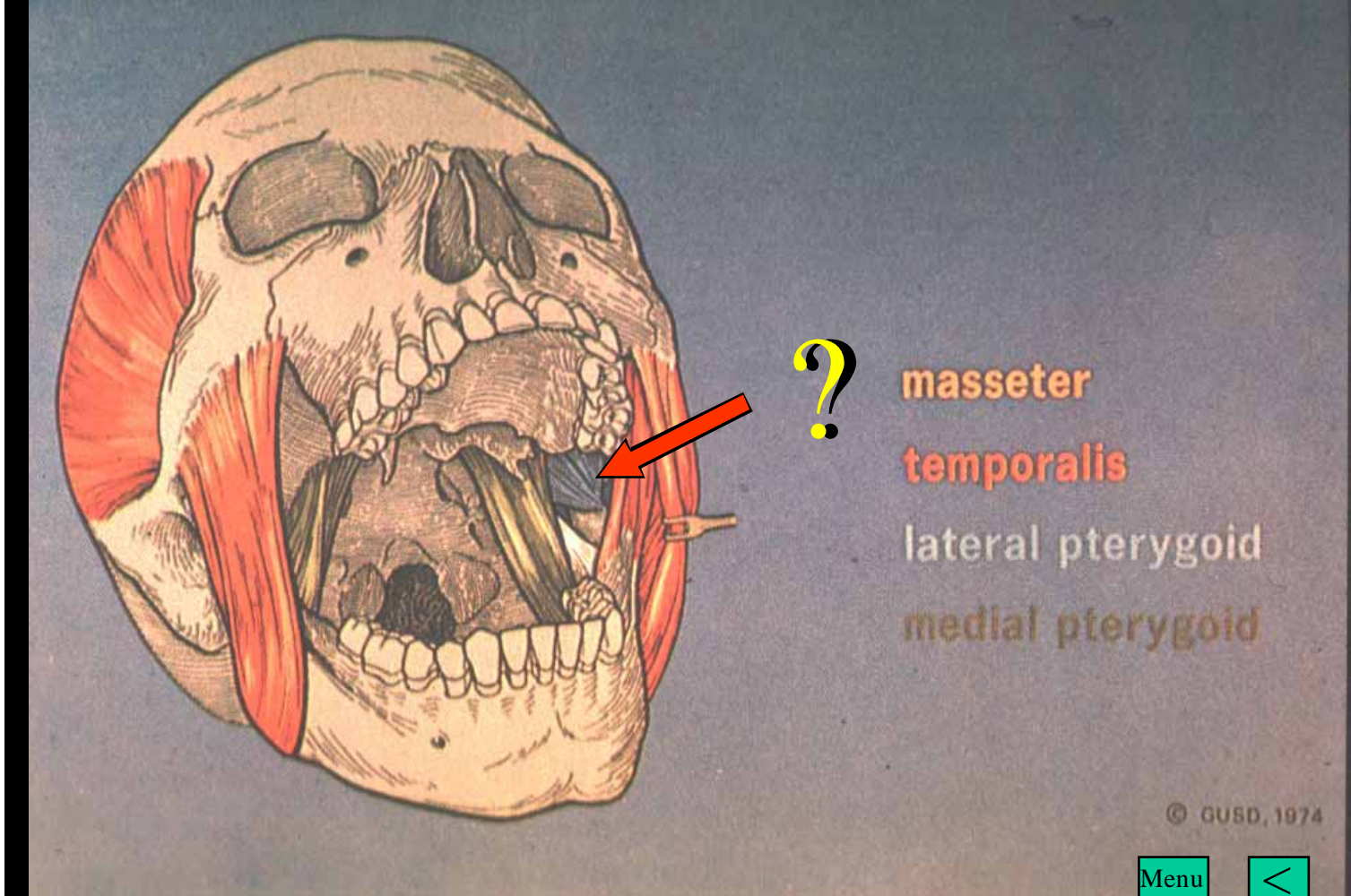

?

masseter

temporalis

lateral pterygoid

medial pterygoid

© GUSD, 1974

Menu



# Lateral Pterygoid Muscle



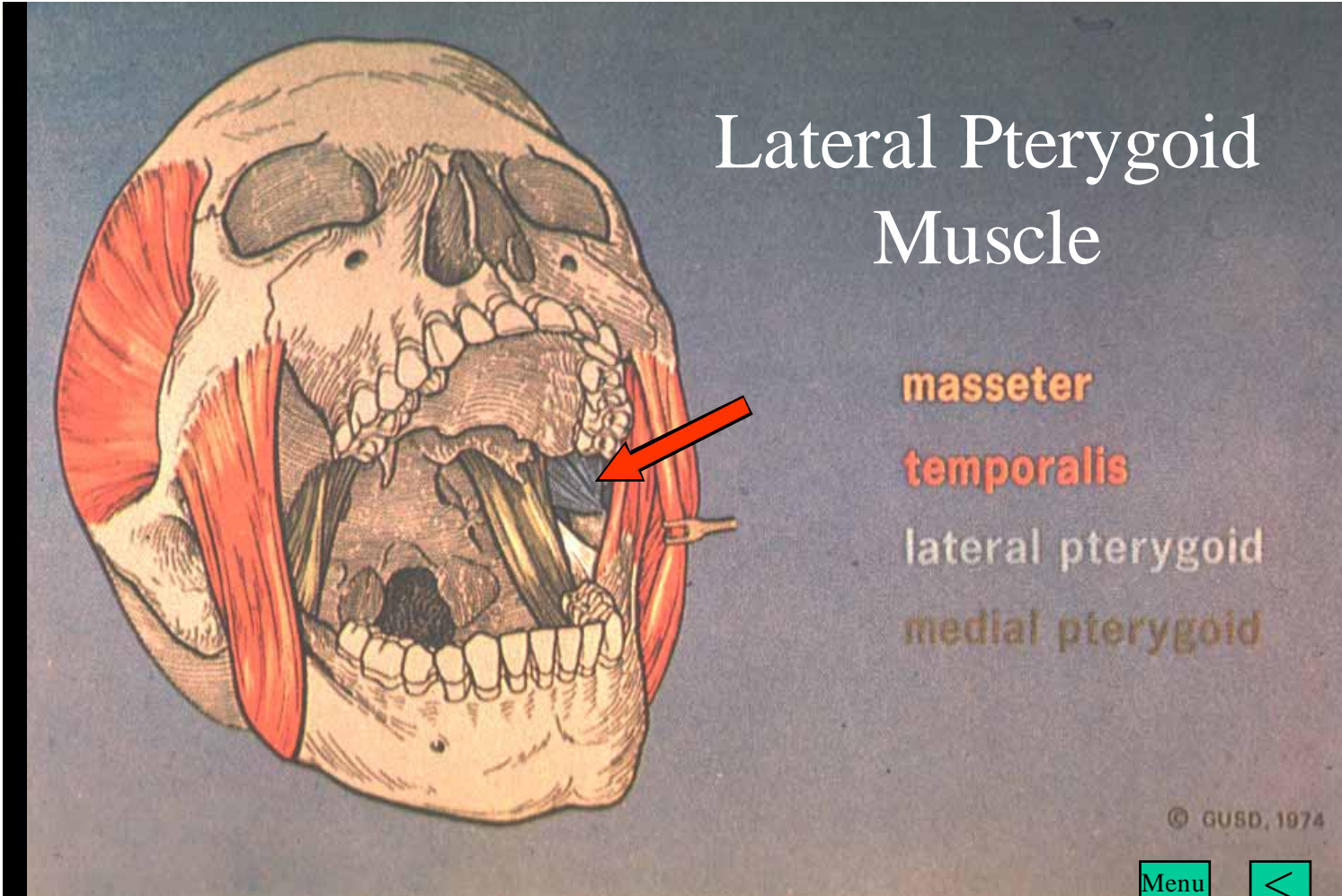

masseter

temporalis

lateral pterygoid

medial pterygoid

© GUSD, 1974

Menu







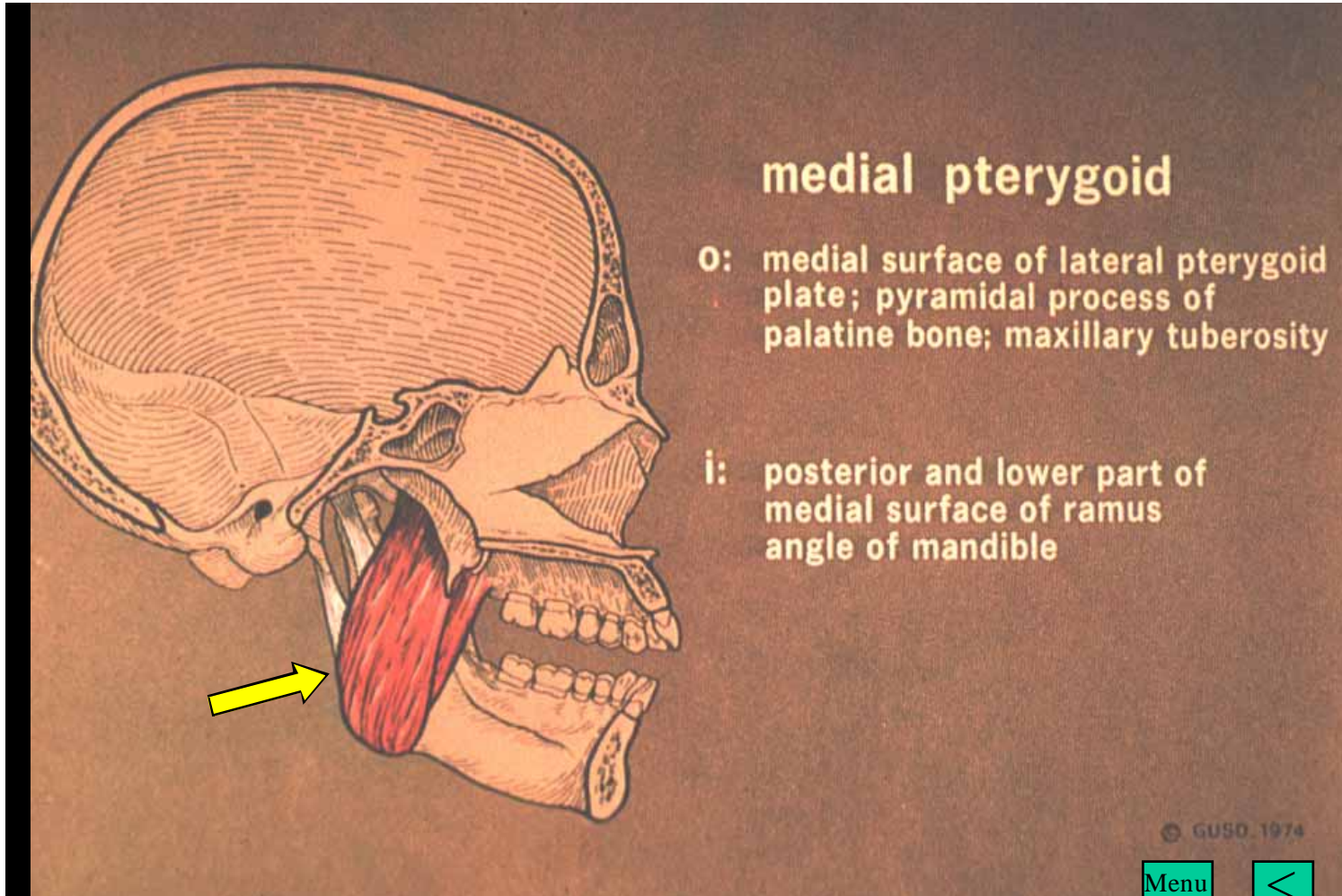

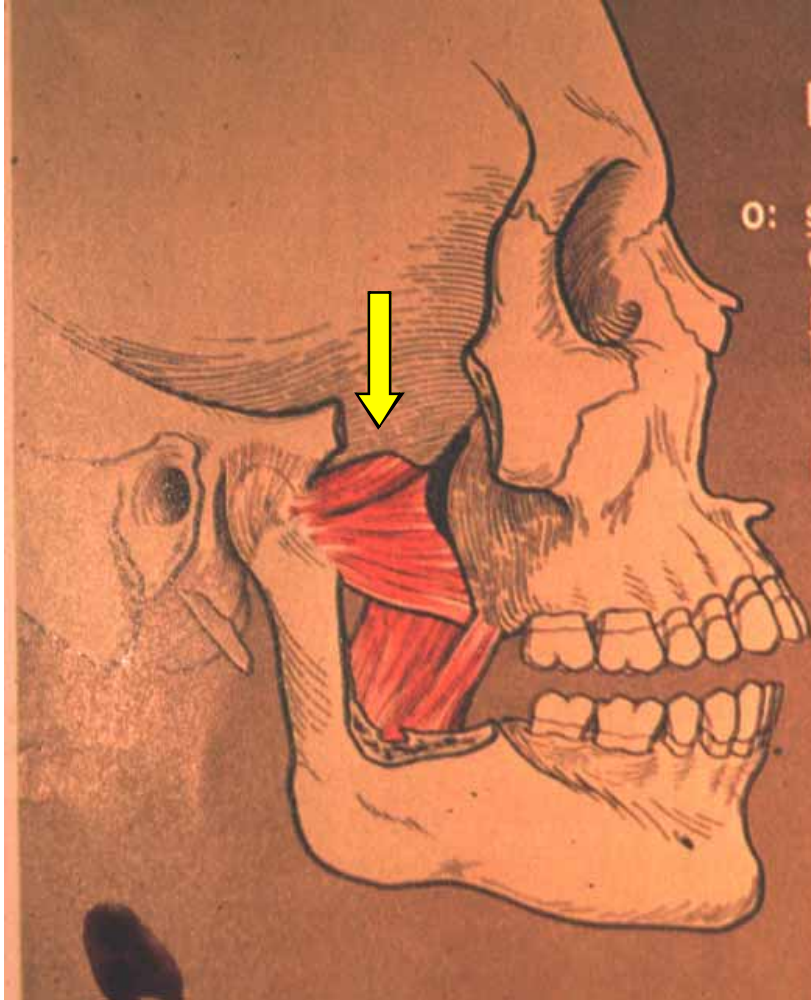

## lateral pterygoid

- O: superior head - infratemporal surface of sphenoid greater wing
- inferior head - lateral surface of lateral pterygoid plate
- i: anterior portion of condylar neck and TMJ capsule

© GUSD 1974

Menu



# Temporomandibular Joint Anatomy

Menu

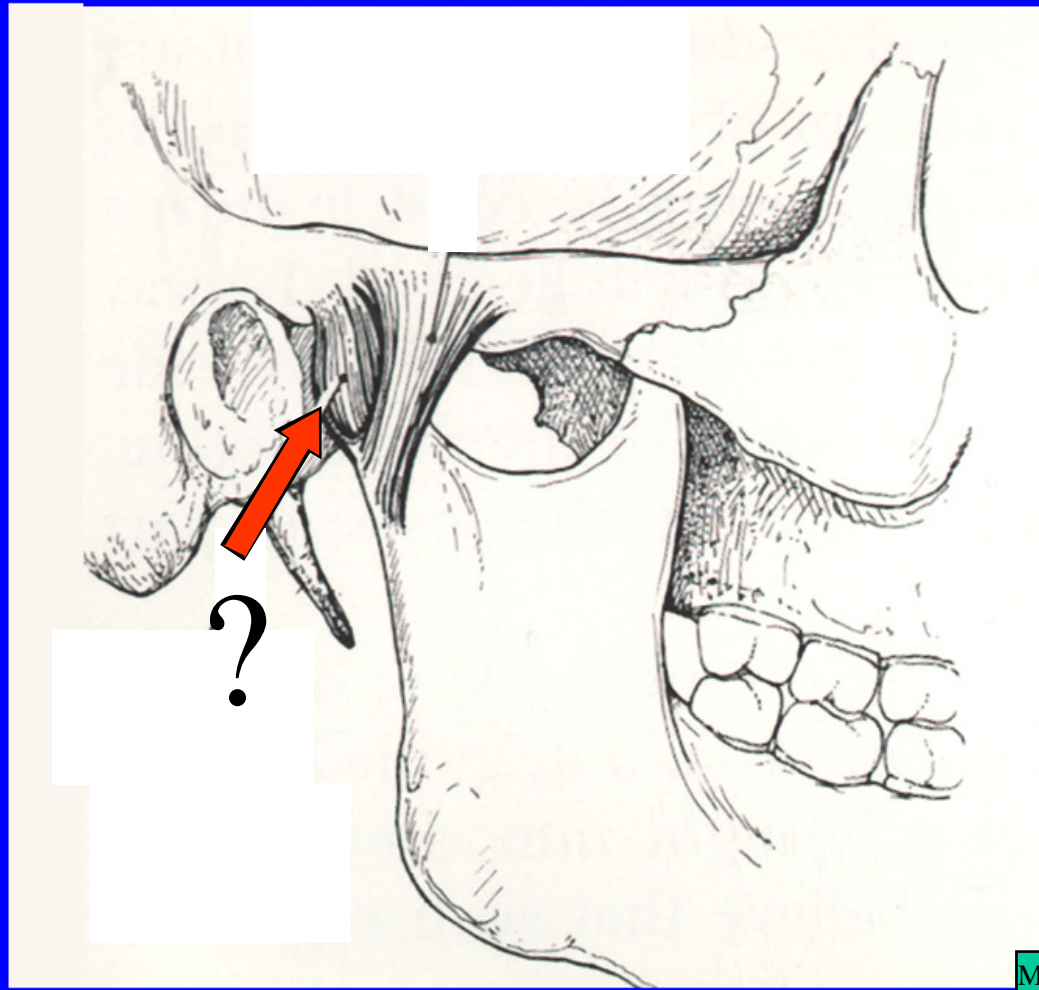

Menu

# Capsular Ligament



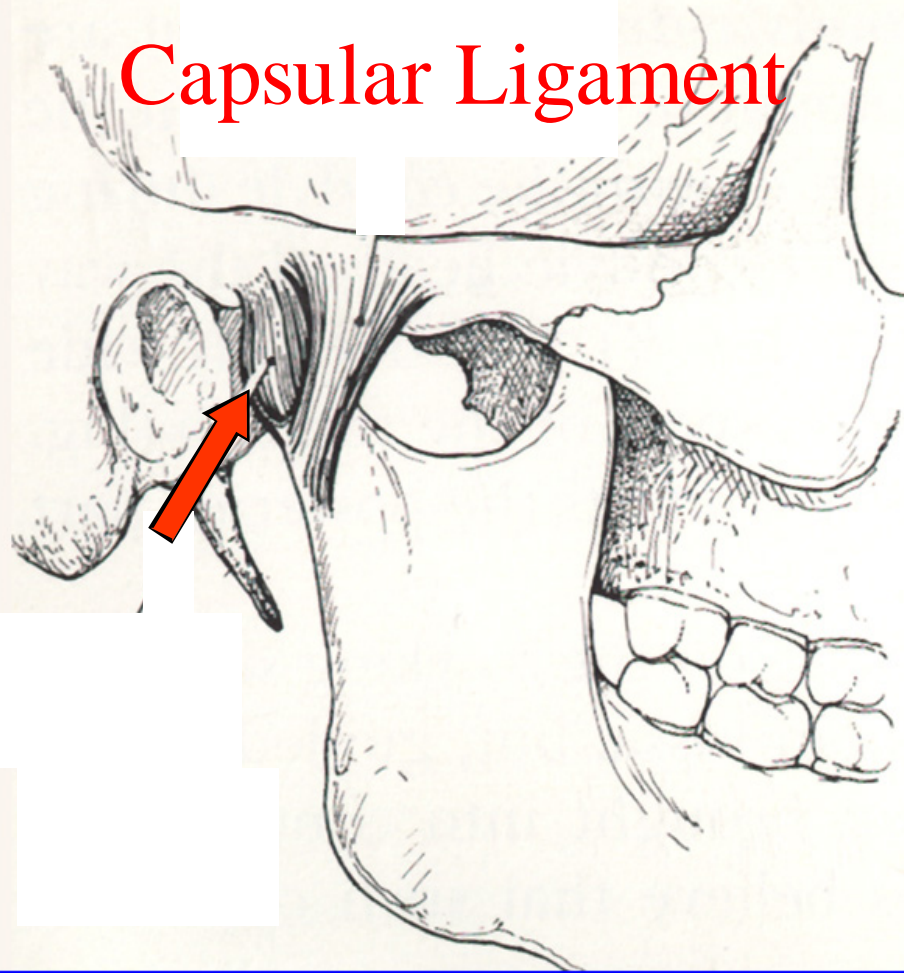

Menu

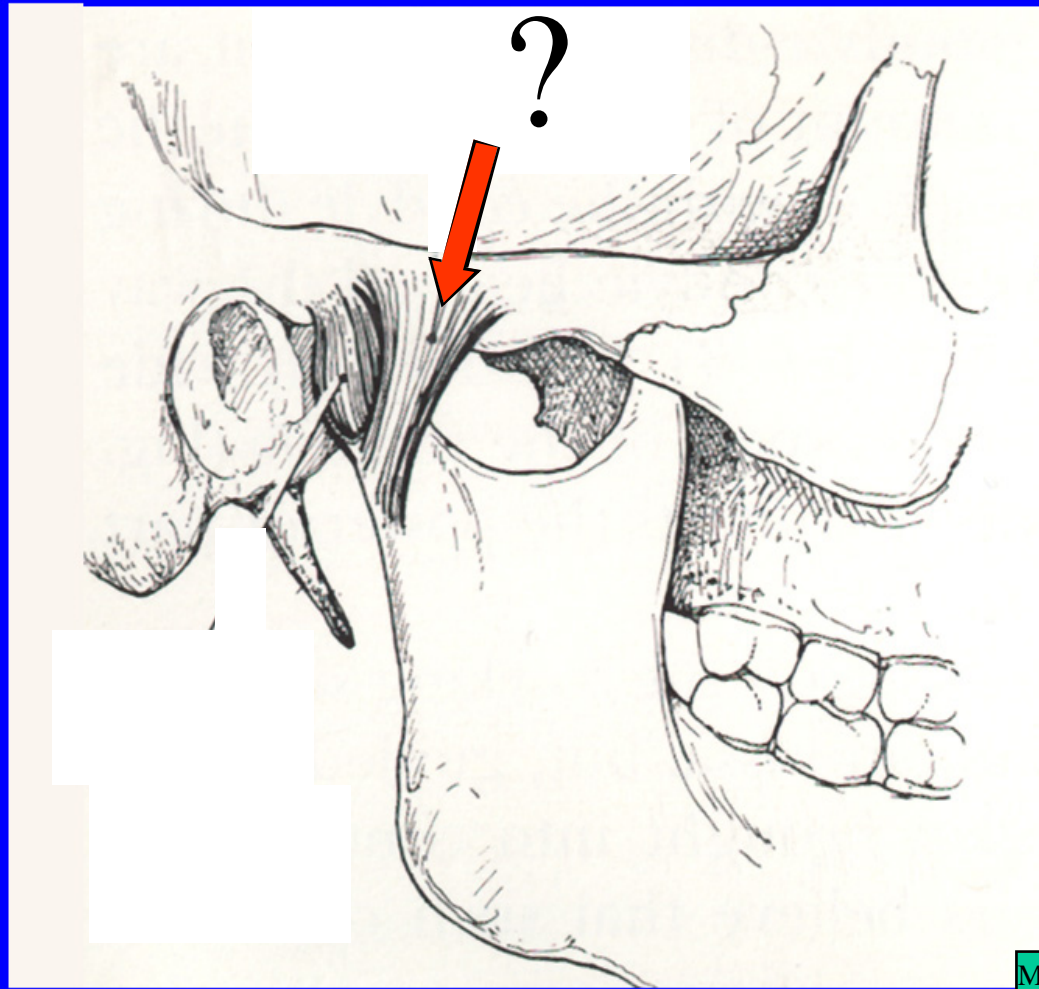

Menu

# Temporomandibular Ligament



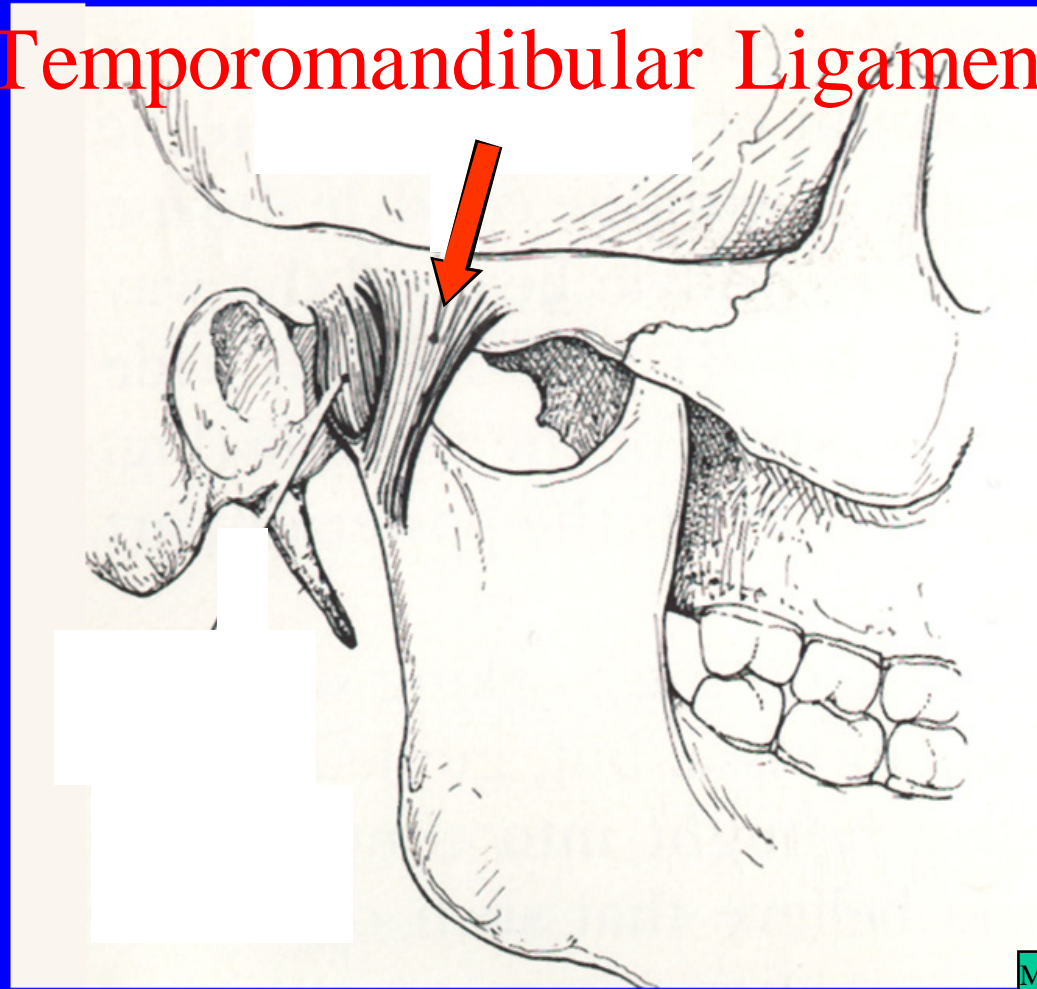

Menu

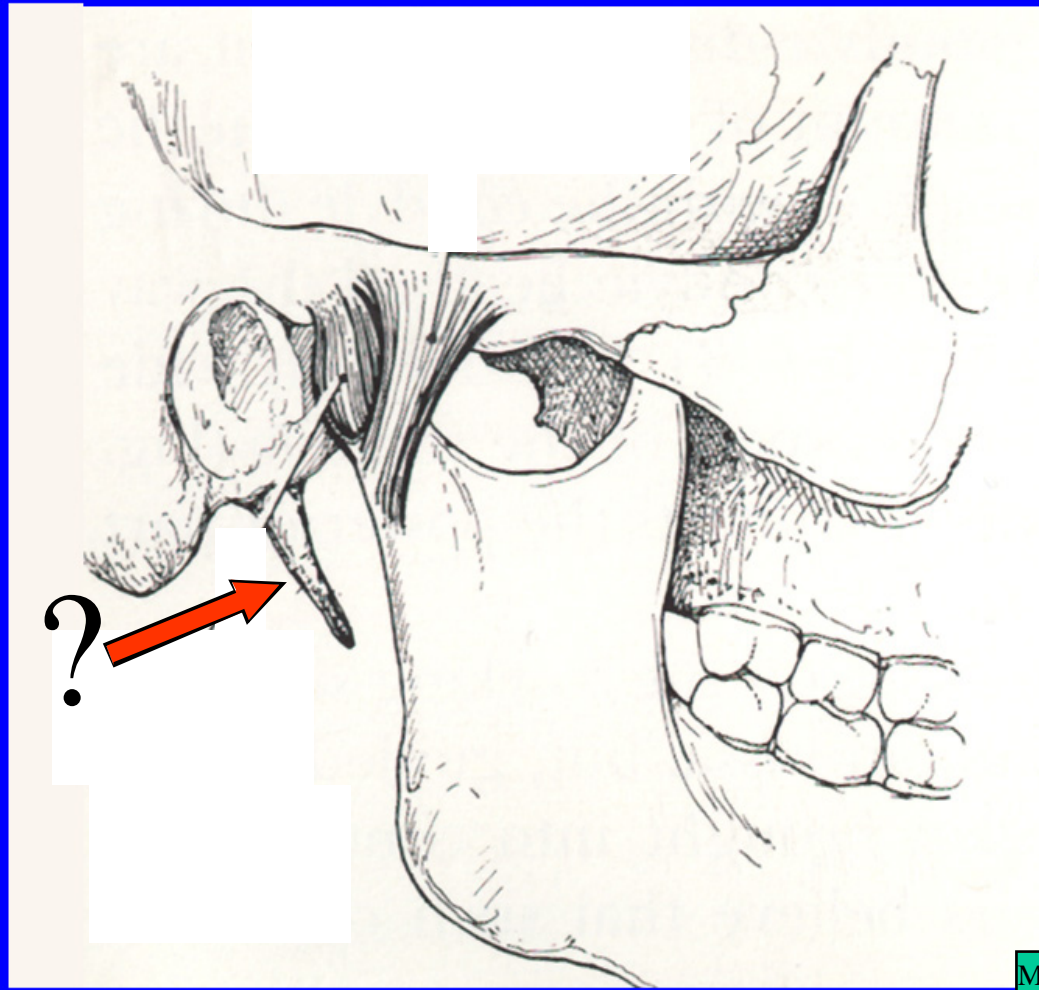

Menu

# Styloid Process



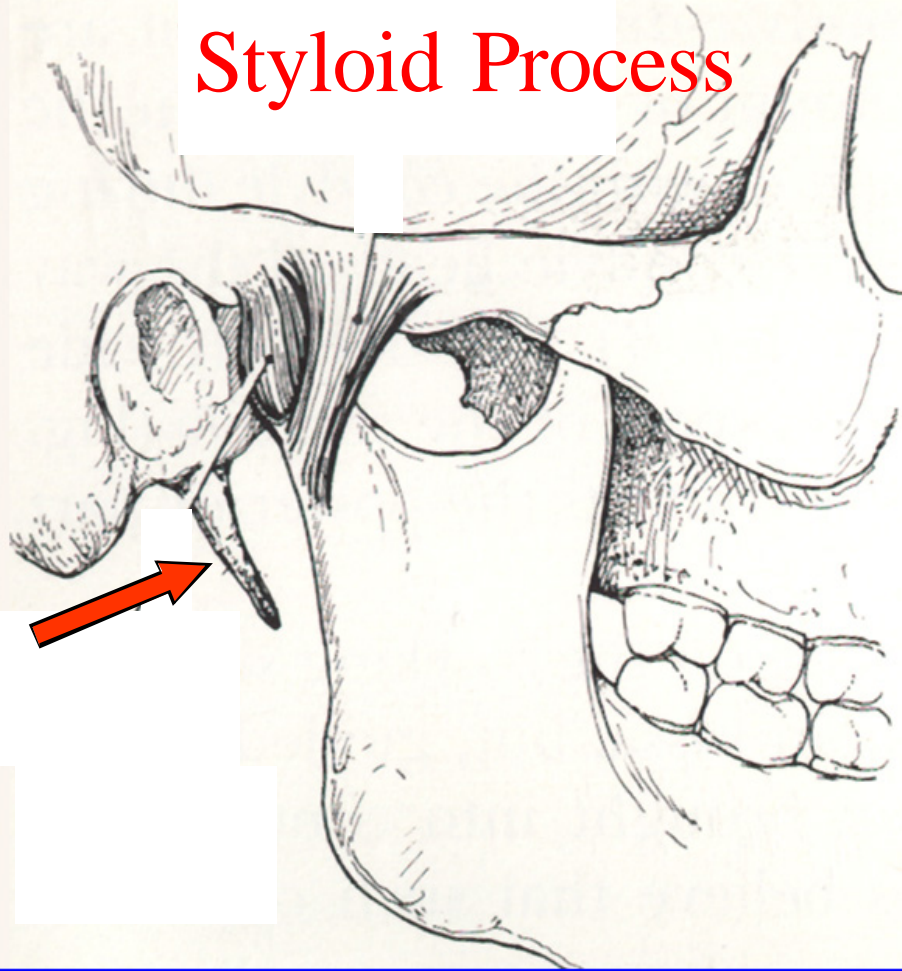

Menu

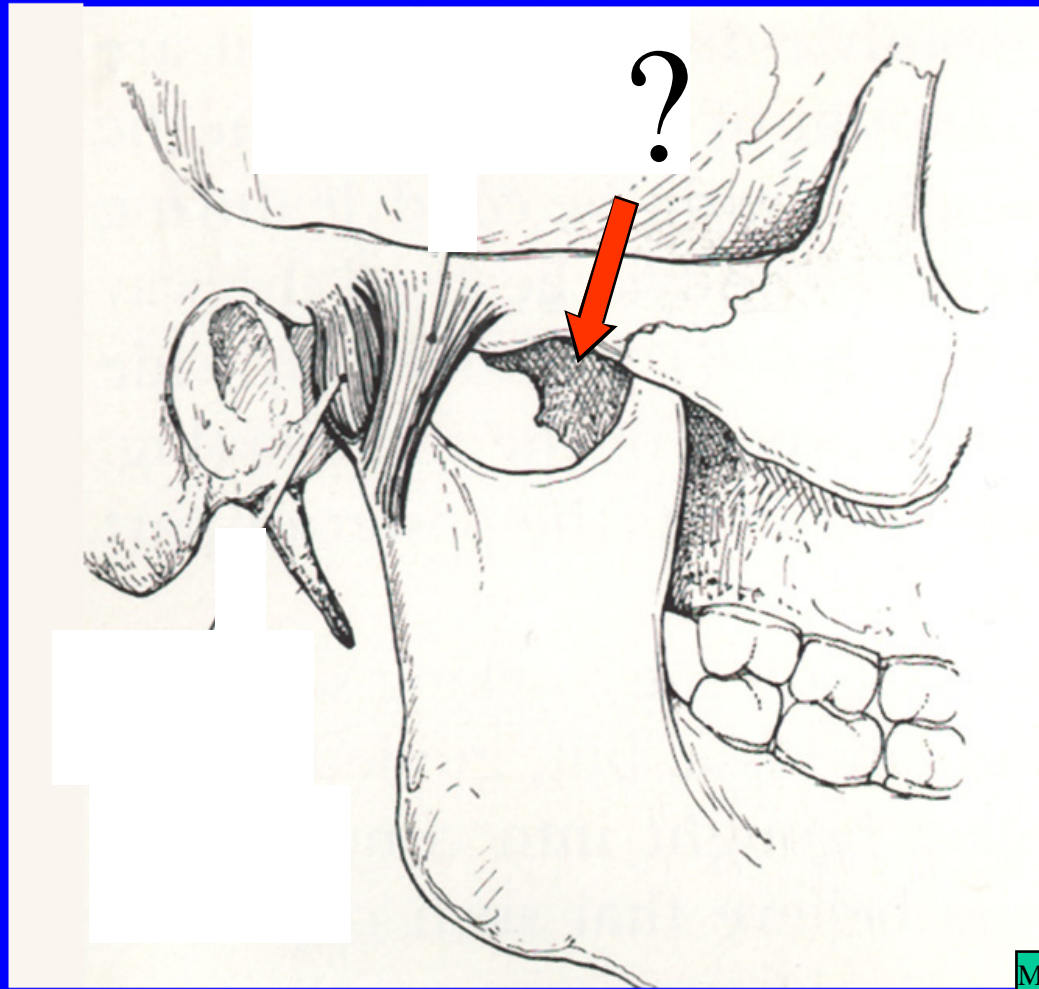

Menu

# Lateral Pterygoid Plate



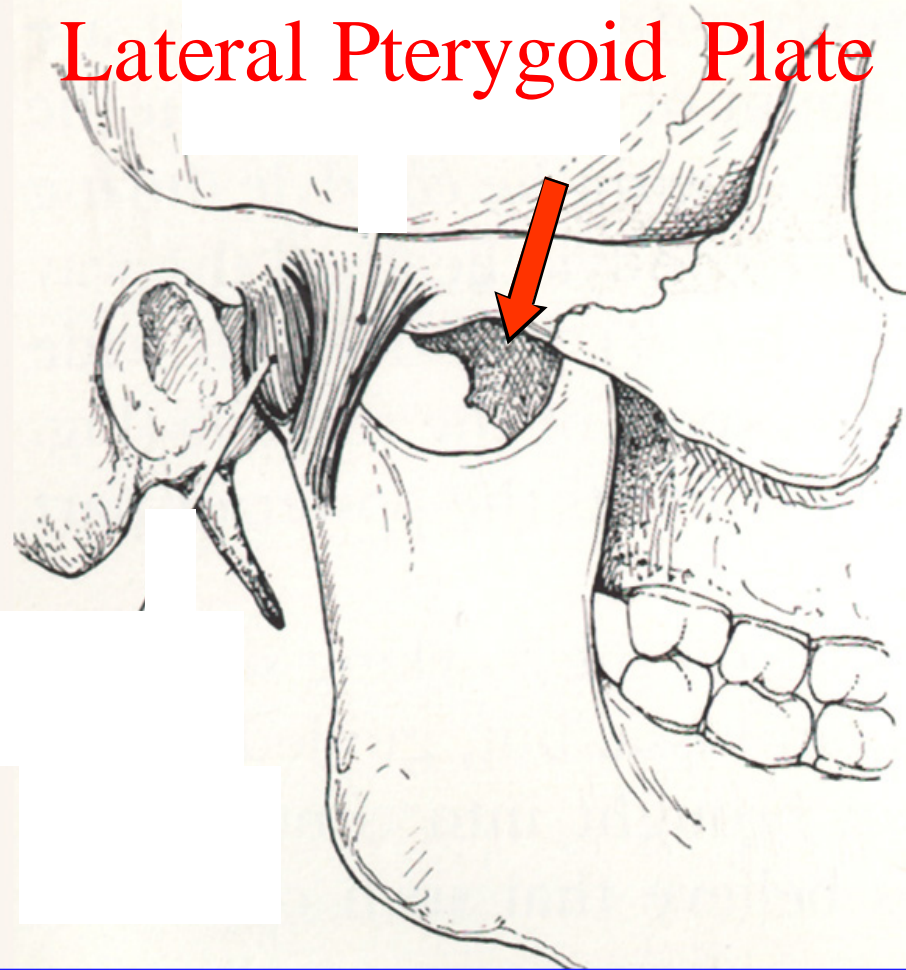

Menu

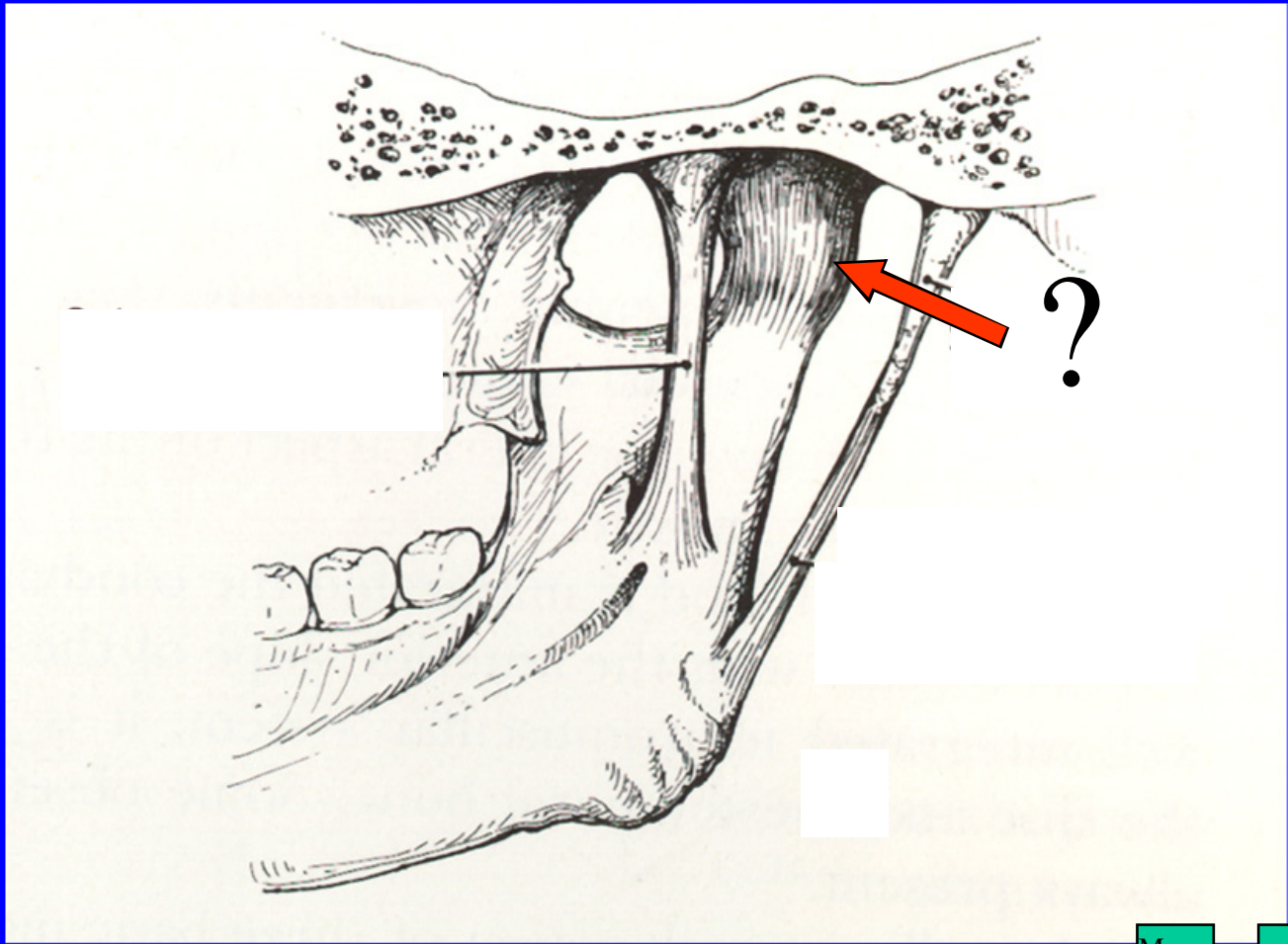

Menu



# Capsular Ligament

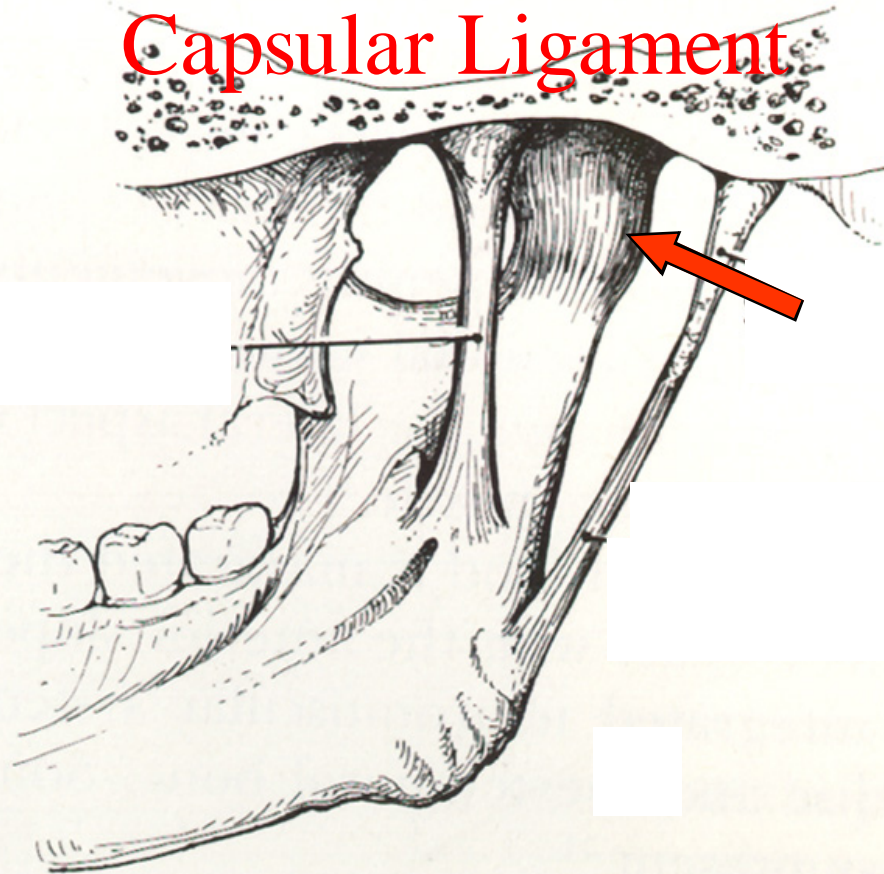

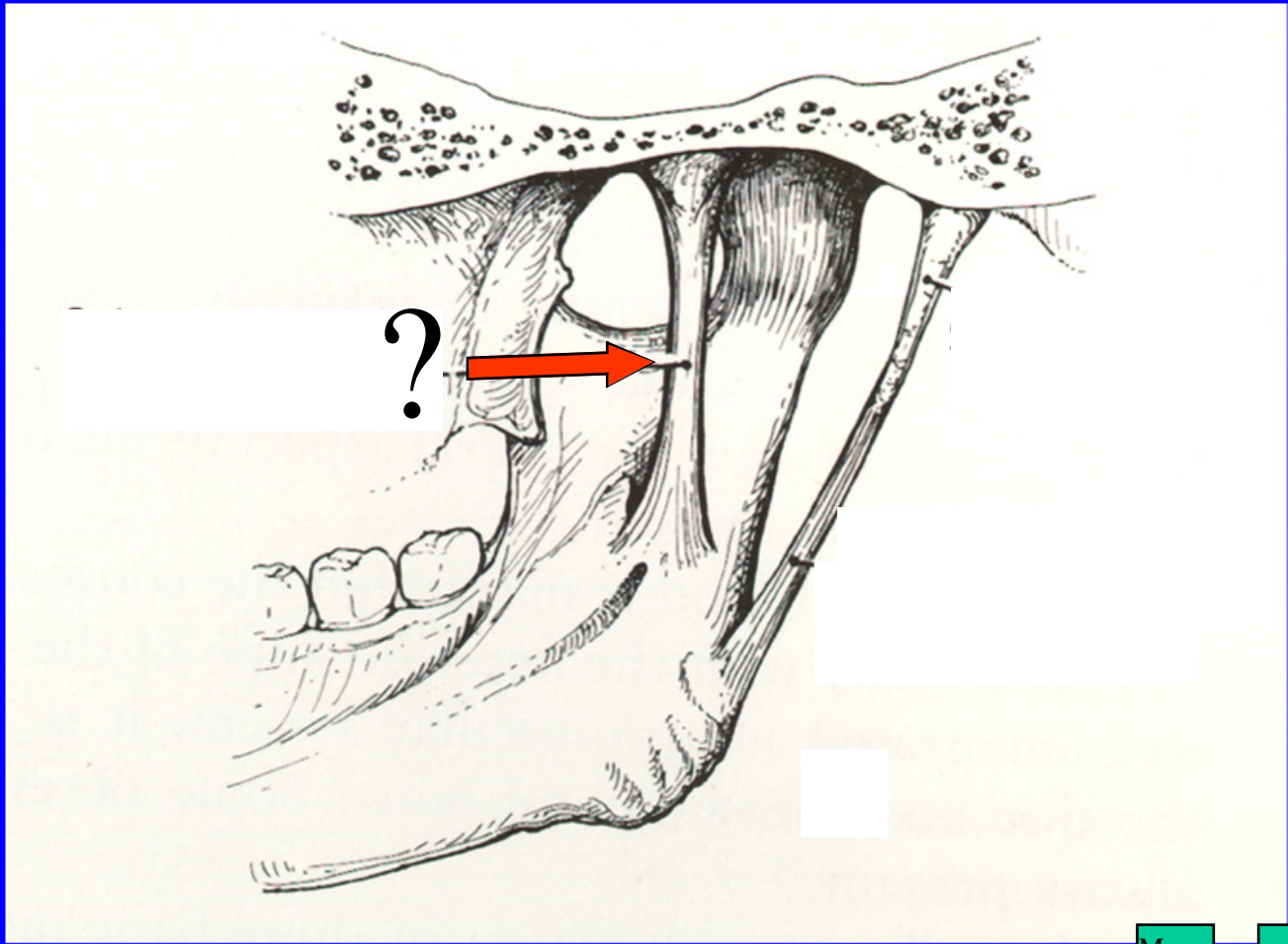

Menu

# Sphenomandibular Ligament



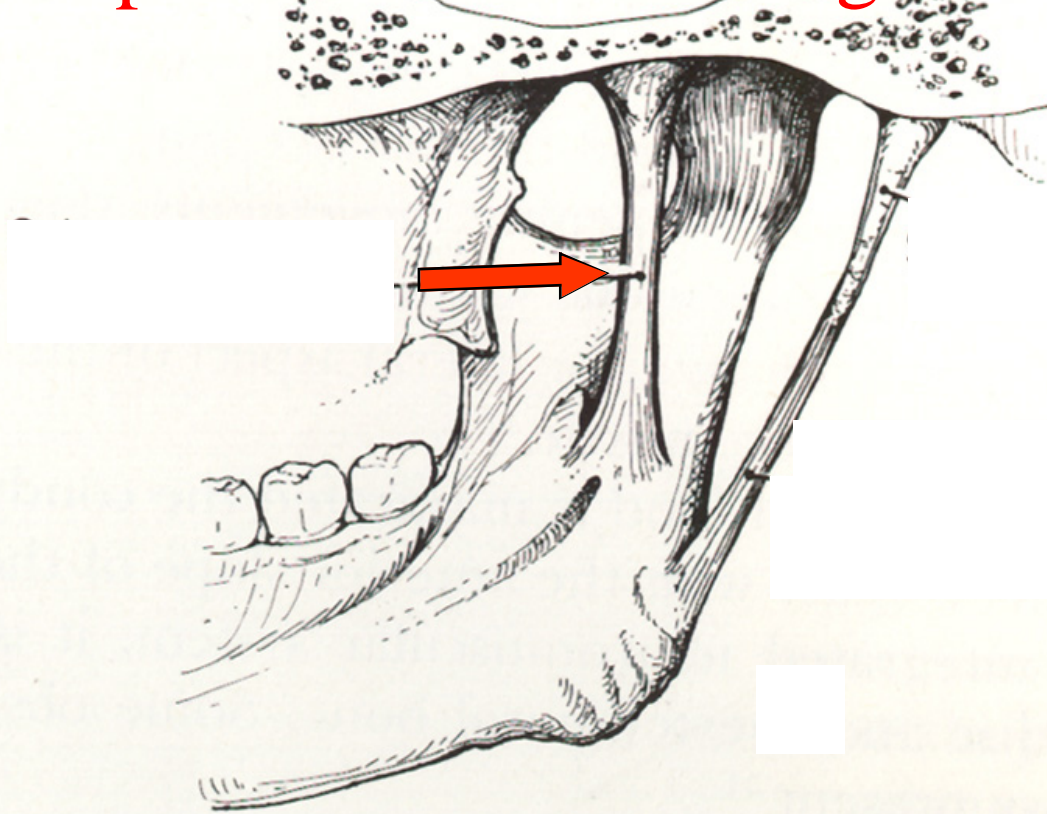

Menu

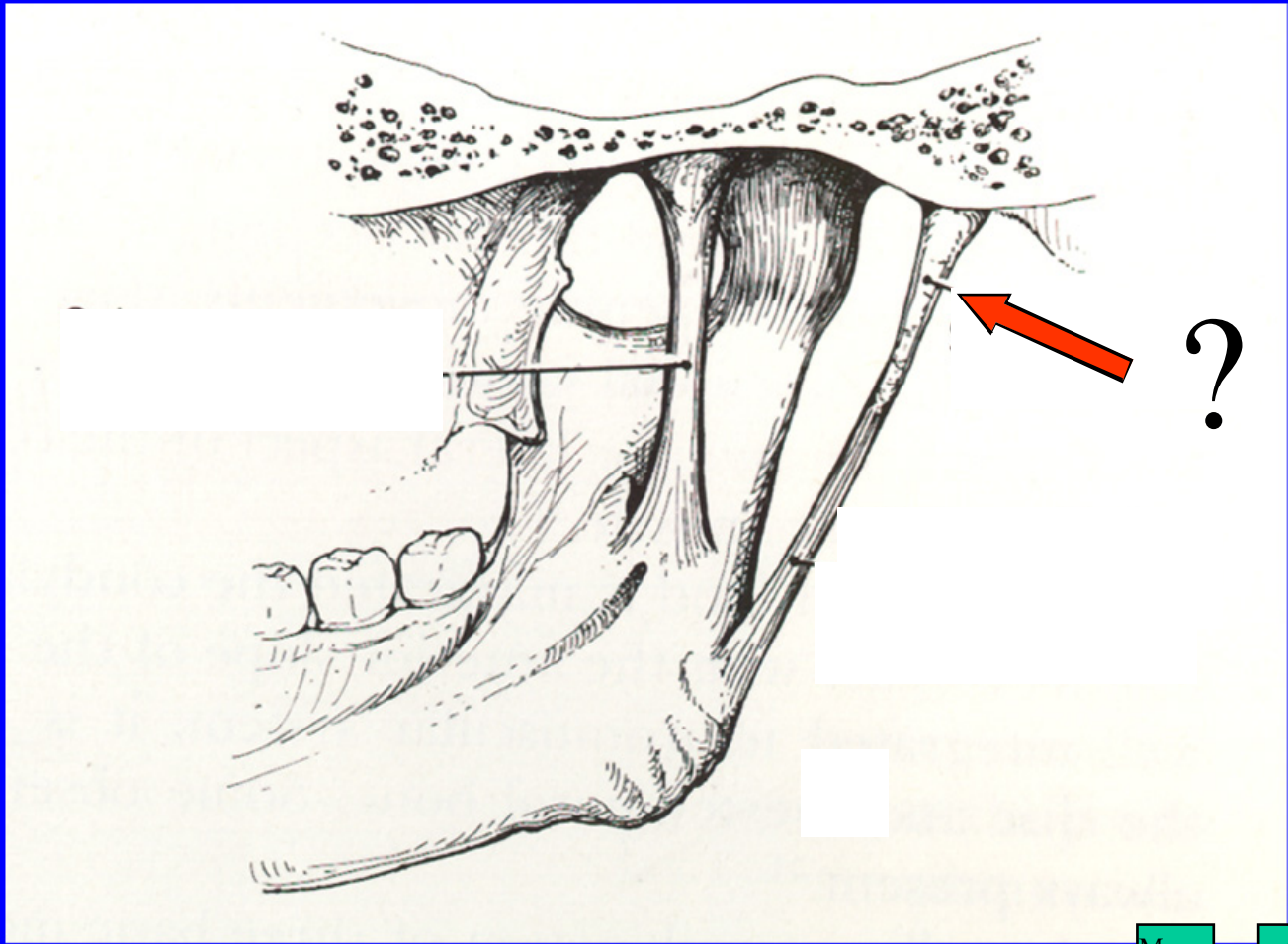

Menu

# Styloid Process



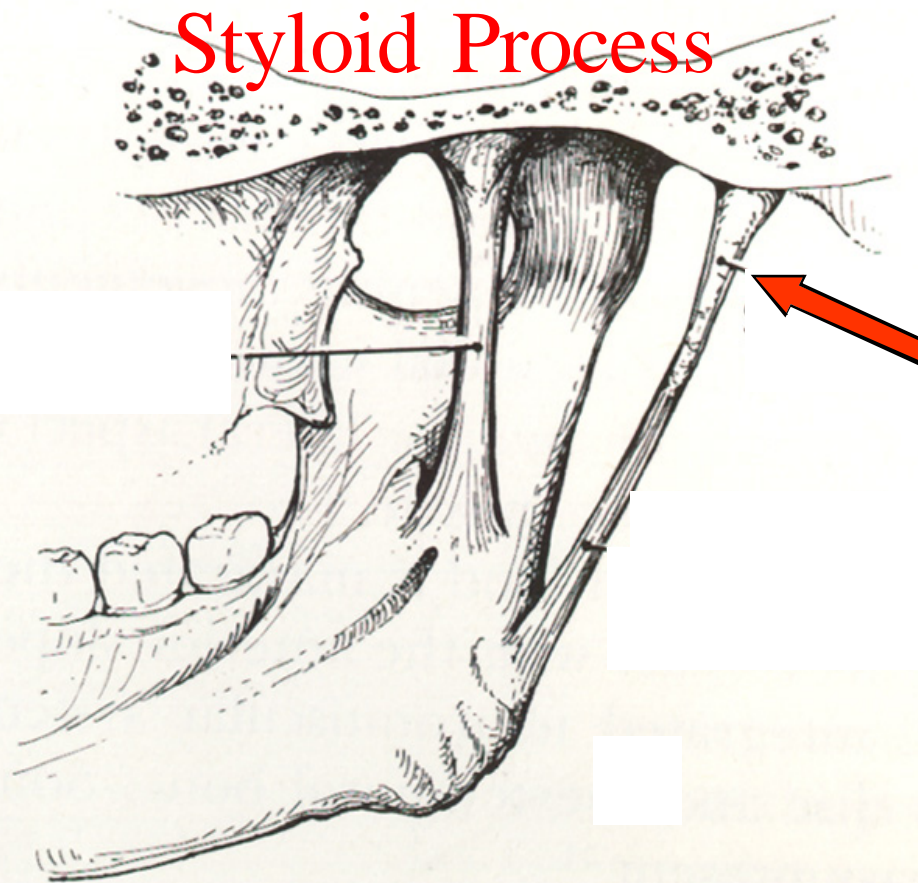

Menu

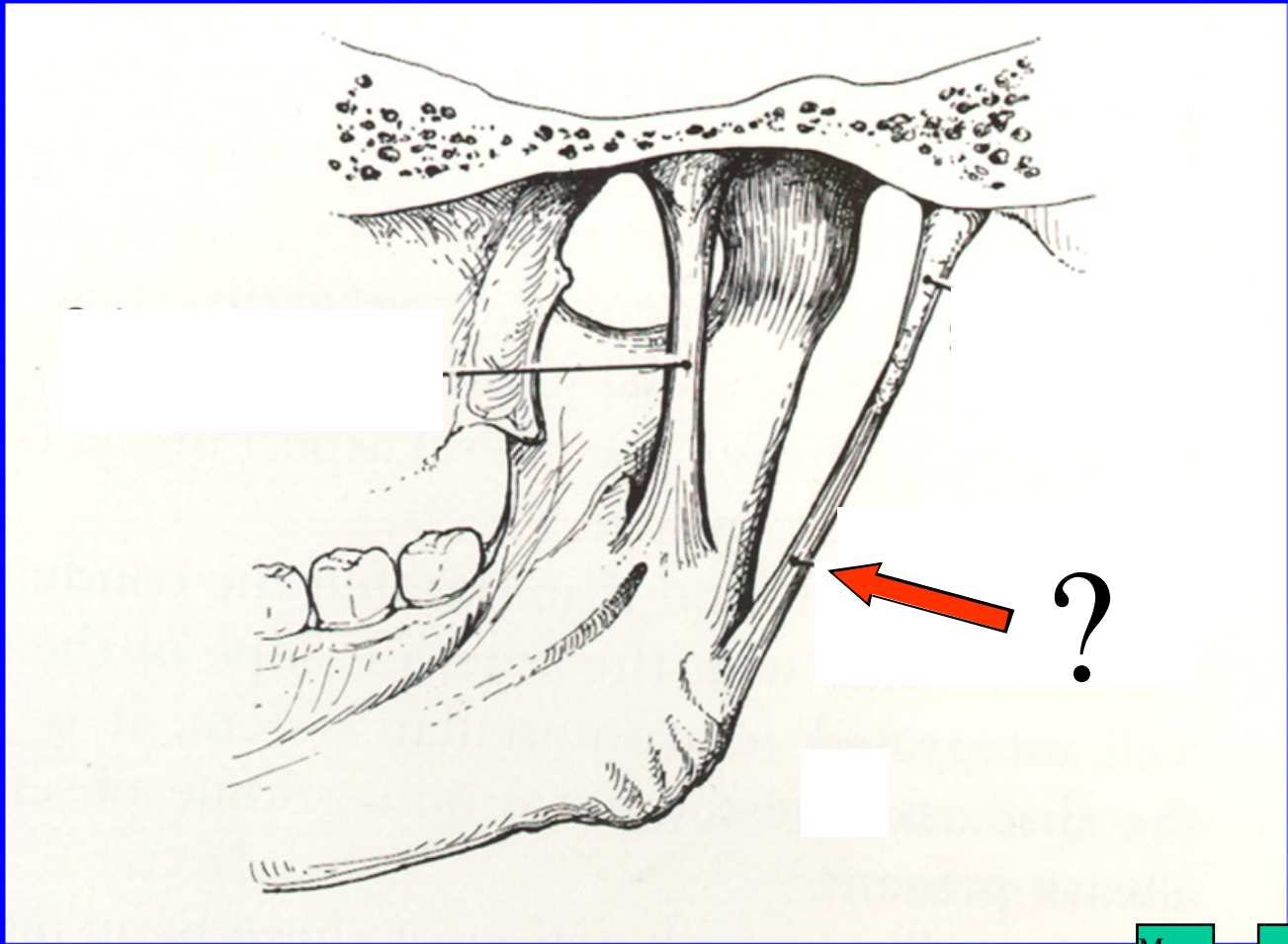

Menu



# Stylomandibular Ligament

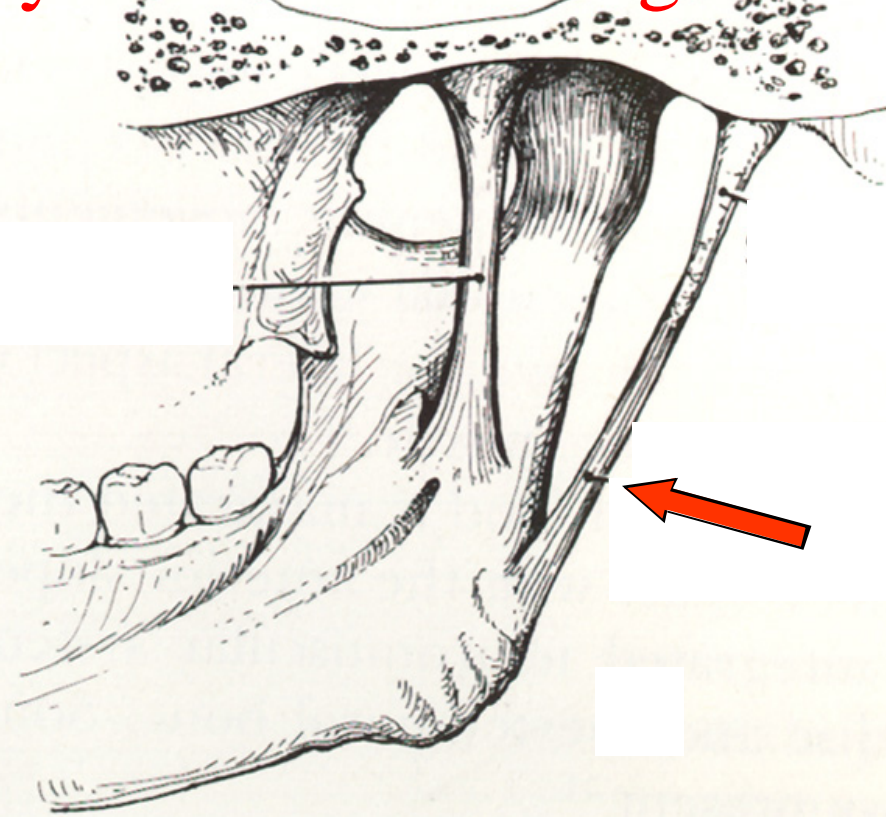

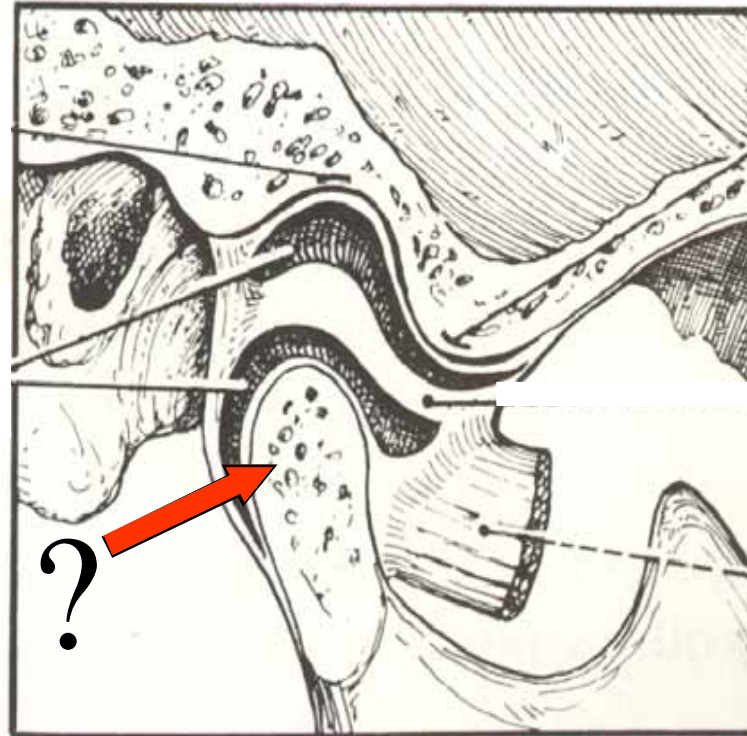

Menu

# Head of the Condyle



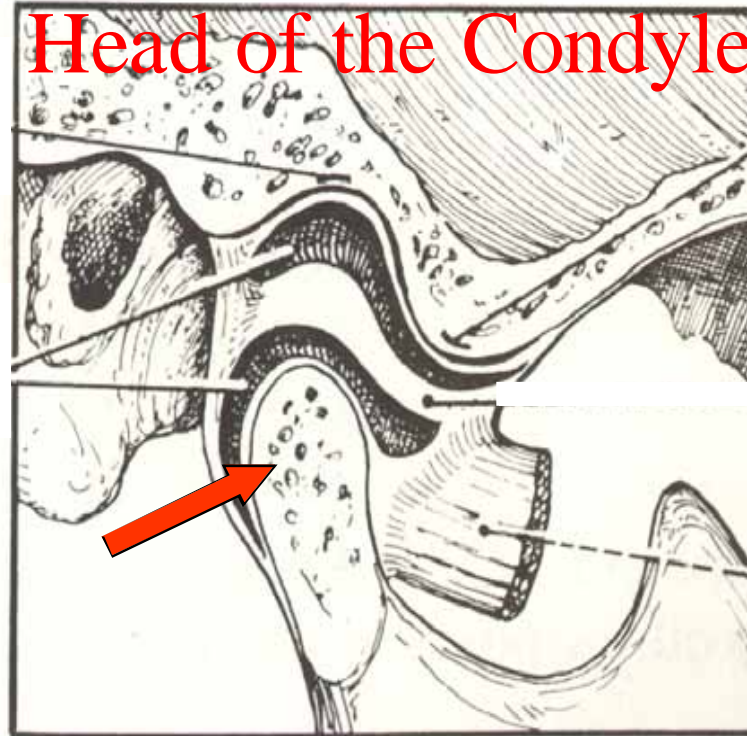

Menu

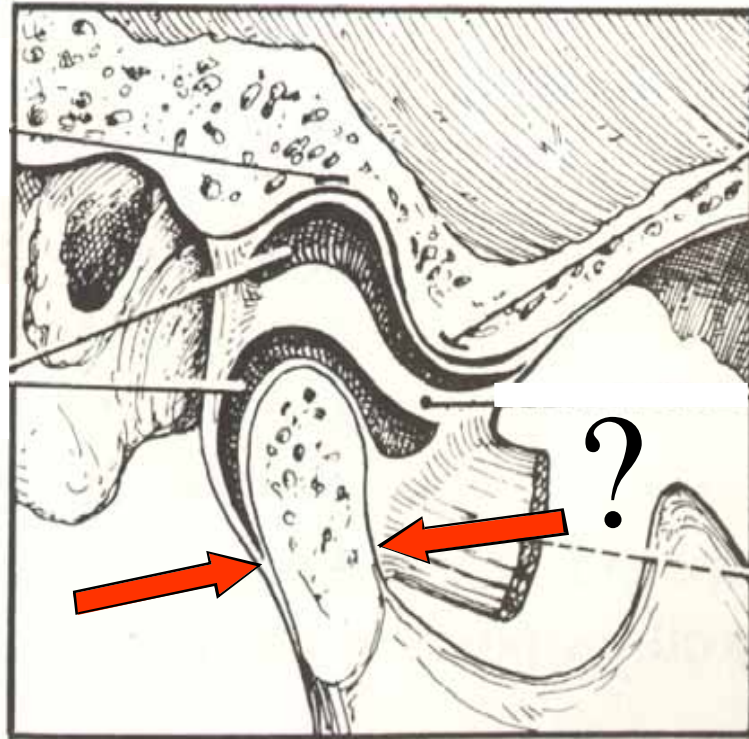

Menu



# Neck of the Condyle

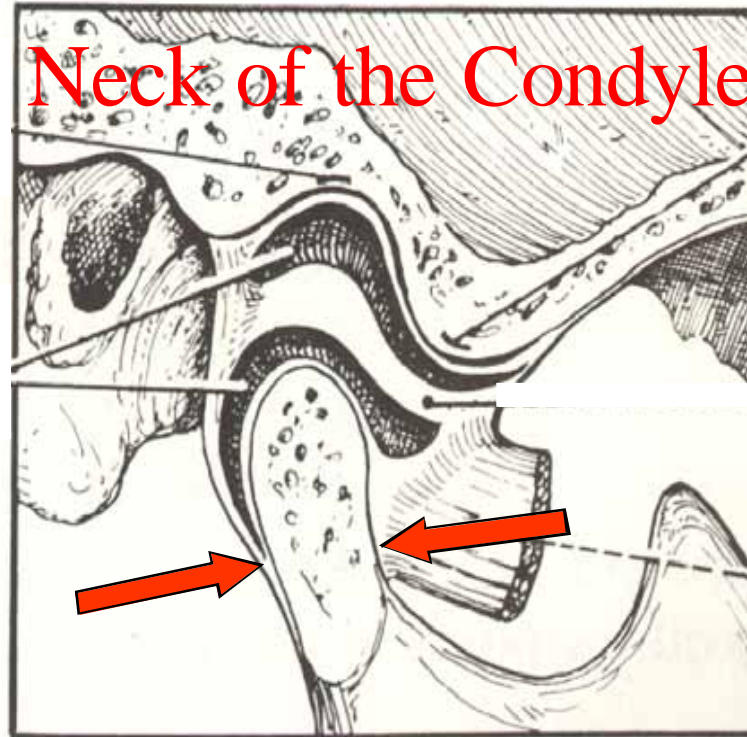

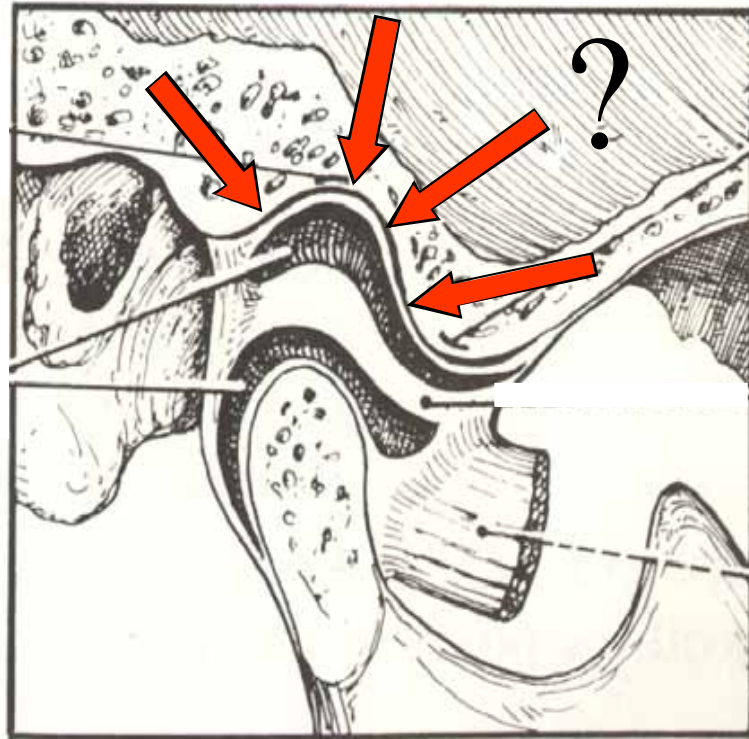

Menu

# Glenoid Fossa



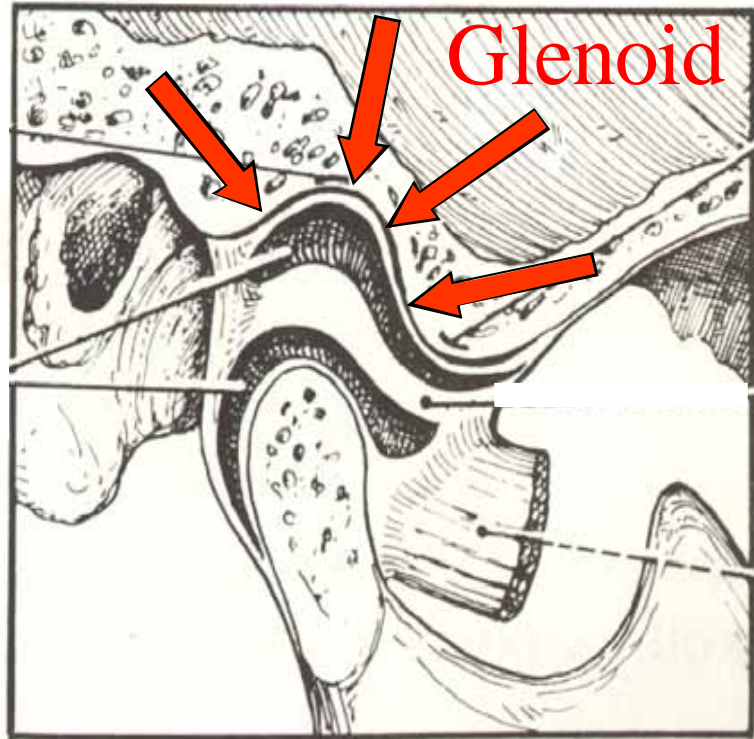

Menu



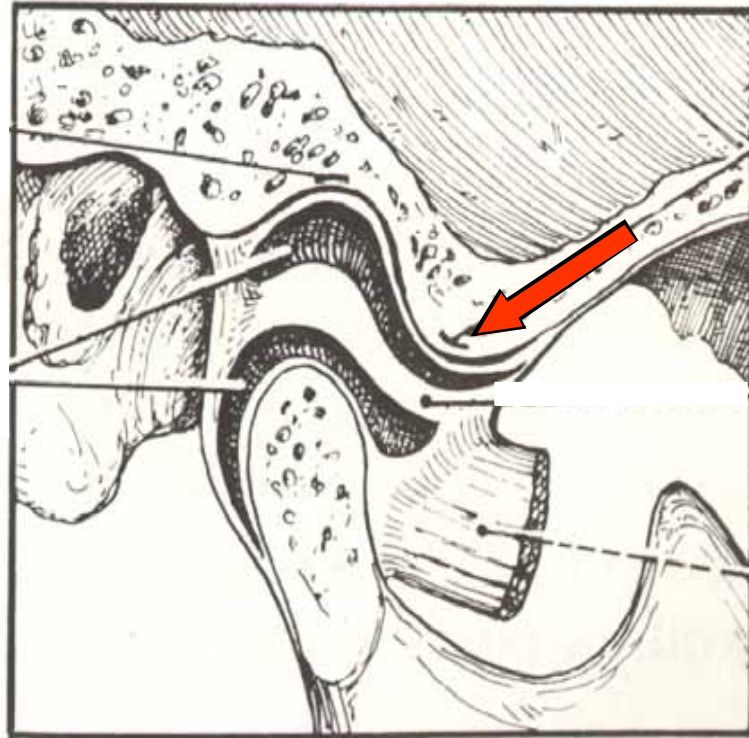

?

Menu

# Articular Eminence



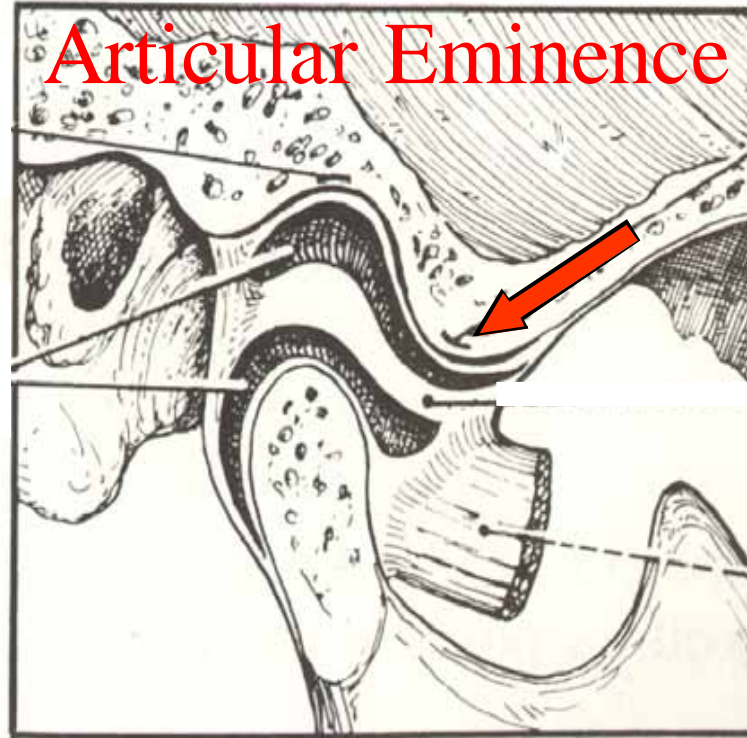

Menu





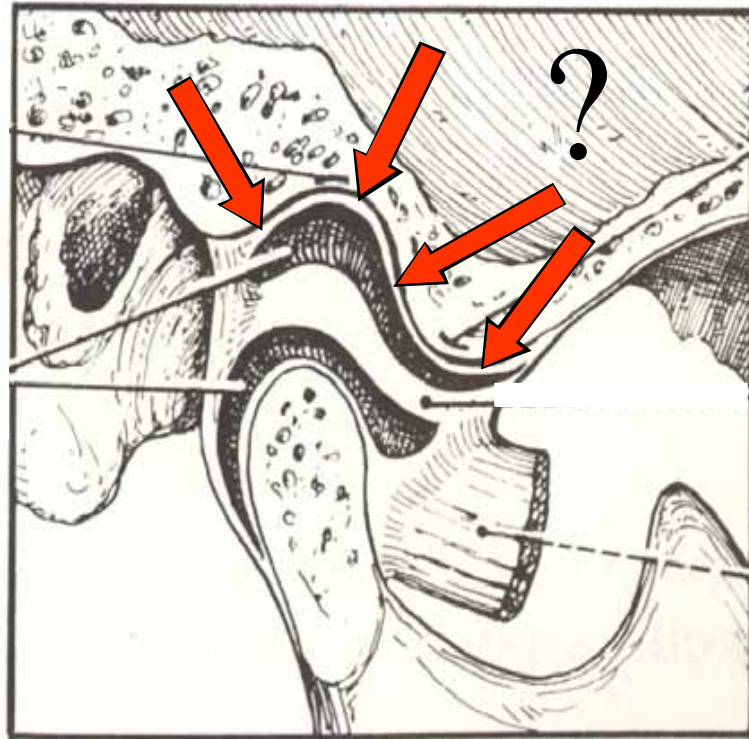

Menu



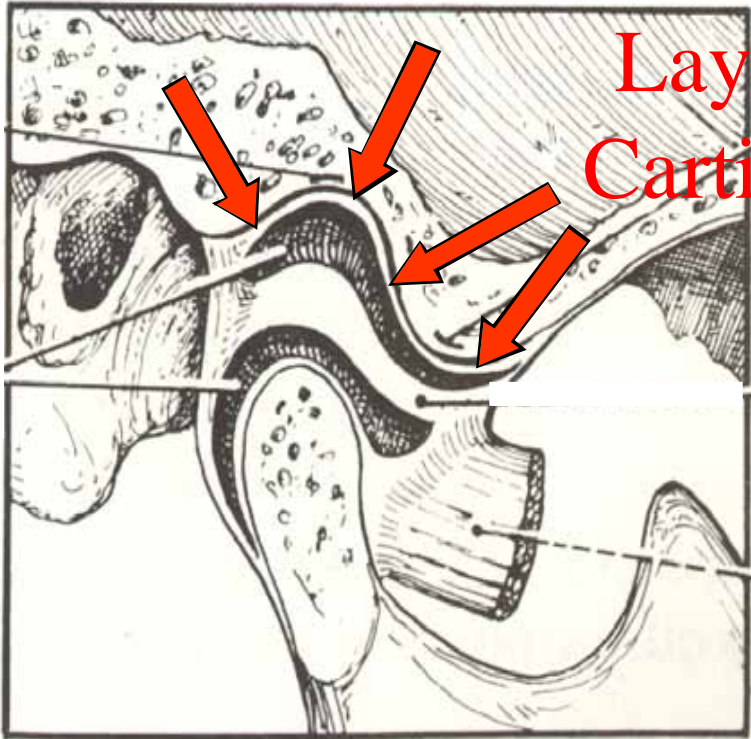

Layer of  
Cartilage

Menu



Layer of  
Cartilage



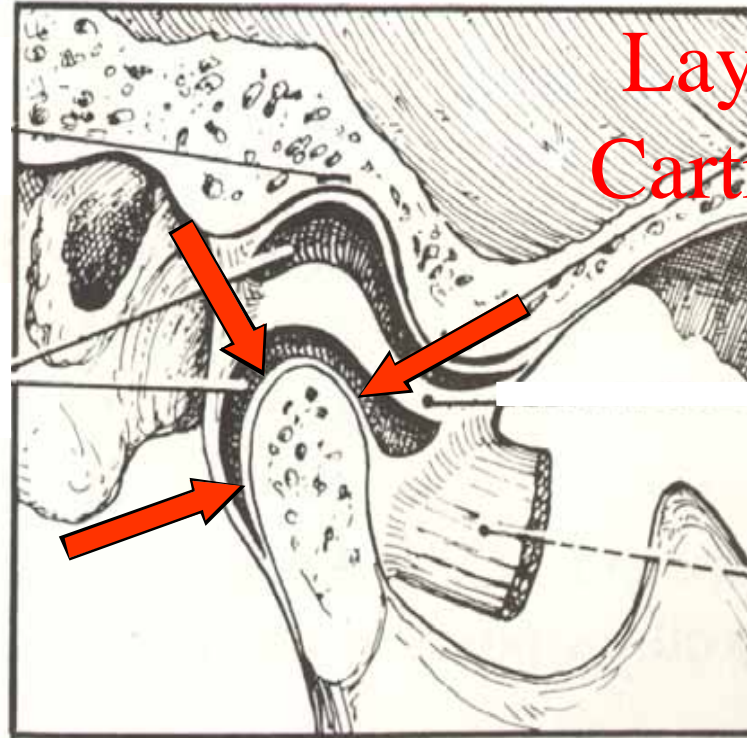

?

Menu

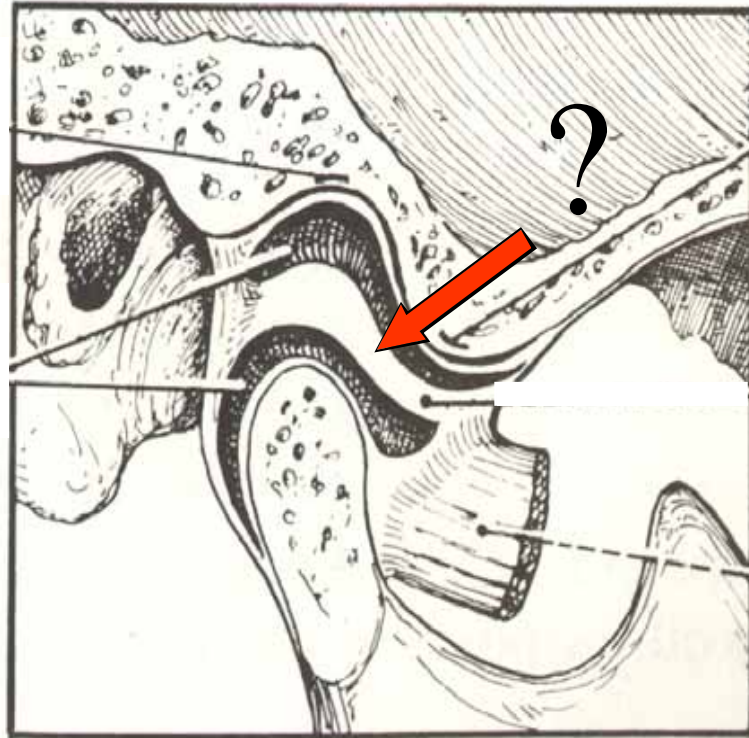

Menu



# Articular Disc



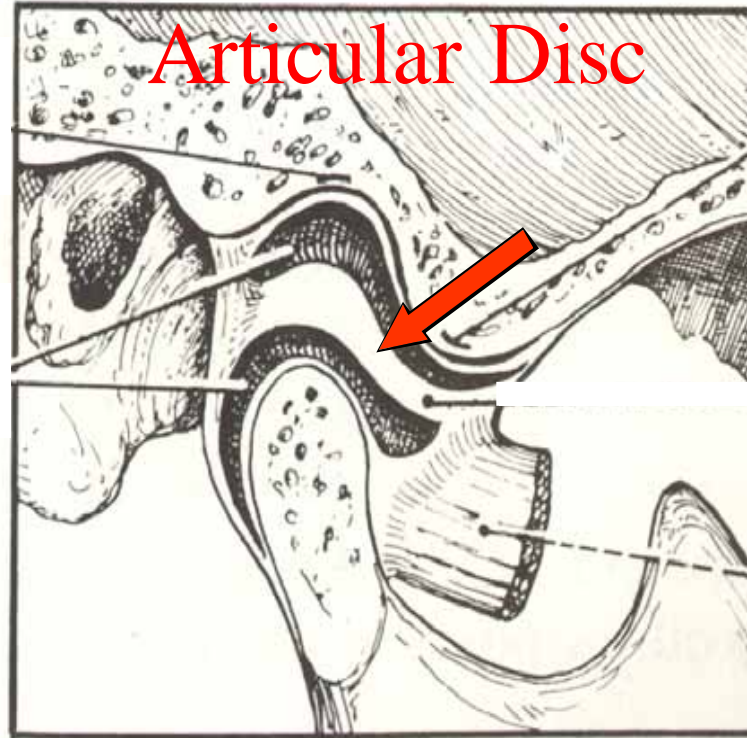

## Innervated Anterior Aspect



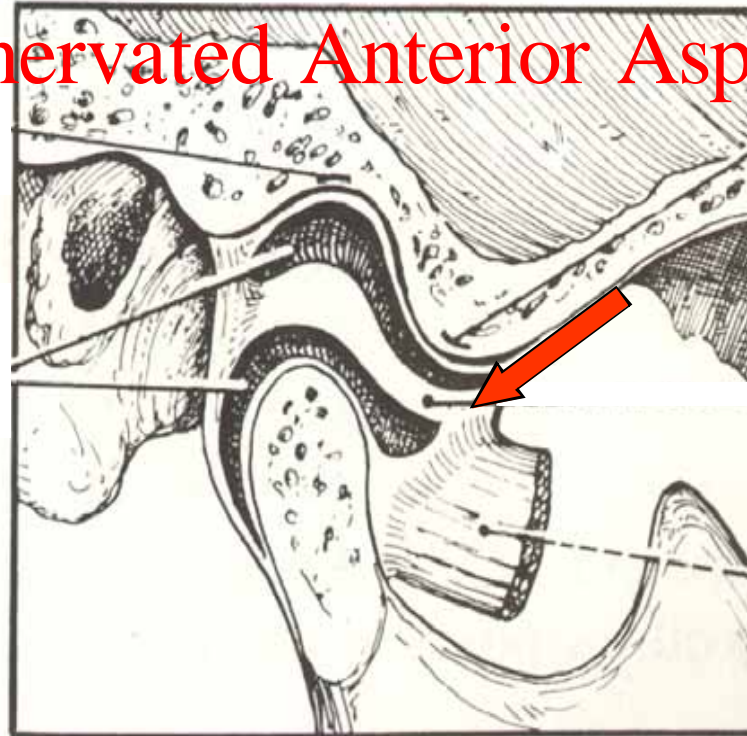

Menu



## Non-innervated Middle Aspect



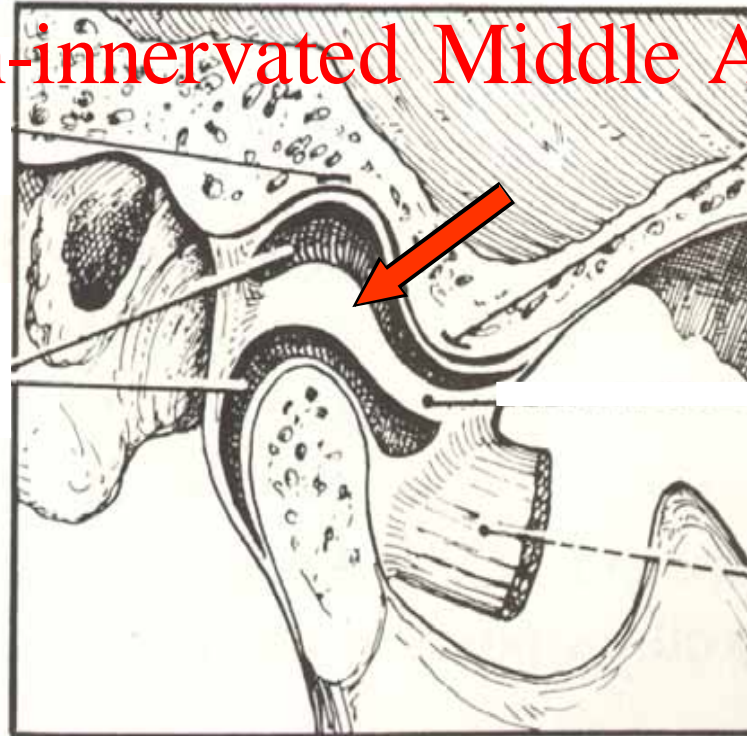

Menu

## Innervated Posterior Aspect



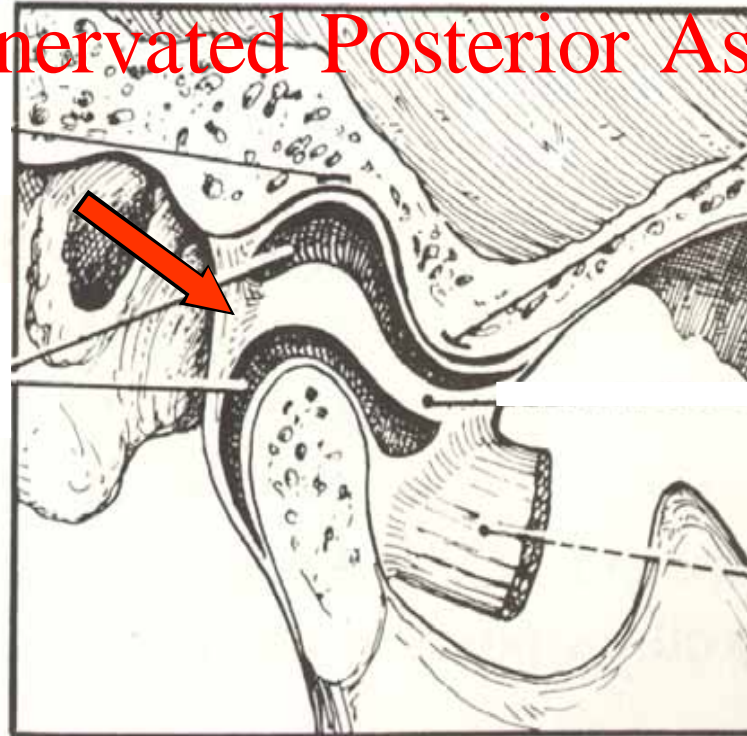

Menu

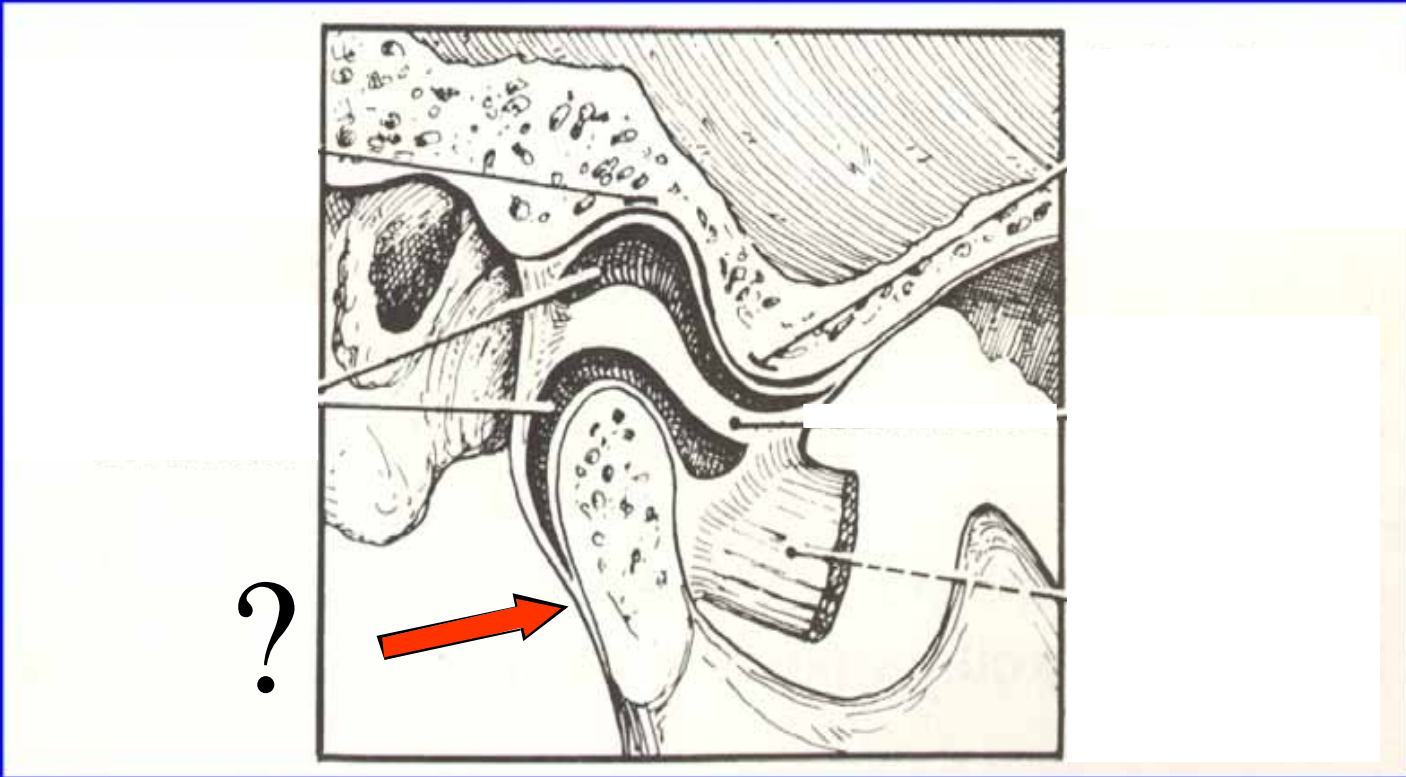

Menu



# Attachment of the Disc to the Neck of the Condyle

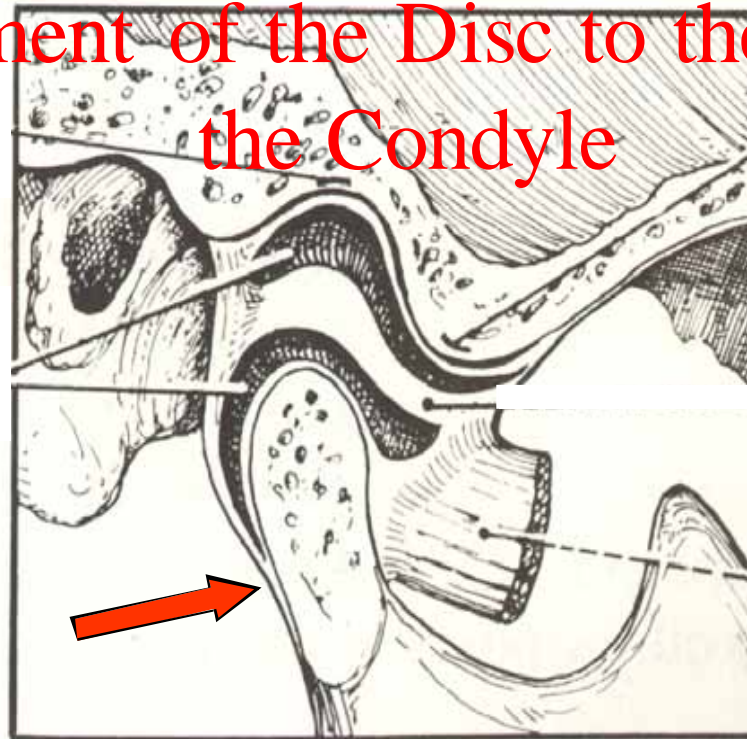

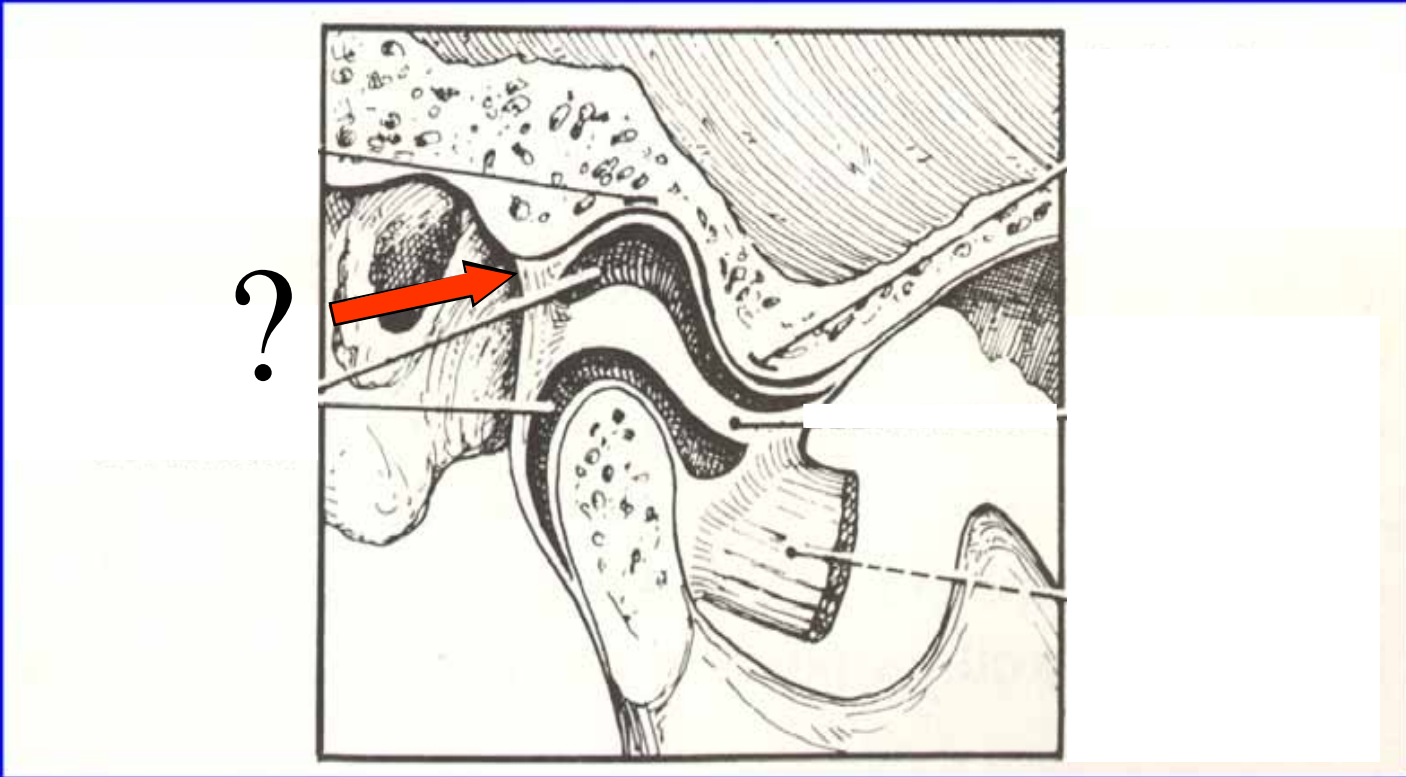

Menu



# Attachment of the Articular Disc to the Posterior Aspect of the Glenoid Fossa



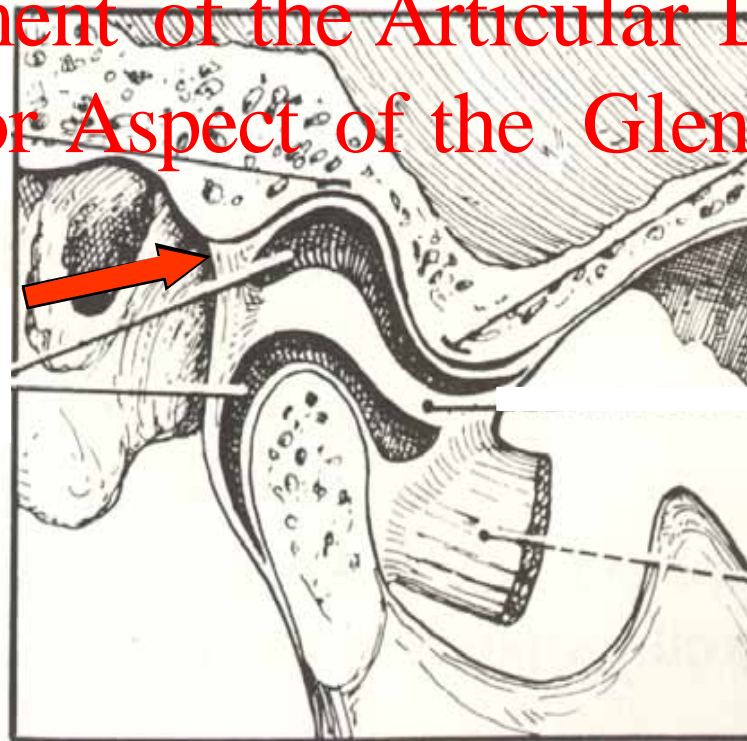

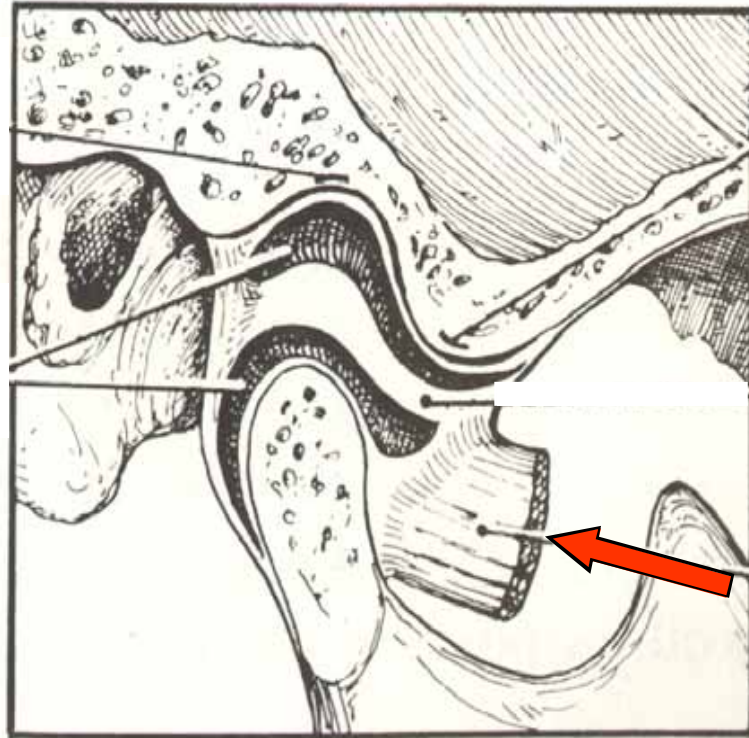

?

Menu

# Lateral Pterygoid Muscle



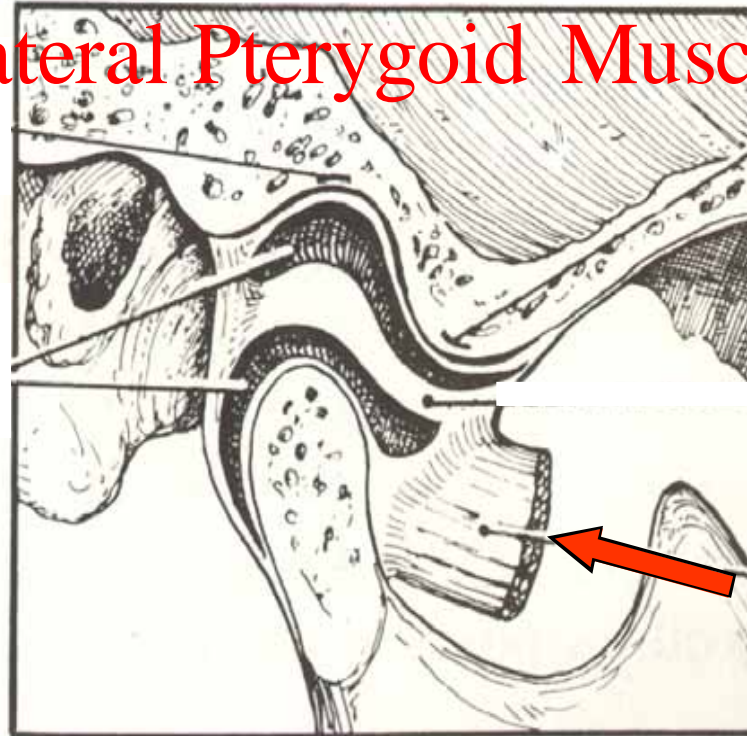

Menu

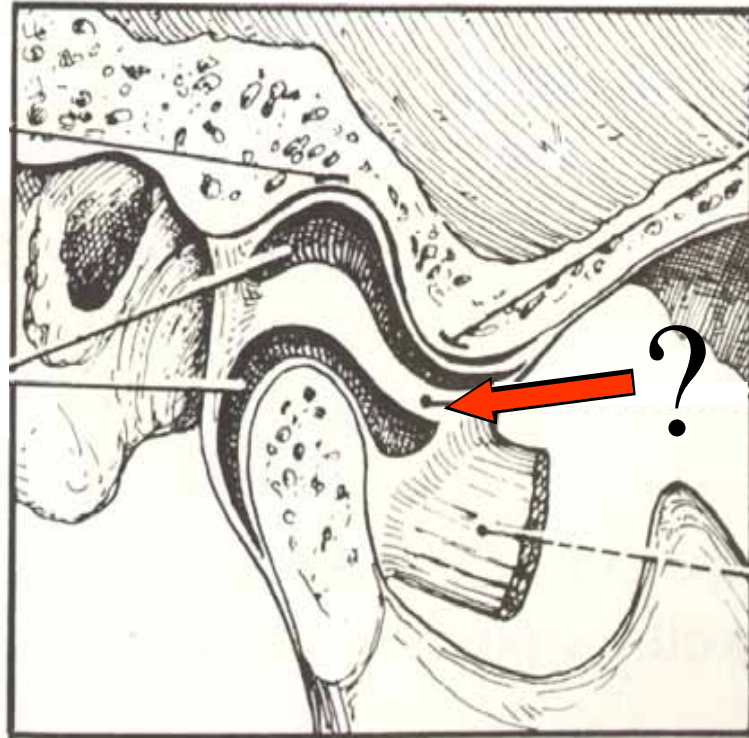

Menu



## Attachment of the Lateral Pterygoid Muscle to the Articular Disc

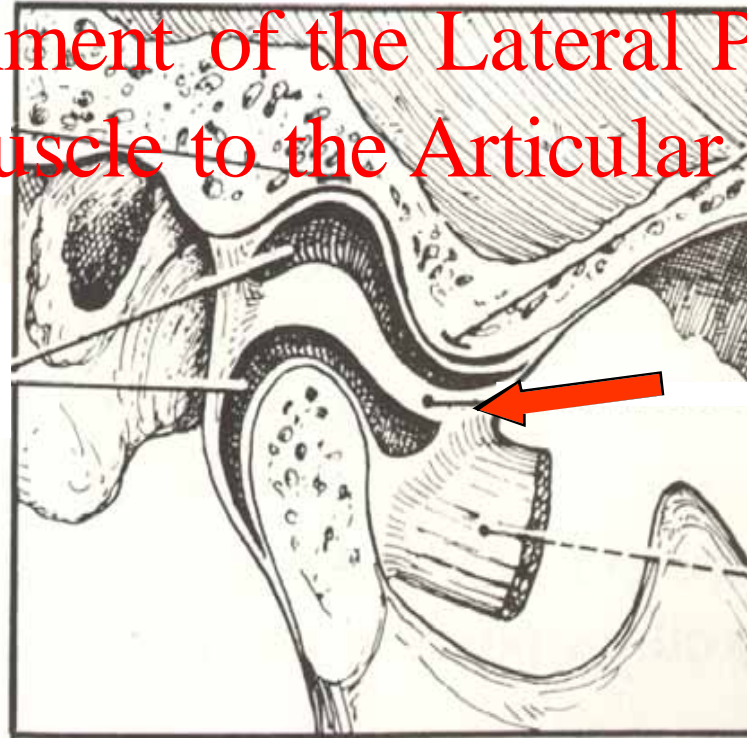

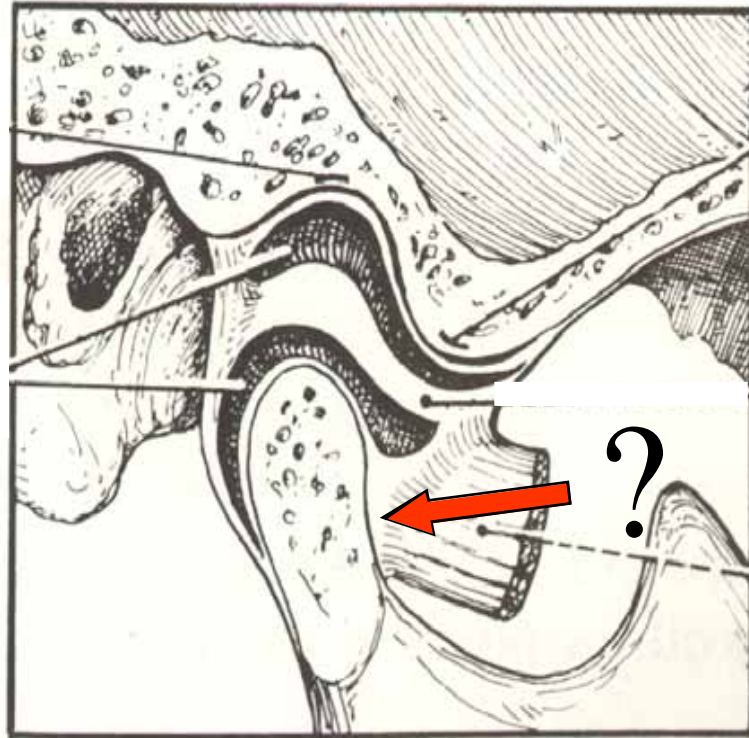

Menu



## Attachment of the Lateral Pterygoid Muscle to the Neck of the Condyle



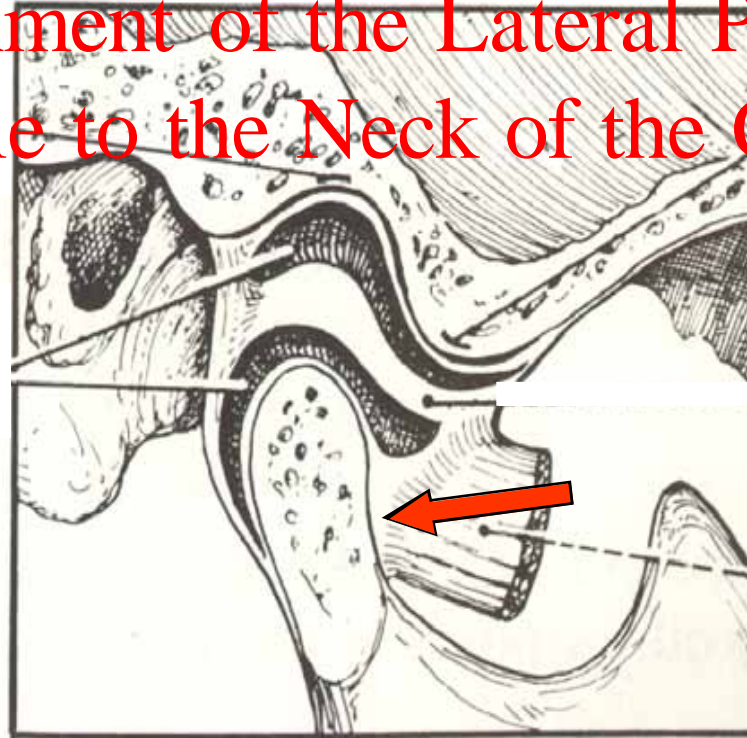

?



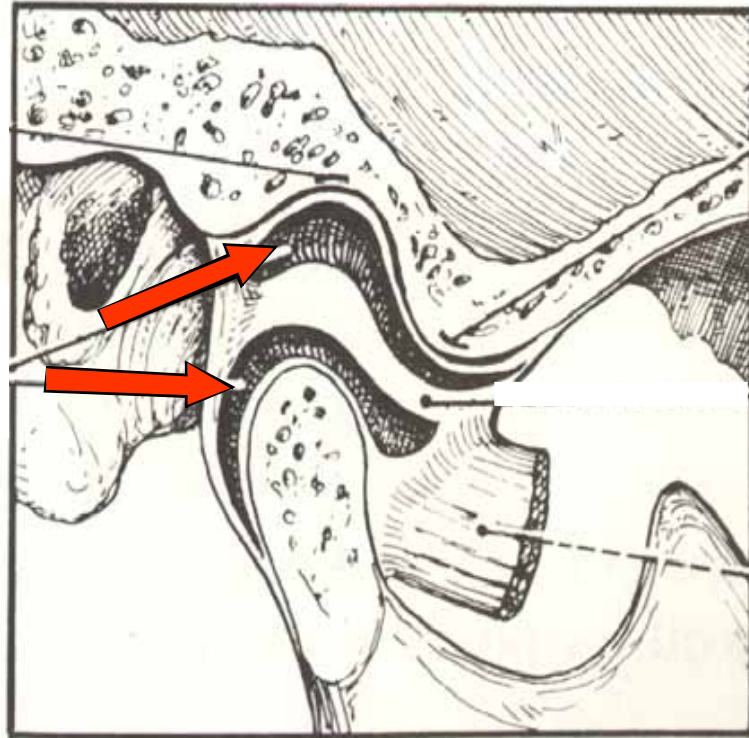

Menu

# Synovial Cavities



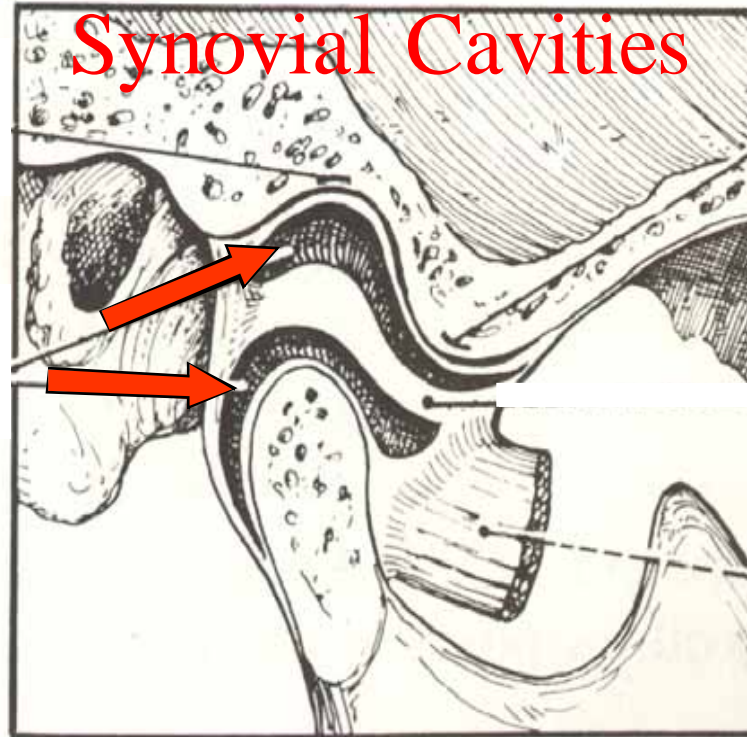

Menu

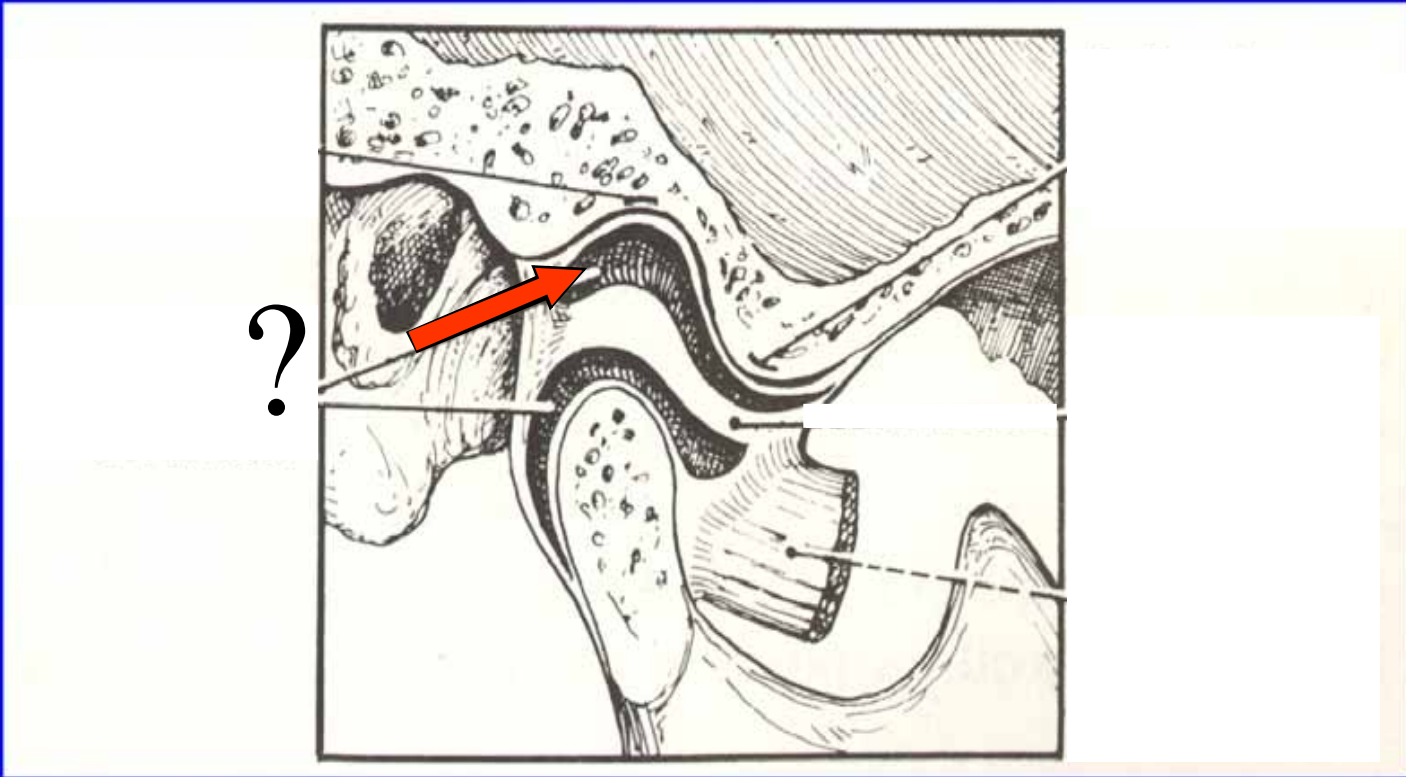

Menu

# Upper Compartment



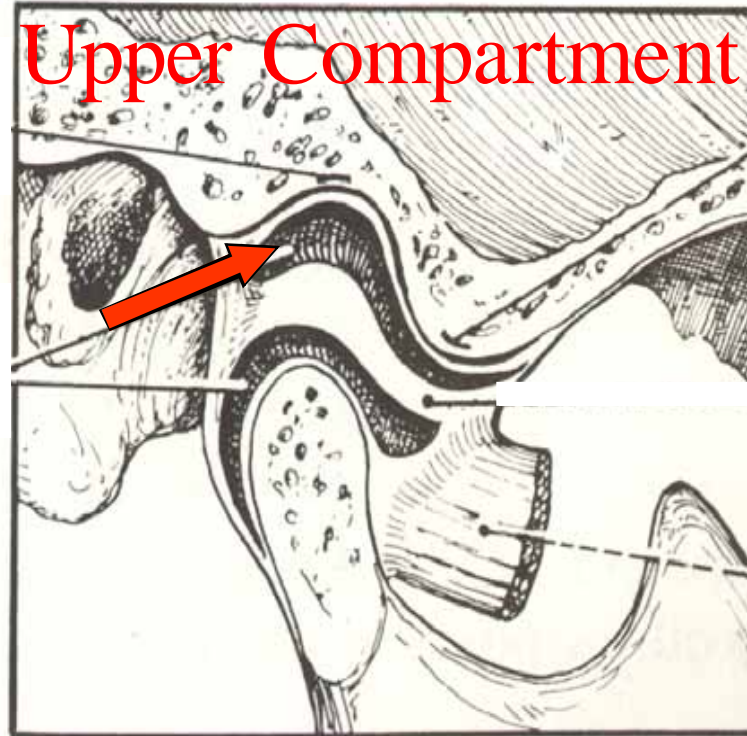

Menu

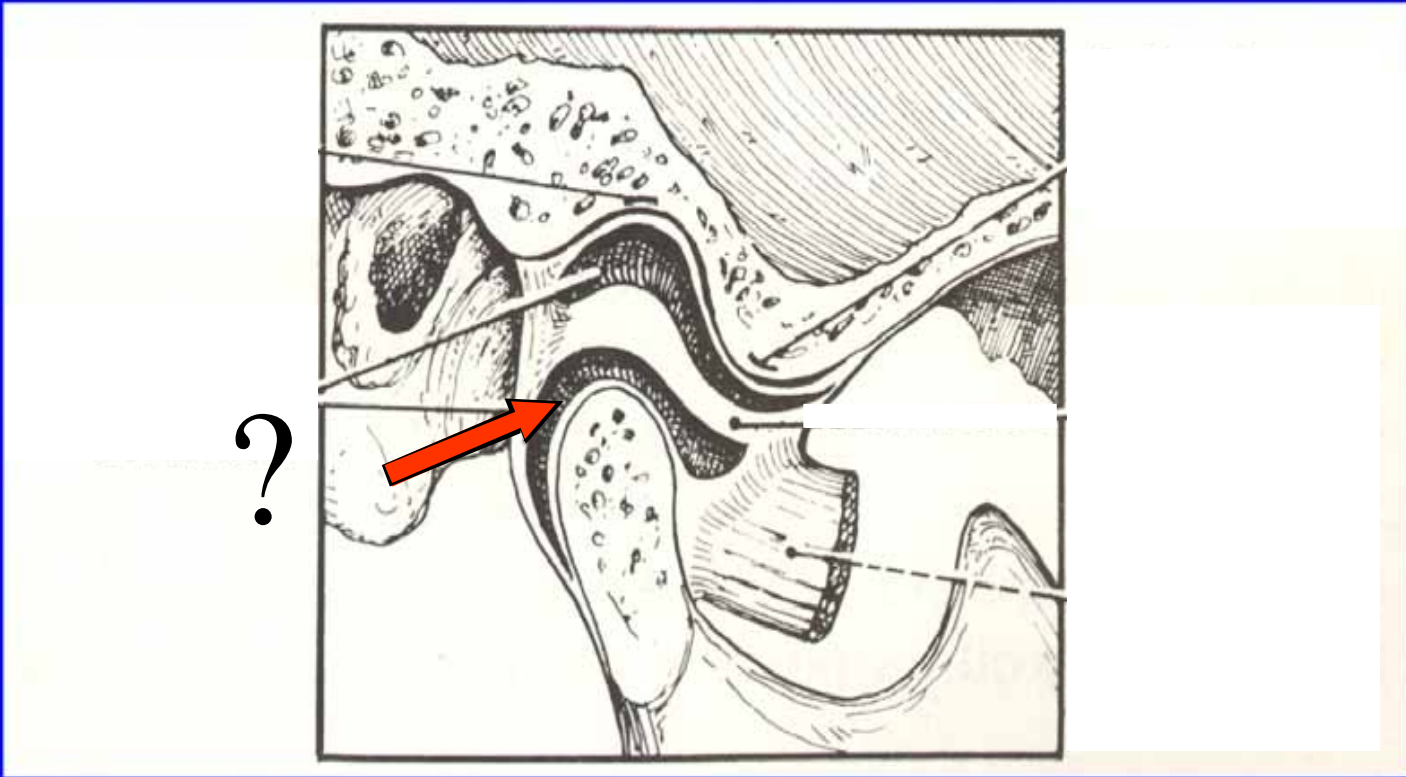

Menu



# Lower Compartment



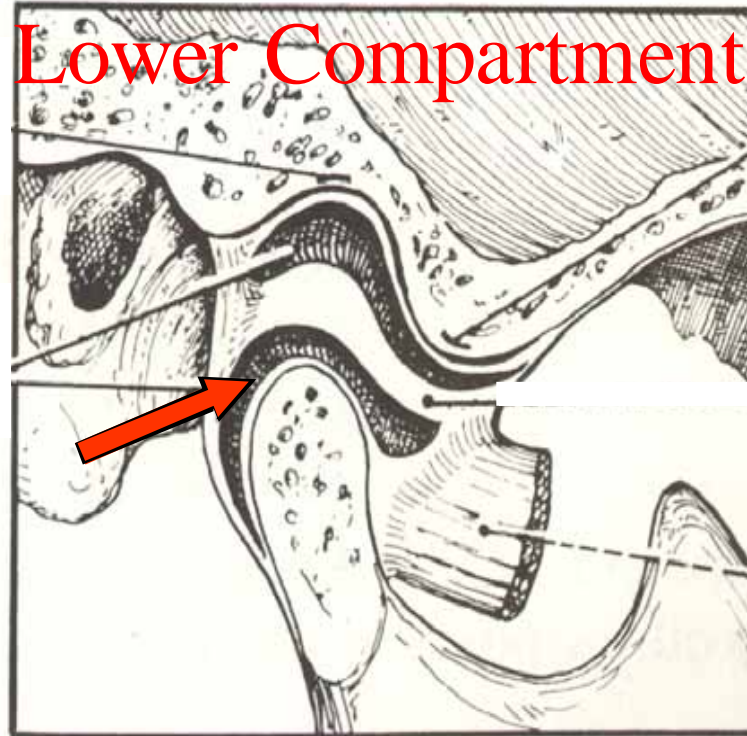

Menu



The End

Menu

