Anatomy of the Nose

Menu



Nasal Bone



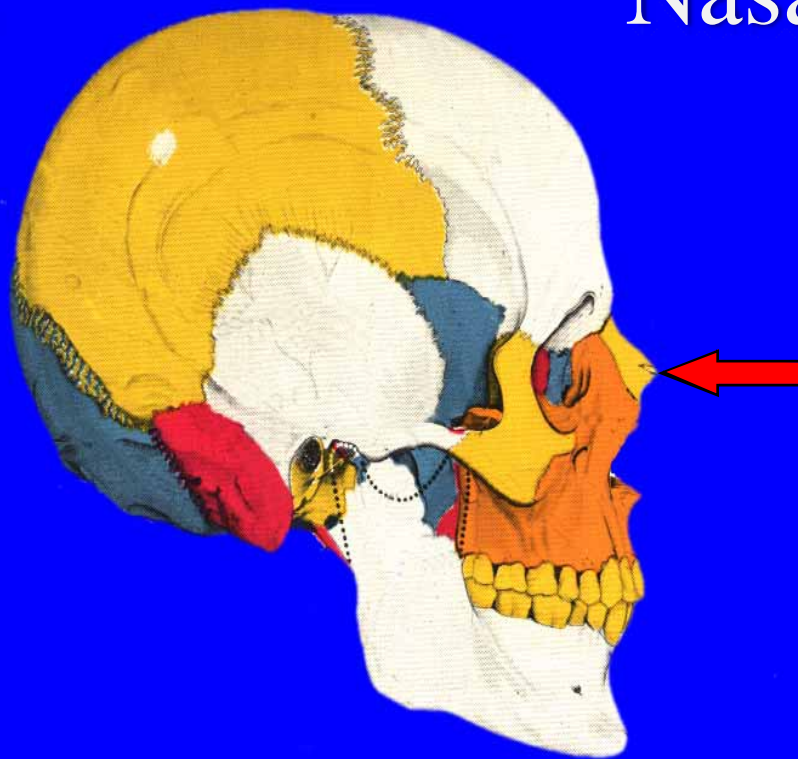

Menu



Nasal Spine



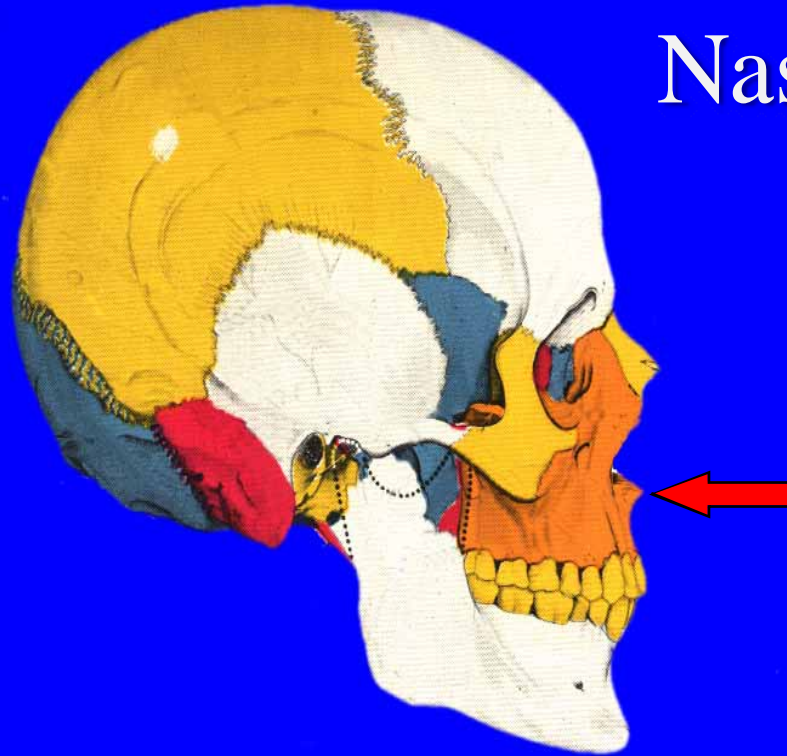

Menu



Lacrimal Duct



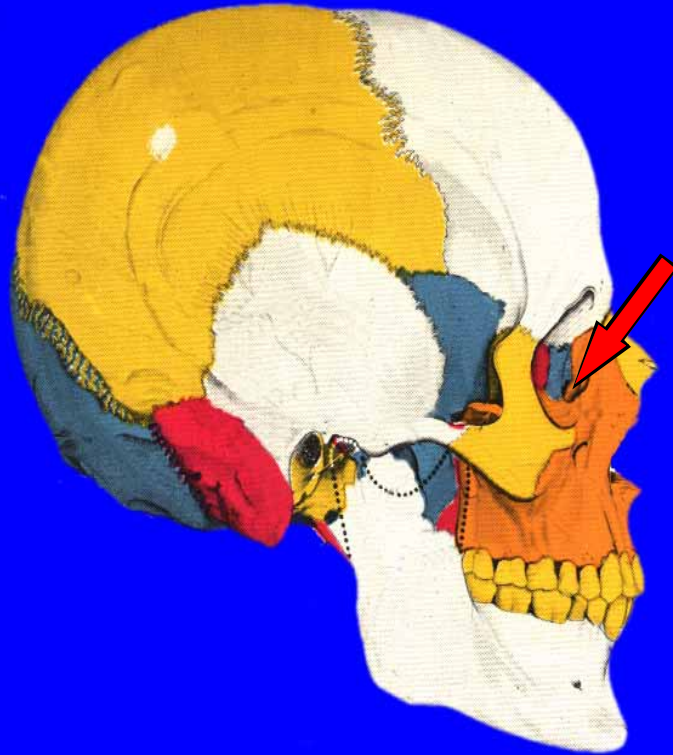

Menu

Nasal Cartilages



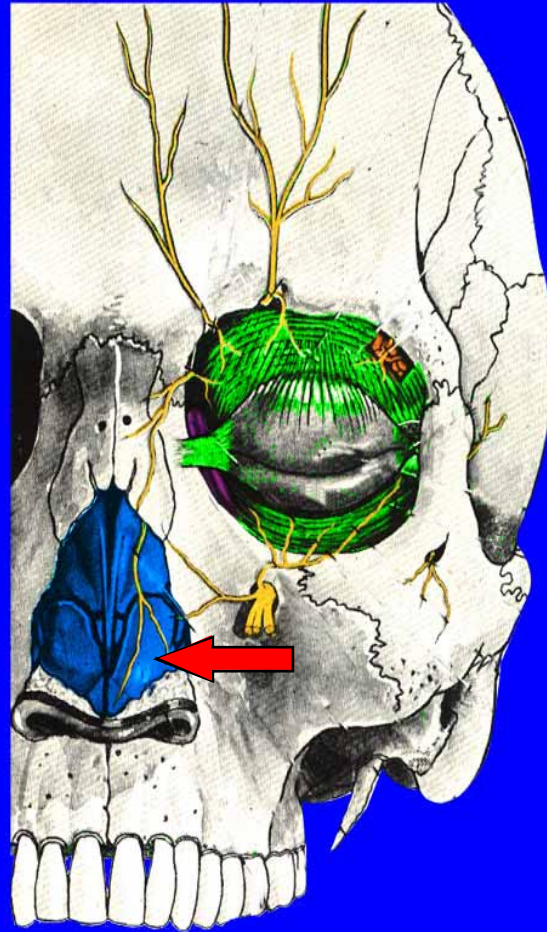

Menu





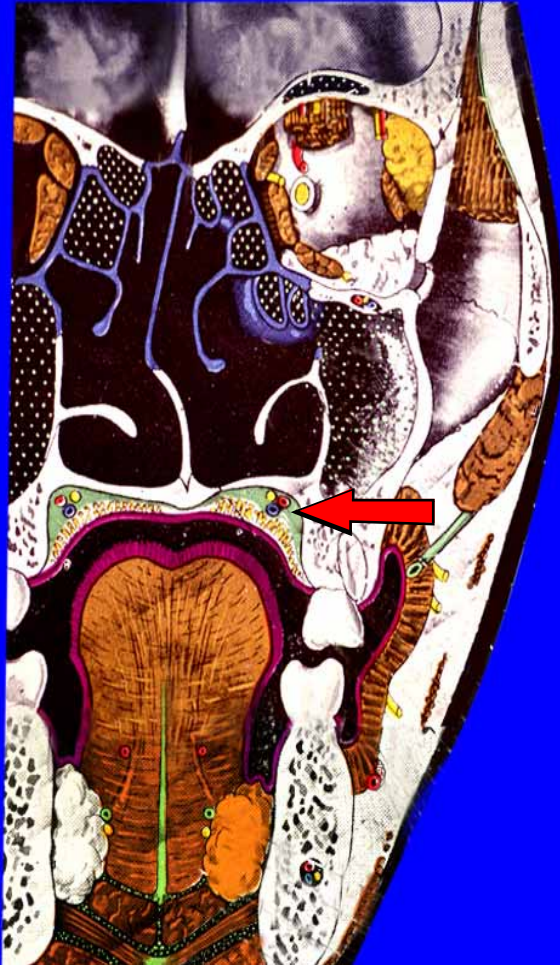

Greater Palatine Bundle

Ethmoid Sinus



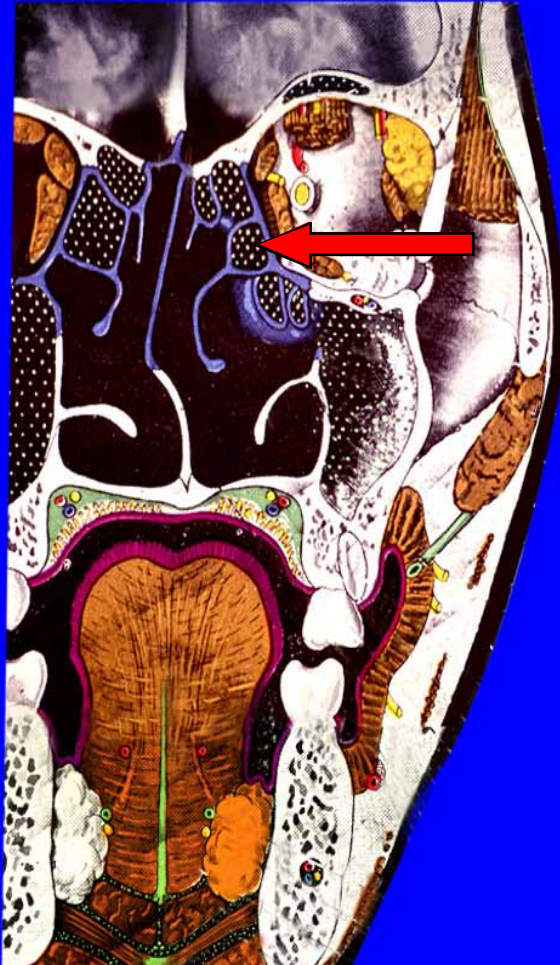

Menu





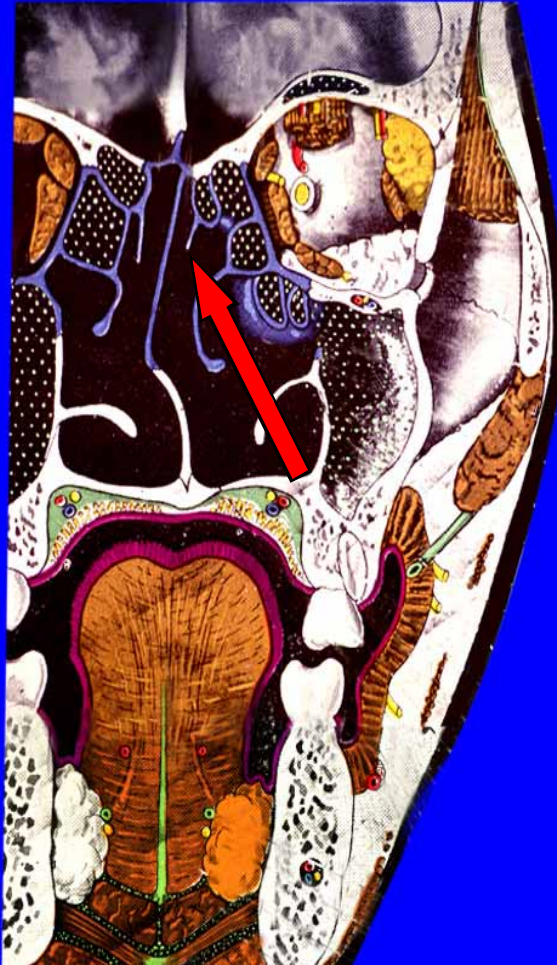

Superior Concha
or
Turbinate Process



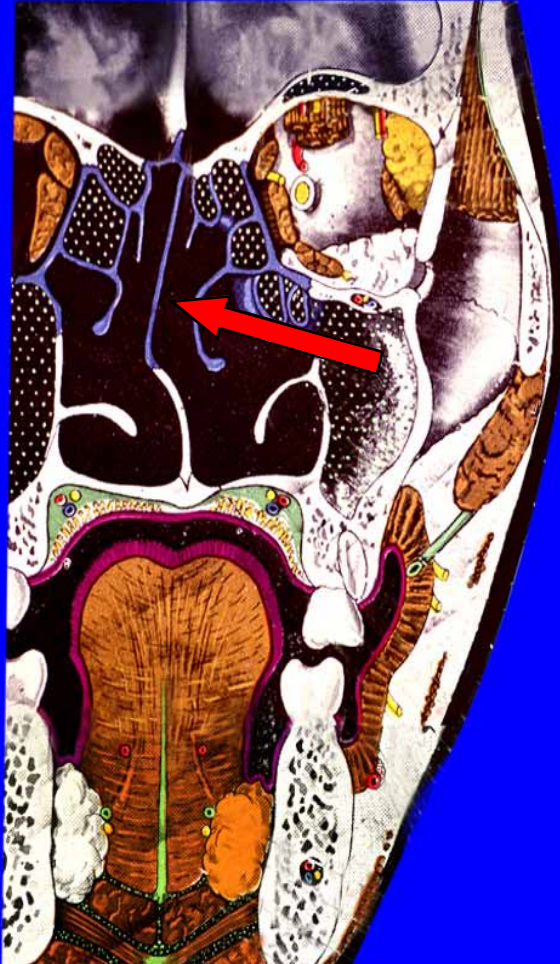

Septal Cartilage

Menu

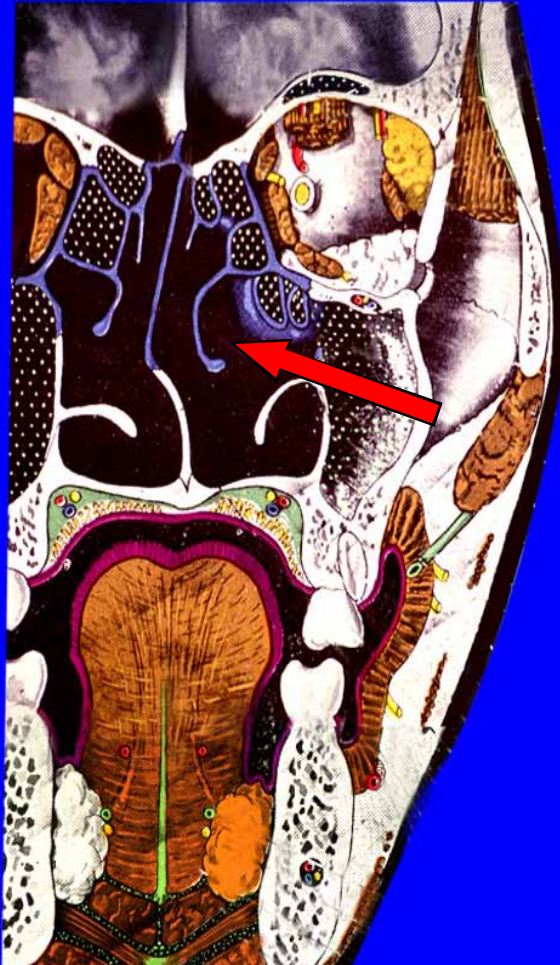

Middle Concha
or
Turbinate Process



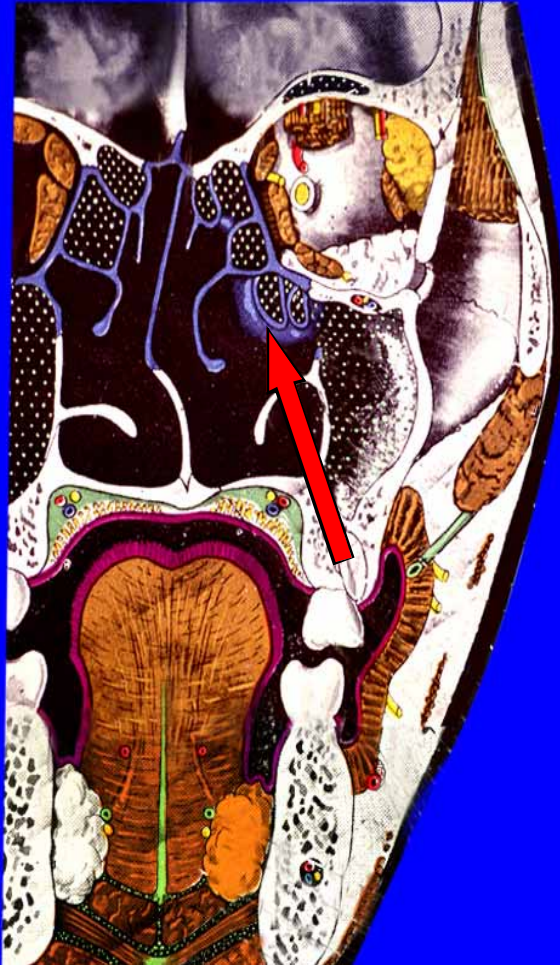

Bulla Ethmoidalis



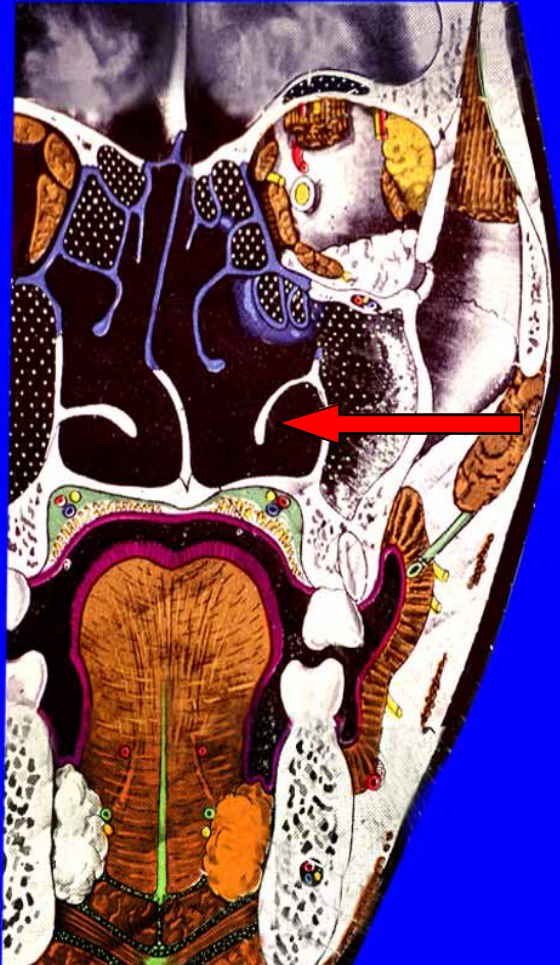

Middle Concha
or
Turbinate Process



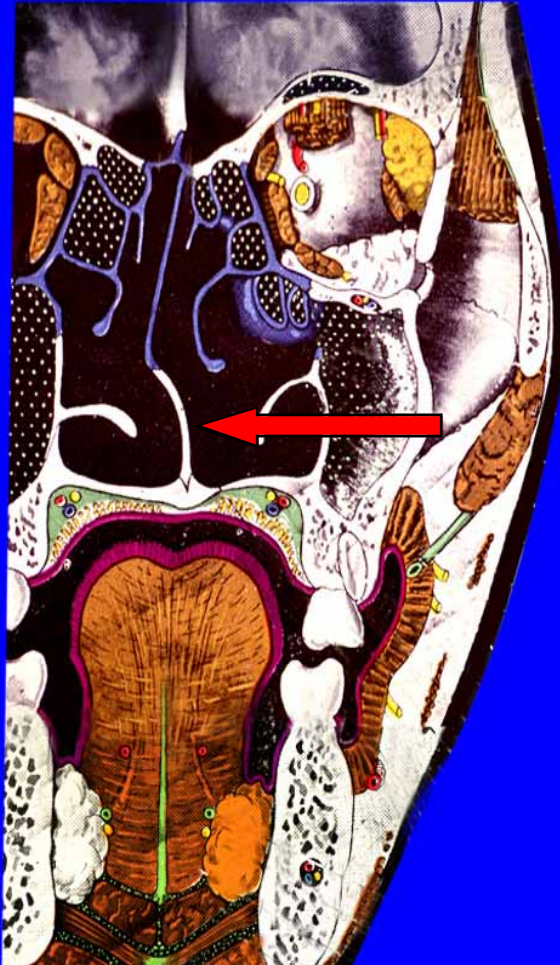

The Volmer

Menu

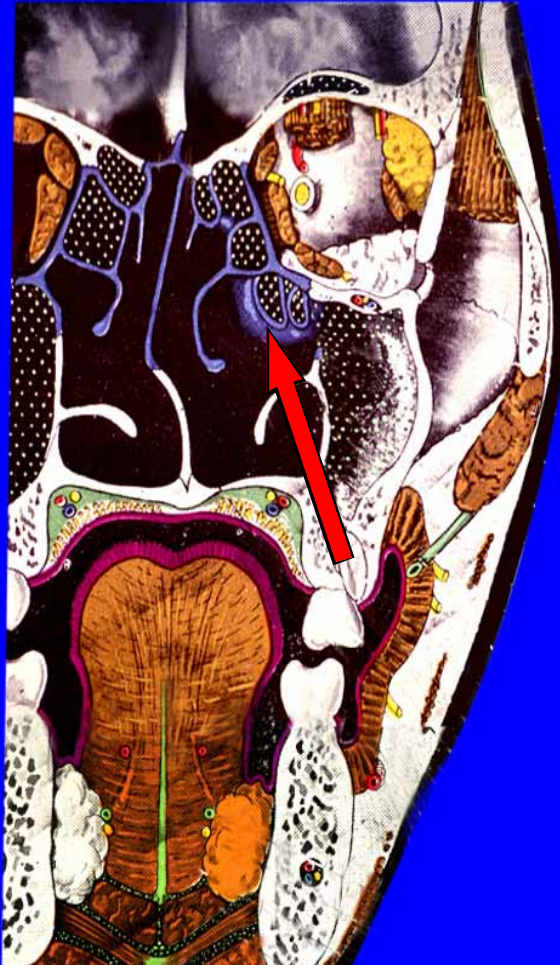

Bulla Ethmoidalis

Menu



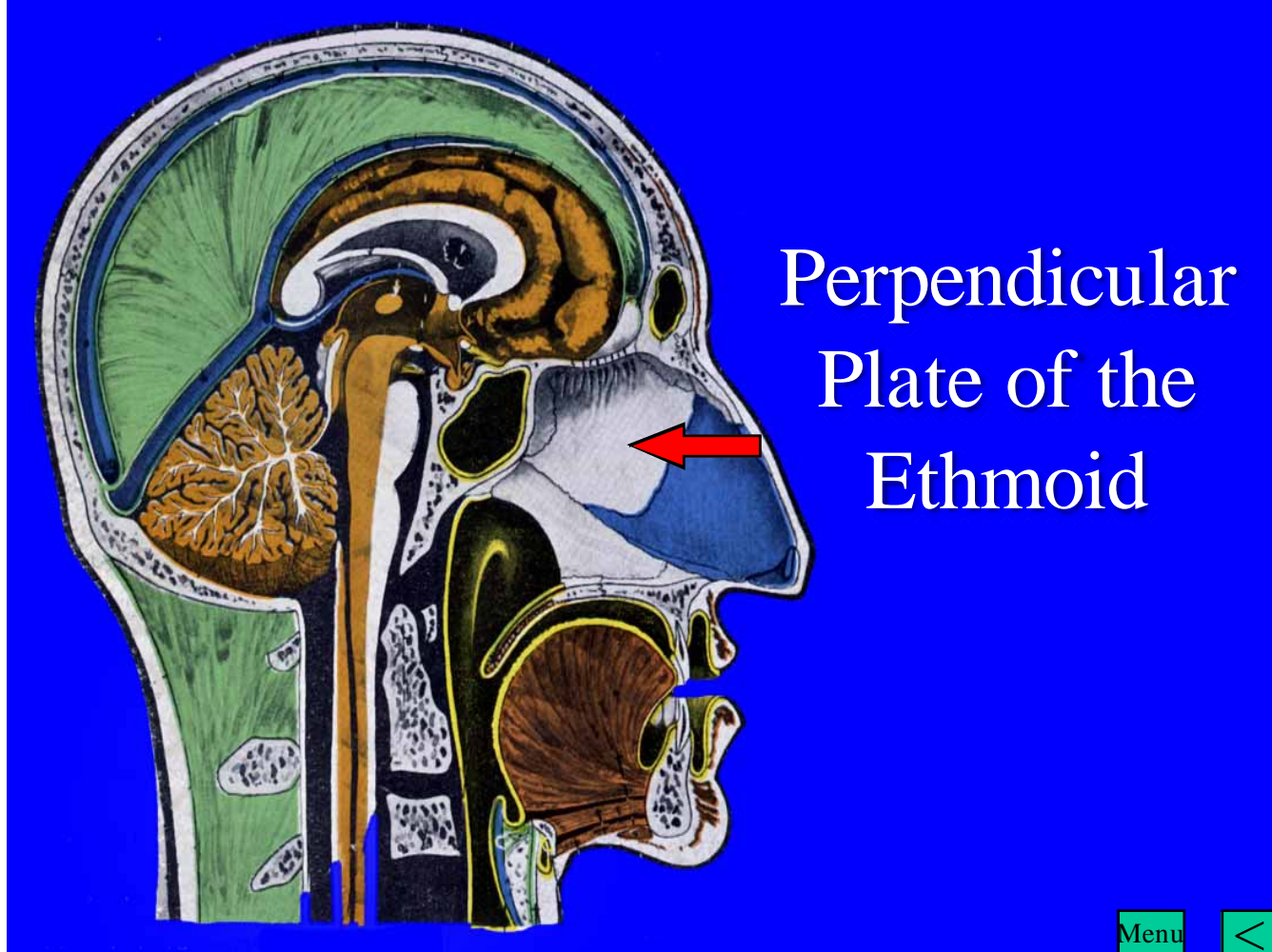

Perpendicular
Plate of the
Ethmoid





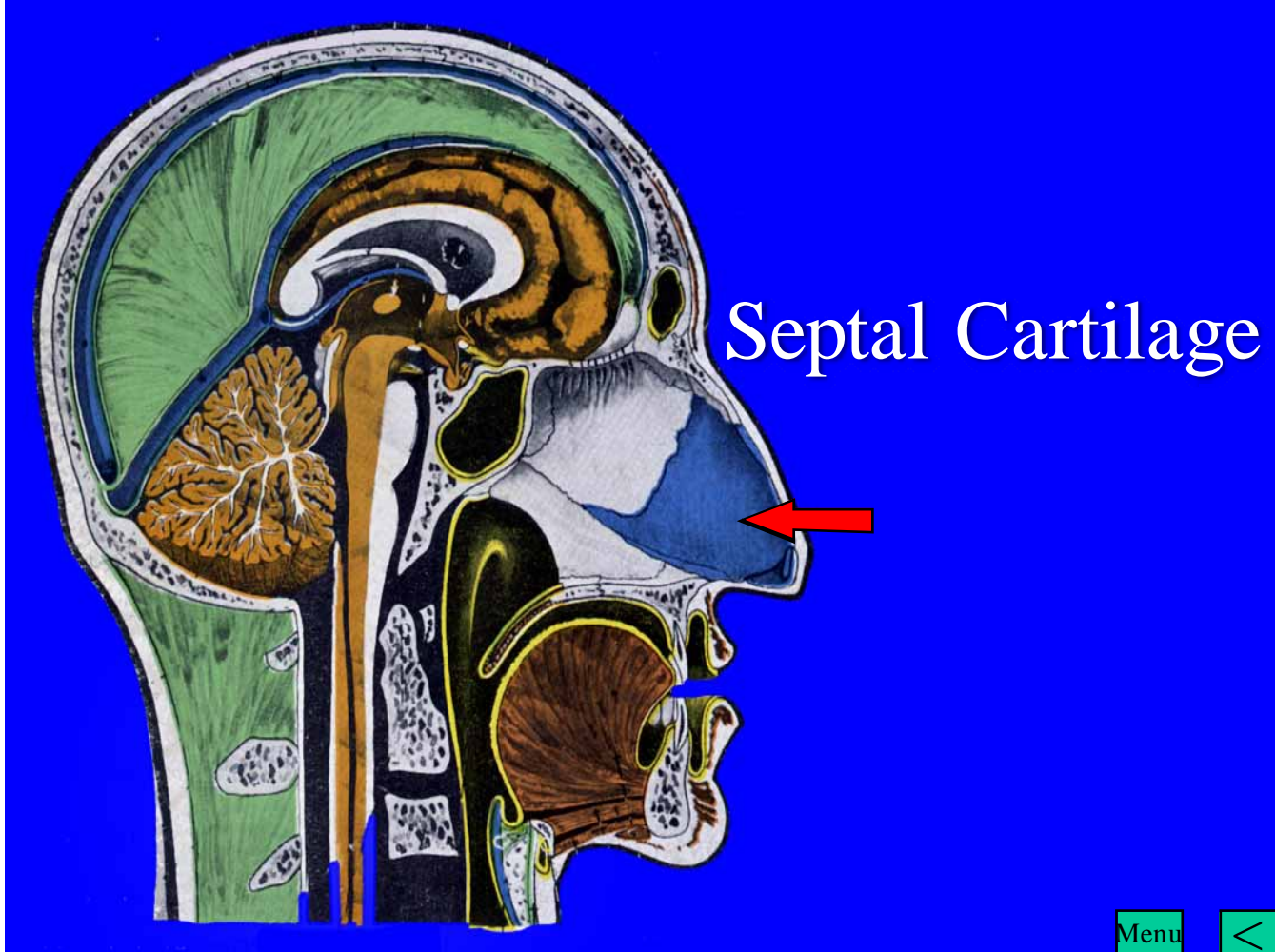

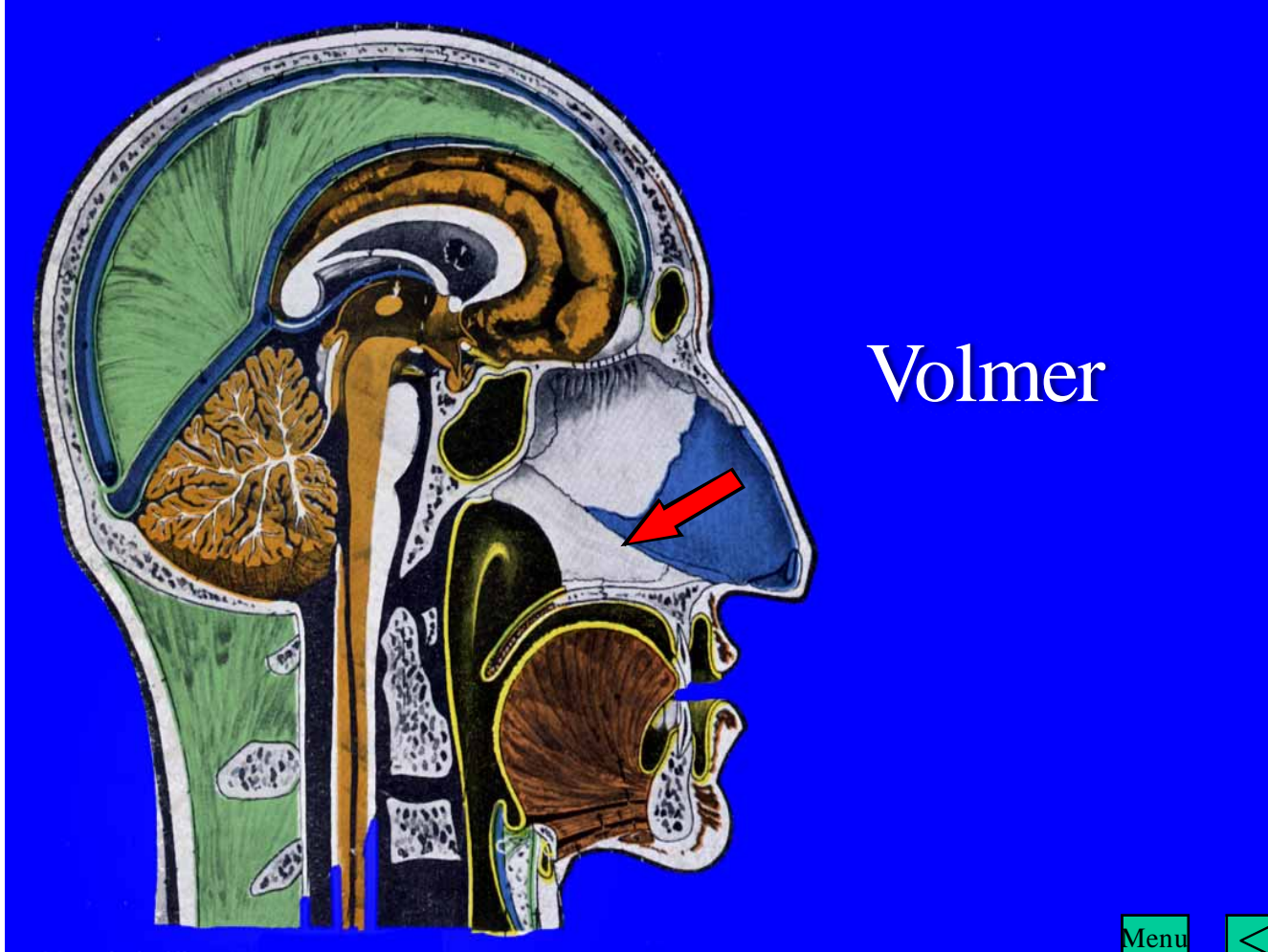

Volmer





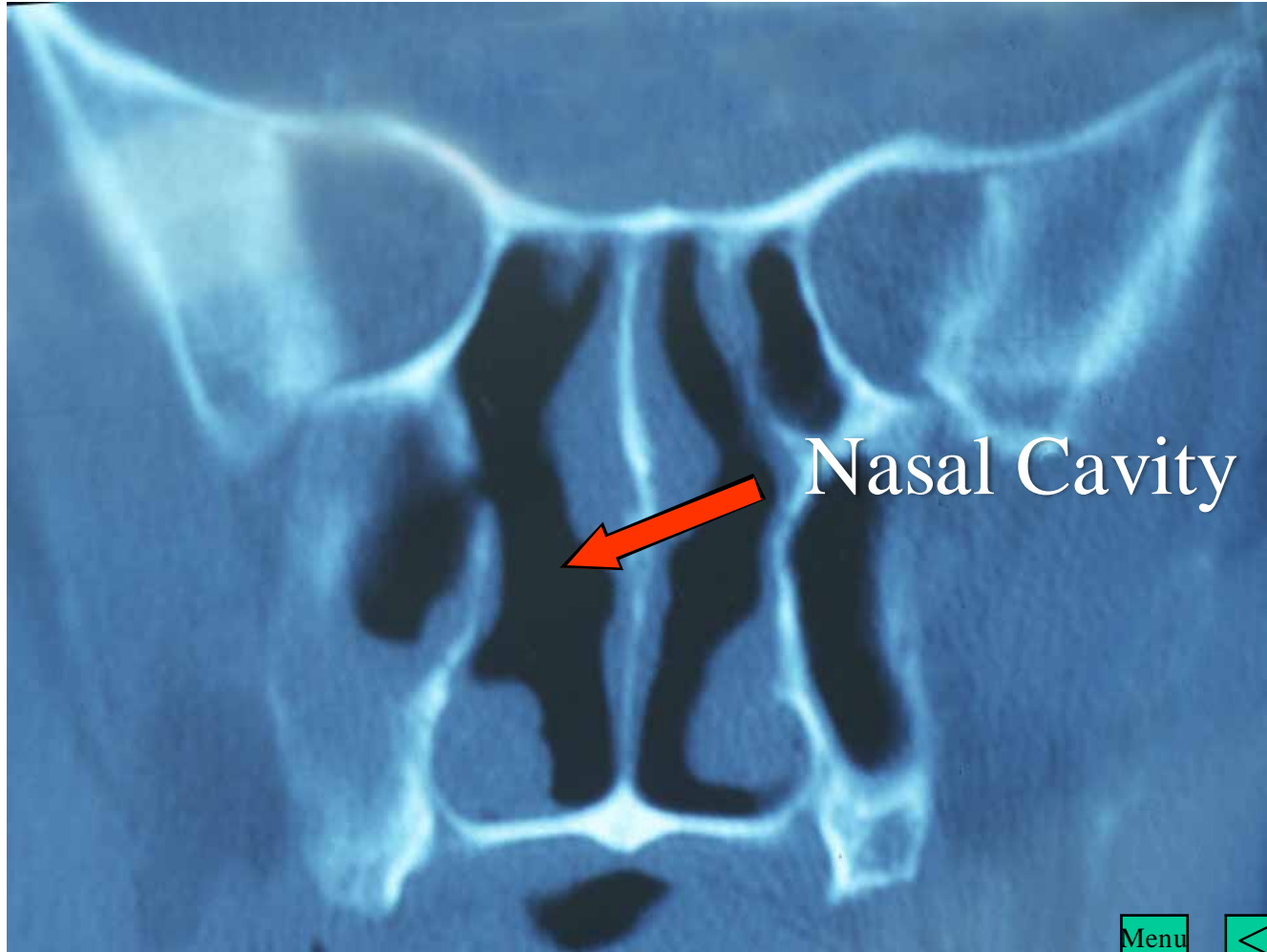

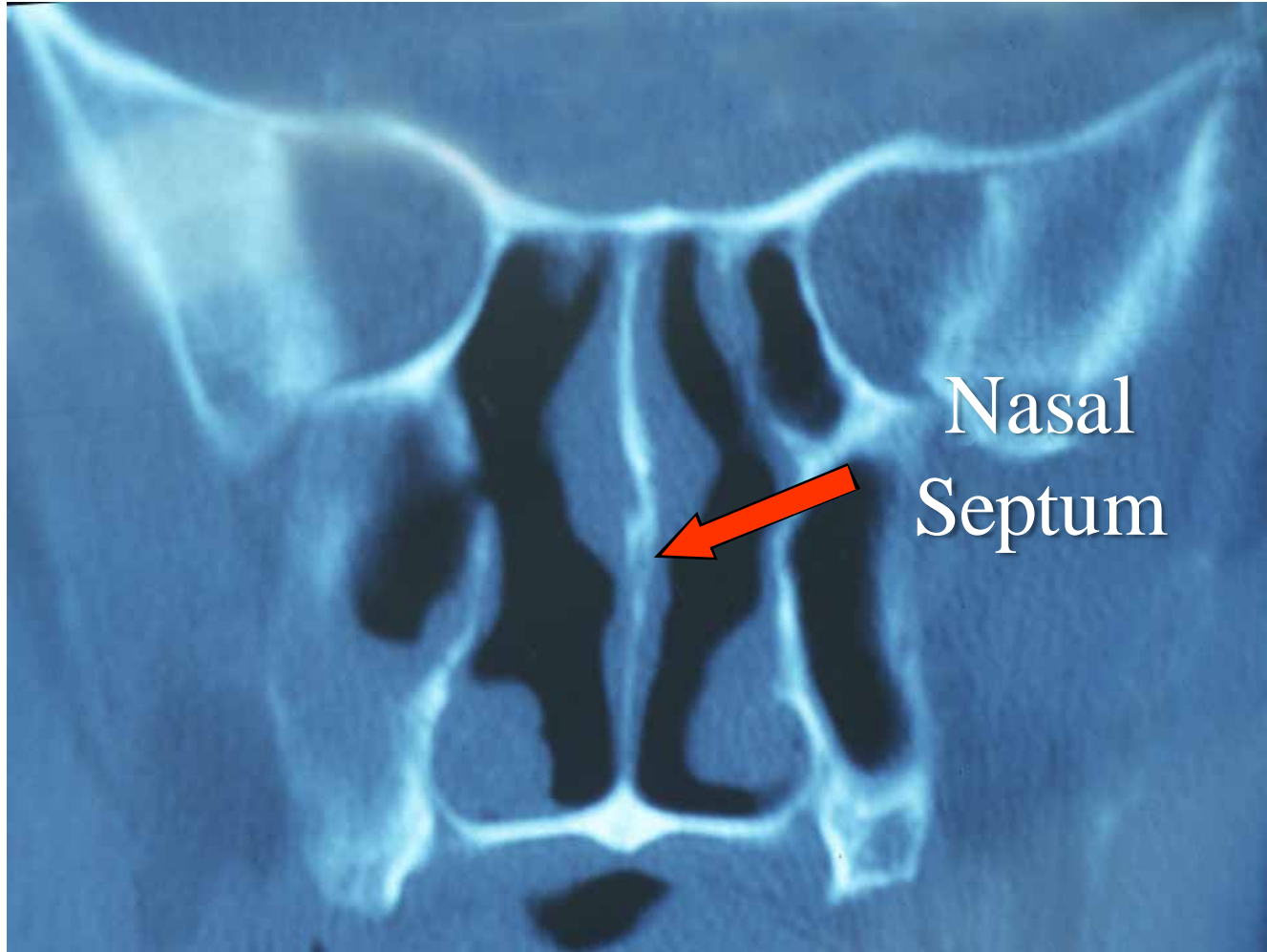

Nasal
Septum



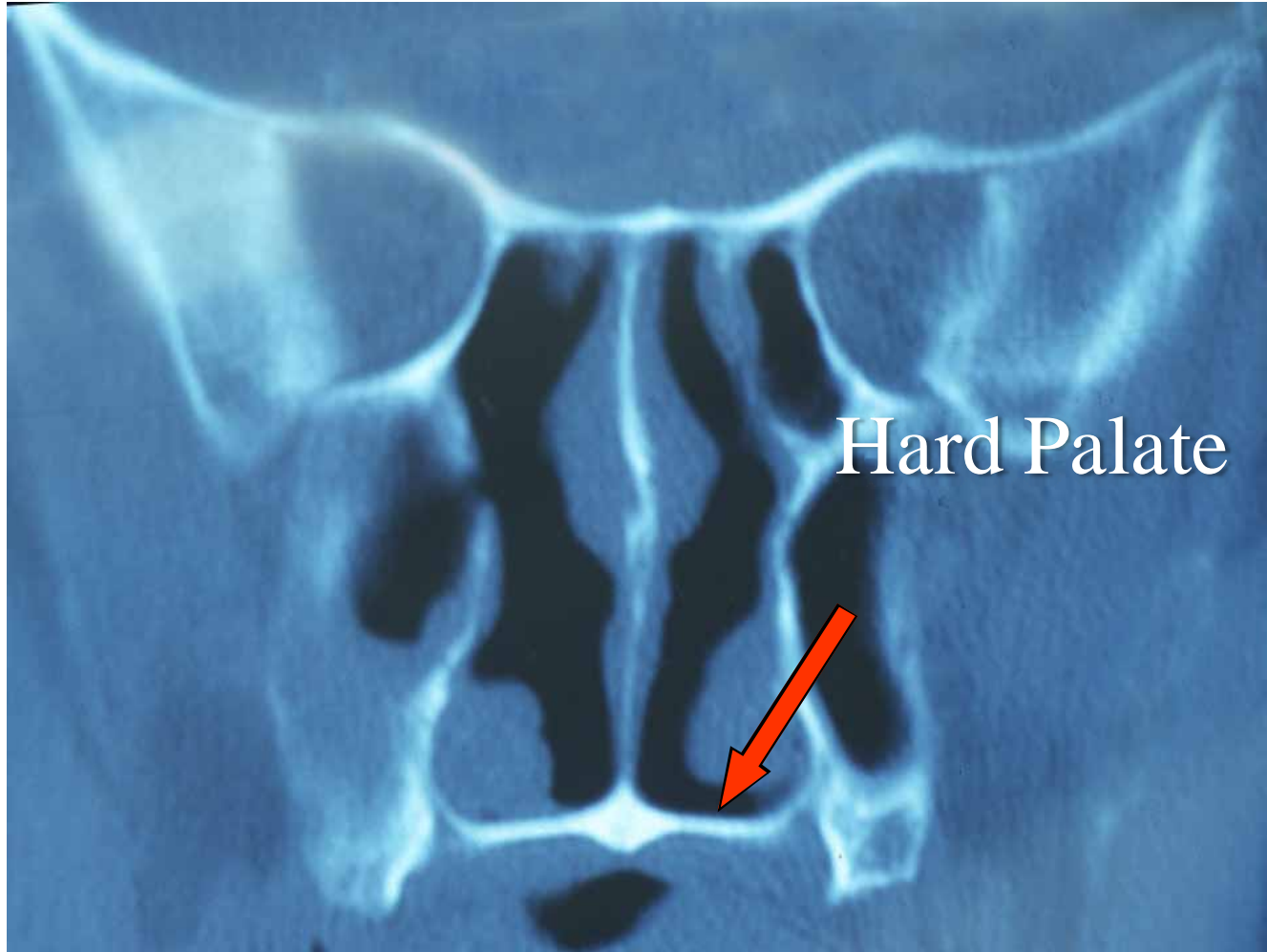

Hard Palate

The
Maxillary
Sinus



Menu



The
Lateral
Wall
of the
Maxillary
Sinus



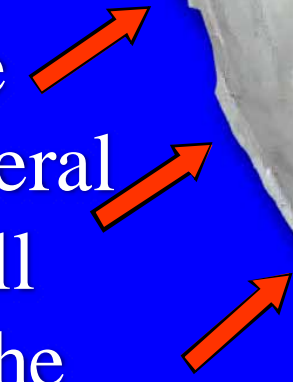

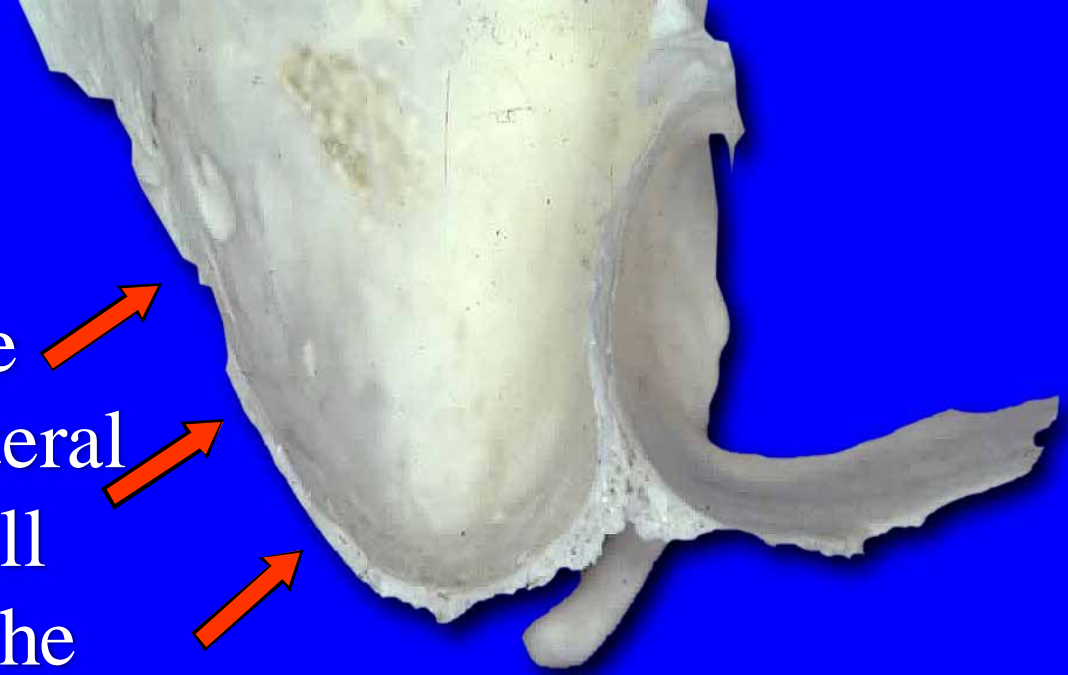

Menu



The
Medial
Wall
of the
Maxillary
Sinus



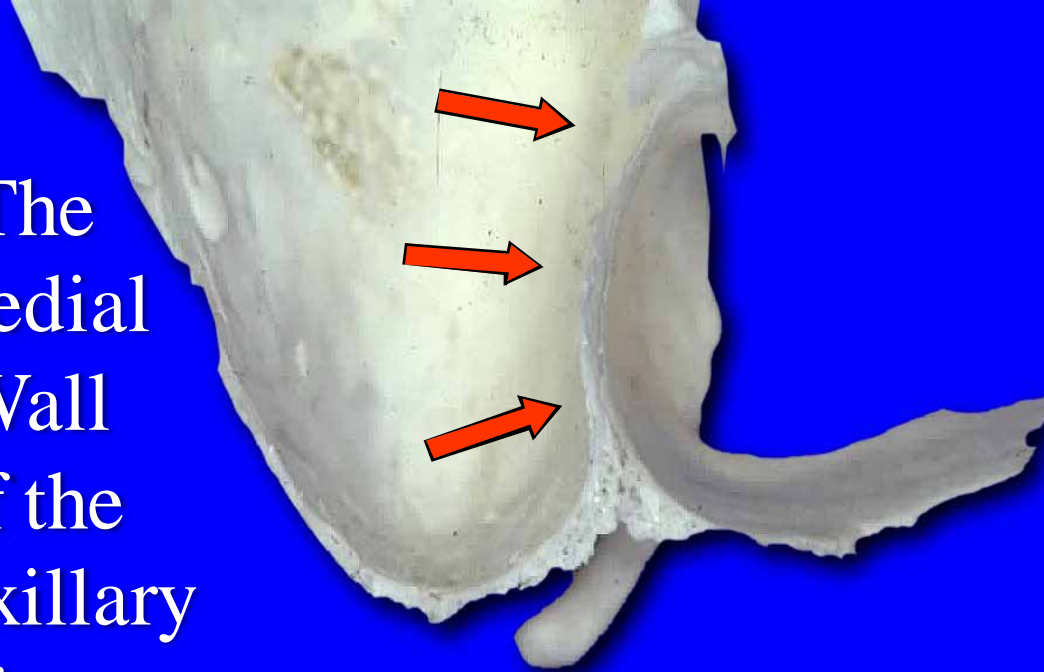

Menu



The
Lateral
Wall of
the Nose



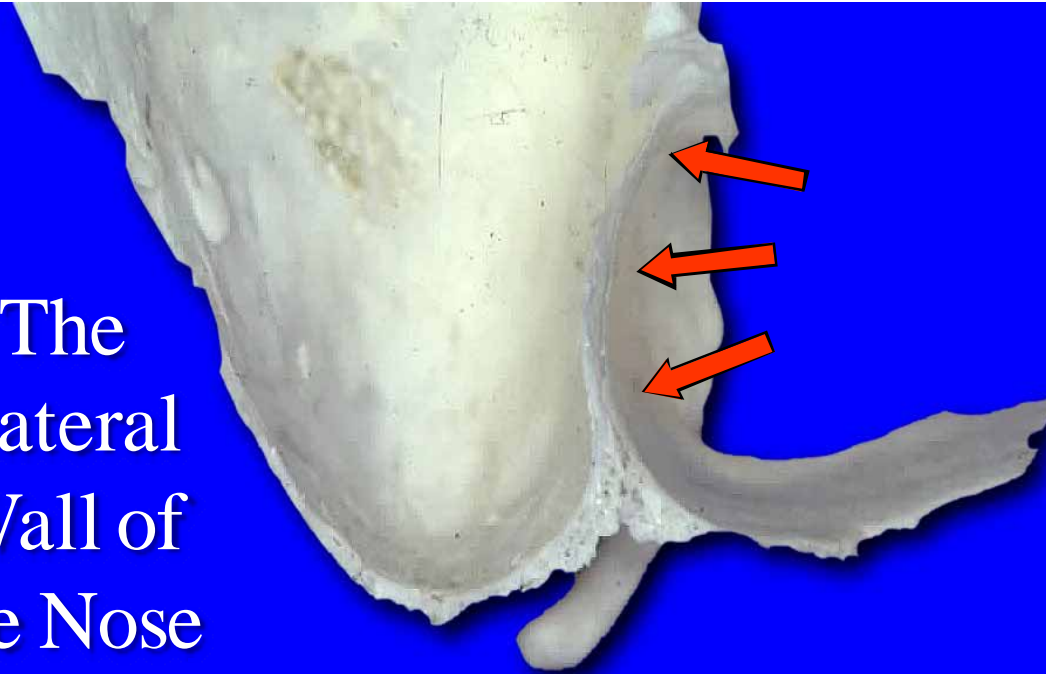

Menu



The
Pterygoid
Hamulus



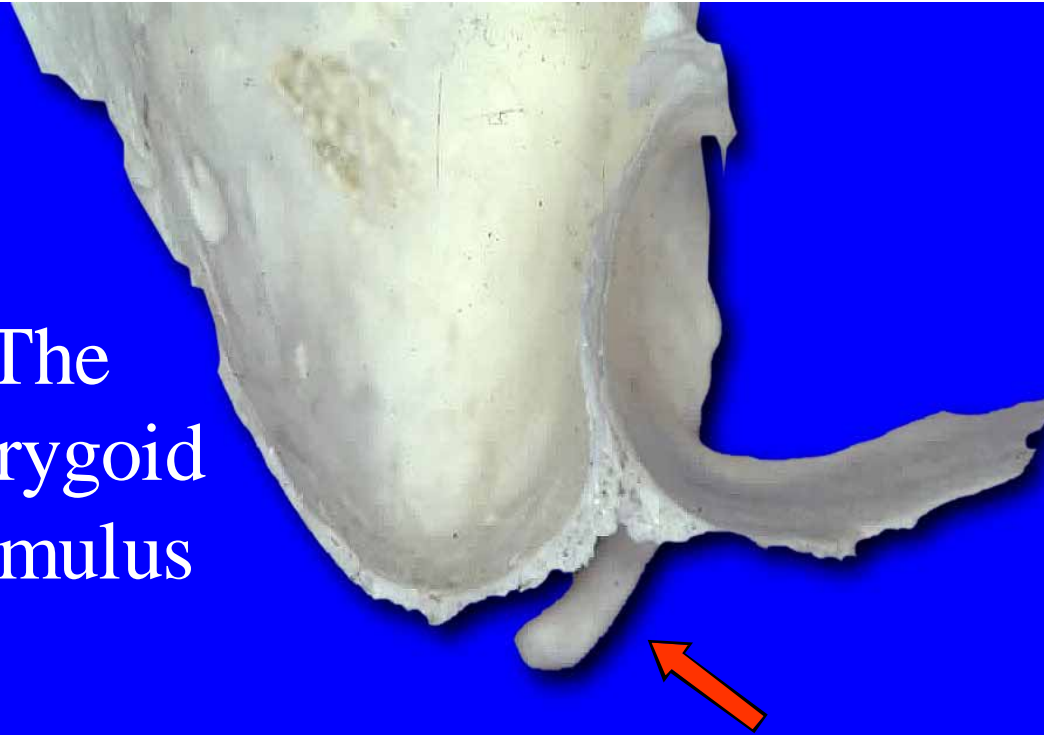

Menu



The Hard Palate



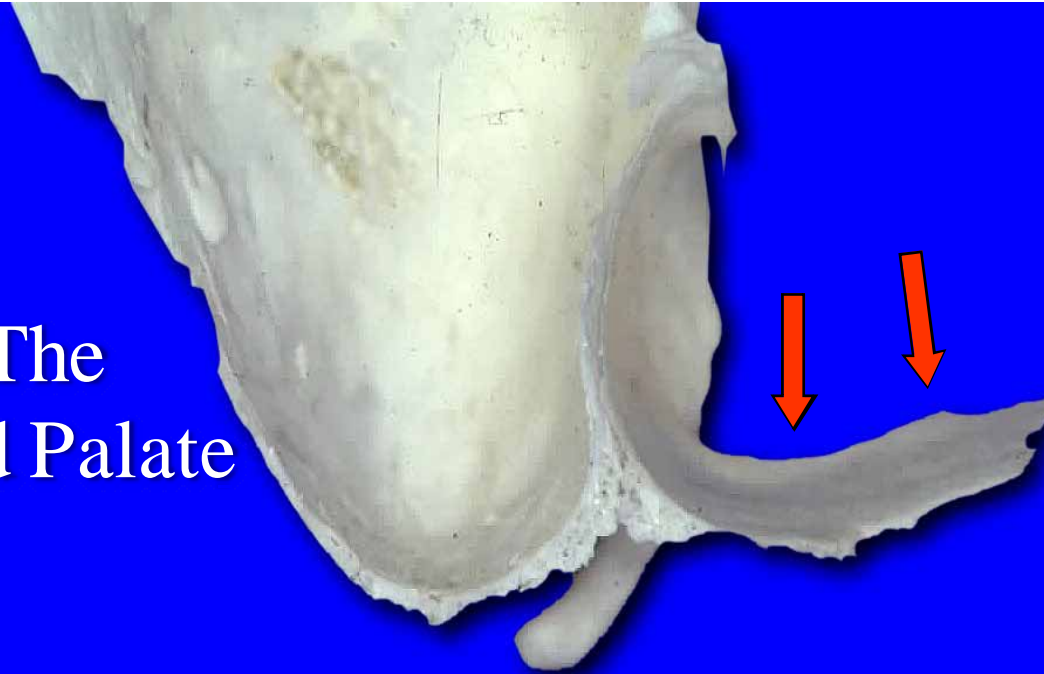

Menu



Narrow
Long Face

Sinus Wall

Wall of Nose



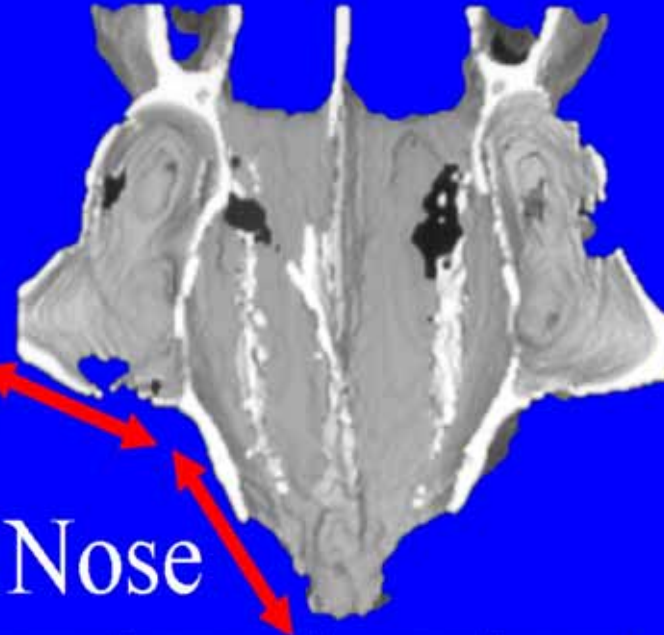

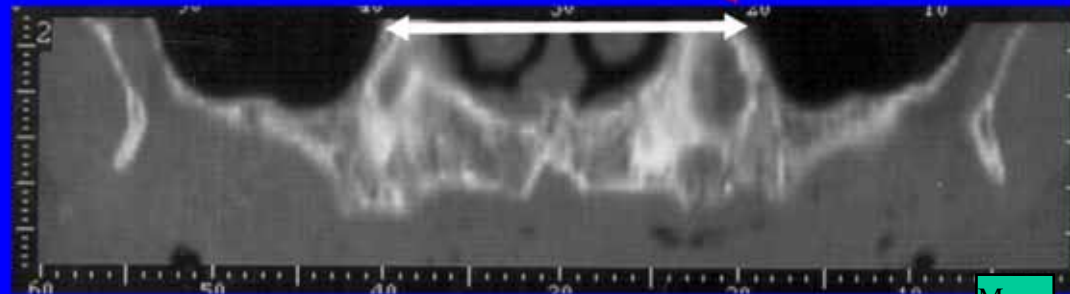

Menu



The

End

Menu

