

Blood Vessel Anatomy



Menu



Common Carotid Artery



Menu



External Carotid Artery



Menu



External Carotid Artery



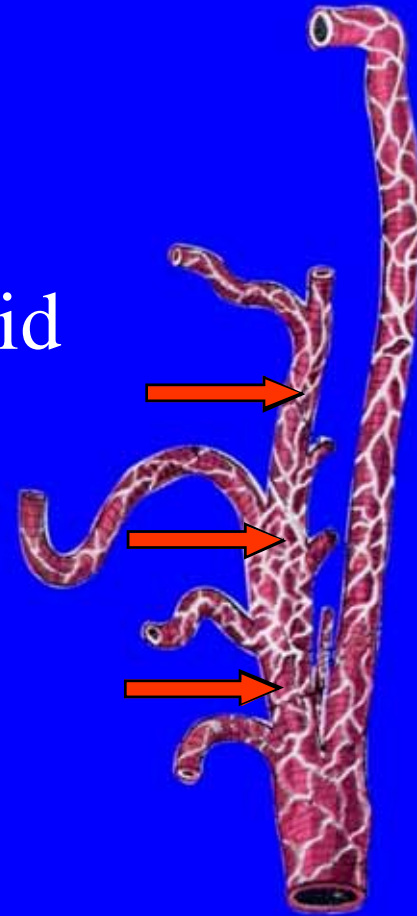

Menu



External Carotid Artery



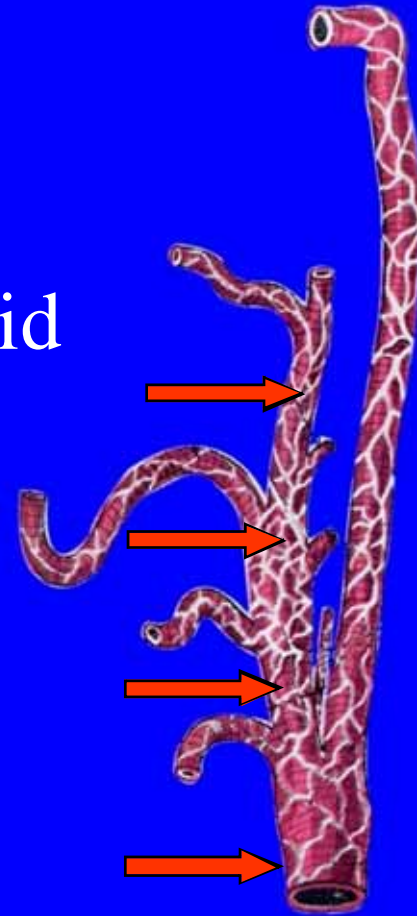

Menu



Internal Carotid Artery



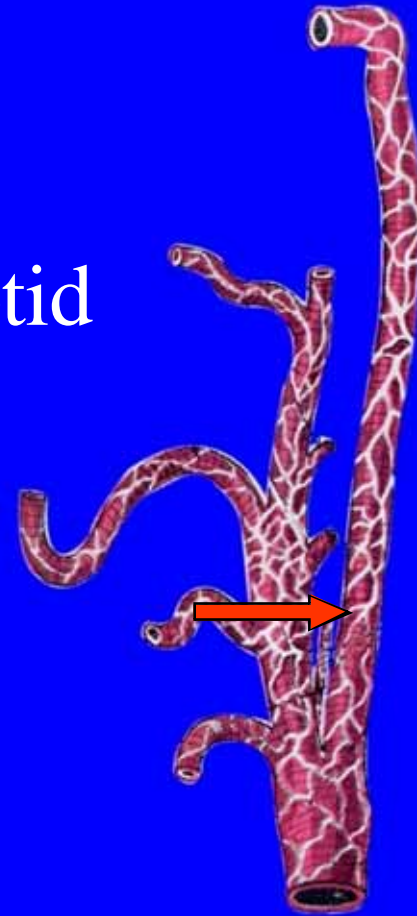

Menu



Internal Carotid Artery



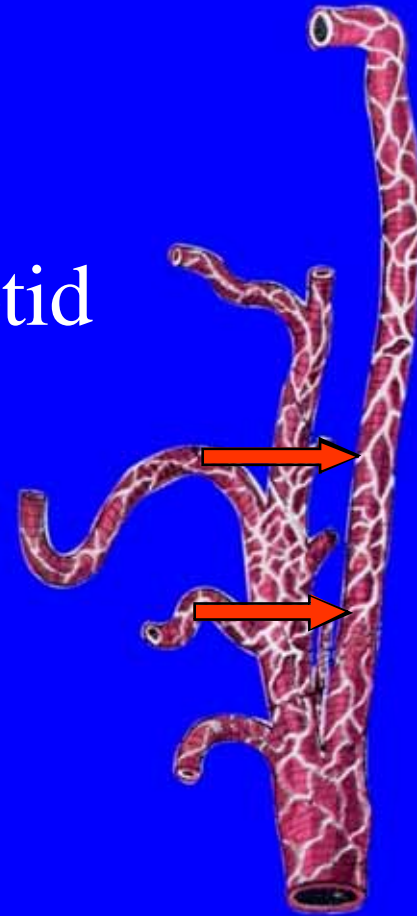

Menu



Internal Carotid Artery



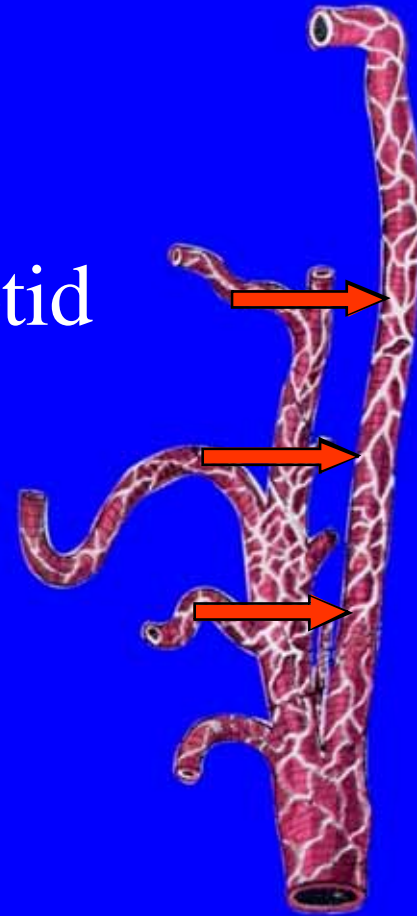

Menu



Internal Carotid Artery



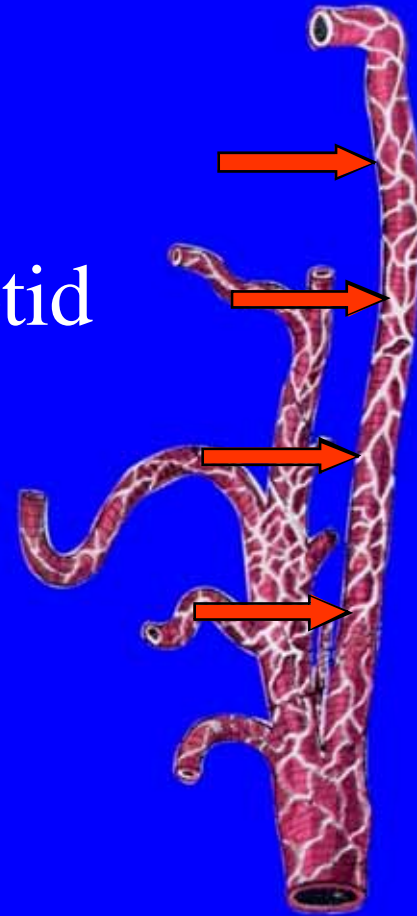

Menu



Sub- mandibular Gland



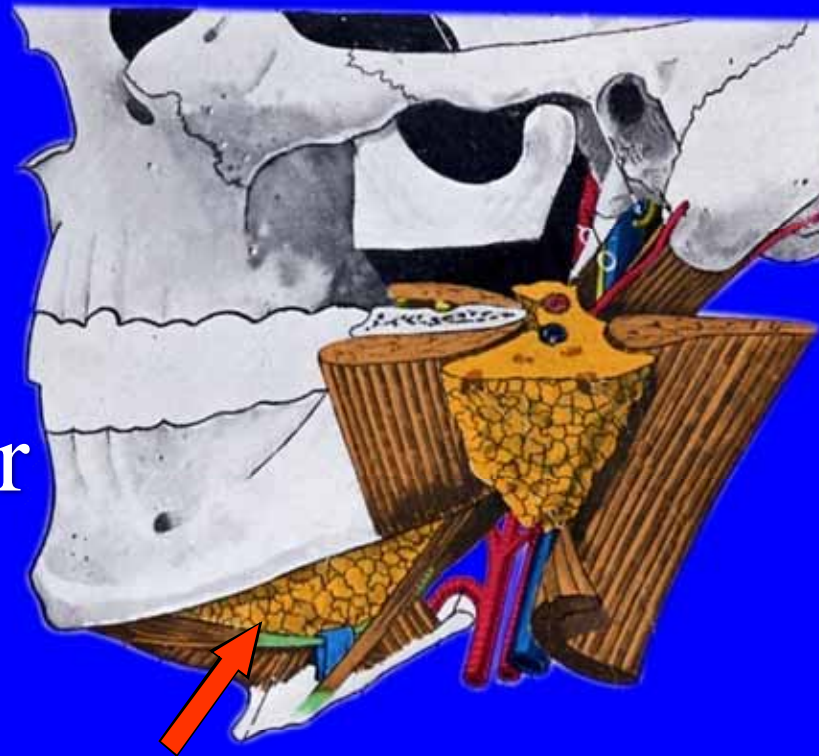

Menu



Hyoid Bone



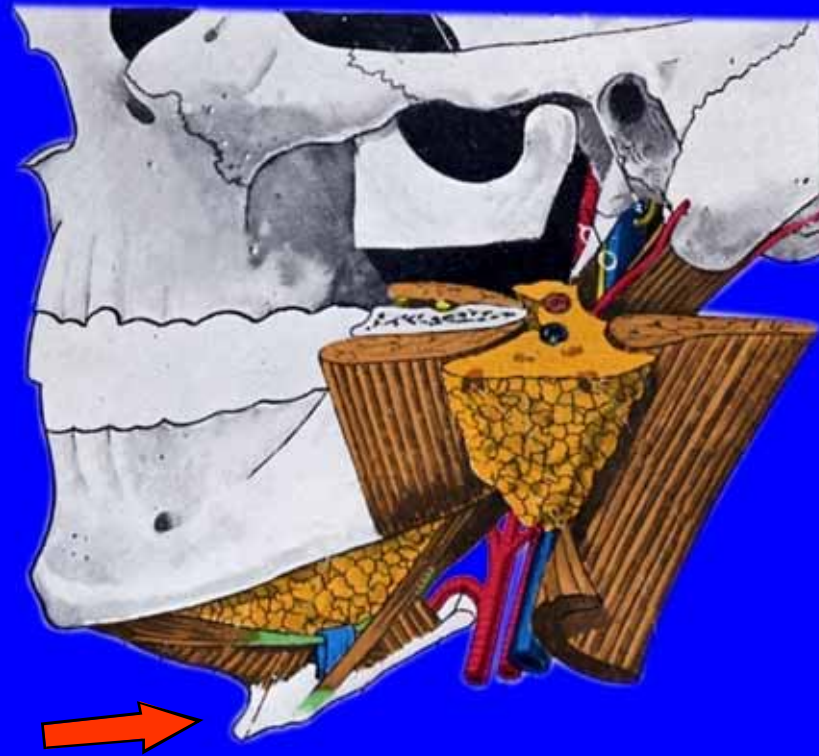

Menu



Masseter Muscle



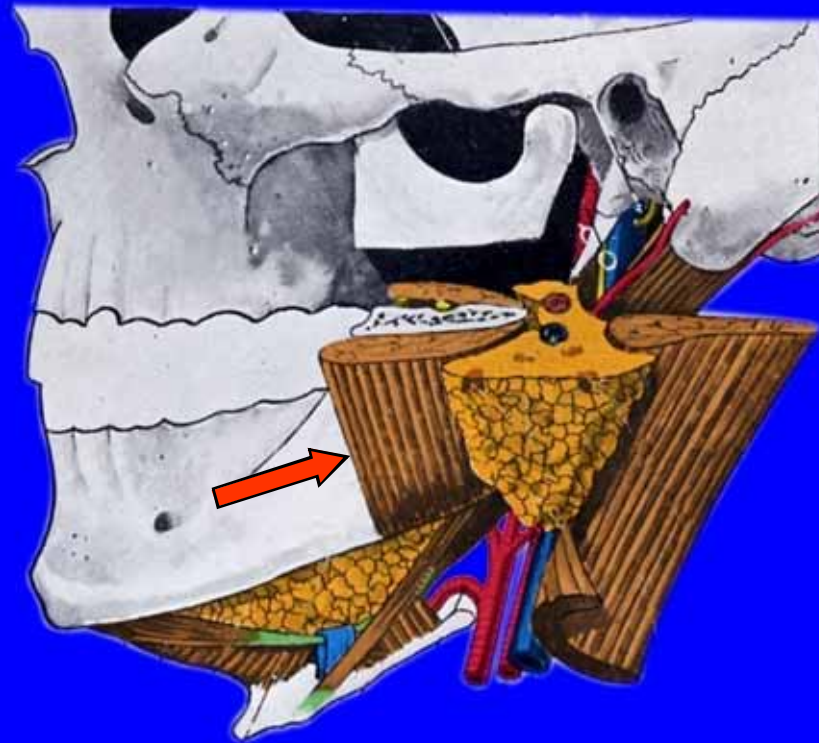

Menu



Parotid Gland



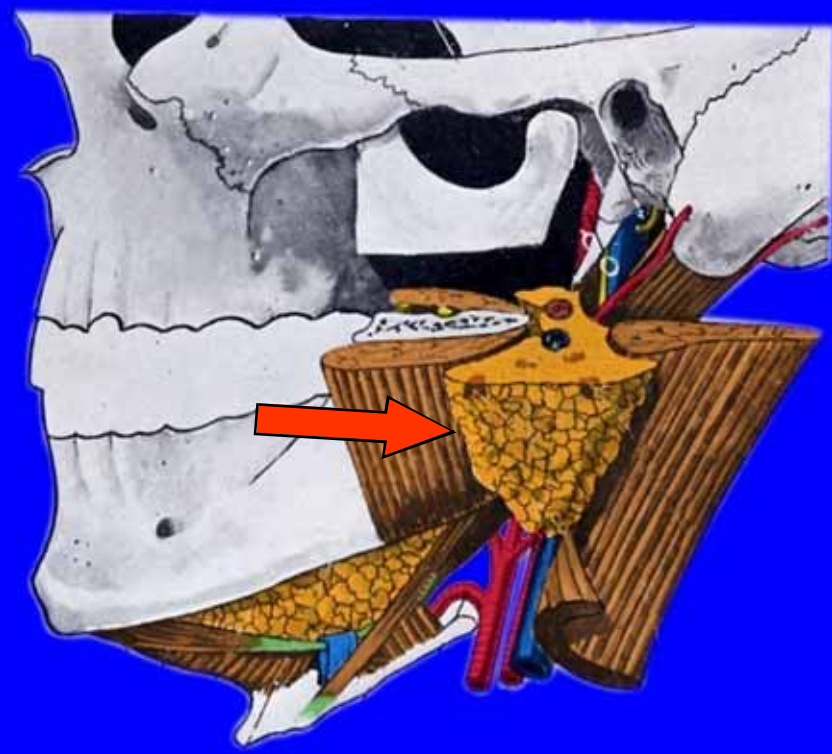

Menu



Sterno- mastoid Muscle



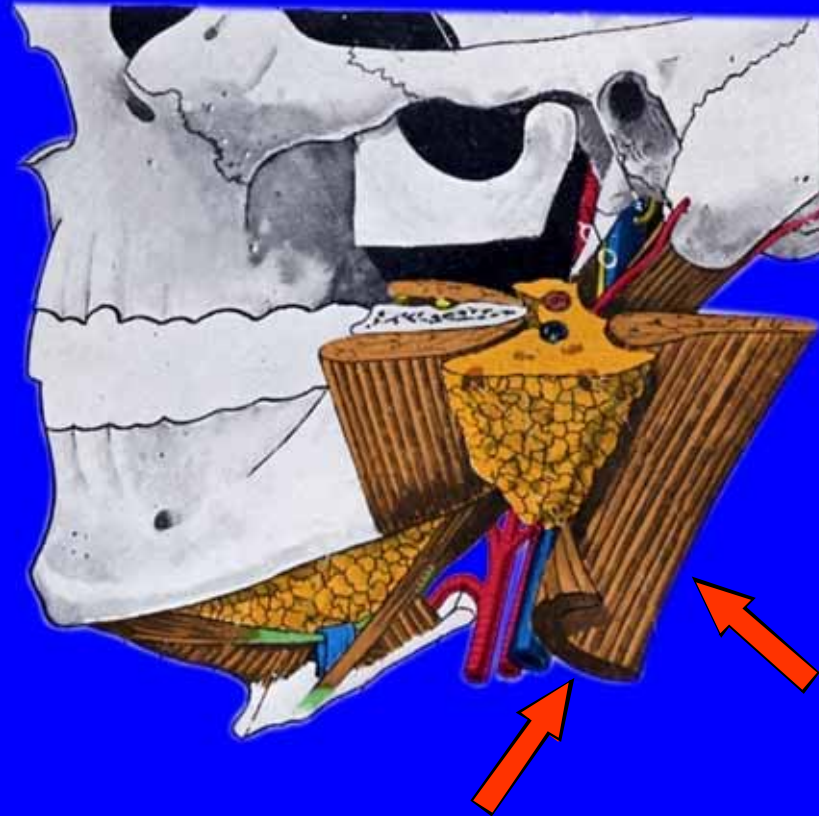

Menu



External Carotid Artery



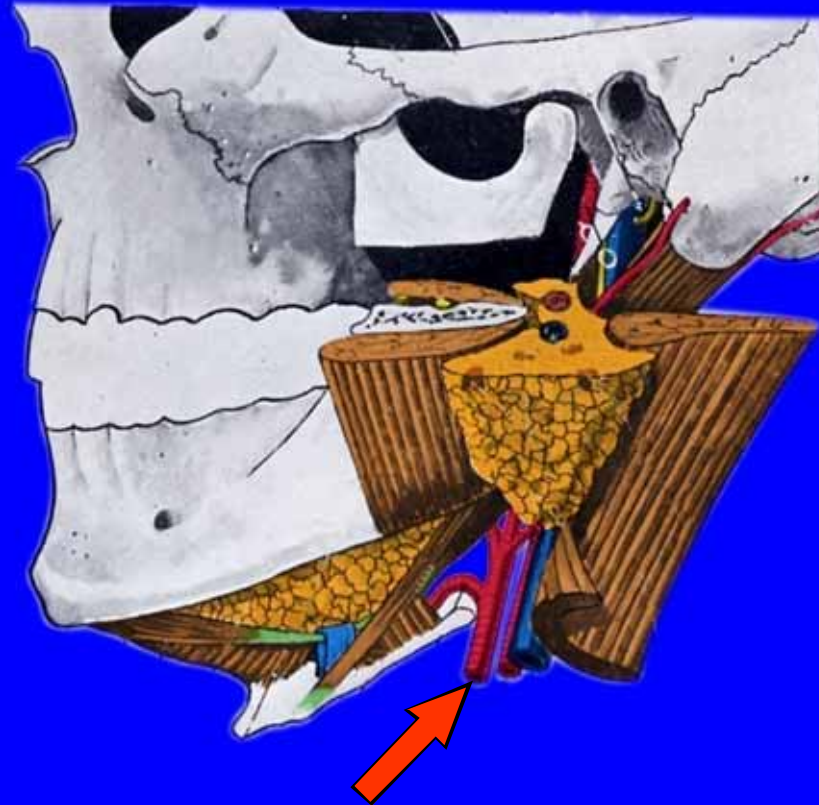

Menu



External Carotid Artery



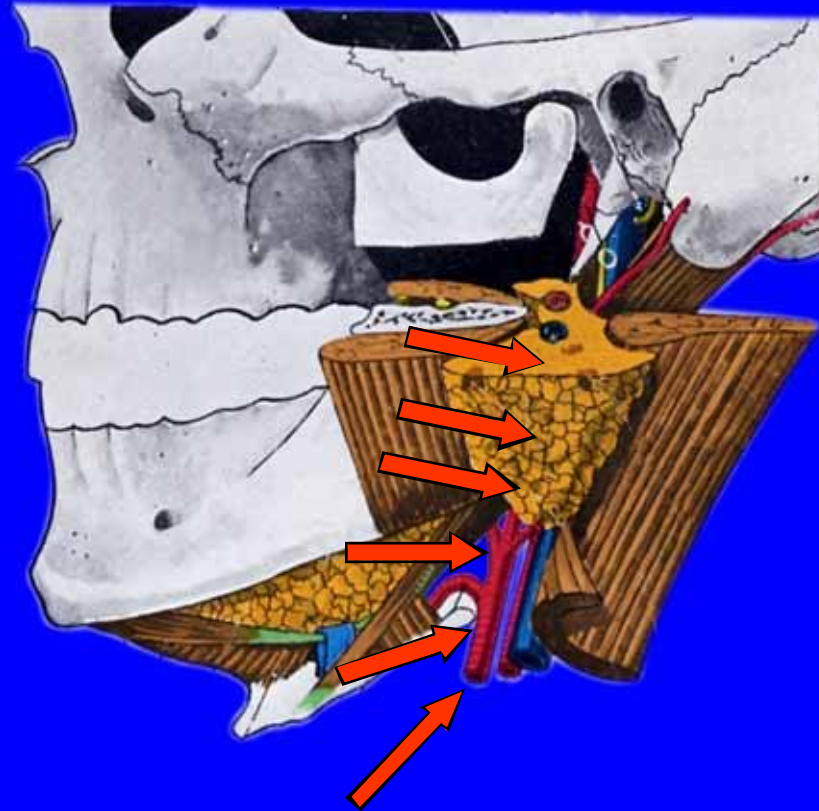

Menu



External Carotid Artery



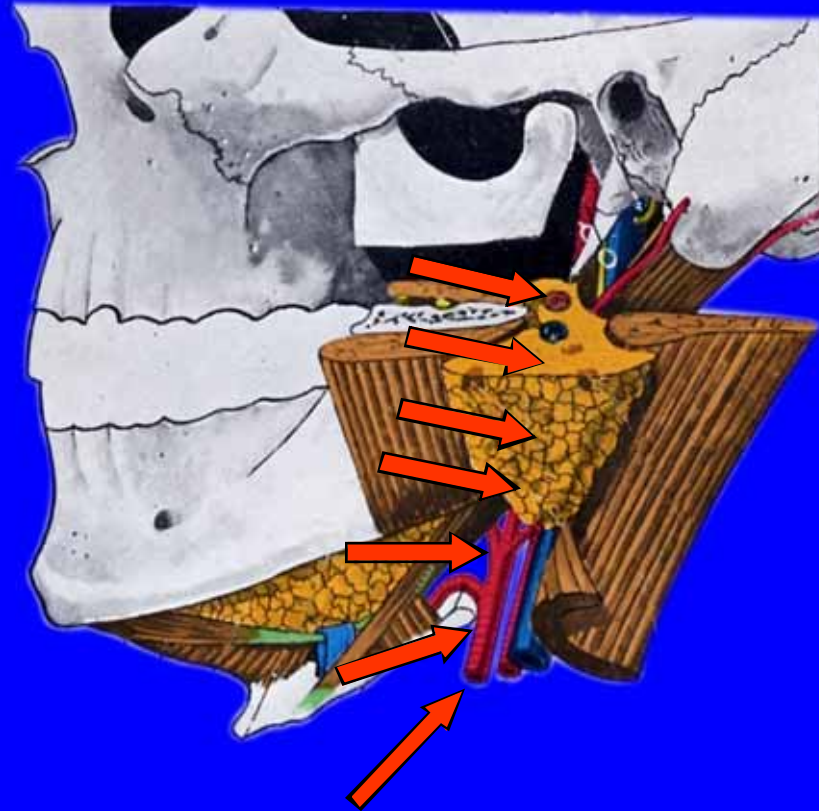

Menu



Internal Carotid Artery



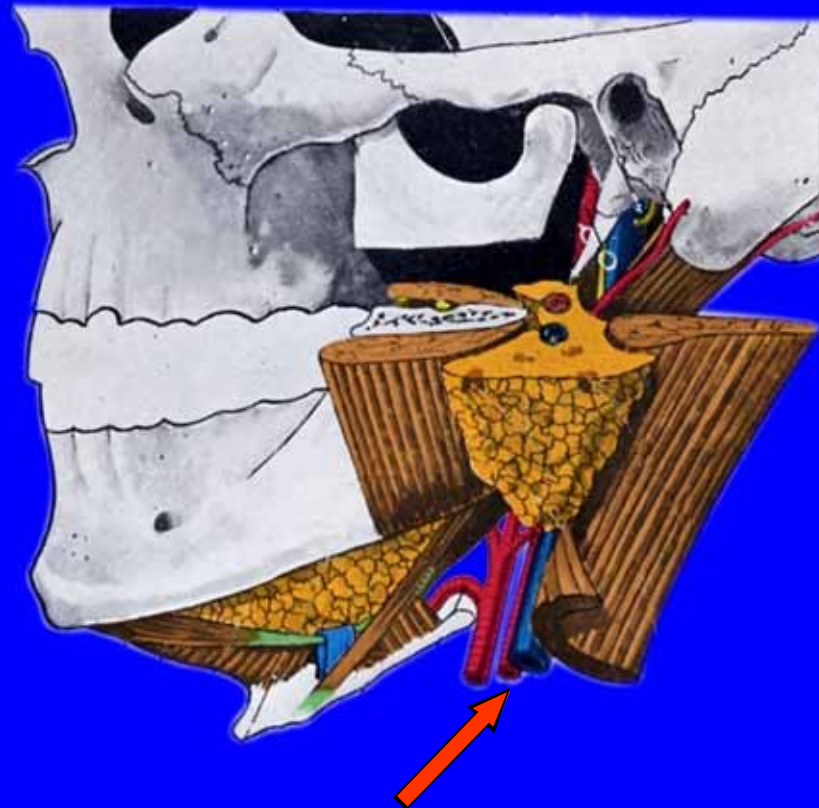

Menu



Internal Carotid Artery



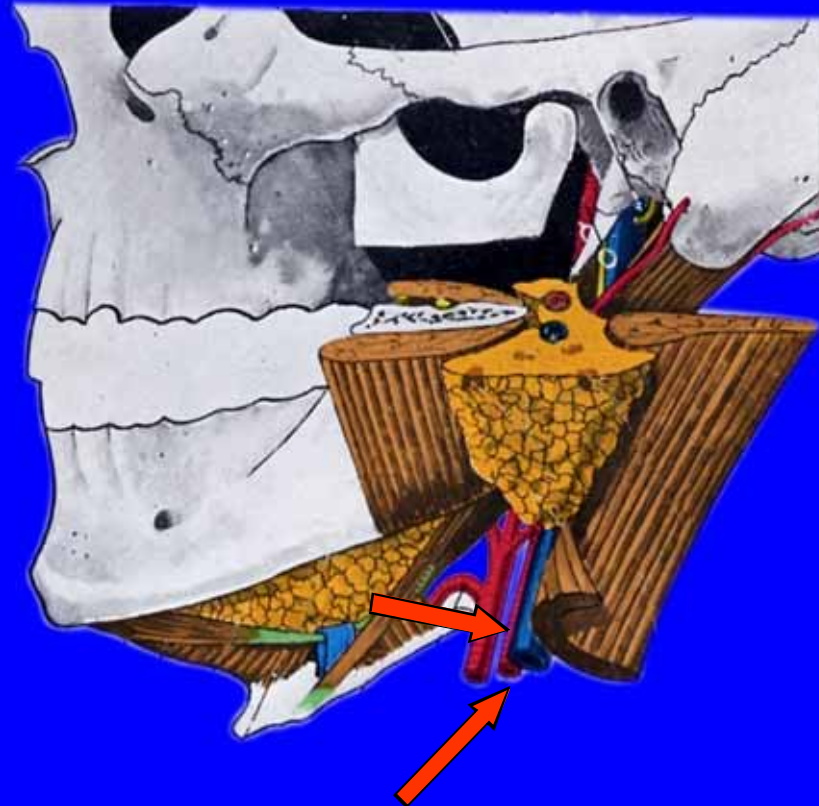

Menu



Internal Carotid Artery



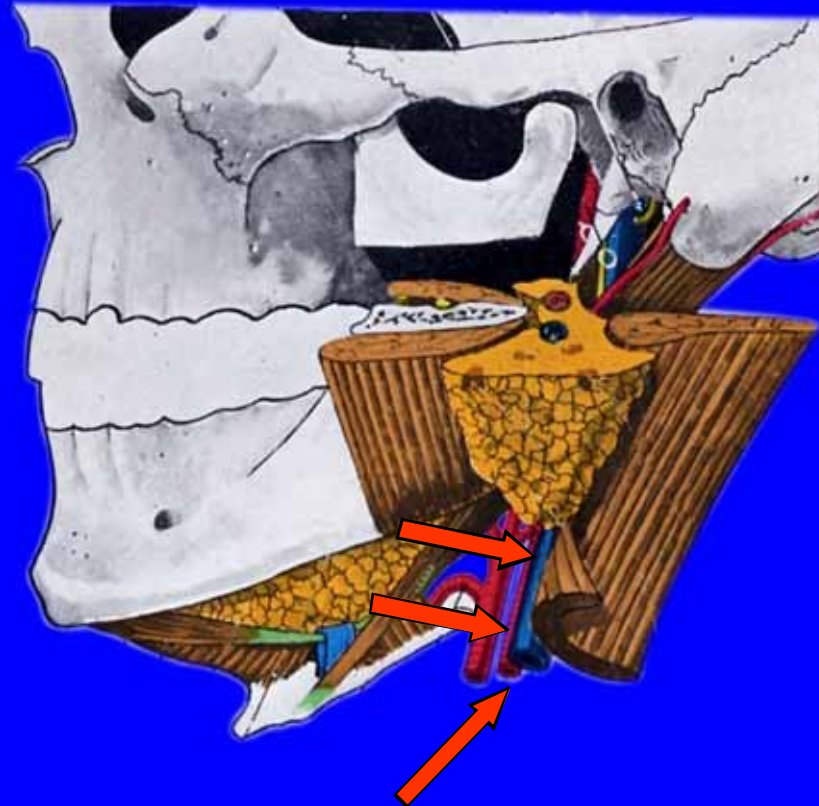

Menu



Internal Carotid Artery



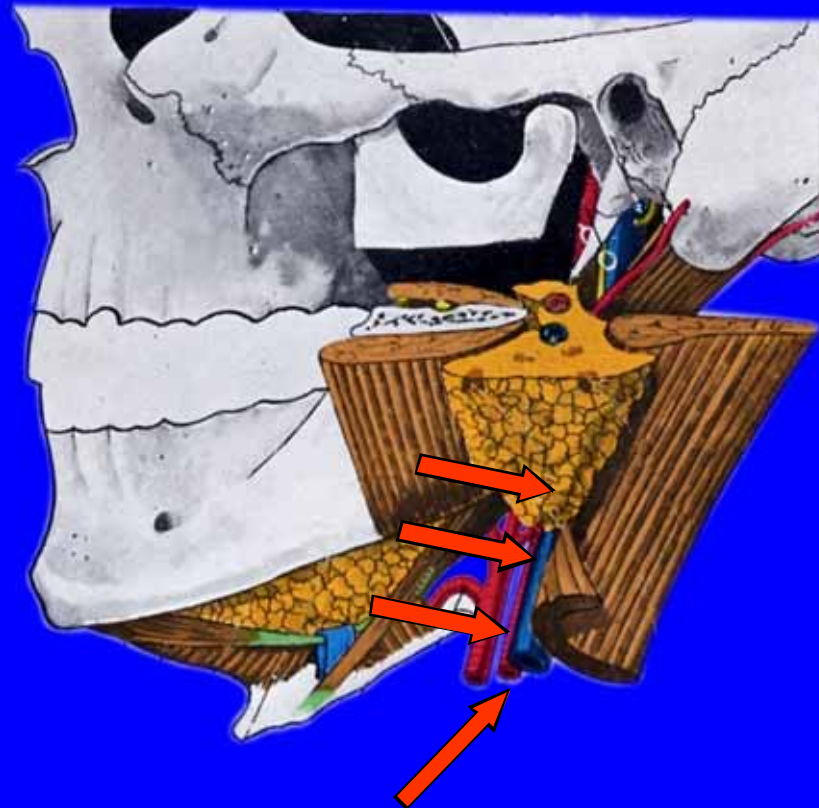

Menu



Internal Carotid Artery



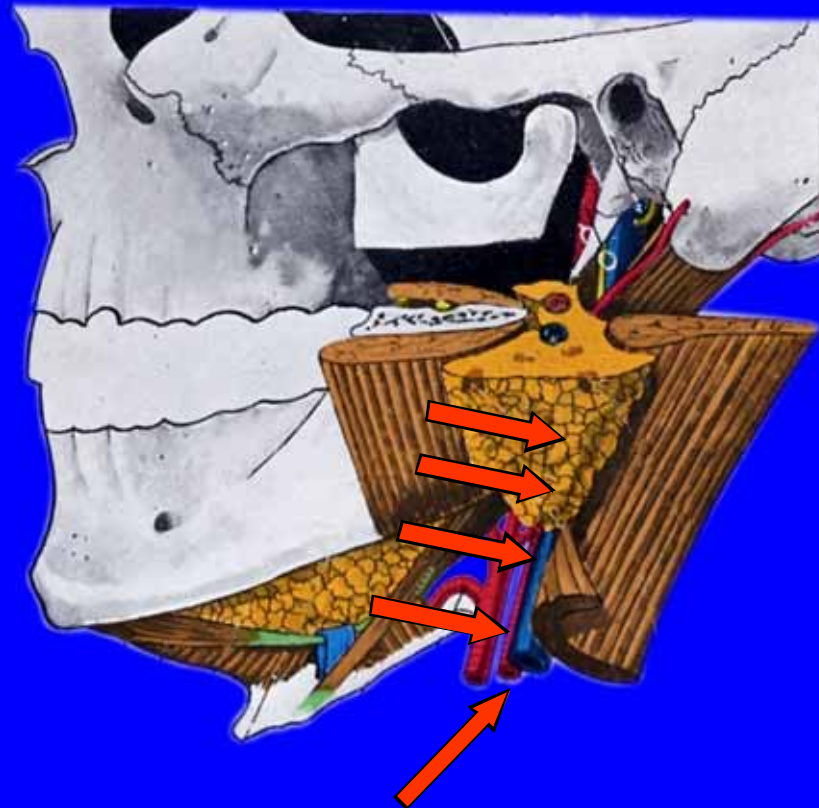

Menu



Internal Carotid Artery



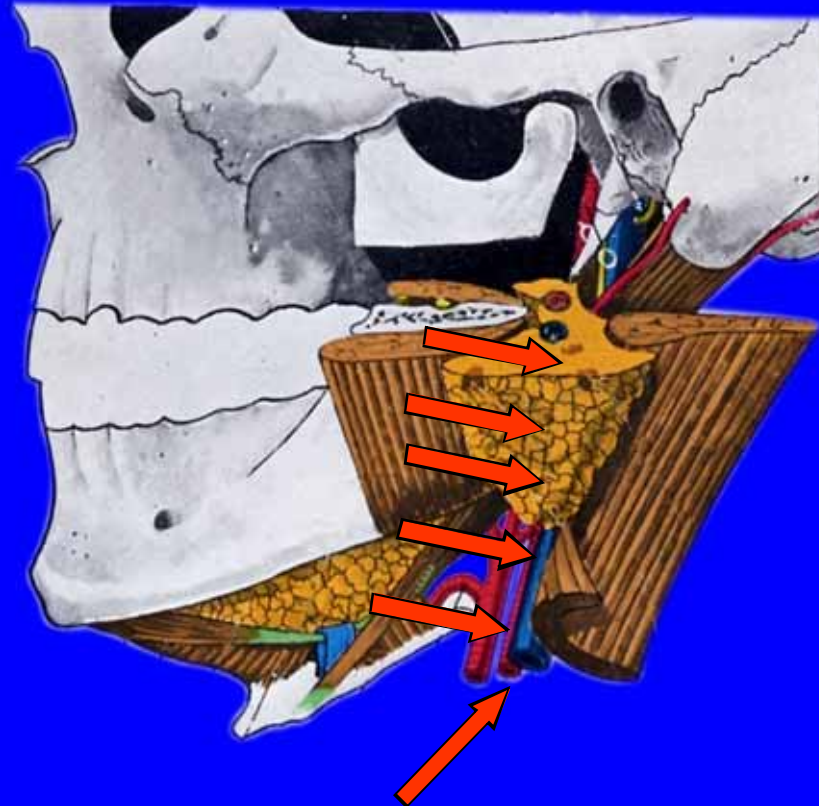

Menu



Internal Carotid Artery



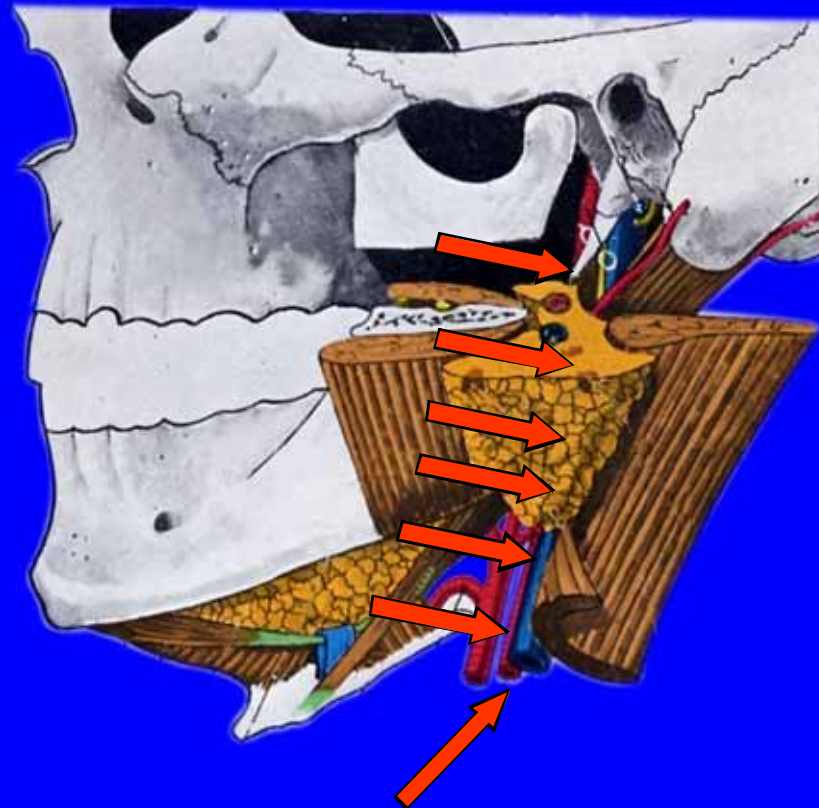

Menu



Internal Carotid Artery



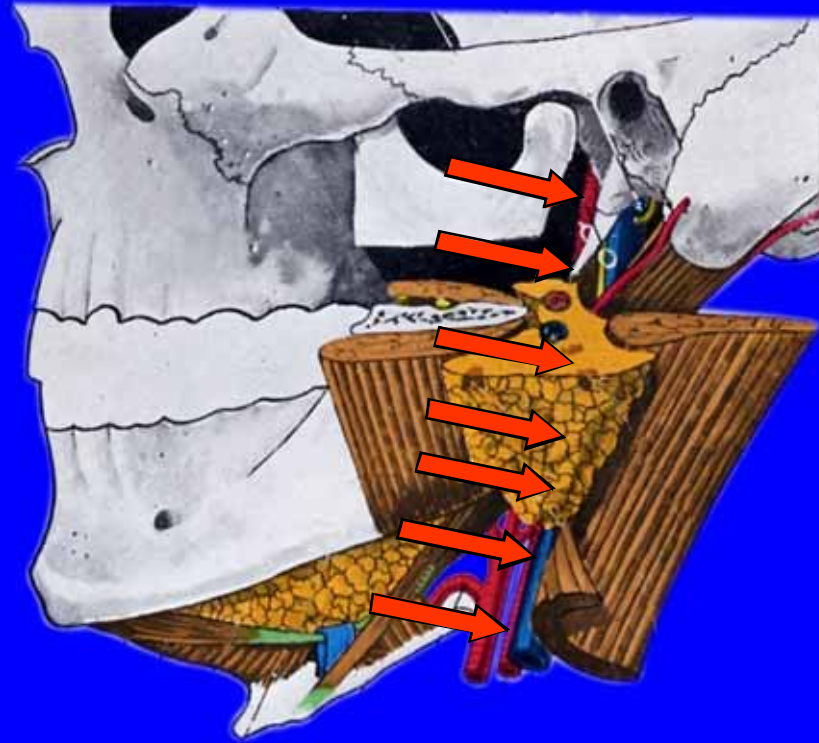

Menu



Jugular Vein



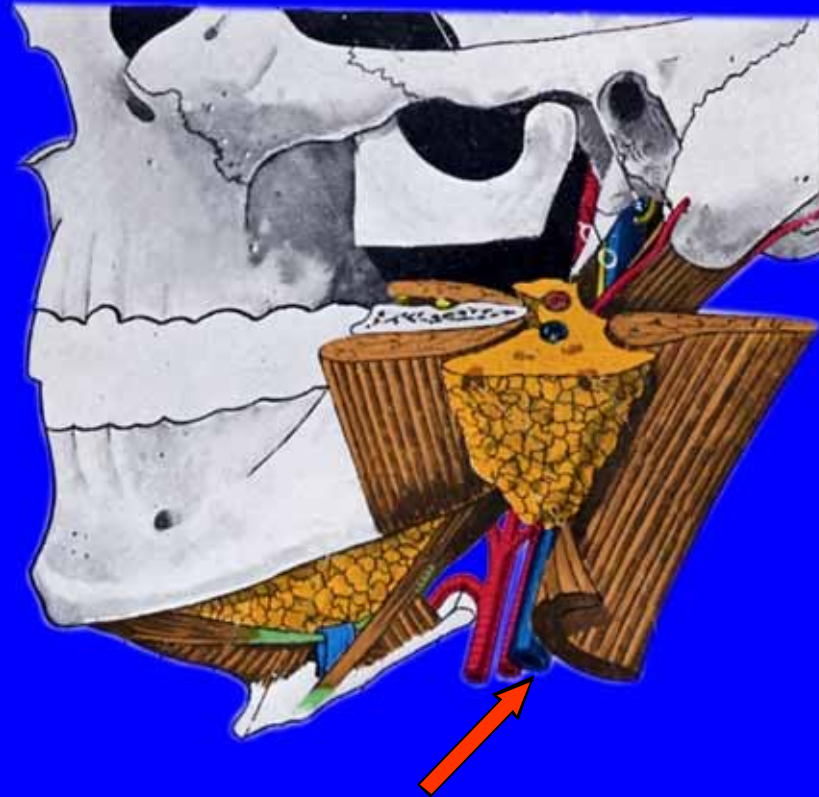

Menu



Common Carotid Artery



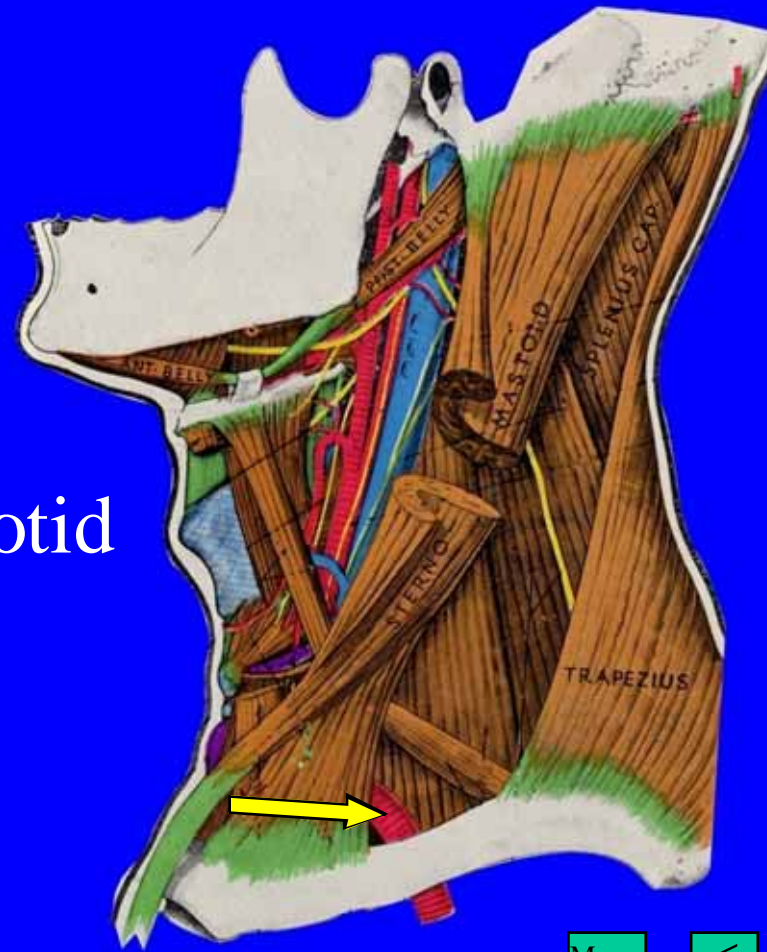

Menu



Common Carotid Artery



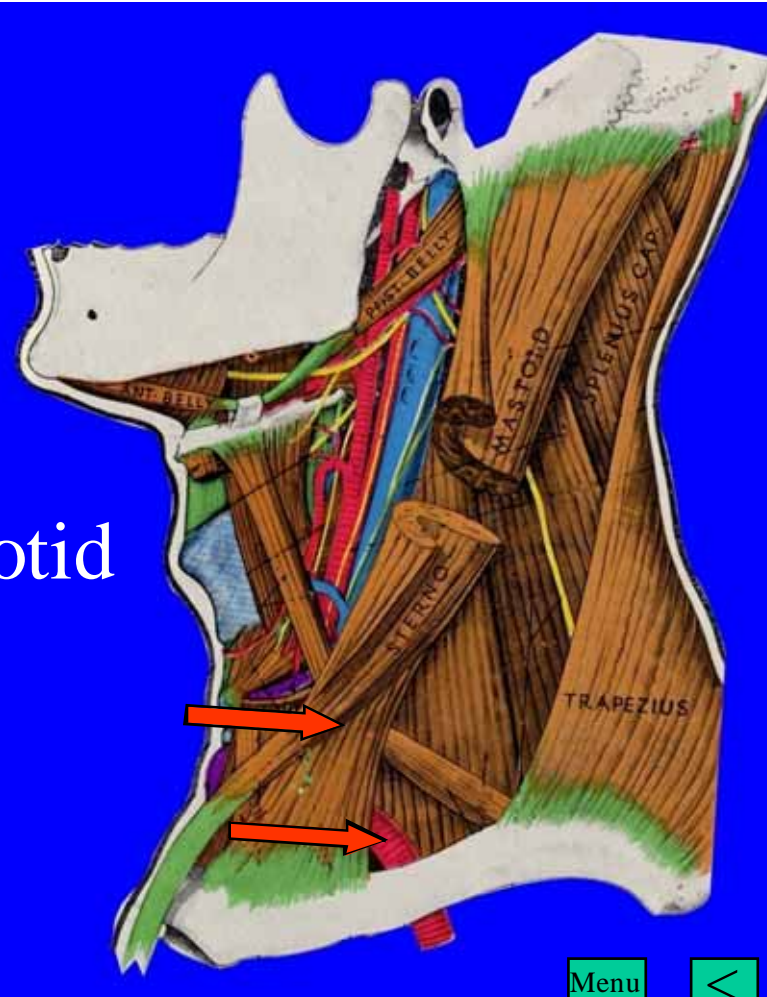

Common Carotid Artery



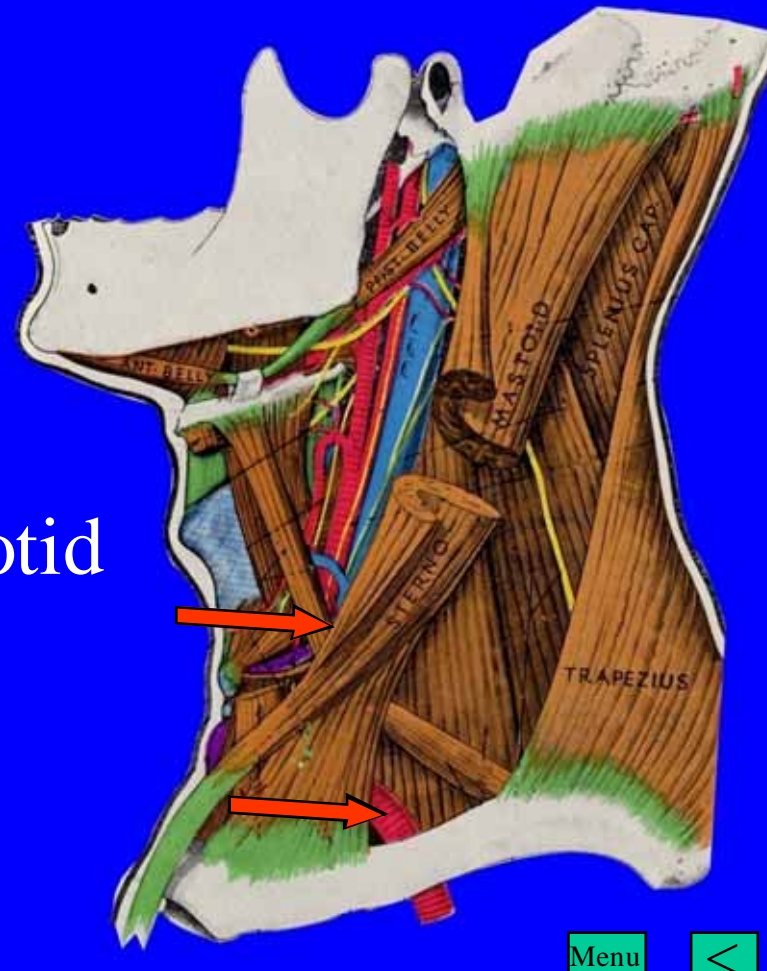

Common Carotid Artery



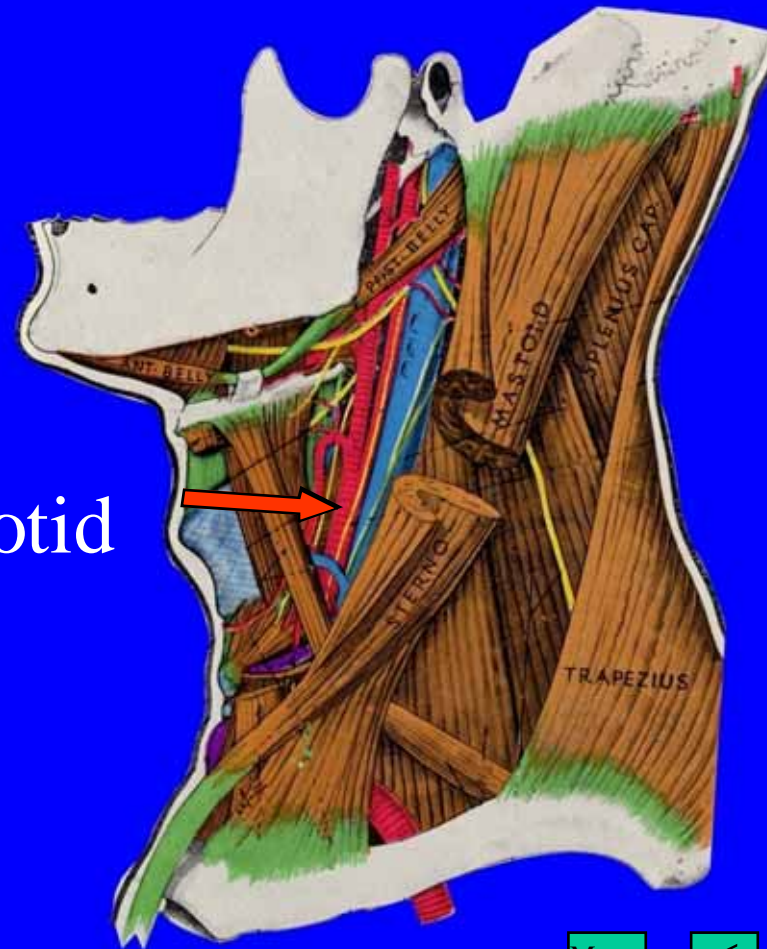

Menu



External Carotid Artery



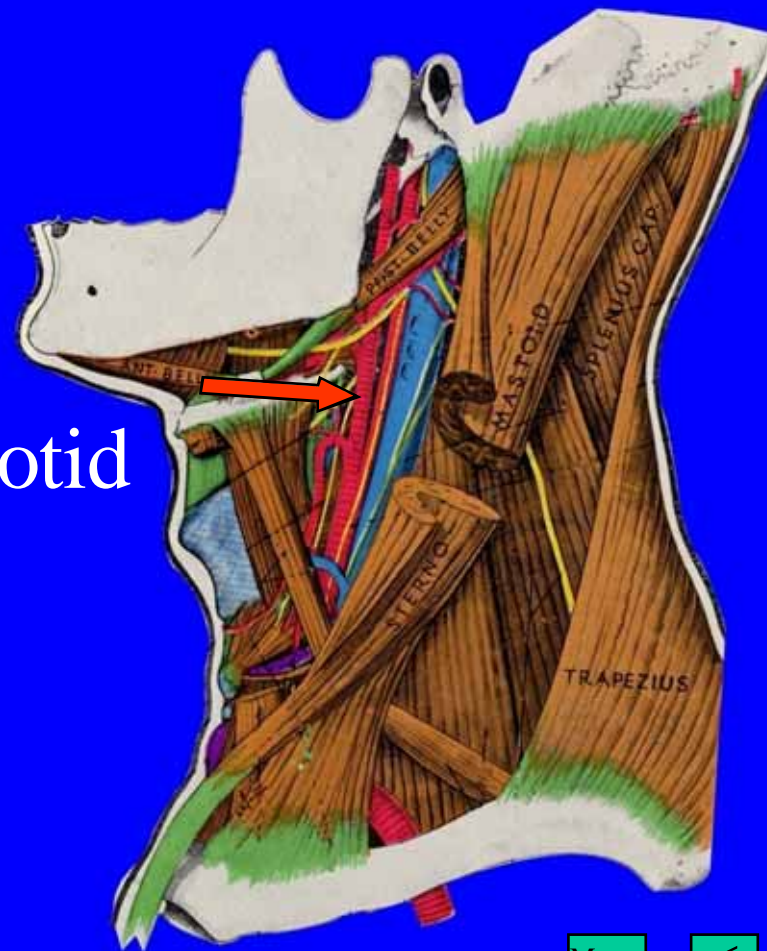

Menu



External Carotid Artery



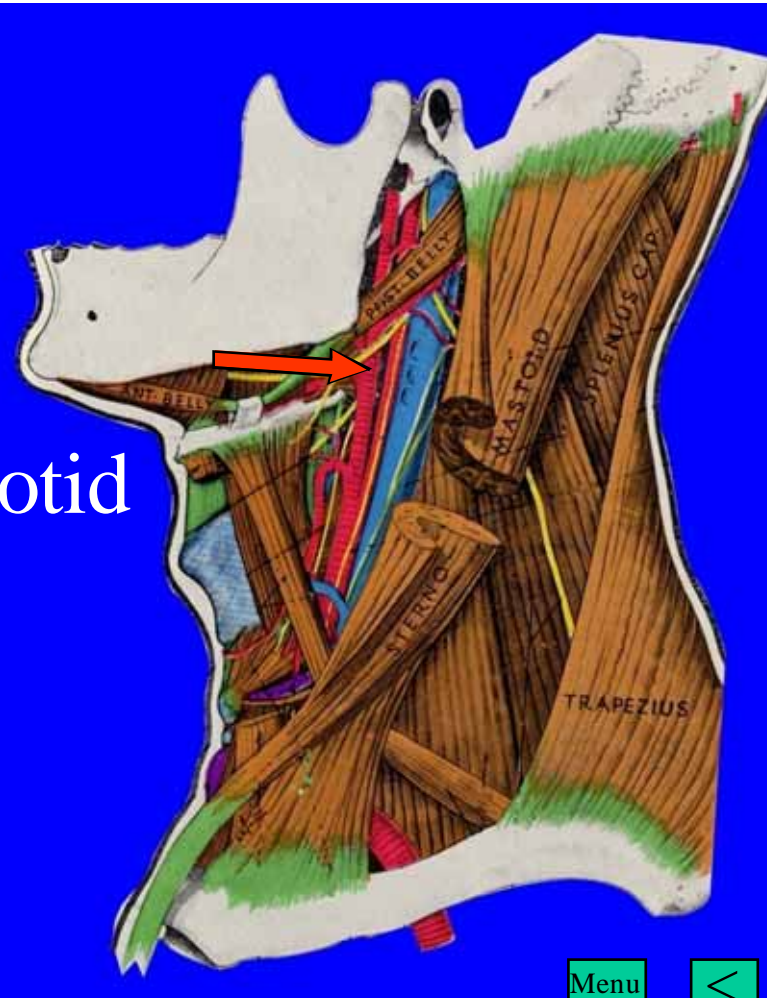

Menu



External Carotid Artery



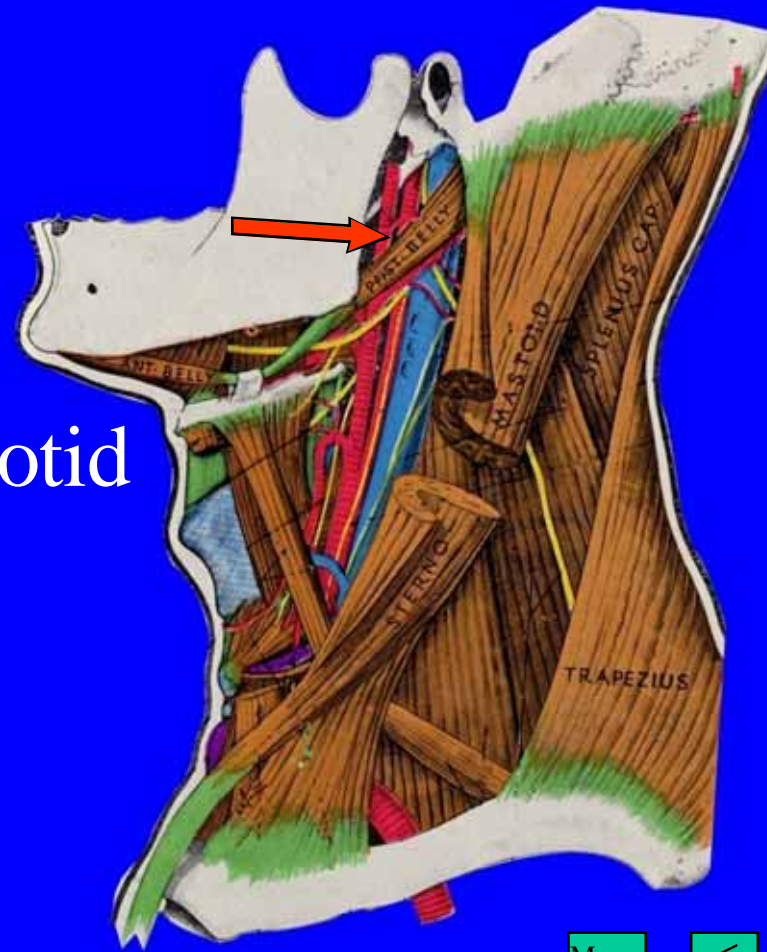

Menu



Internal Carotid Artery



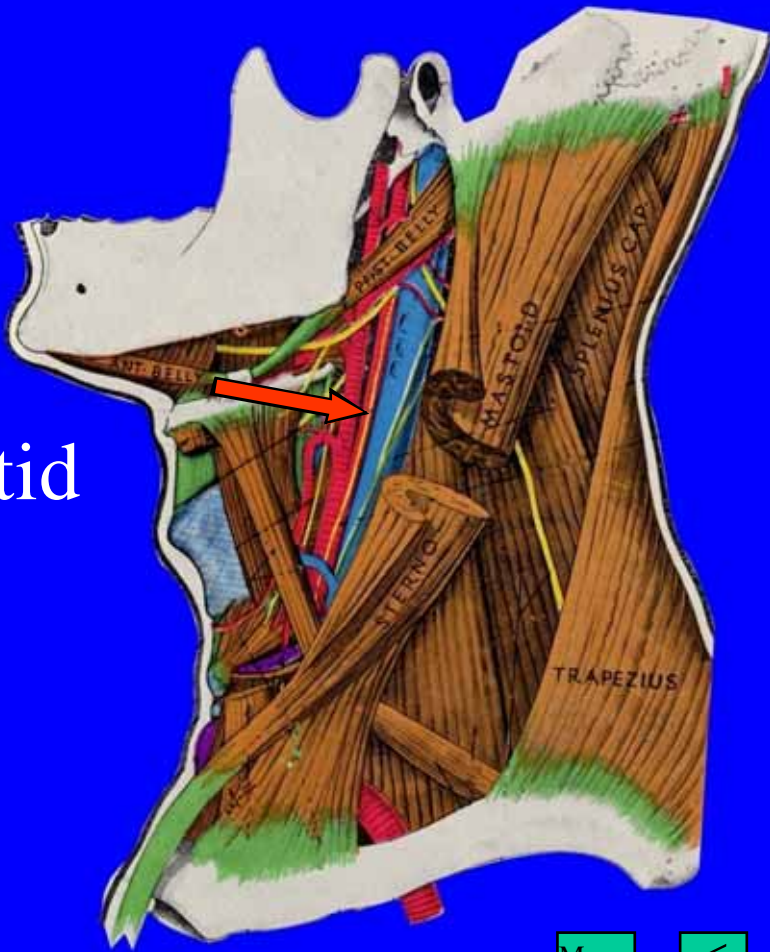

Menu



Internal Carotid Artery



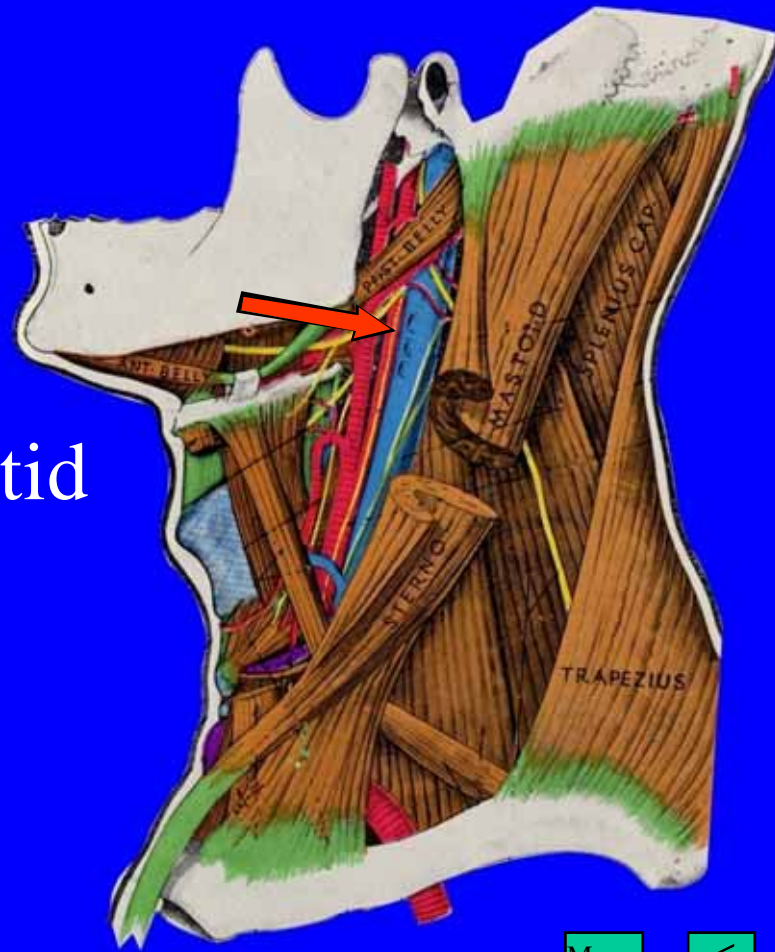

Menu



Internal Carotid Artery



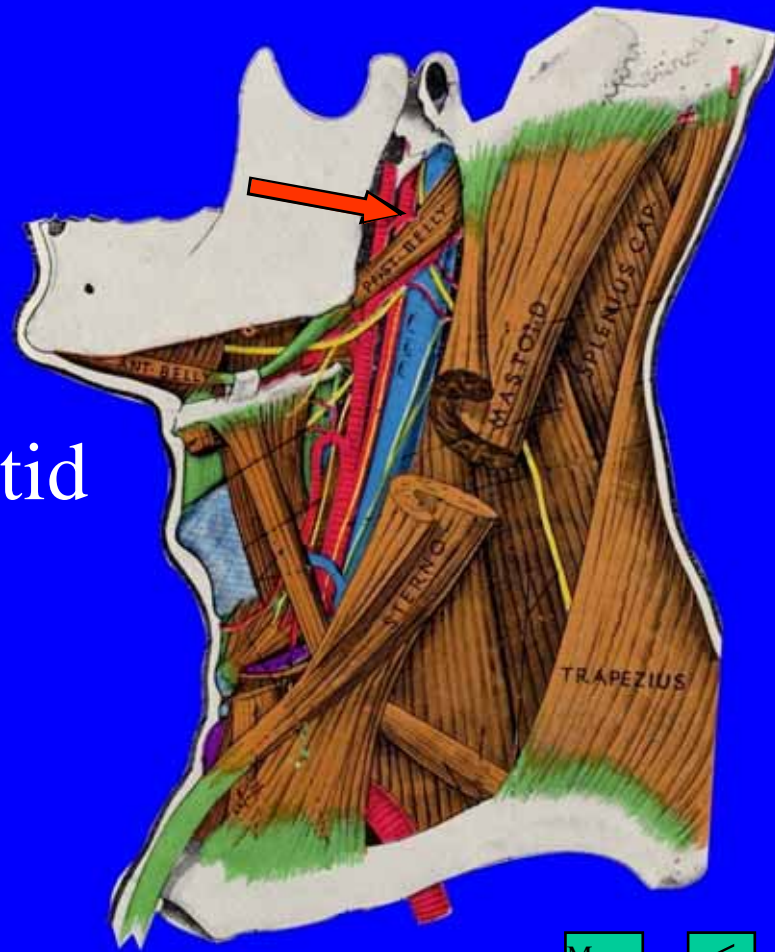

Menu



Superior Thyroid Artery



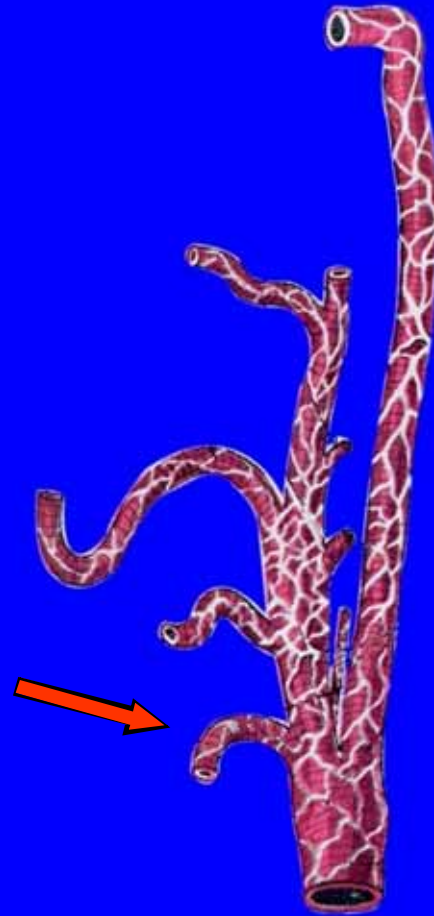

Menu



Lingual Artery



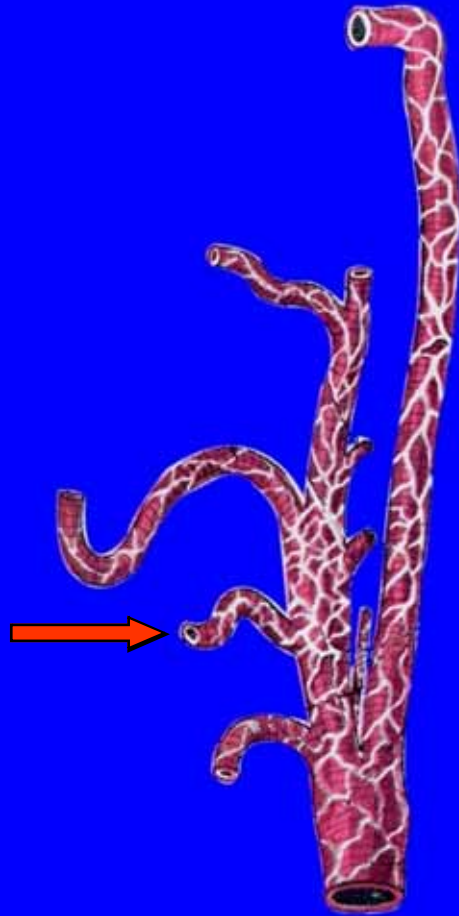

Menu



Lingual Artery



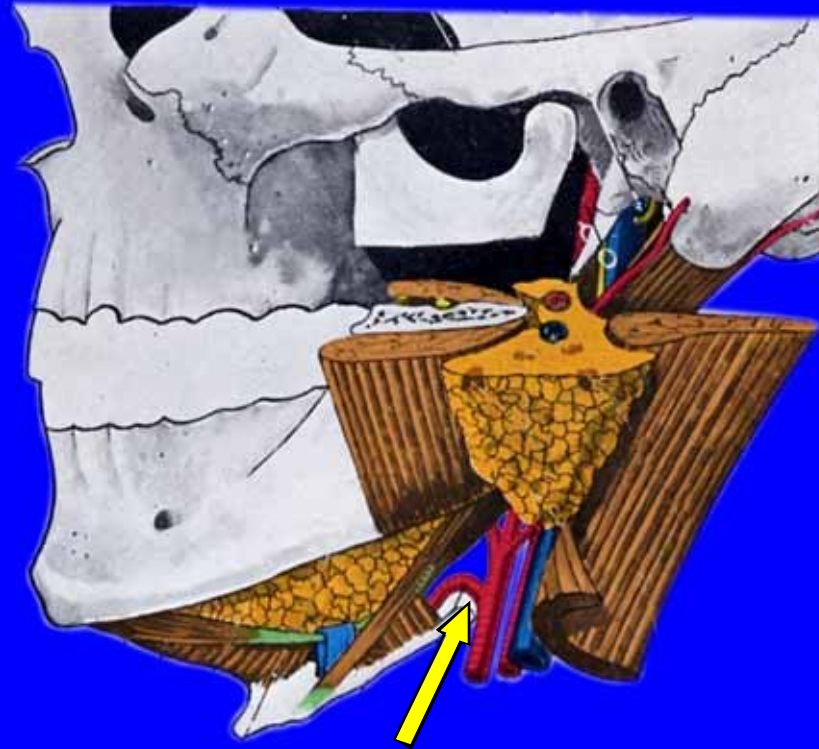

Menu



Lingual Artery



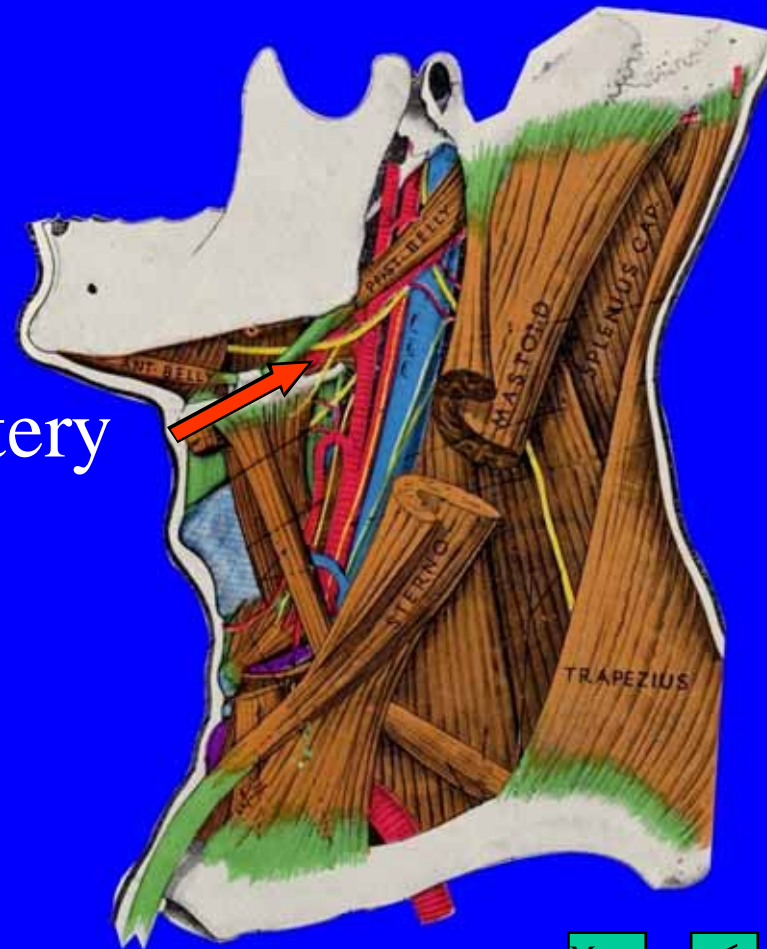

Menu



Lingual Artery



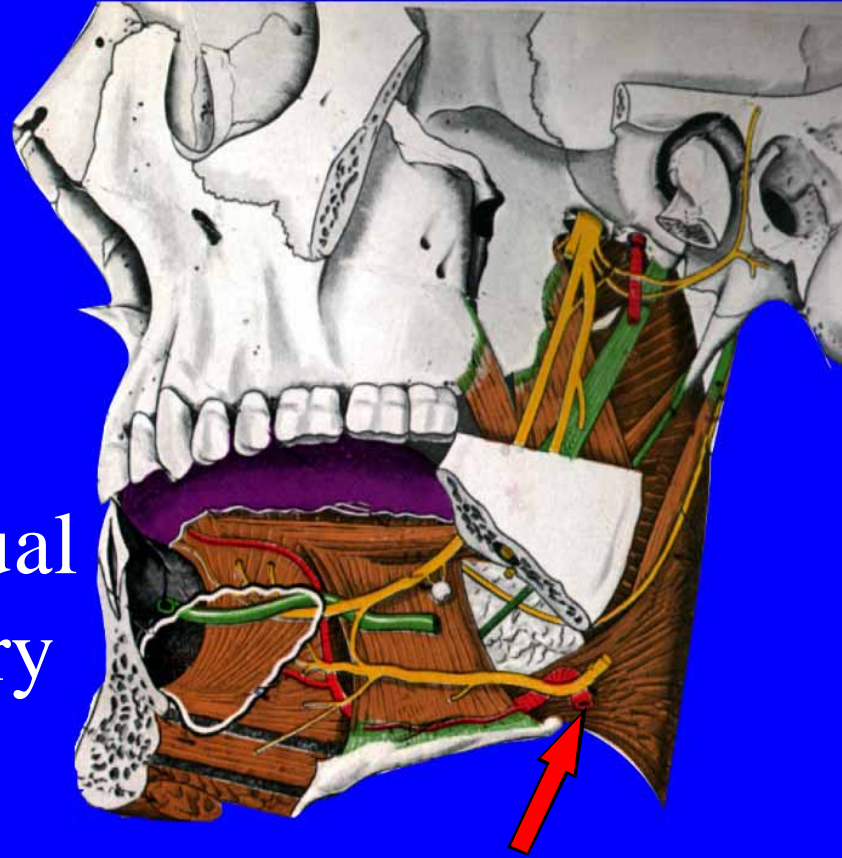

Menu



Lingual Artery



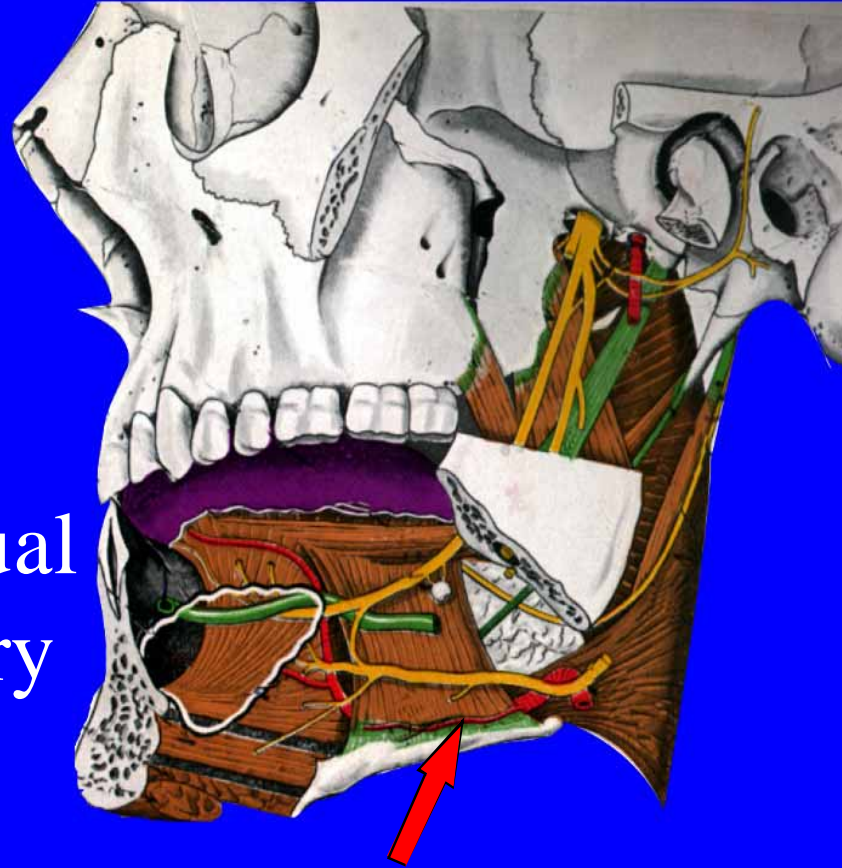

Menu



Lingual
Artery



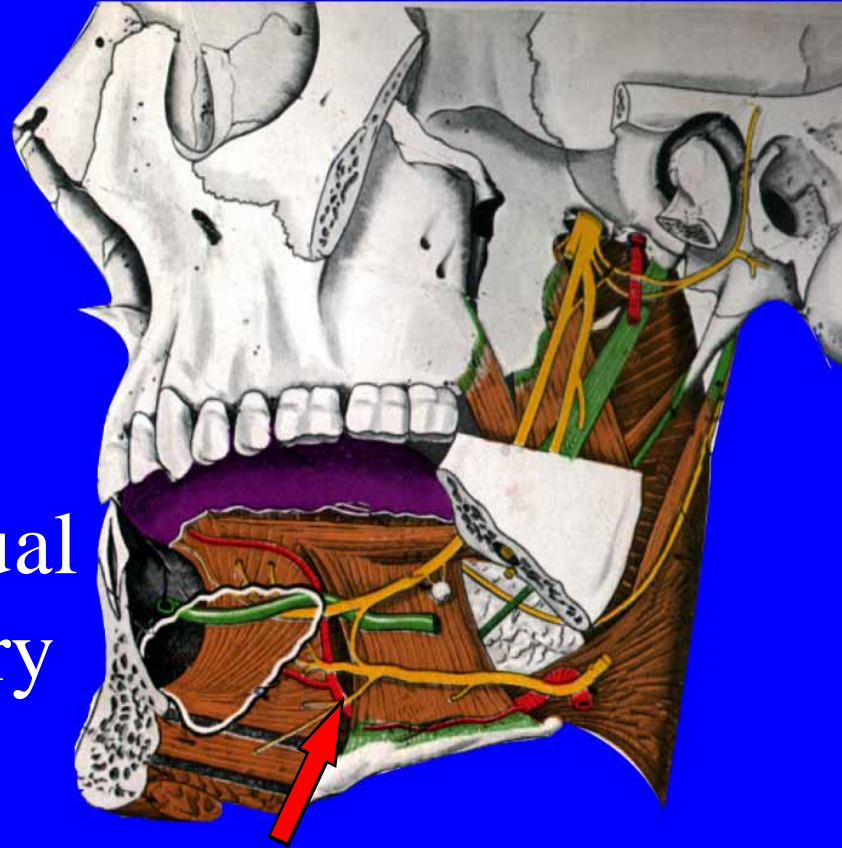

Menu



Lingual
Artery



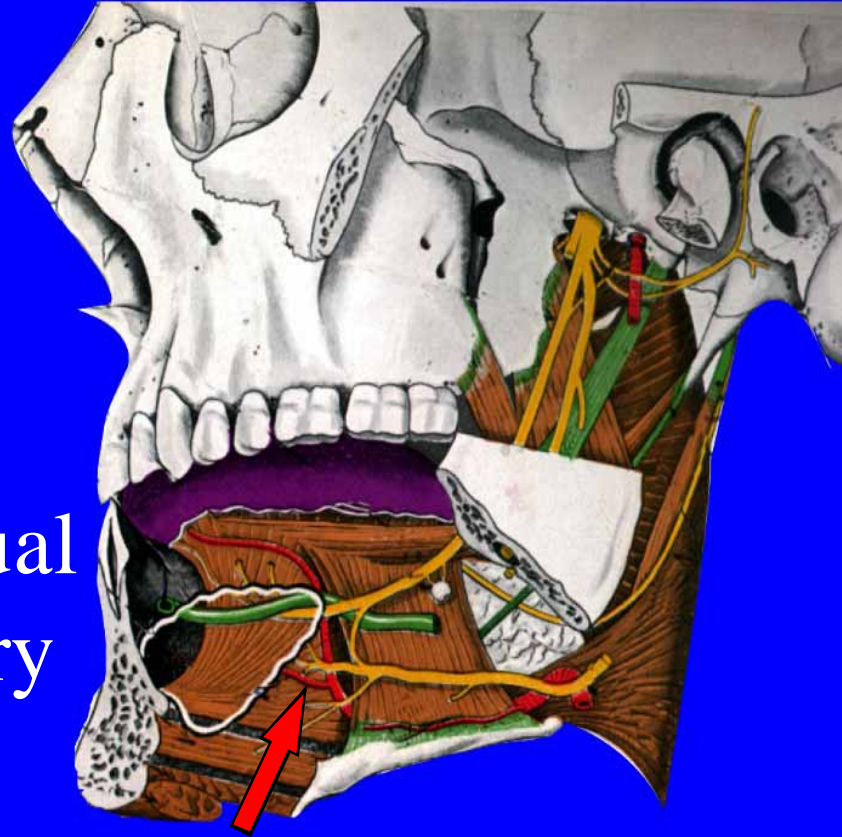

Menu



Lingual
Artery



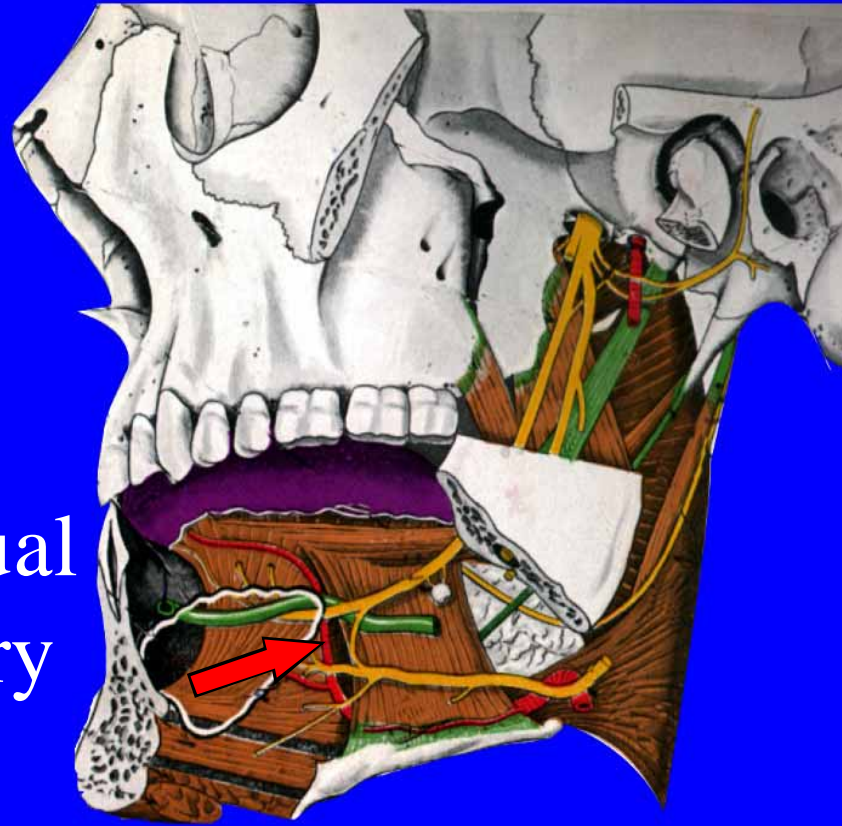

Menu



Lingual
Artery



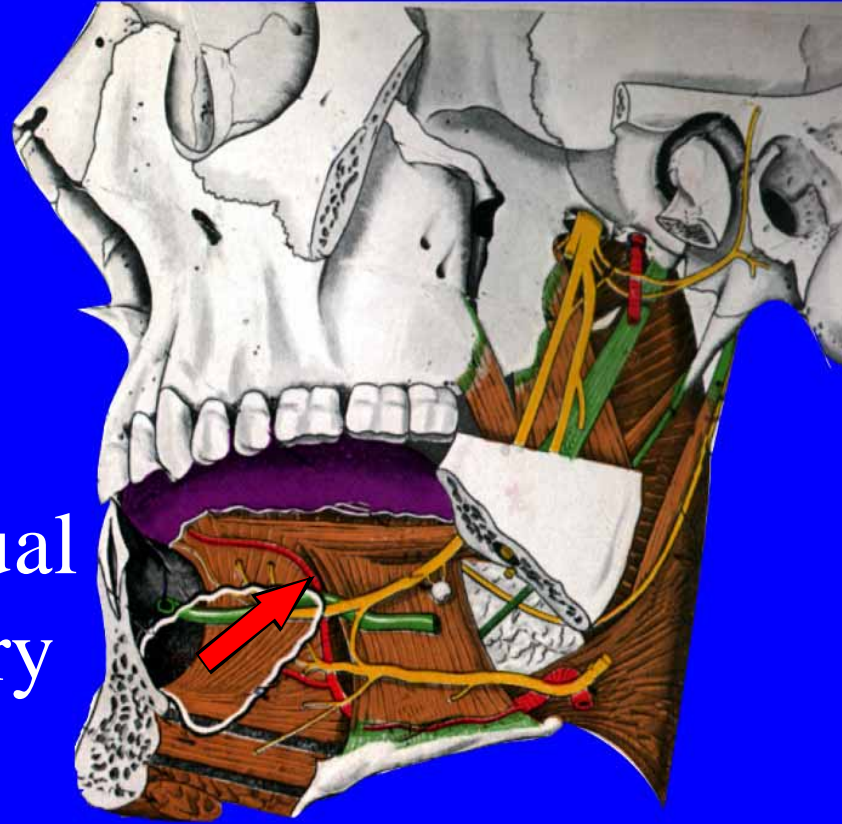

Menu



Lingual
Artery



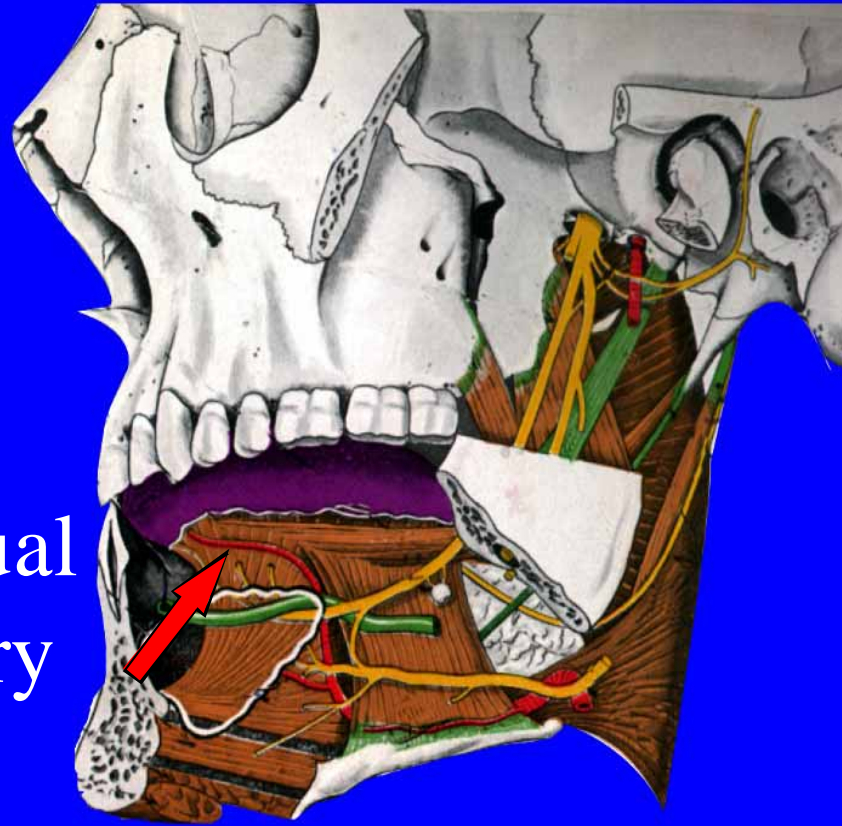

Menu





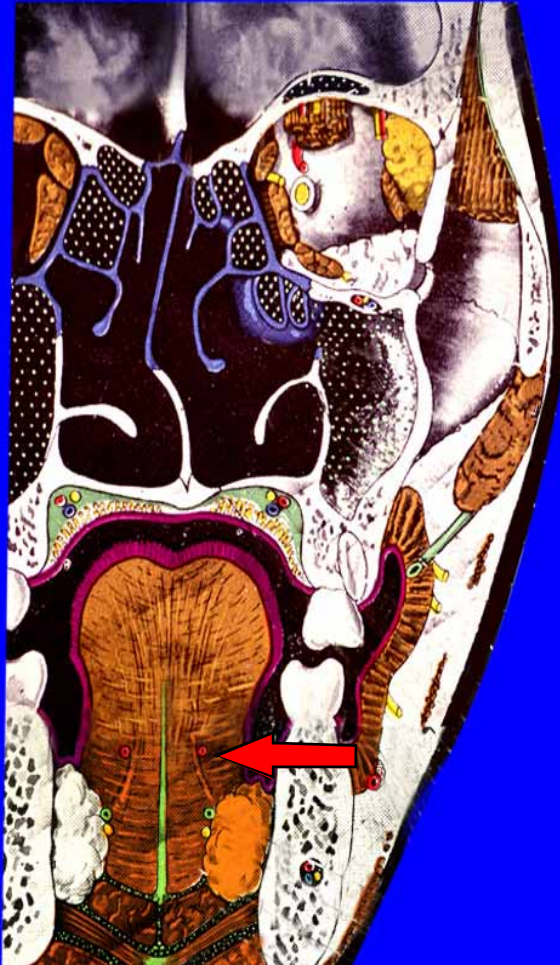

Lingual Artery

Menu





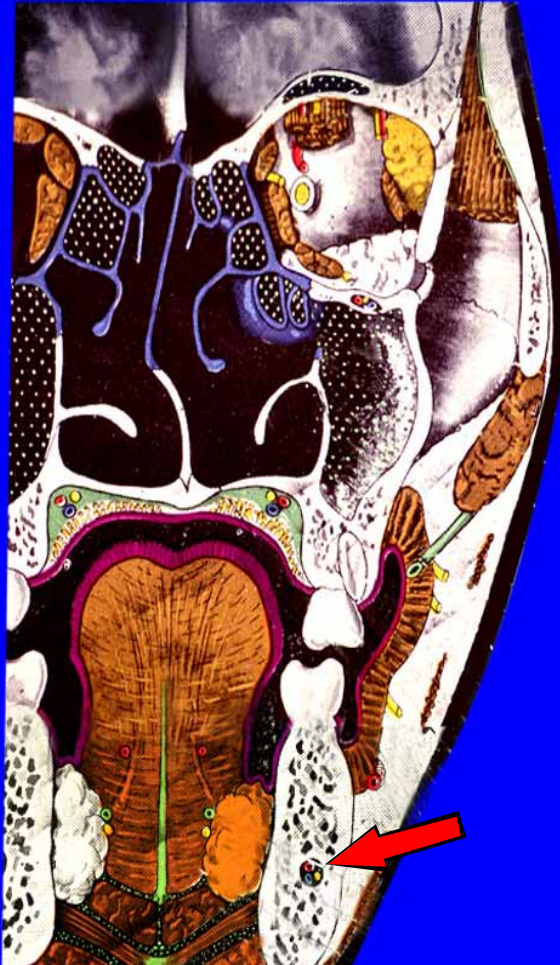

Inferior Dental Artery Bleeding

Menu



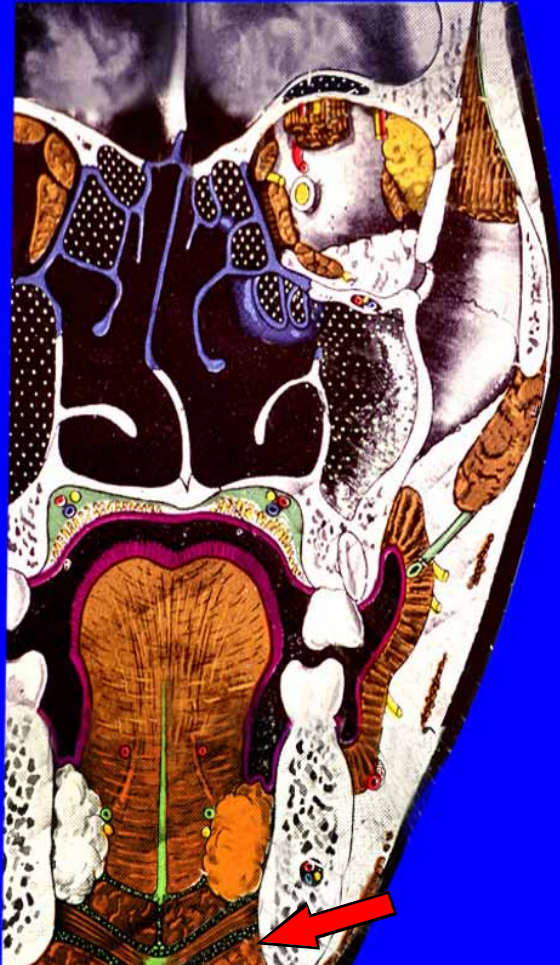

Mylohyoid Space

Menu



Facial Artery



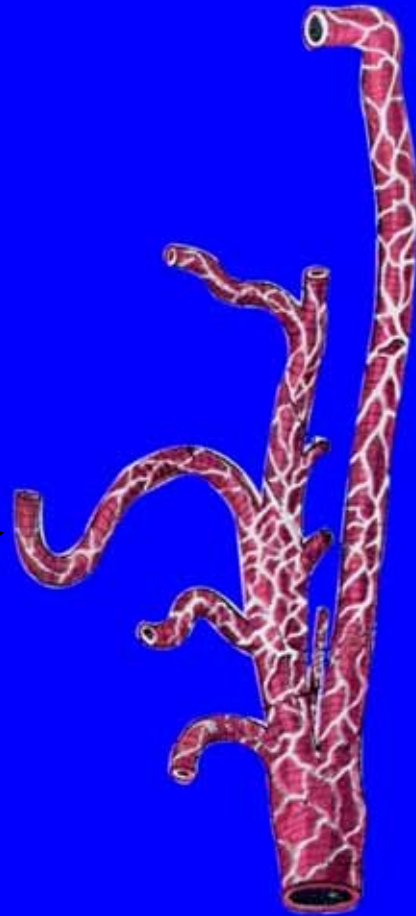

Menu



External Carotid Artery



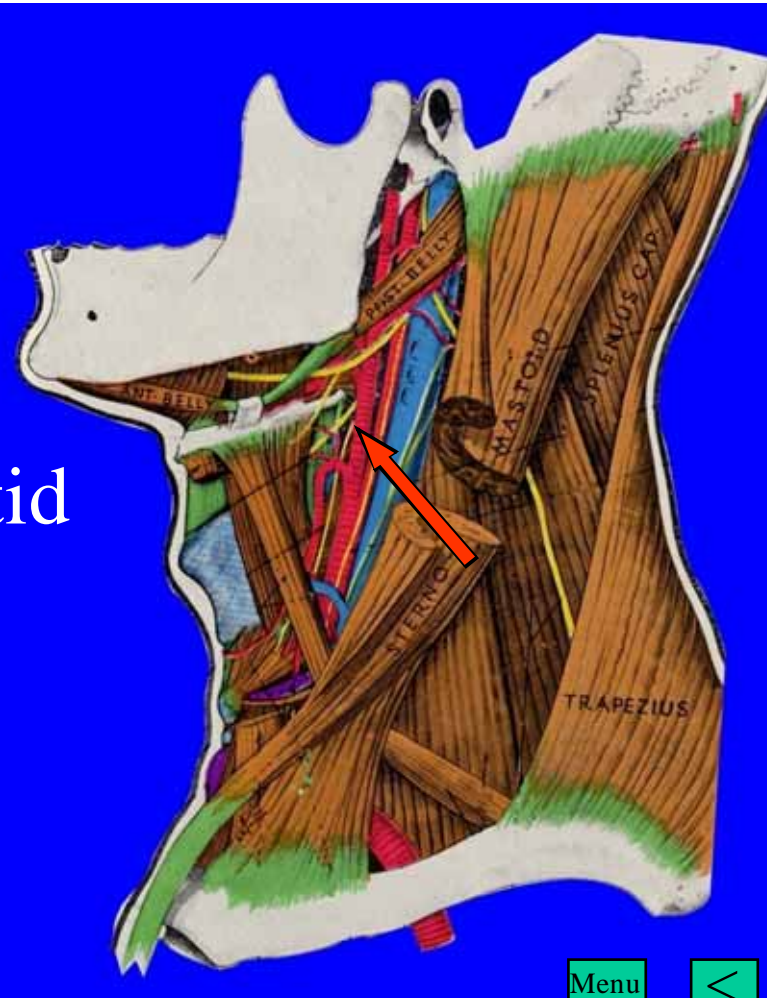

Facial Artery



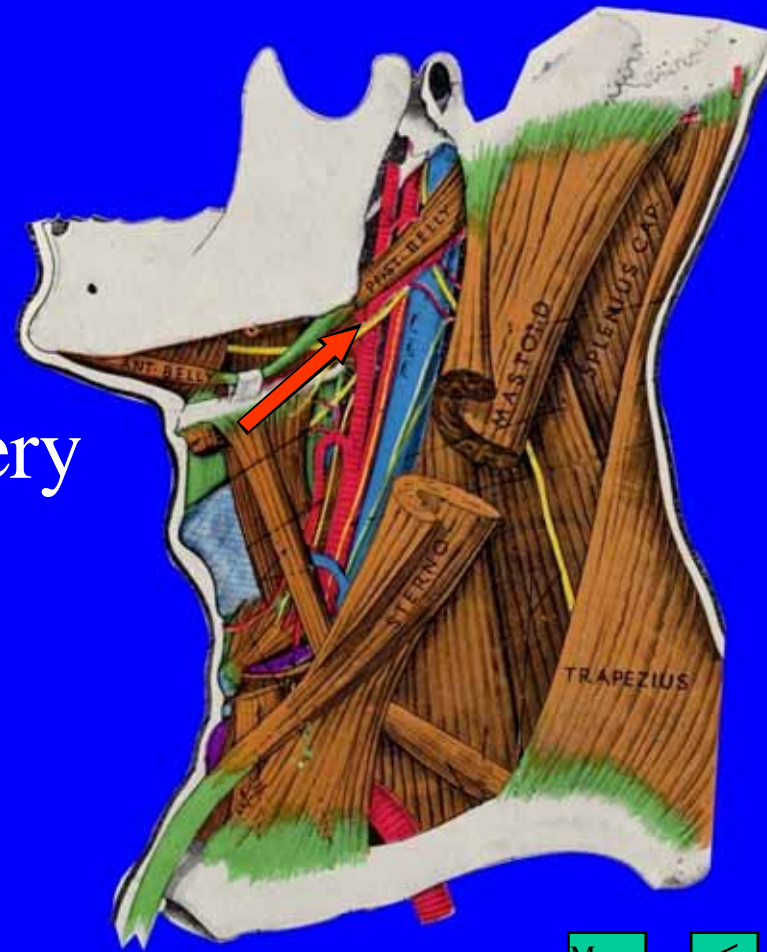

Menu



Facial Artery



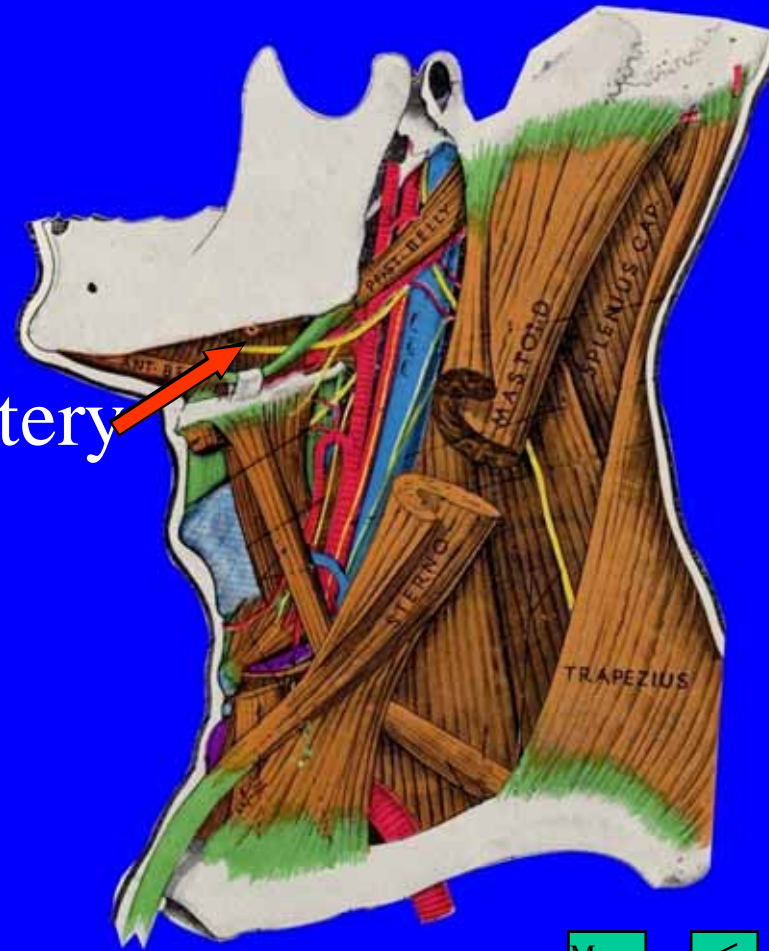

Menu



Facial Artery



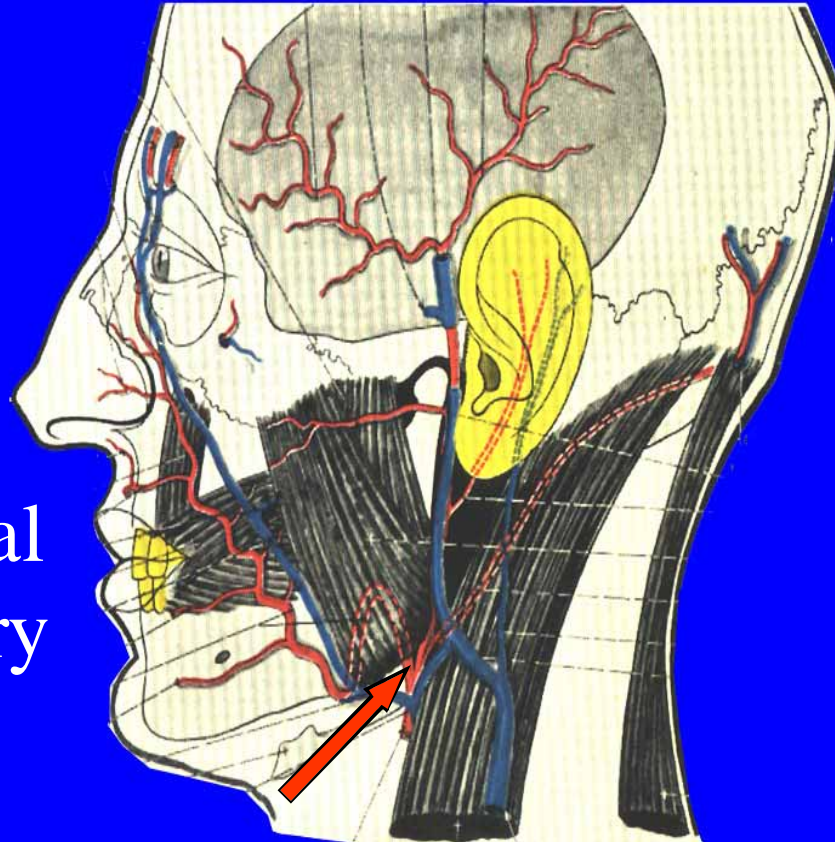

Menu



Facial
Artery



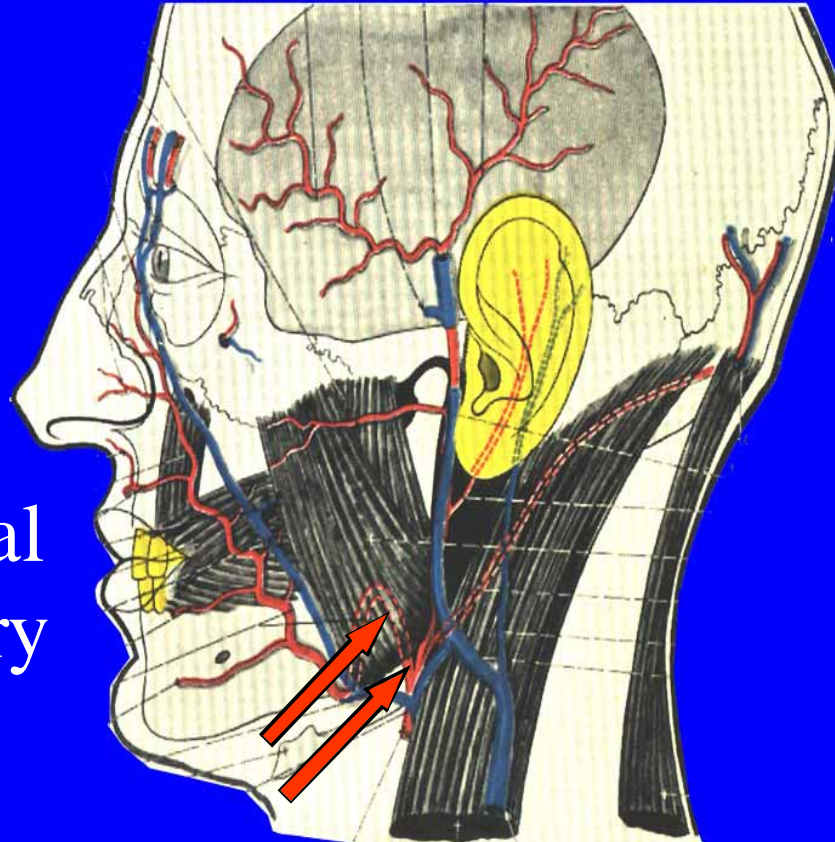

Menu



Facial
Artery



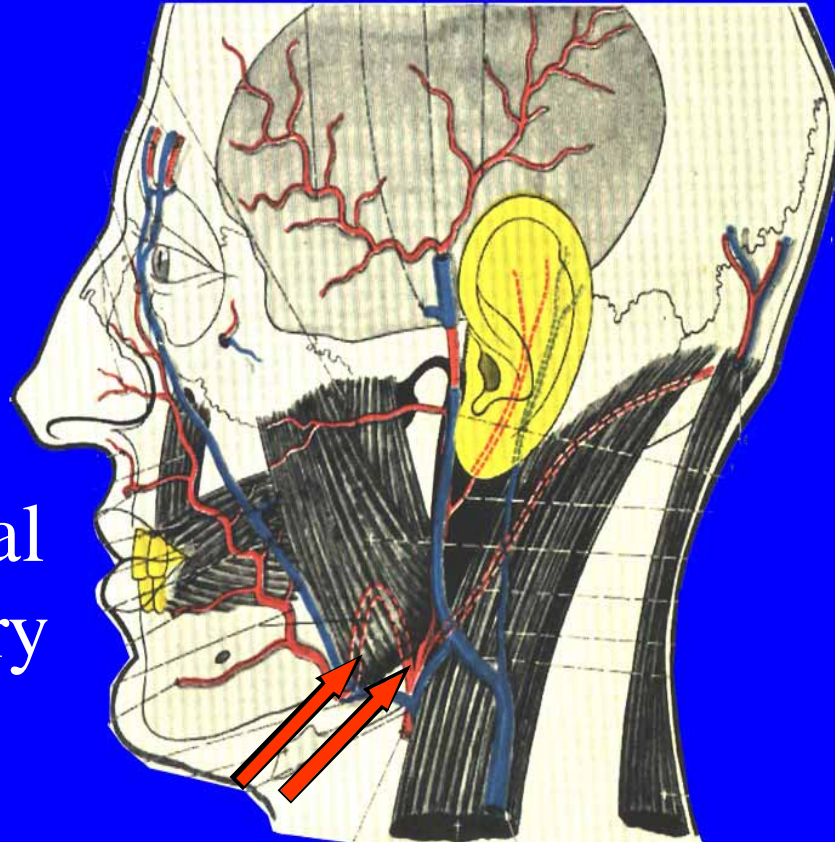

Menu



Facial
Artery



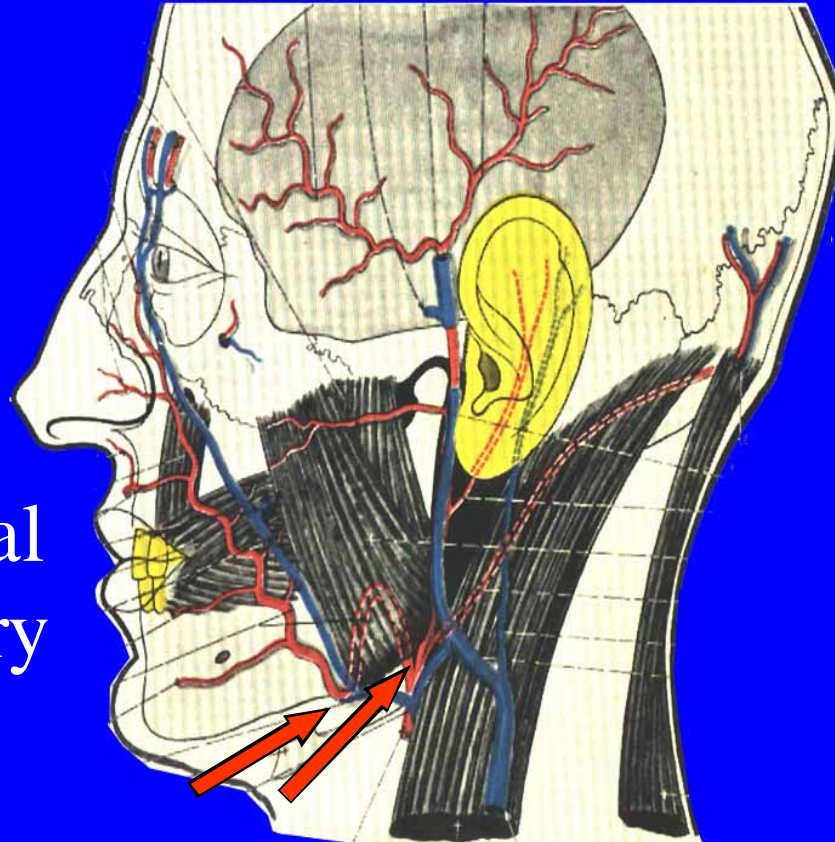

Menu



Facial
Artery



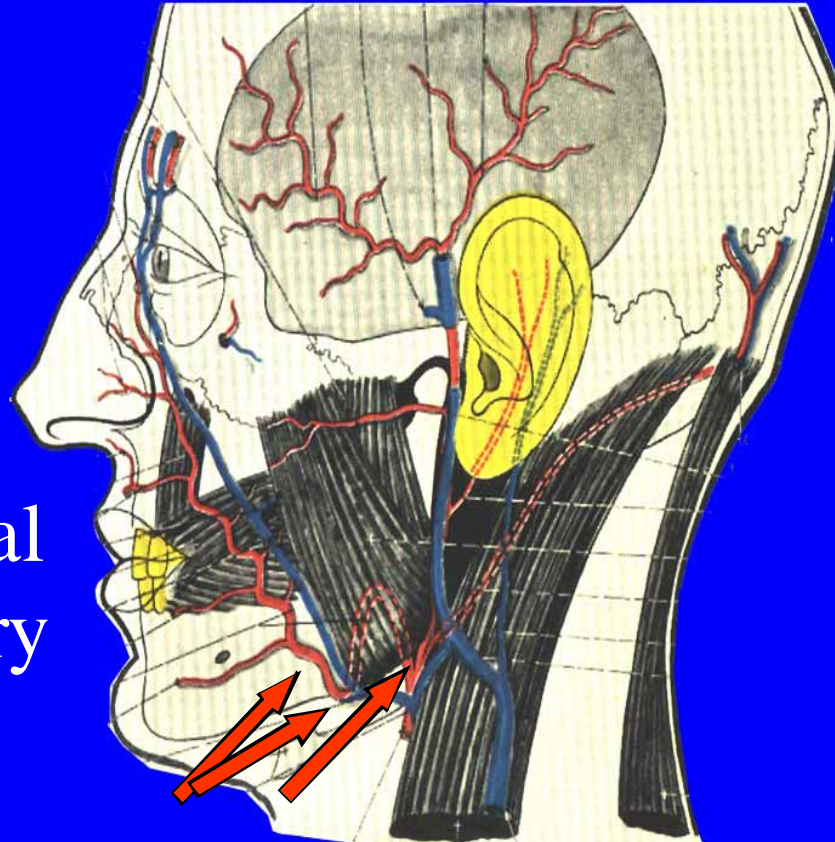

Menu



Facial
Artery



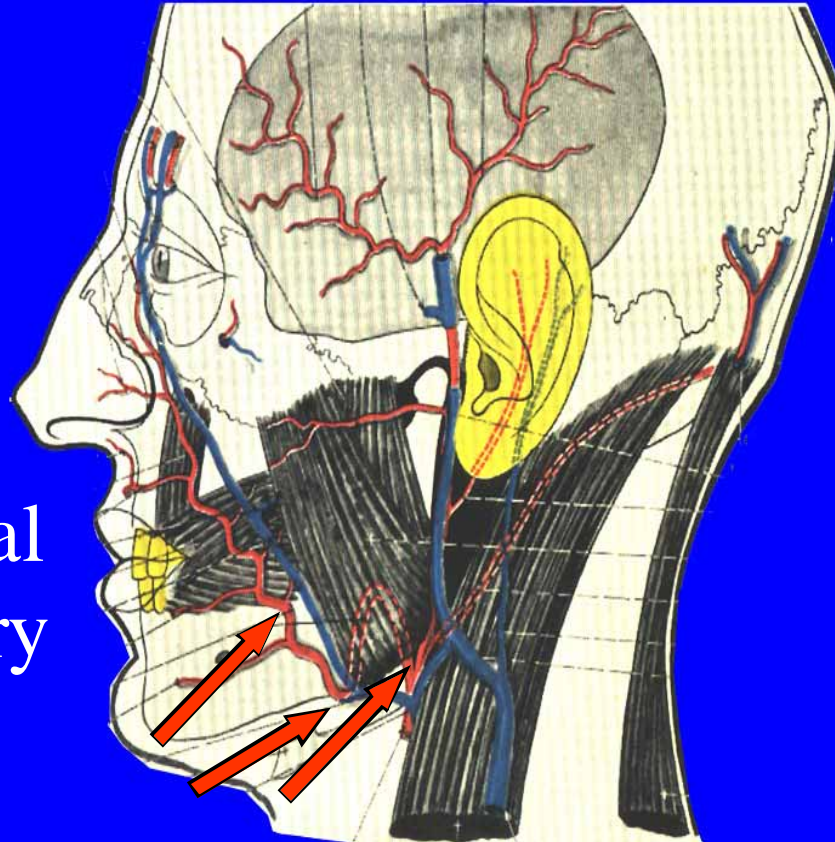

Menu



Facial
Artery



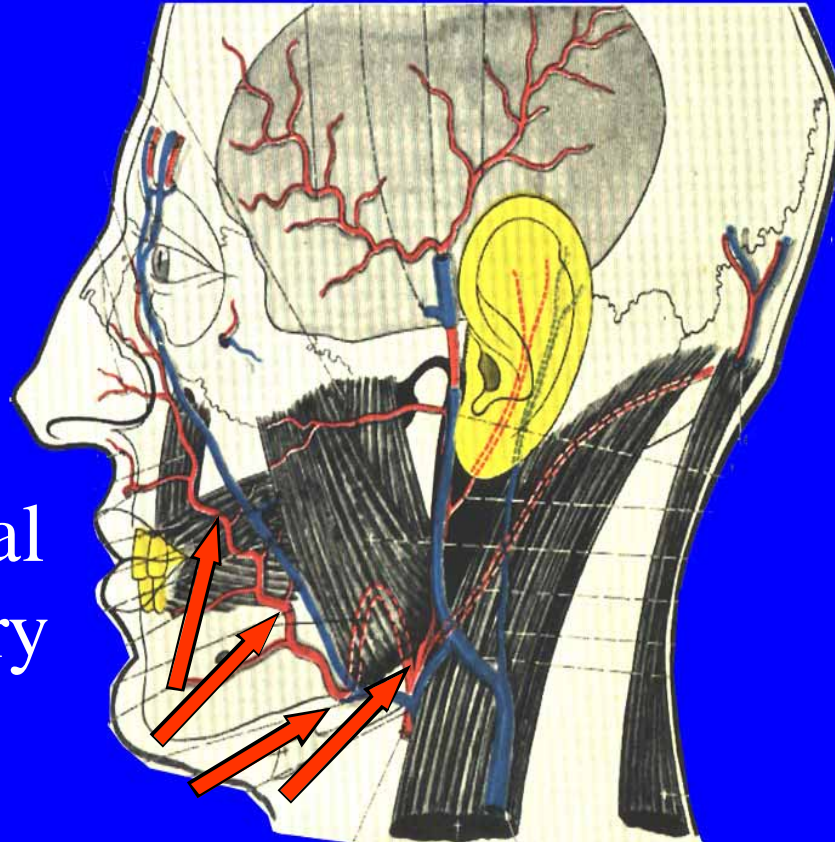

Menu

Facial
Artery



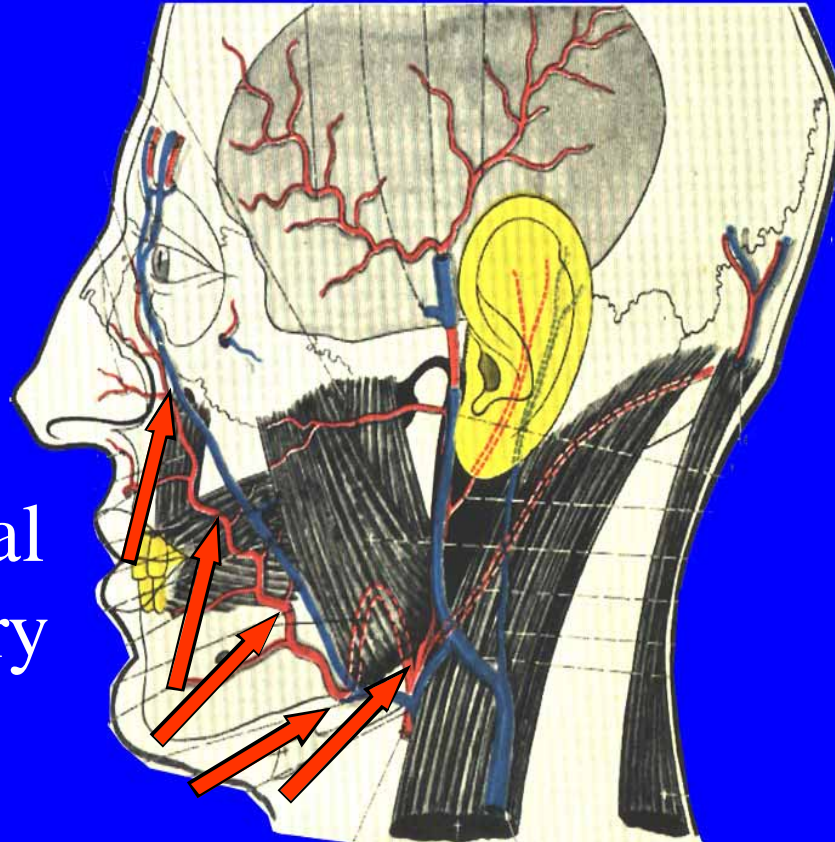

Menu



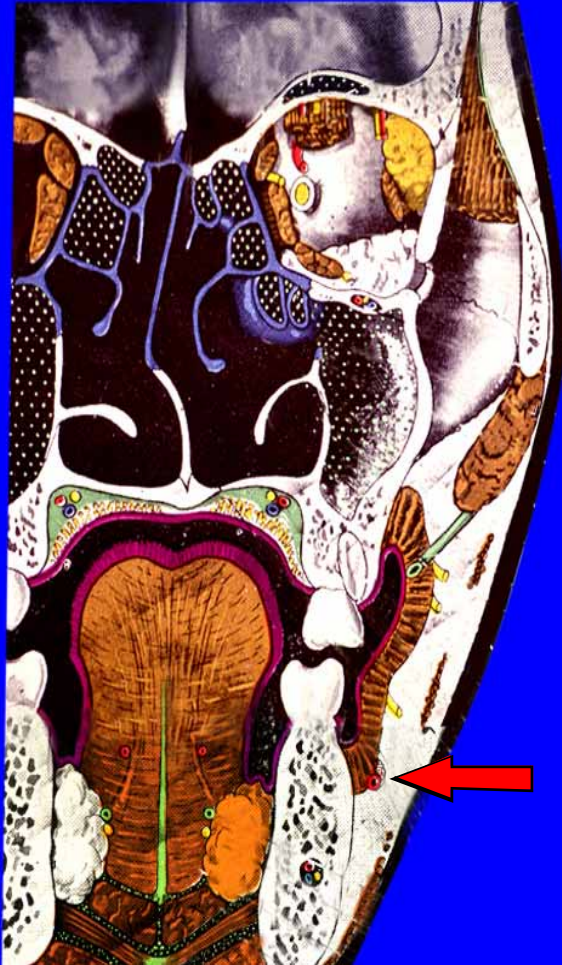

Facial
Artery

Menu



Maxillary Artery



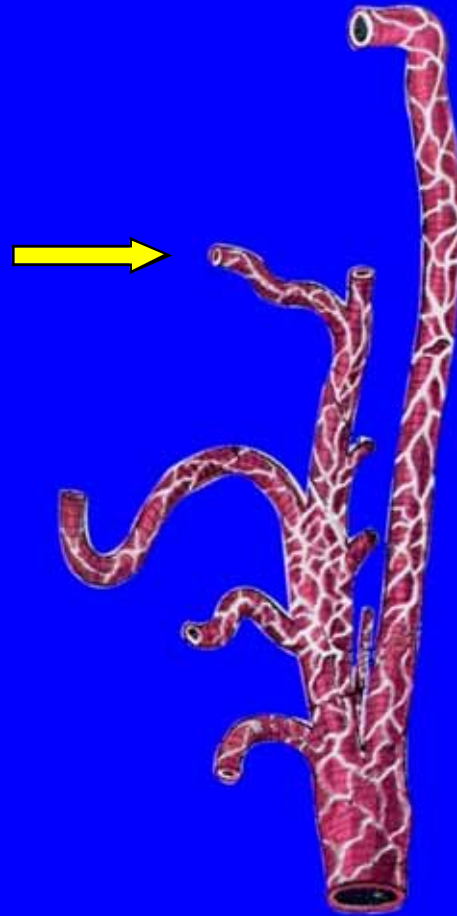

Menu



Maxillary Artery



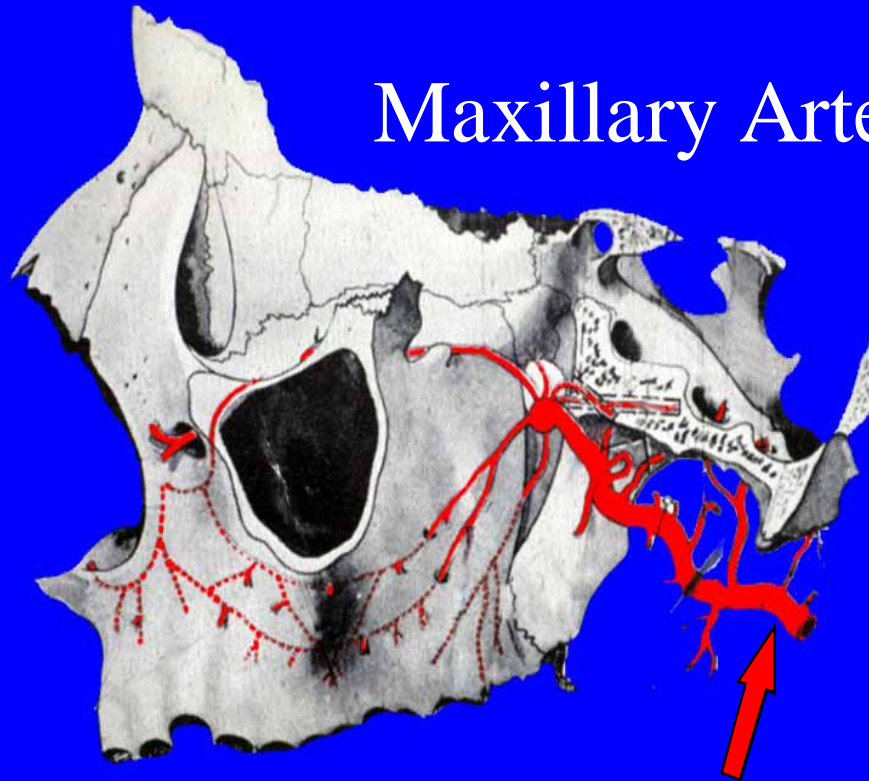

Menu



Maxillary Artery



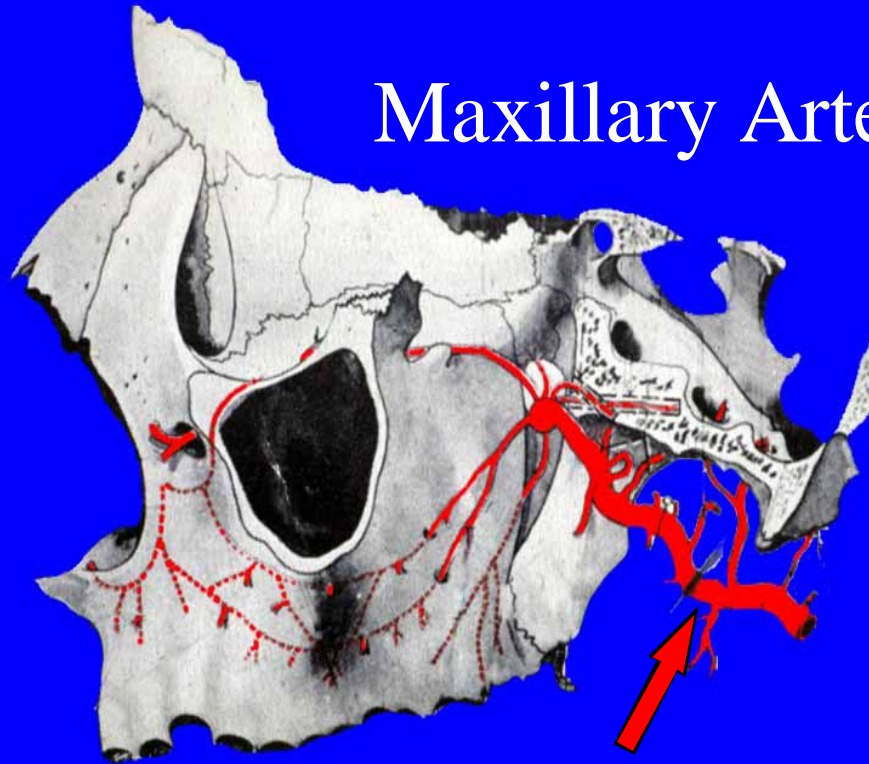

Maxillary Artery



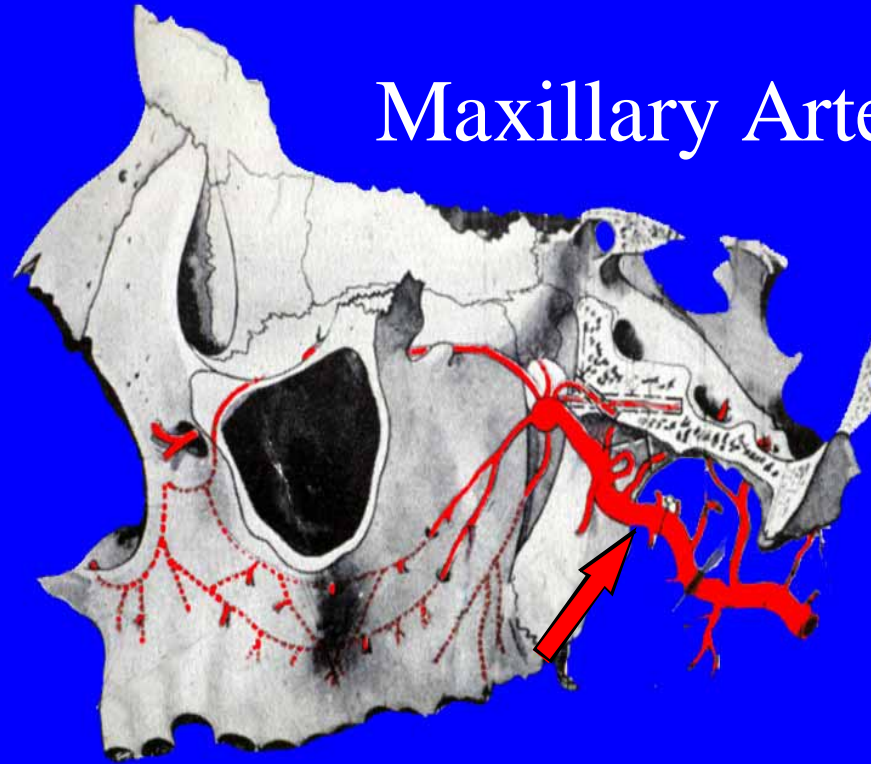

Maxillary Artery

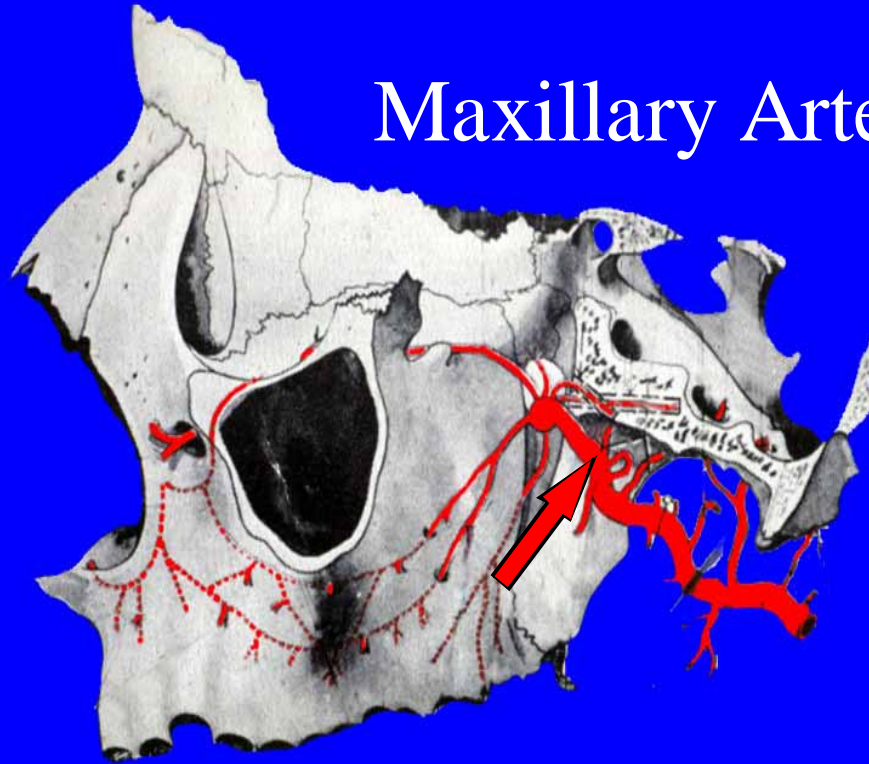

Maxillary Artery



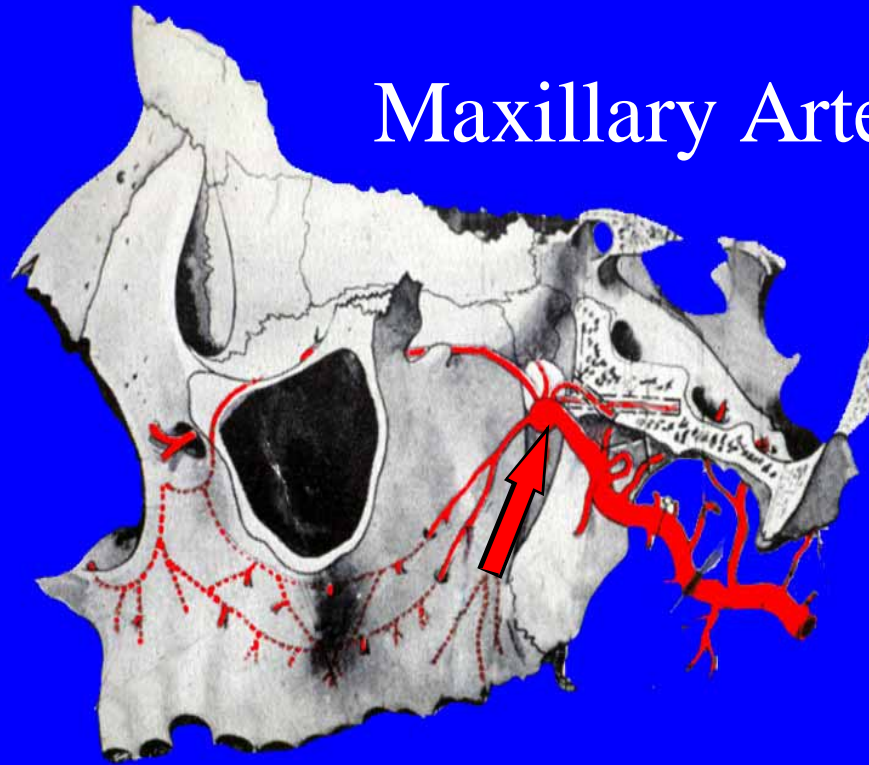

Greater Palatine Artery



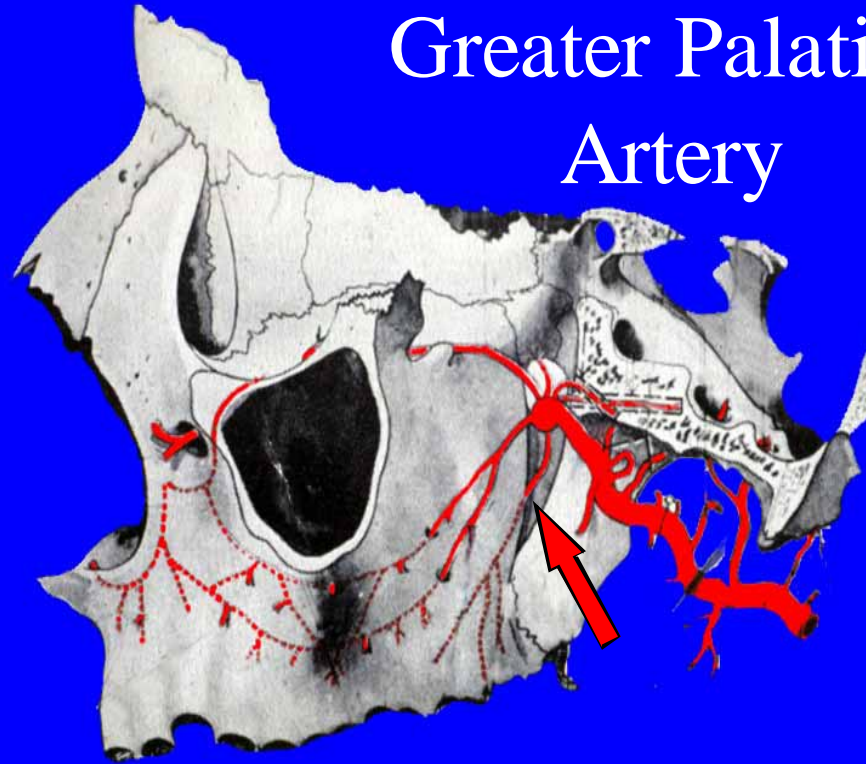

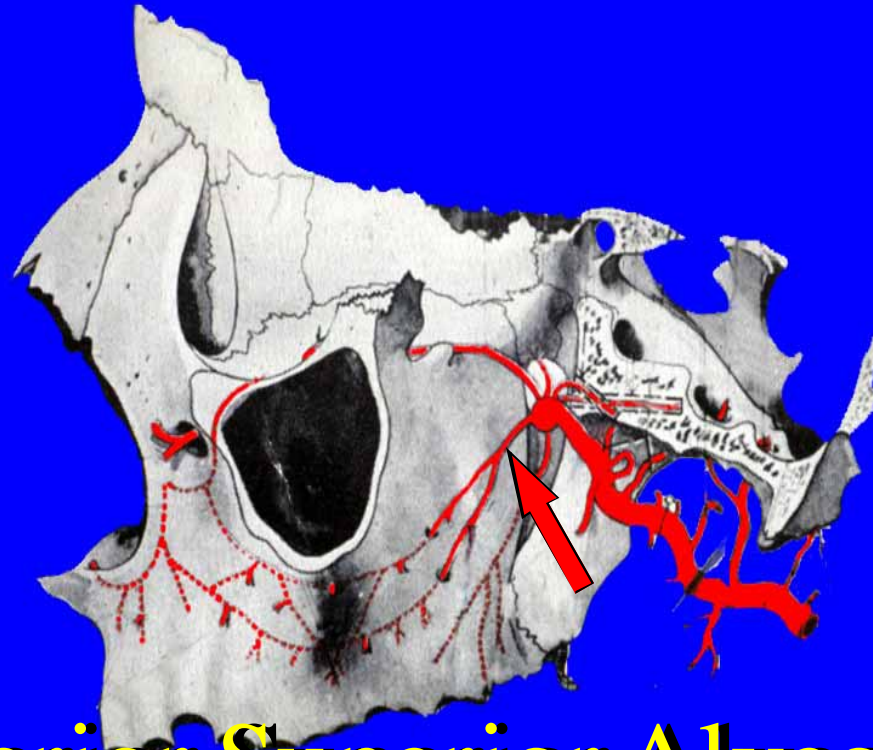

**Posterior Superior Alveolar
Arteries**

Infra-
orbital
Artery



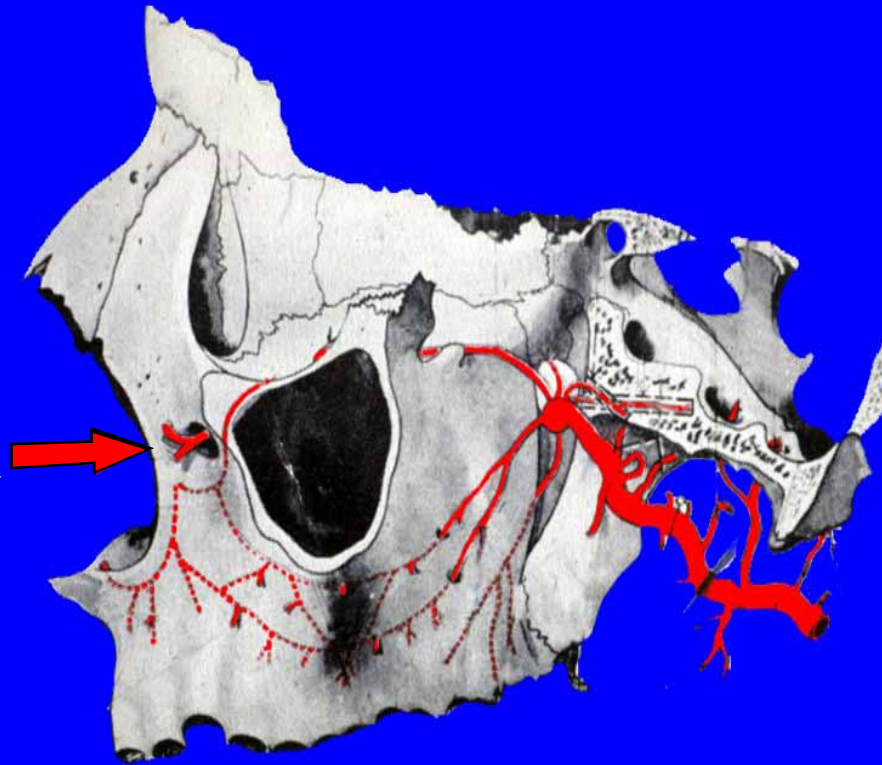

Pterygoid Venous Plexus



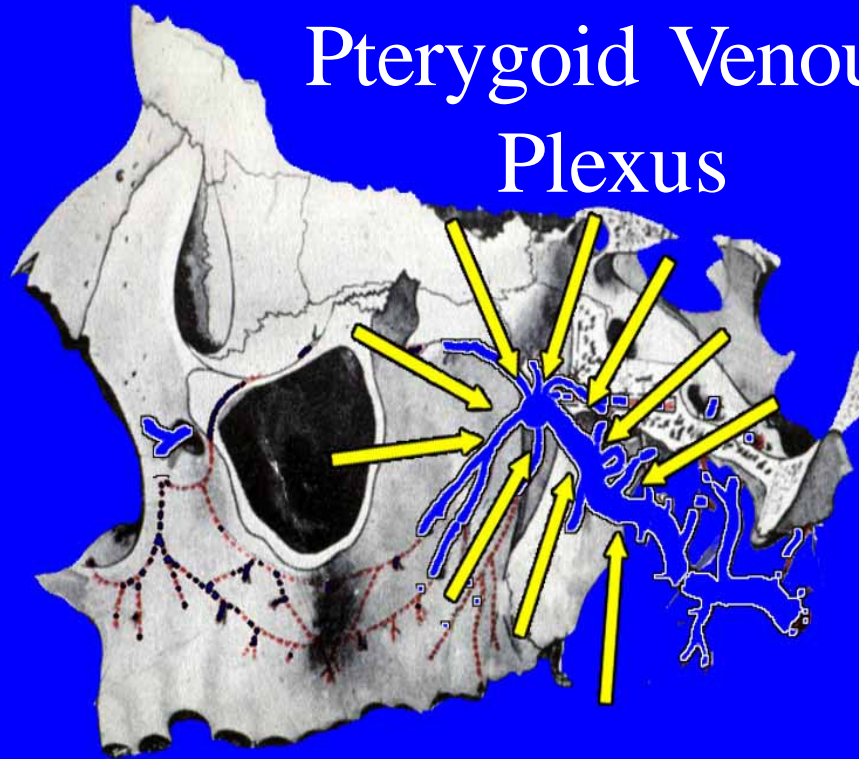

Menu



The Greater Palatine Vein



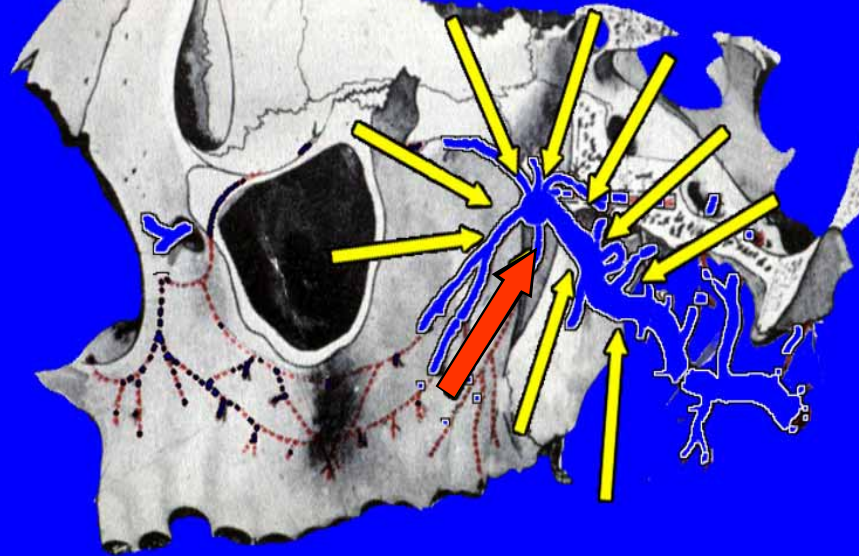

The Infra-orbital Vein



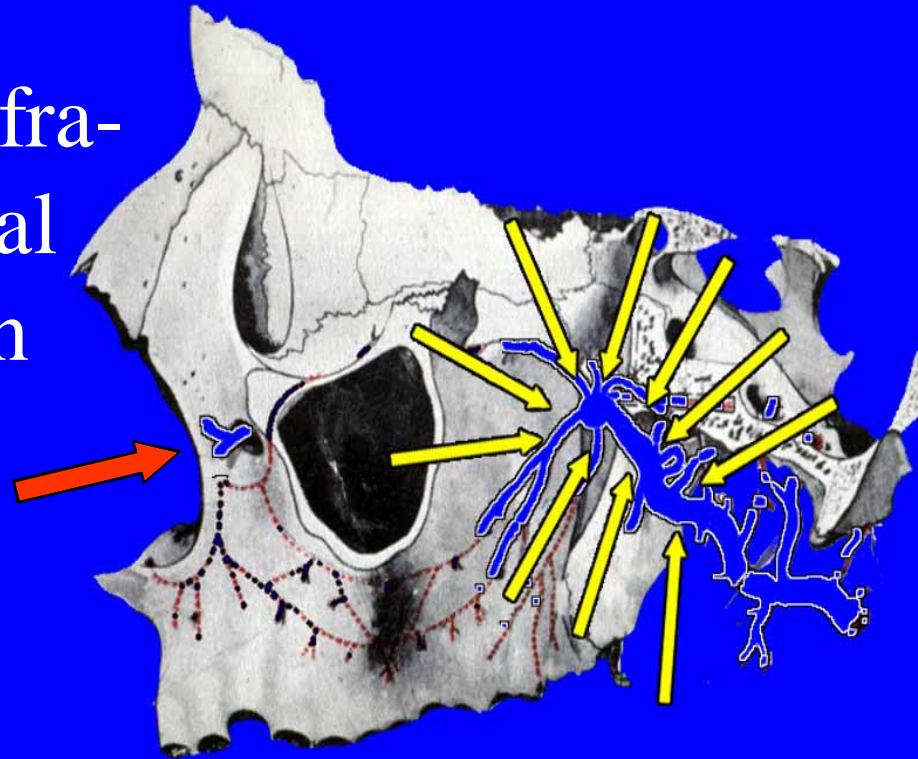

Medial Pterygoid Muscle



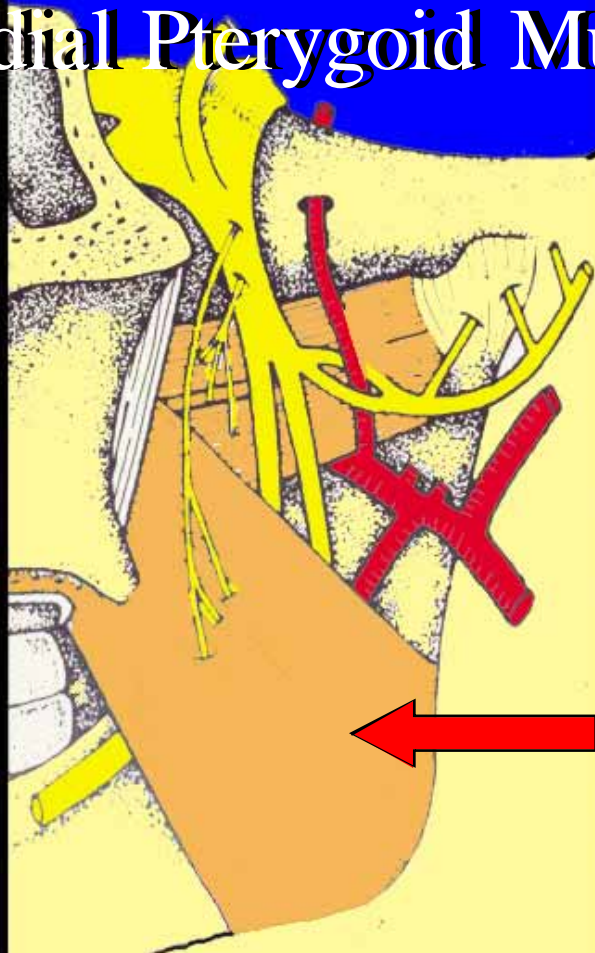

Maxillary Artery



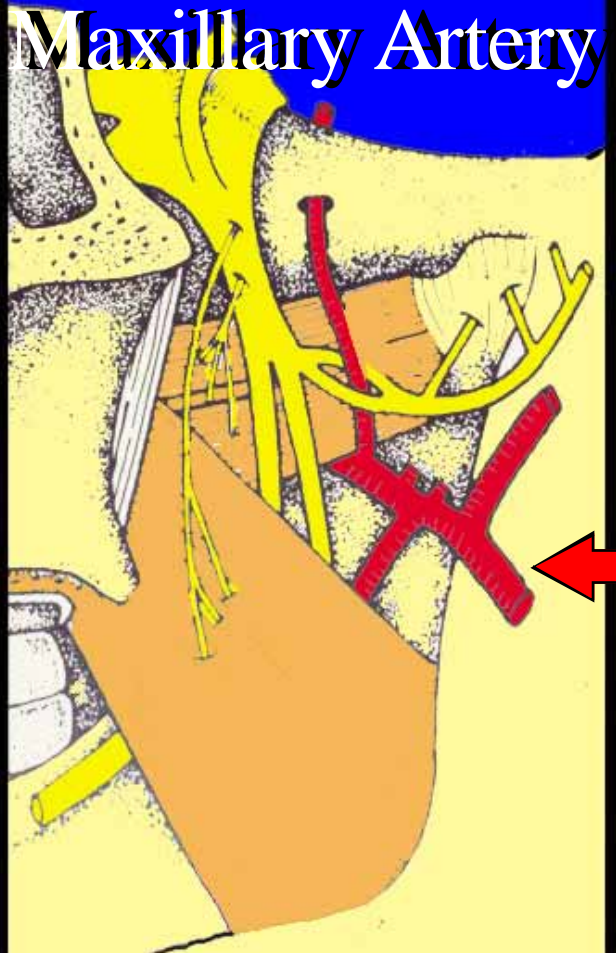

Deep Auricular Artery



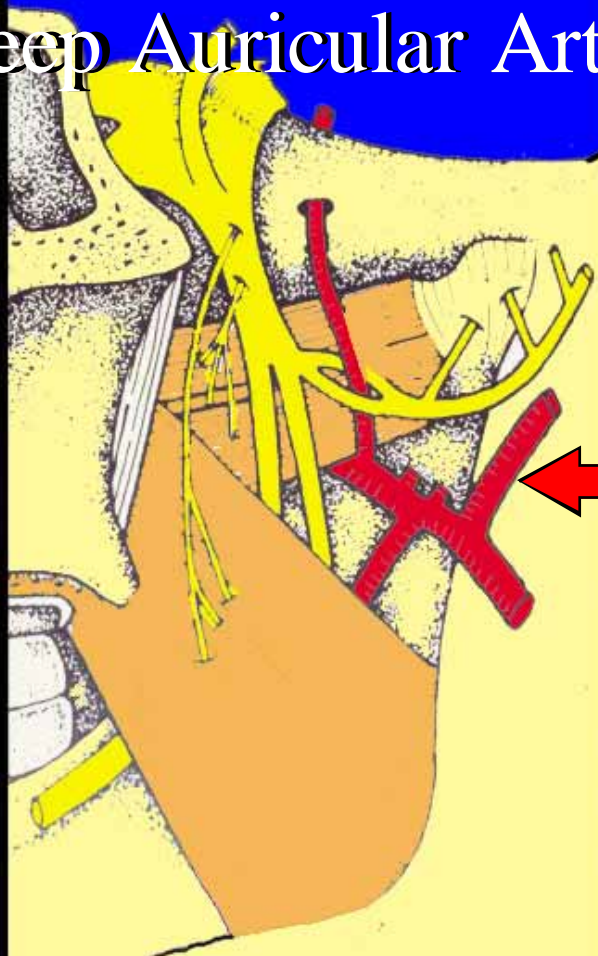

Anterior Tympanic Artery



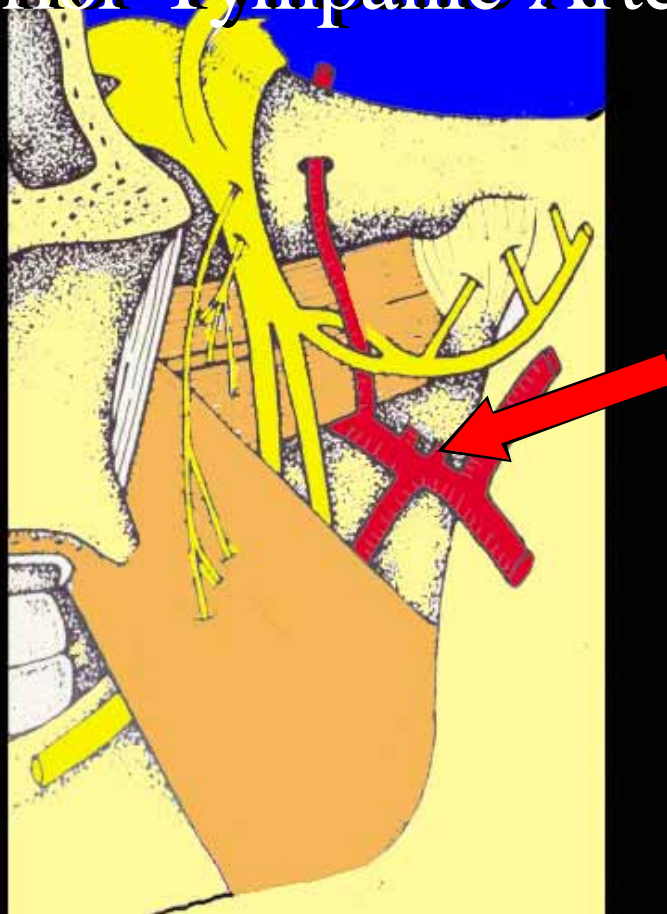

Inferior Dental Artery



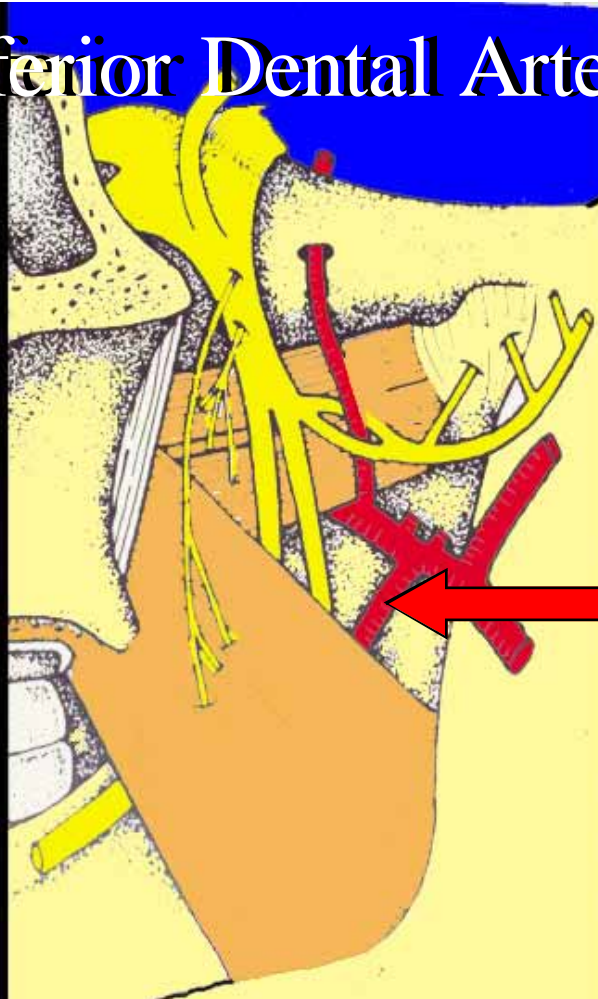

Accessory Meningeal Artery



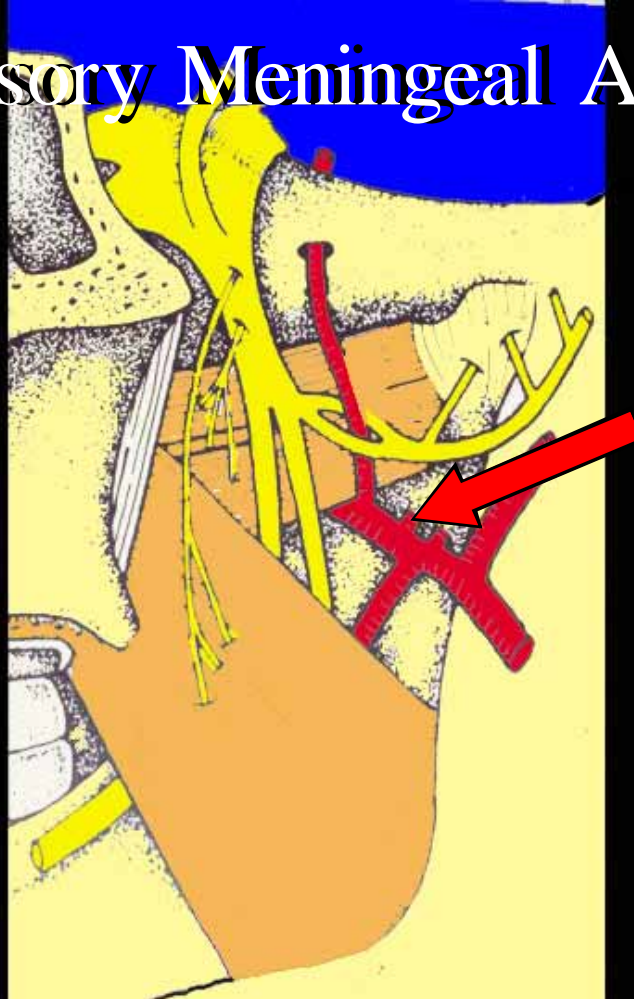

Middle Meningeal Artery



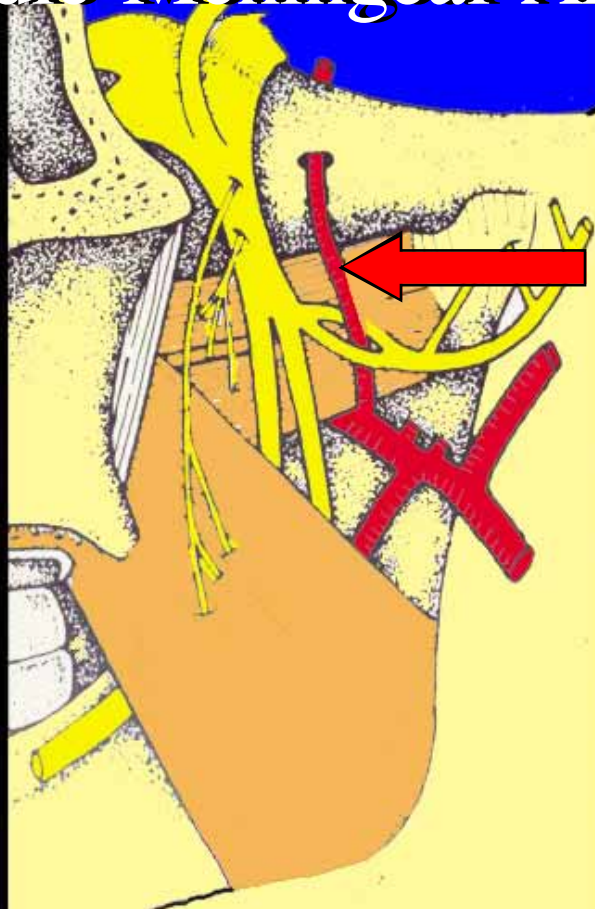

**Medial Aspect
of the Ramus**



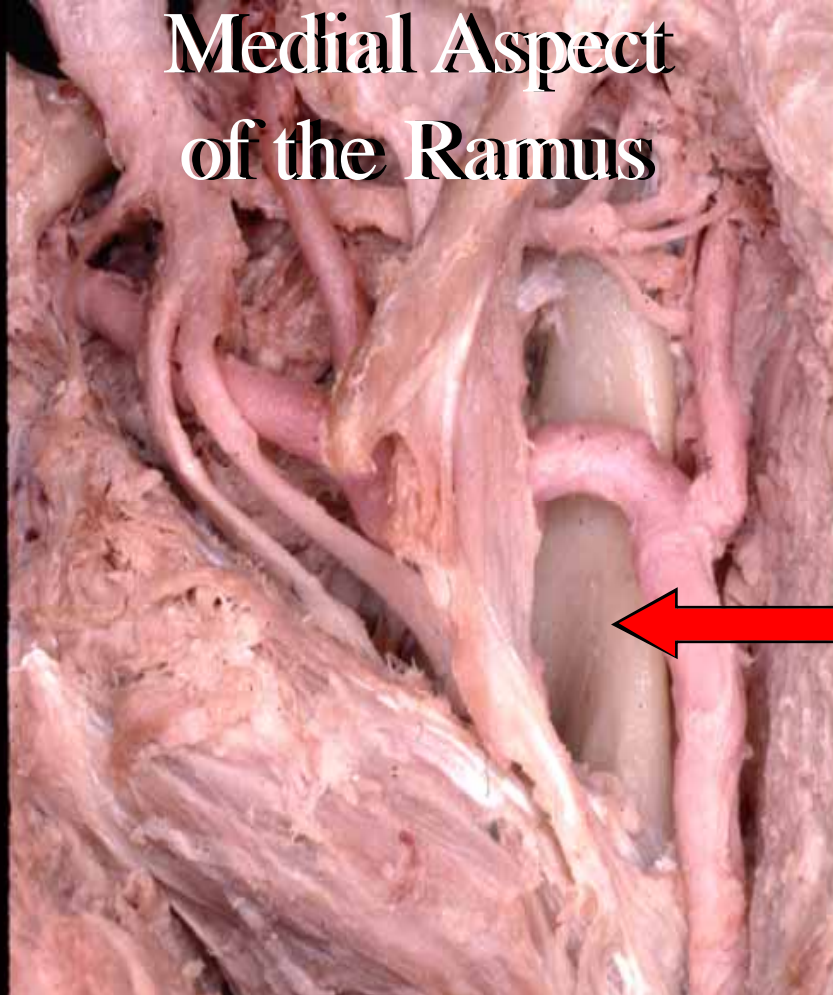

Neck of the Condyle



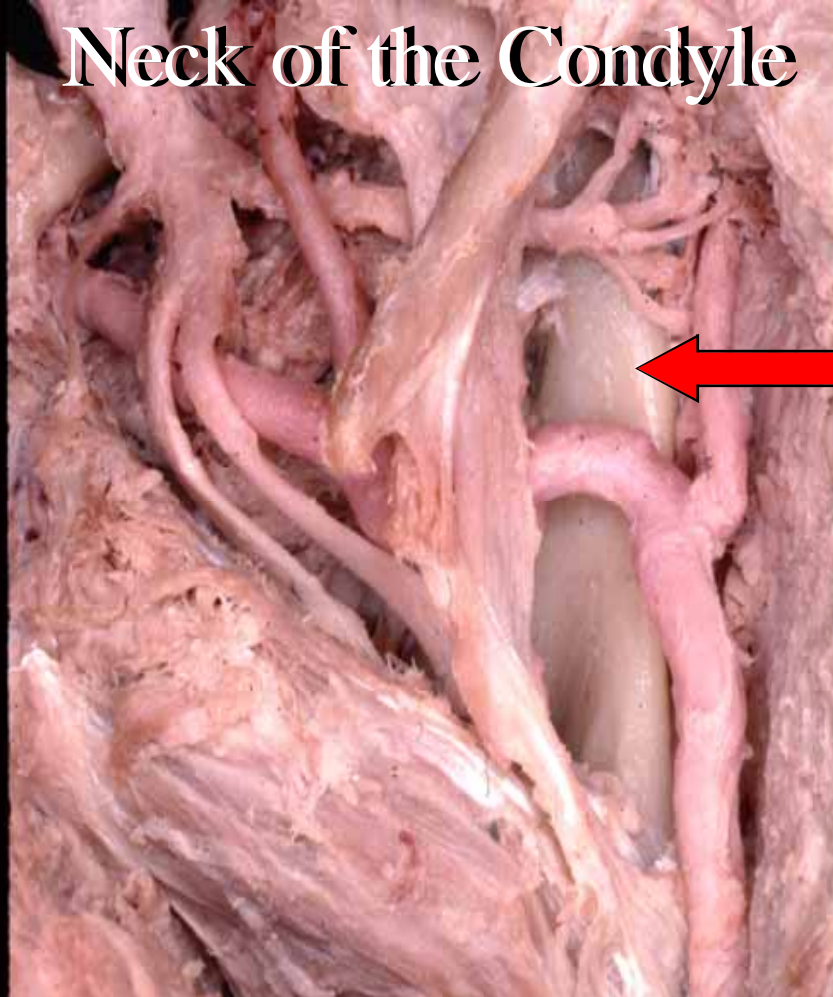

Head of the Condyle



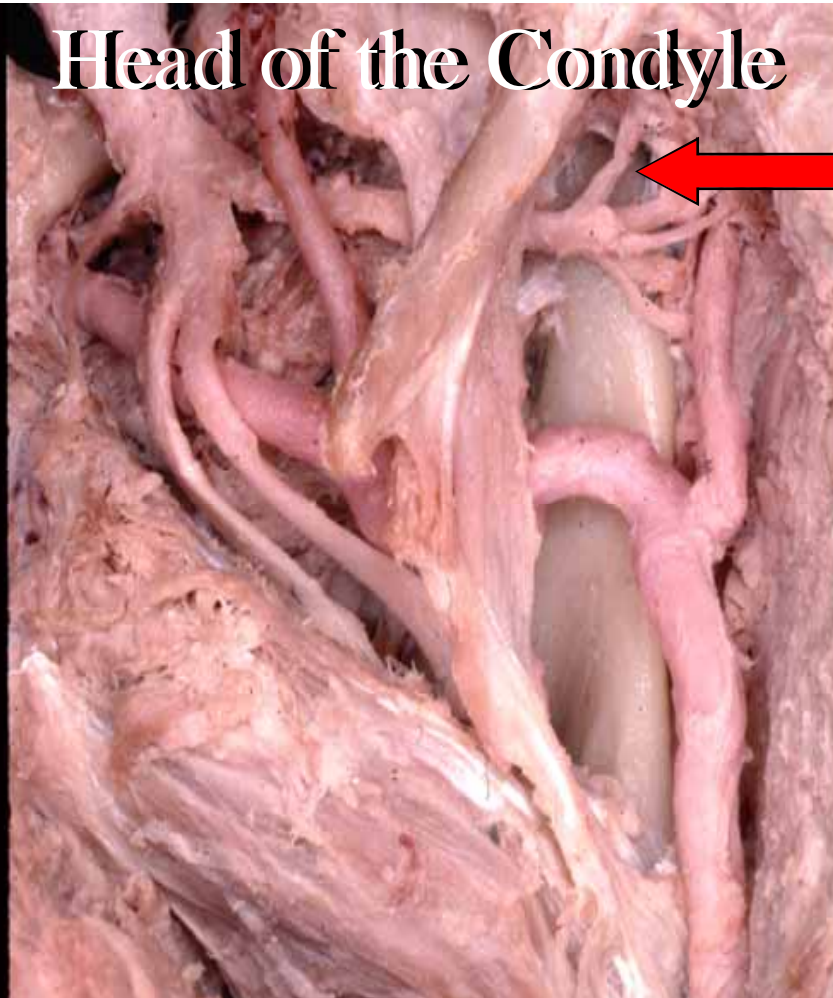

Medial Pterygoid Muscle



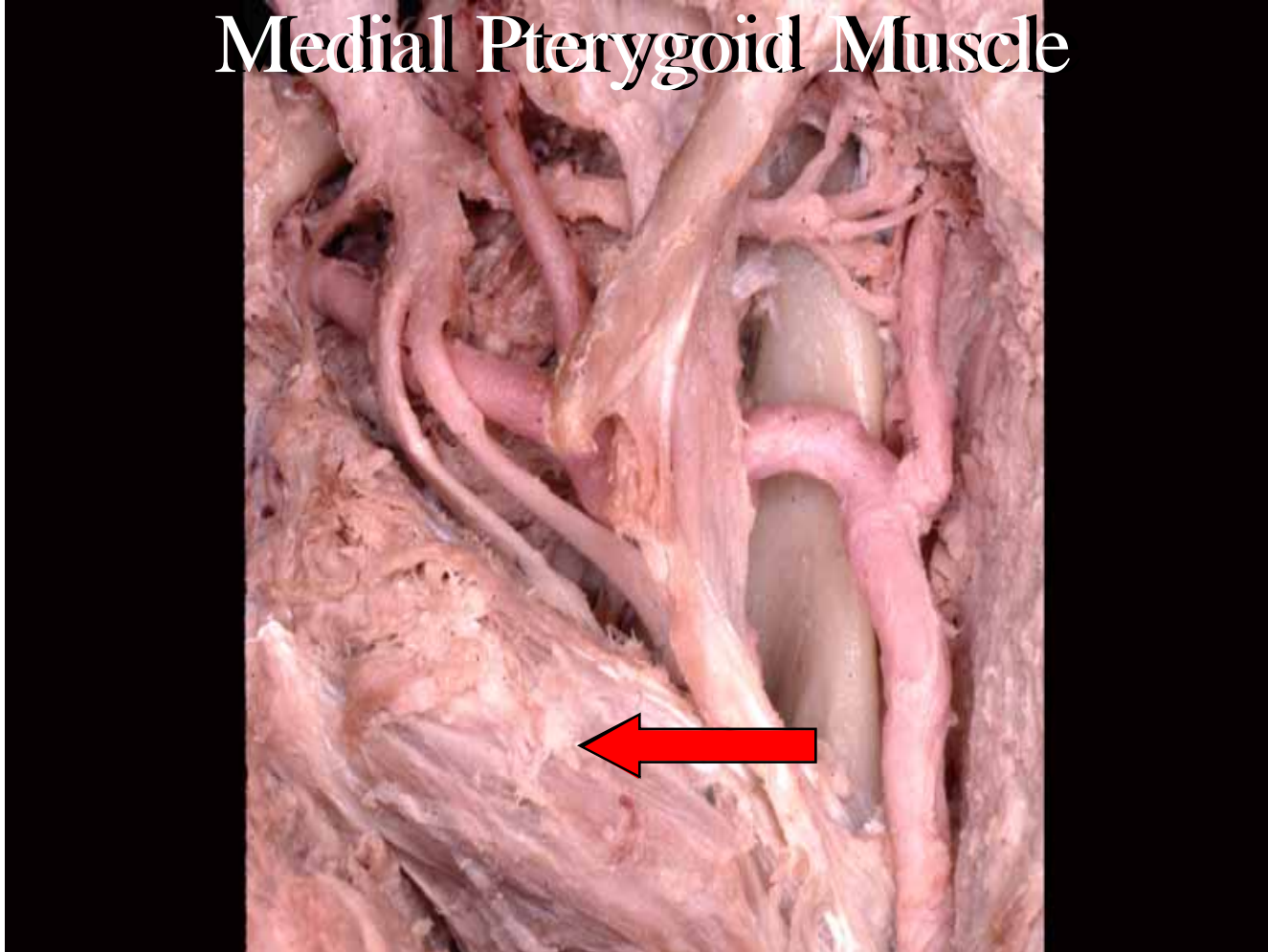

Styloid Process



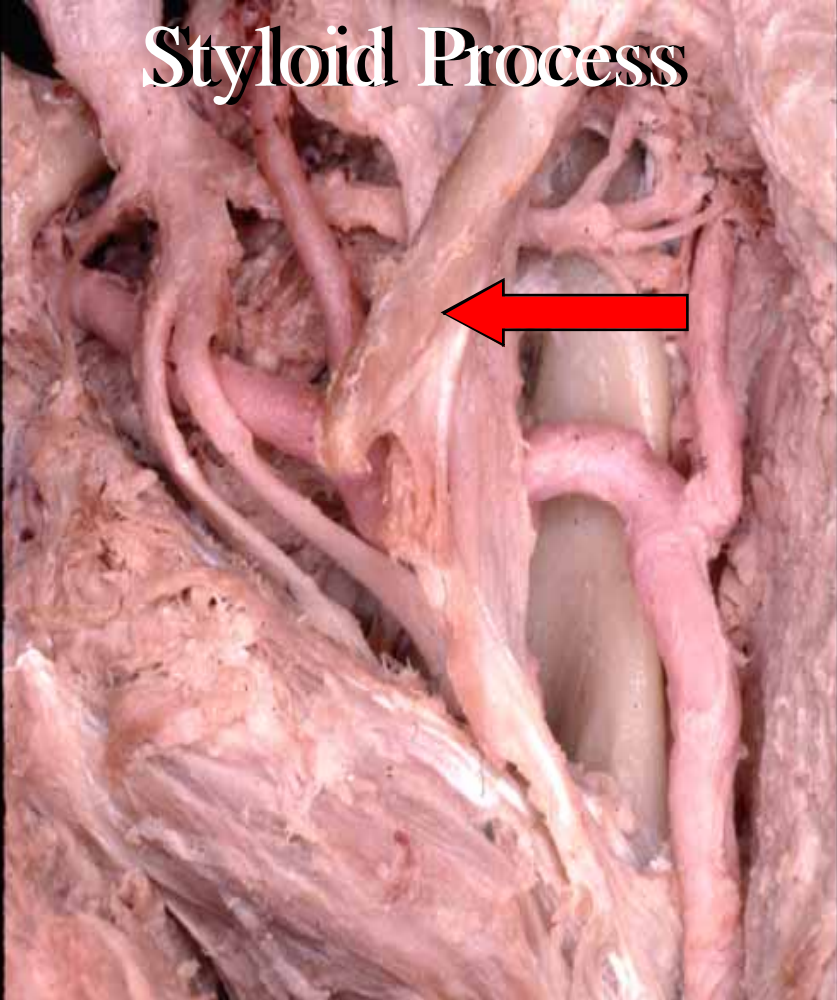

Stylomandibular Ligament



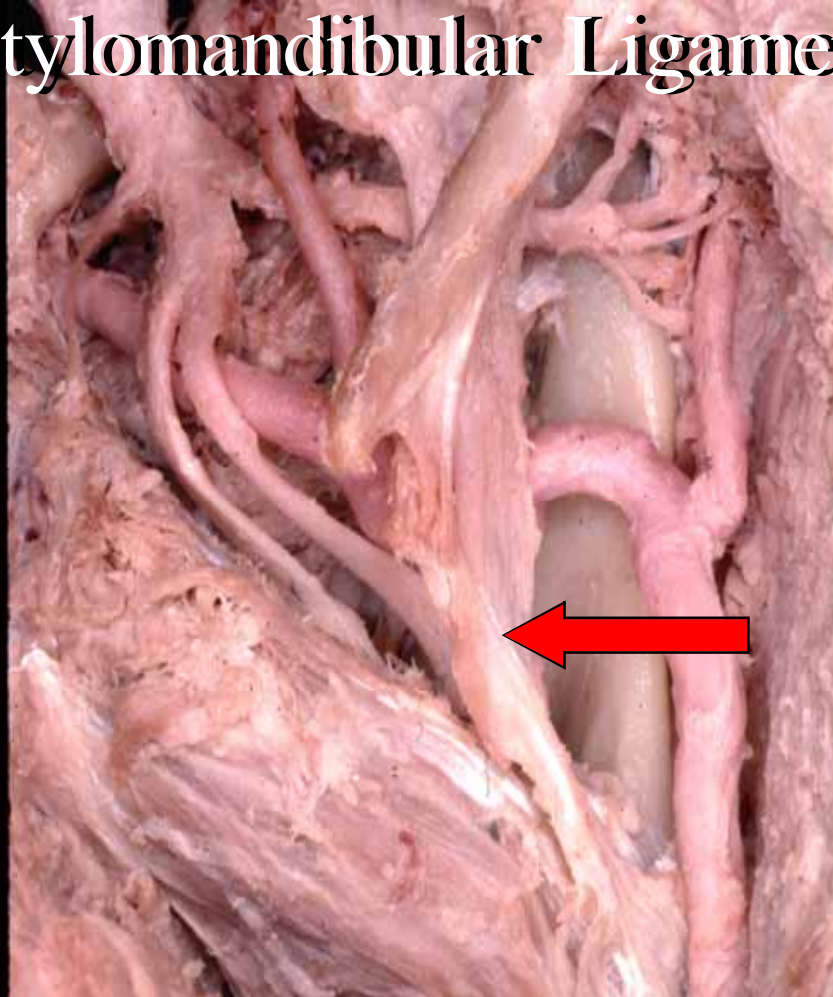

External Carotid Artery



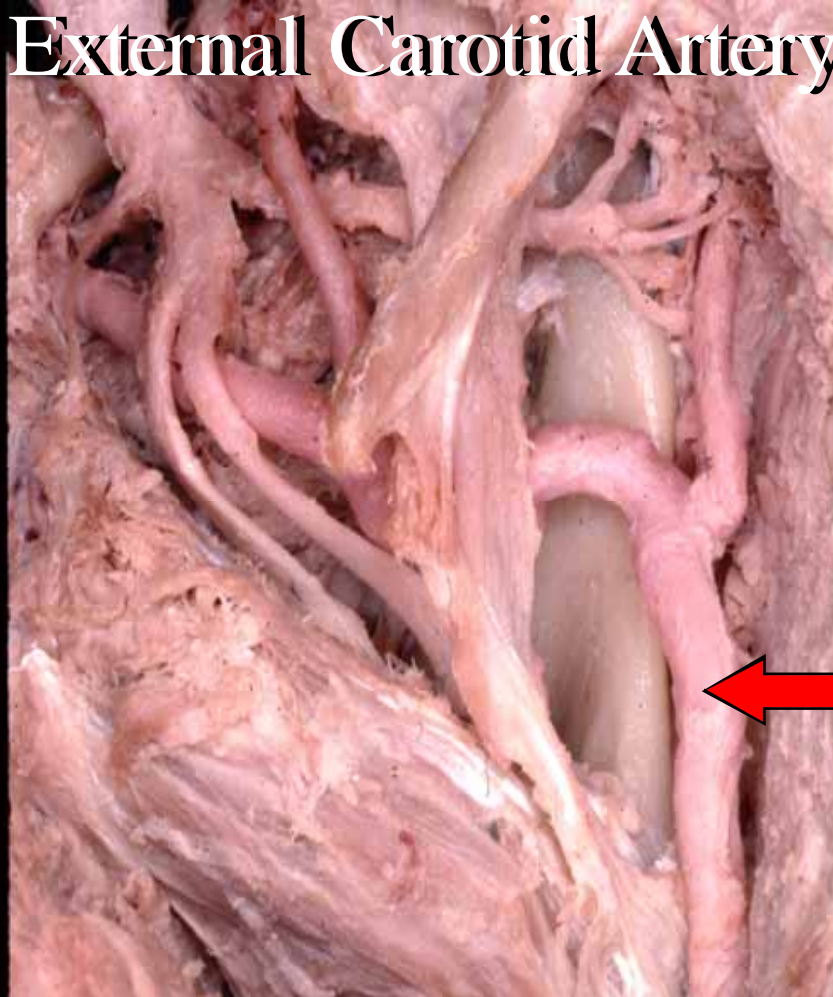

Superficial Temporal Artery



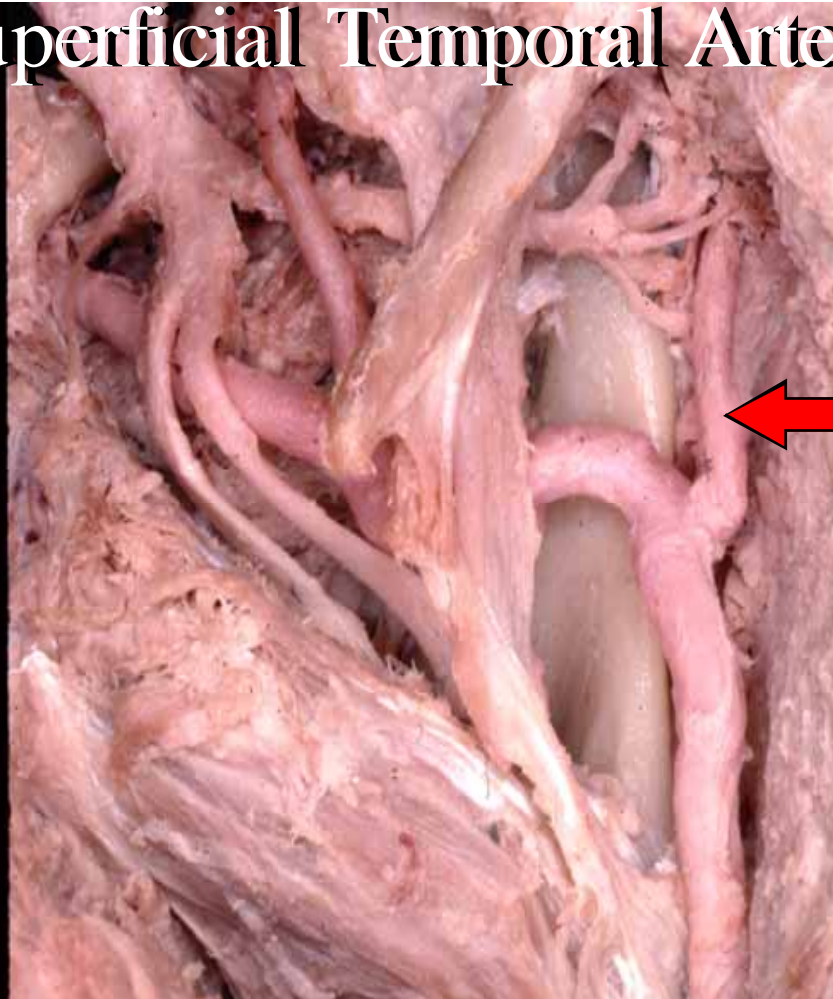

Maxillary Artery



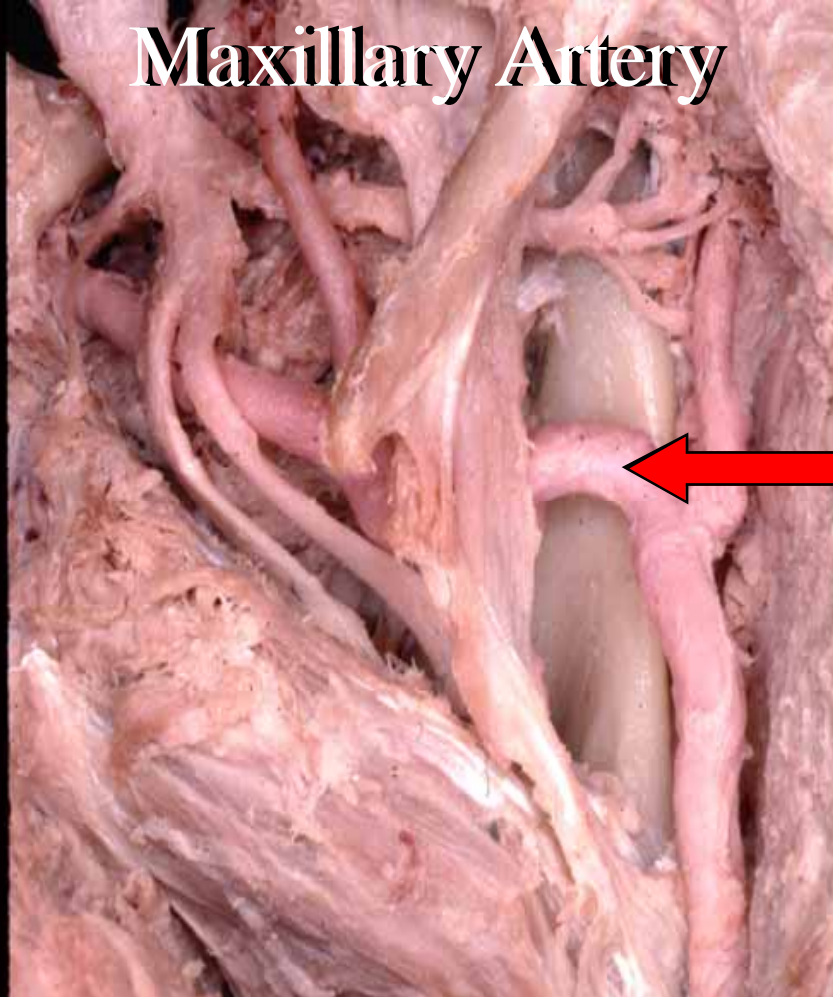

Inferior Dental Artery



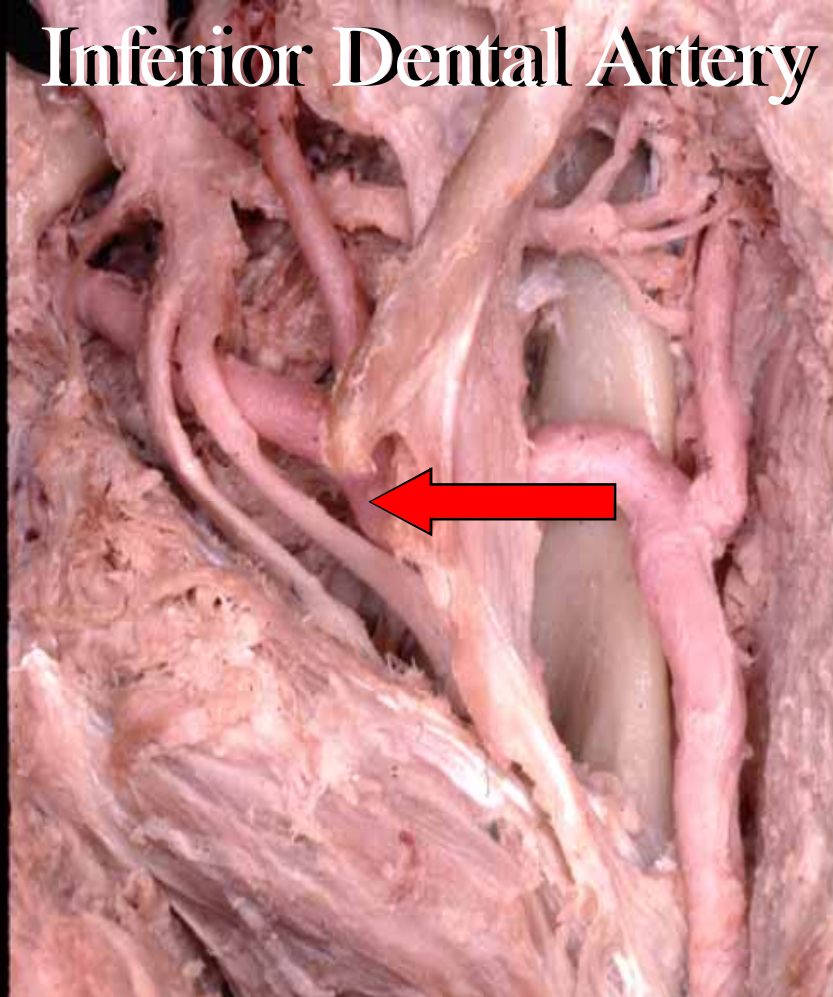

Middle Meningeal Artery



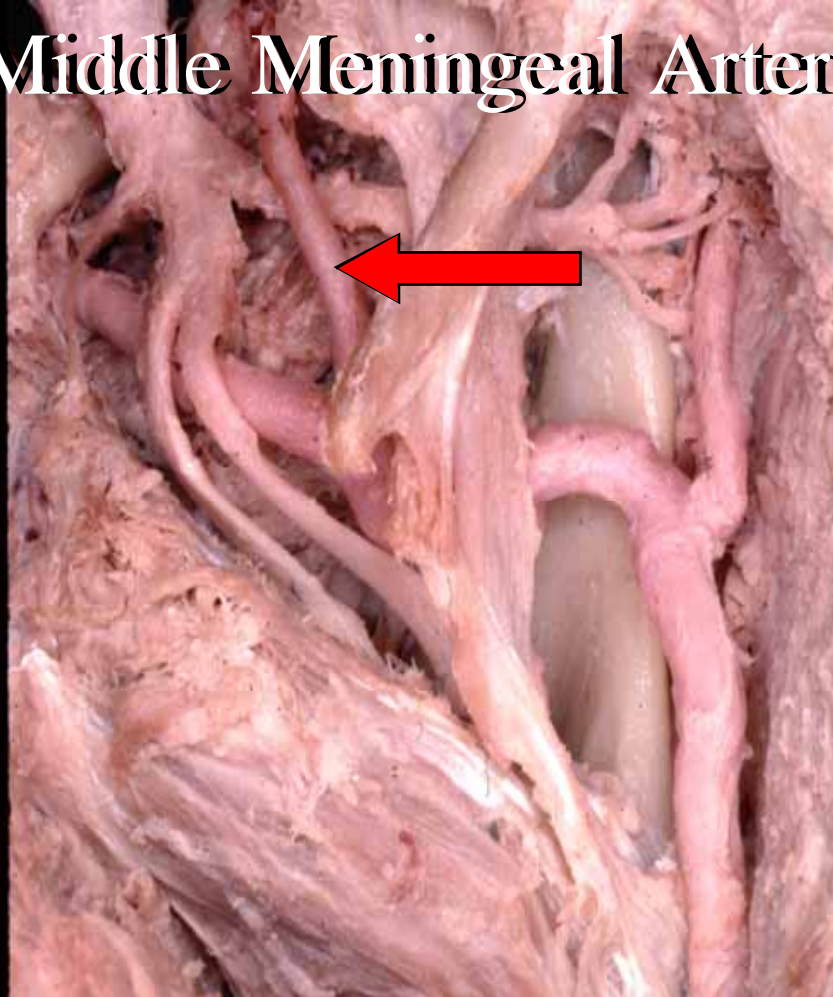

Maxillary Artery (2nd Part)



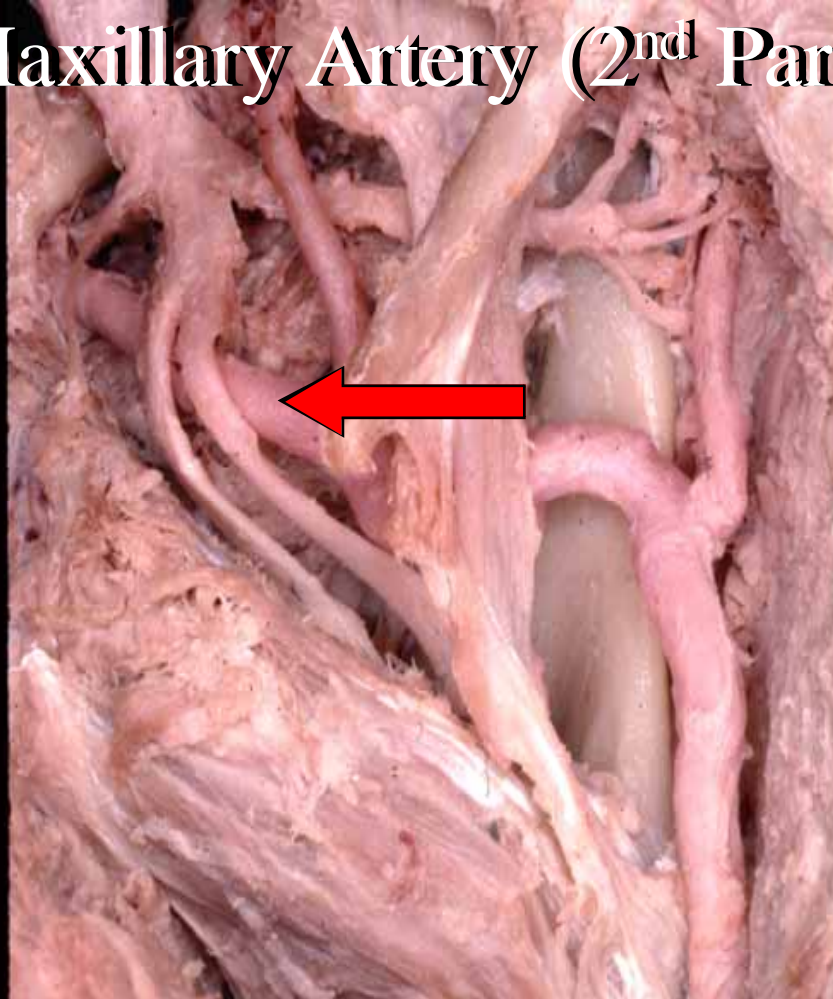

Maxillary Artery



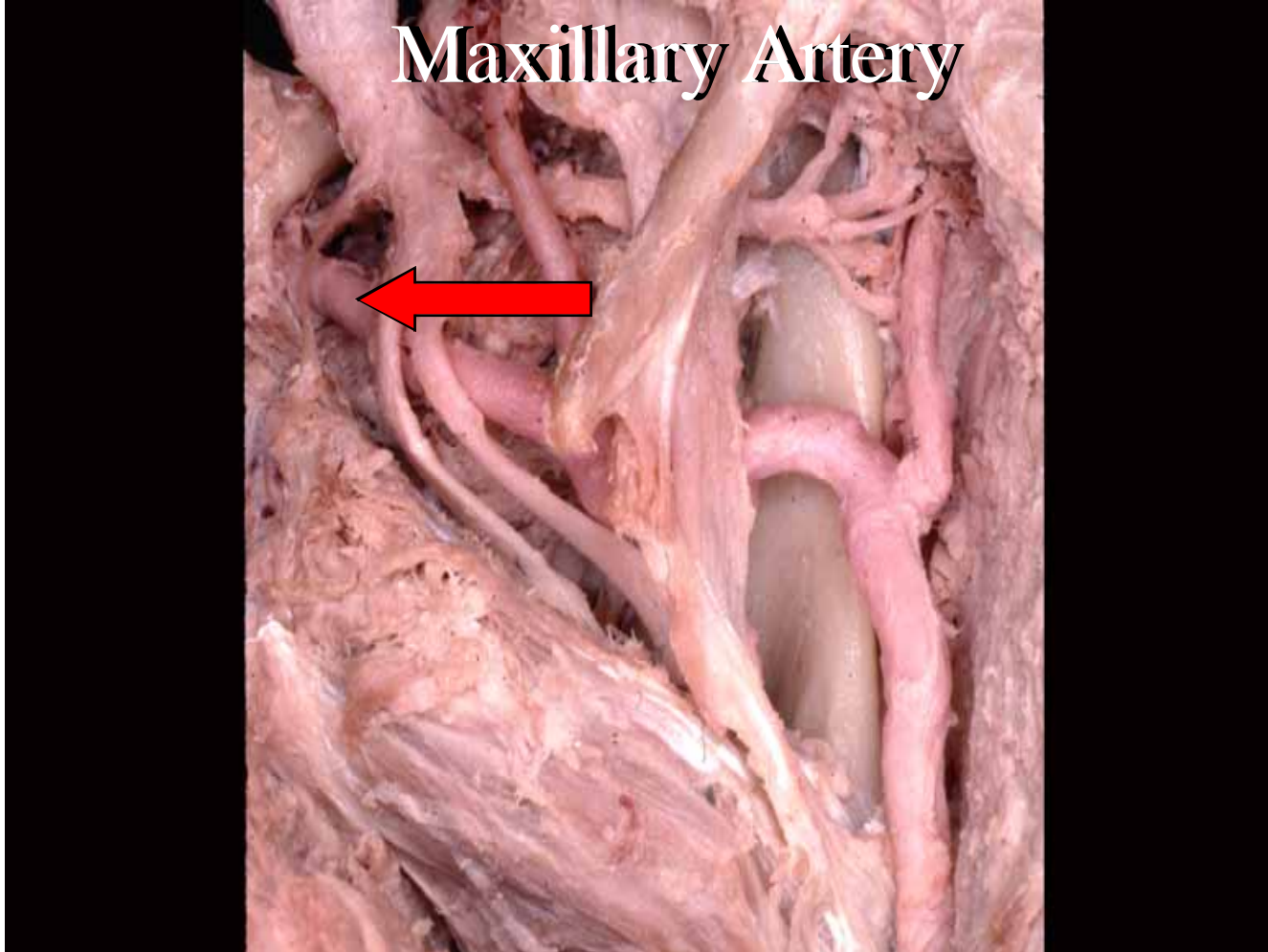

Lingula



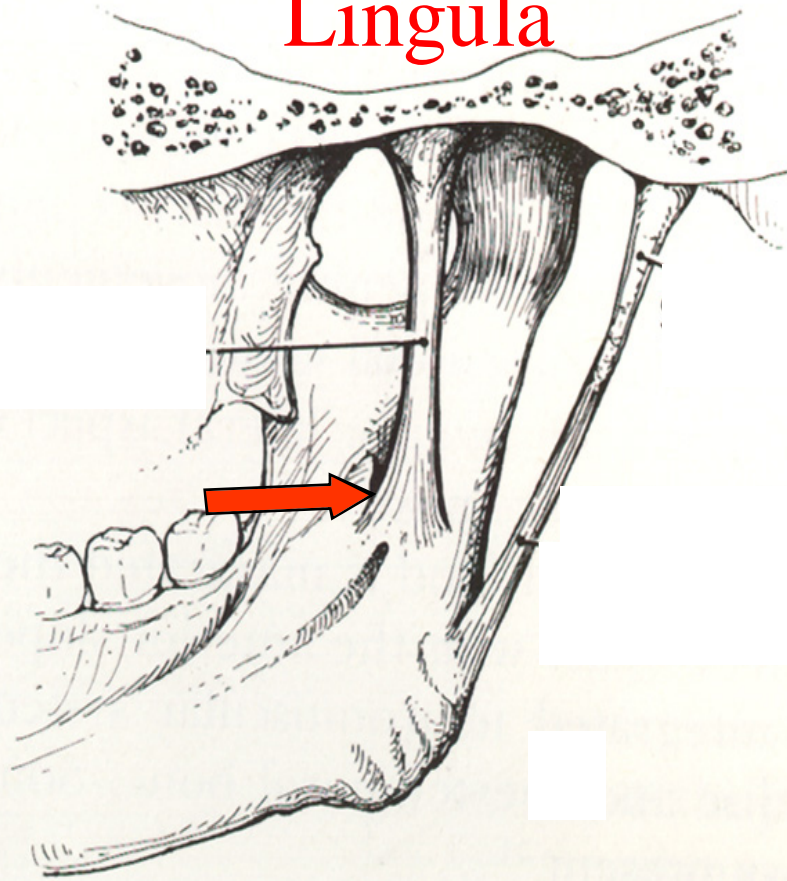

Sphenomandibular Ligament



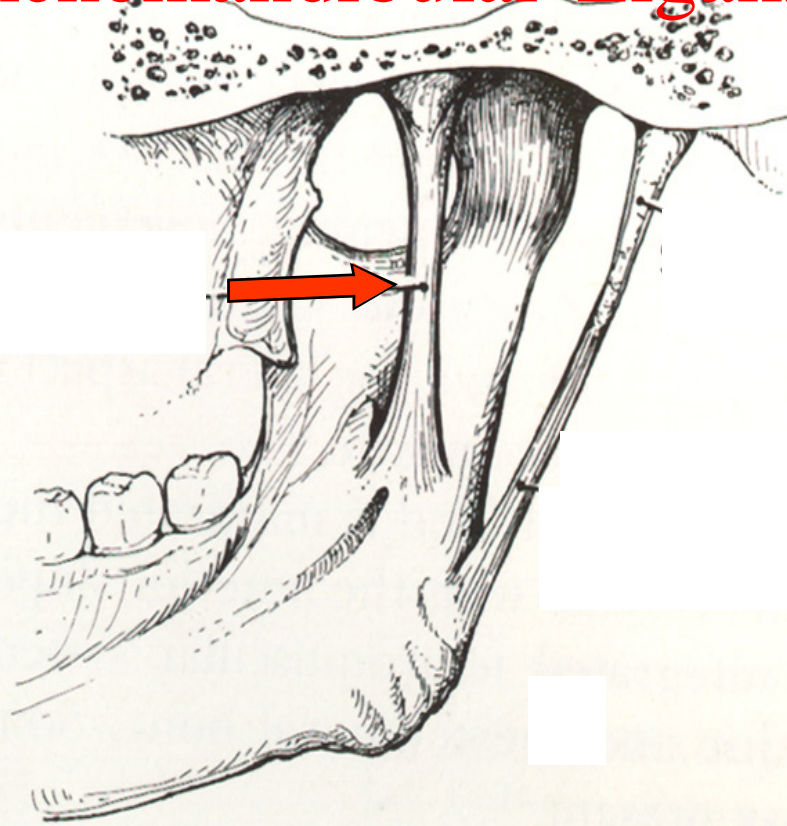

Medial Pterygoid
Muscle removed



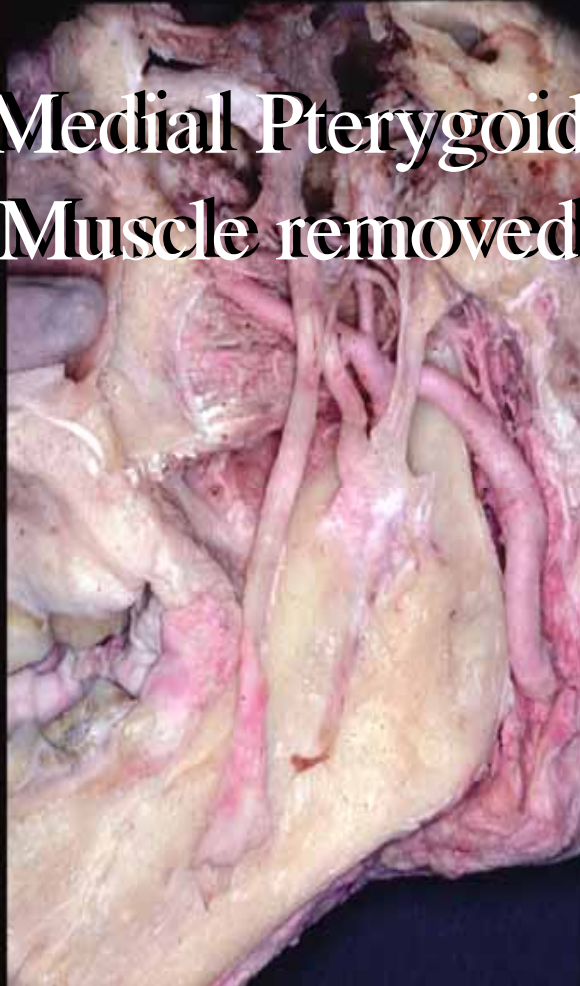

Lingula



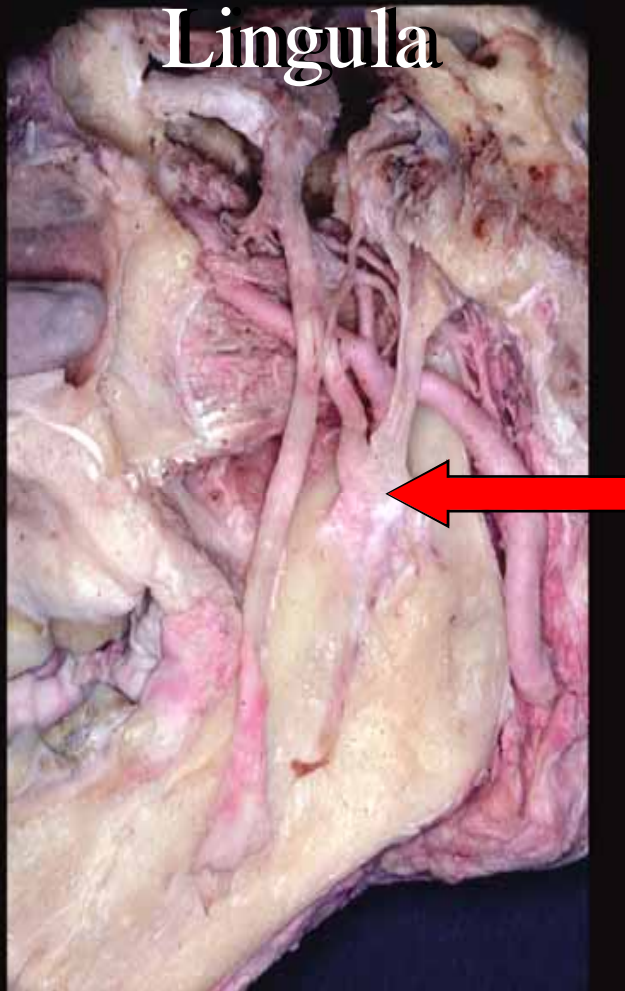

Sphenomandibular Ligament



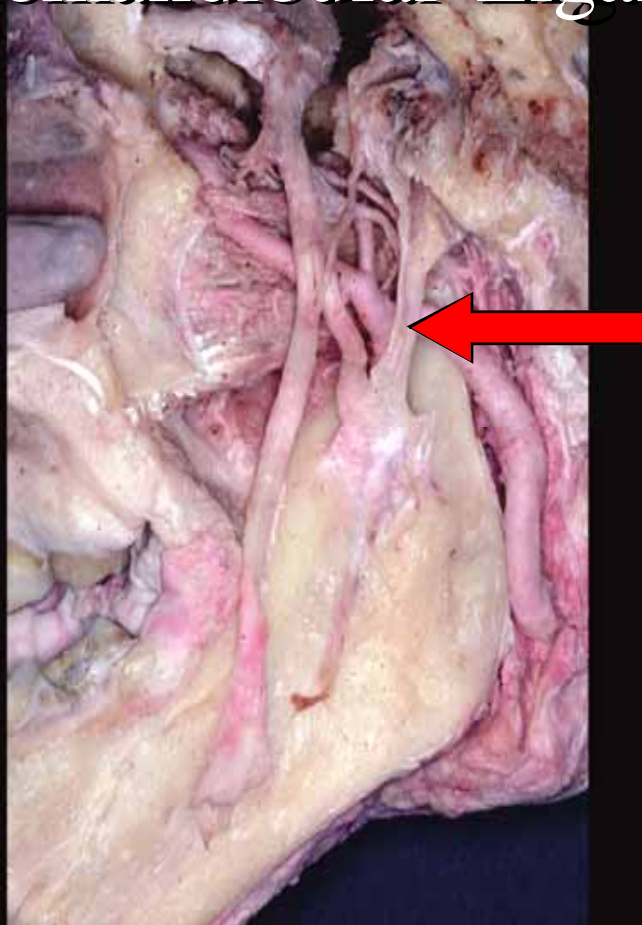

Trigeminal Nerve



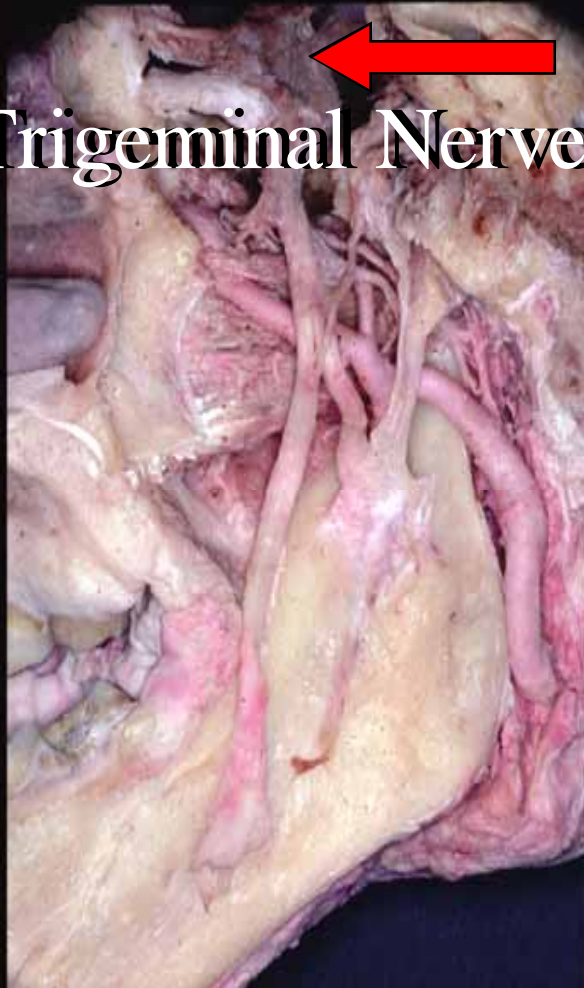

Maxillary Nerve



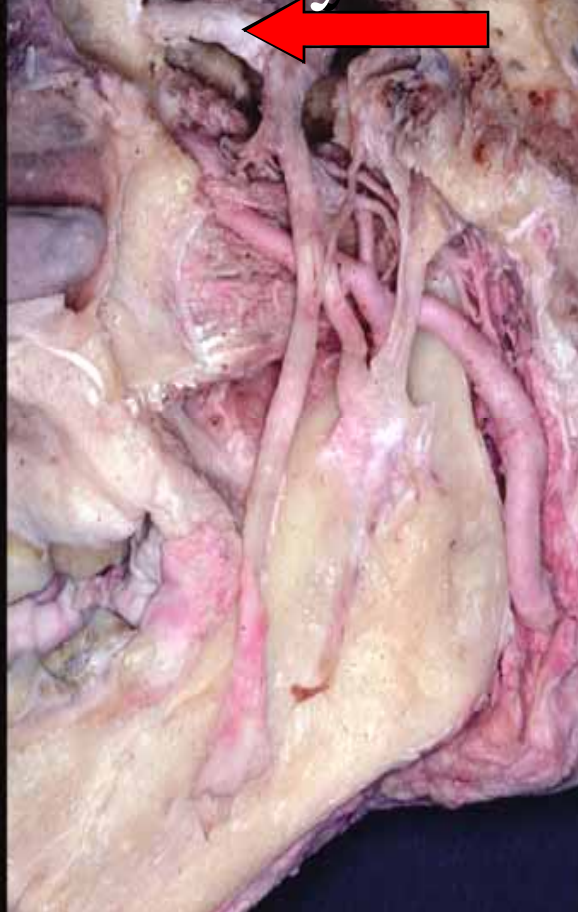

Mandibular Nerve



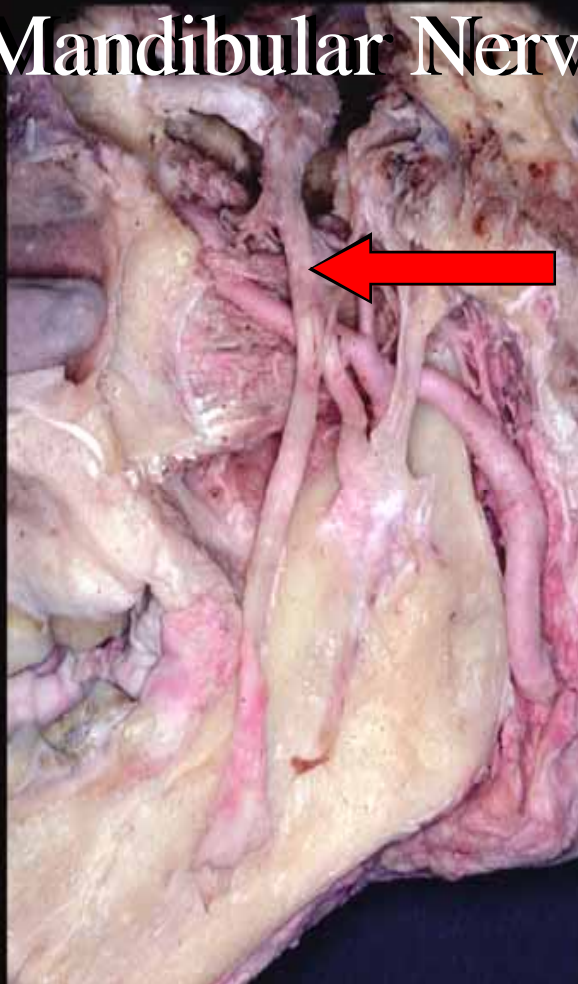

Inferior Dental Nerve



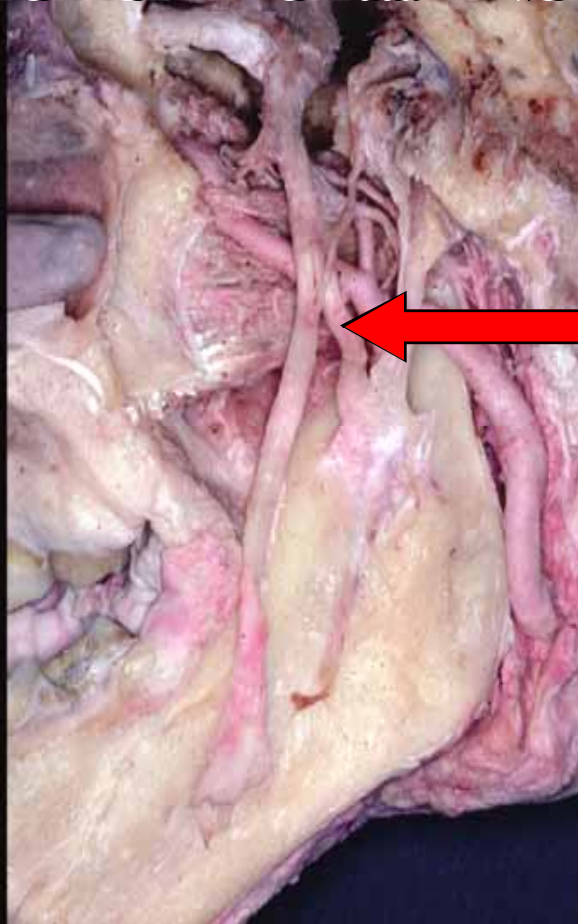

Lingual Nerve



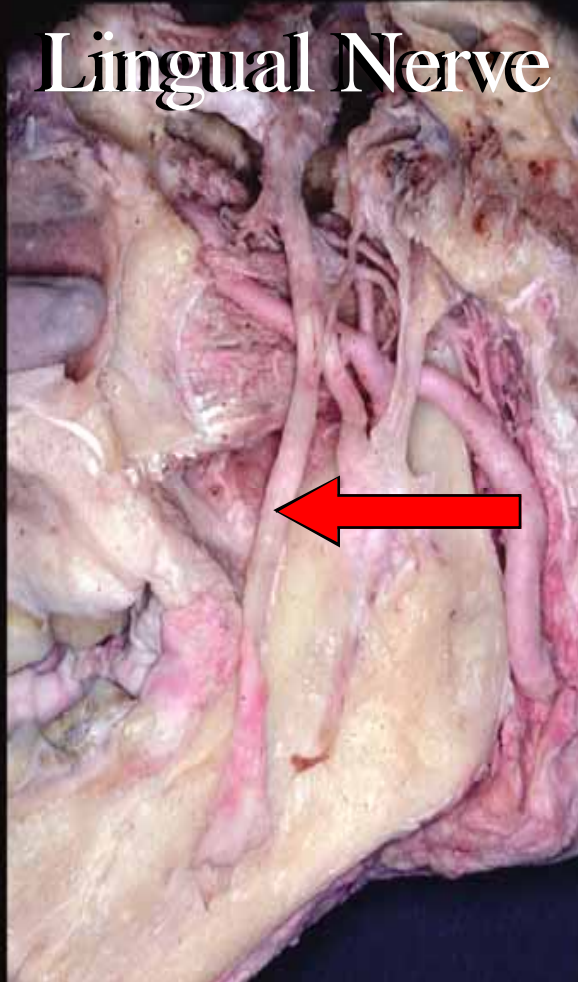

External Carotid Artery



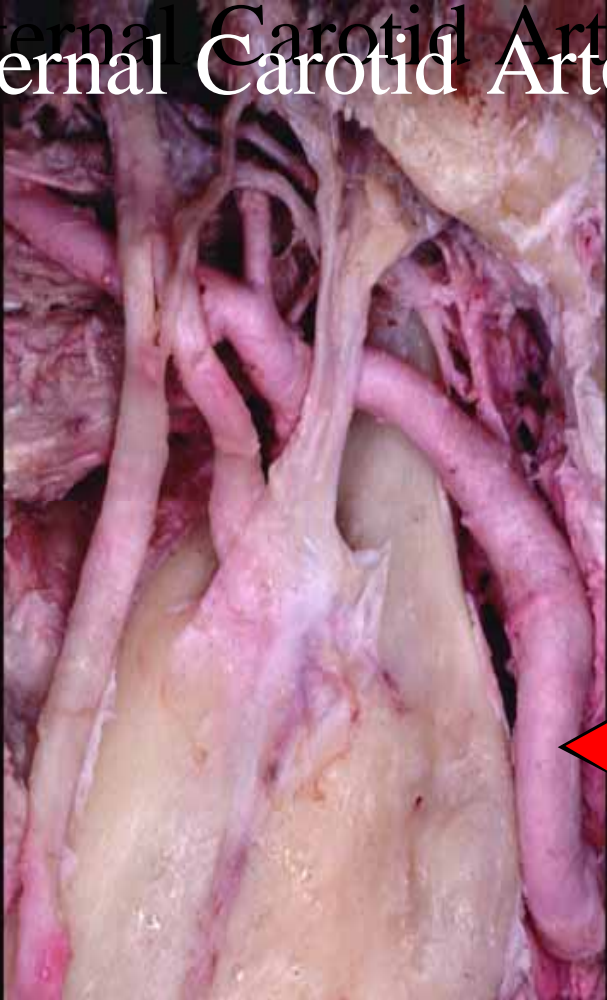

Deep Auricular Artery



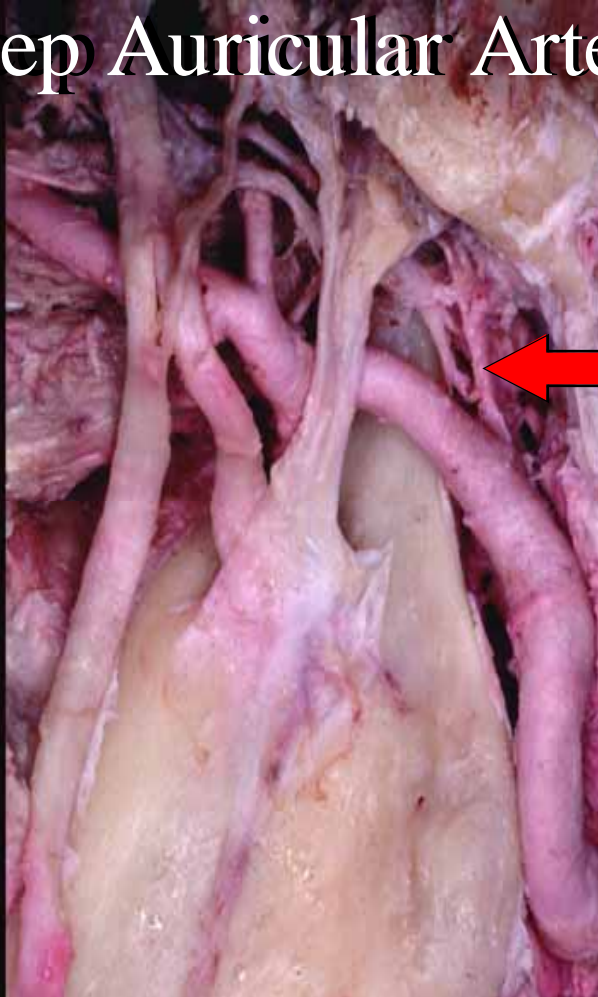

Maxillary Artery



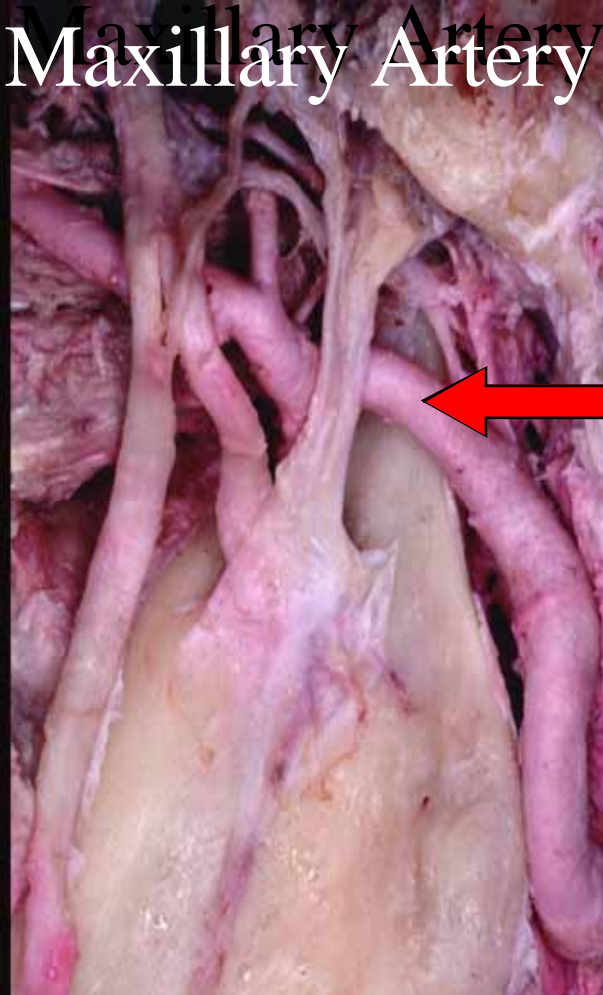

Maxillary Artery (1st Part)



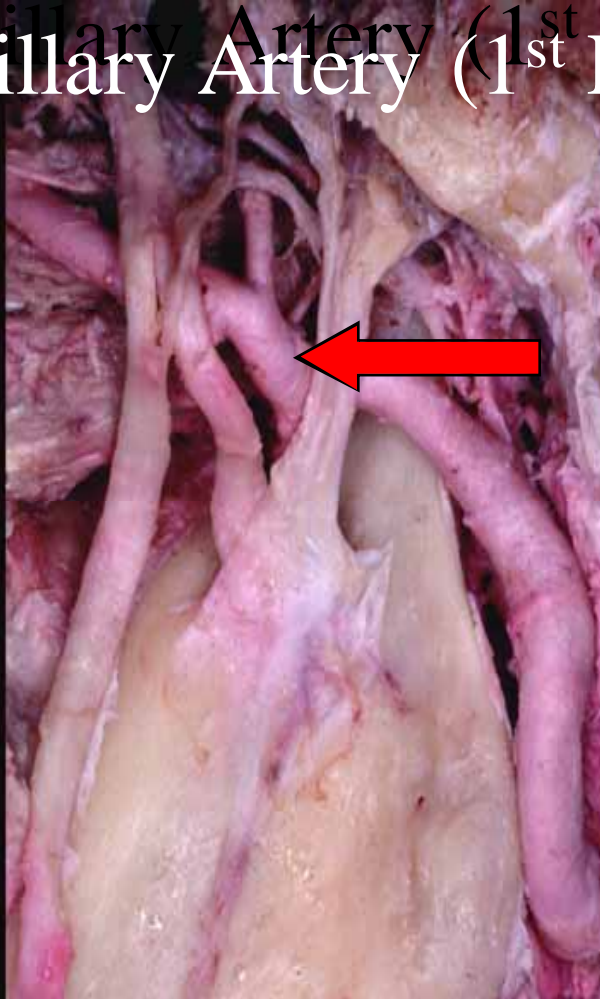

Inferior Dental Artery

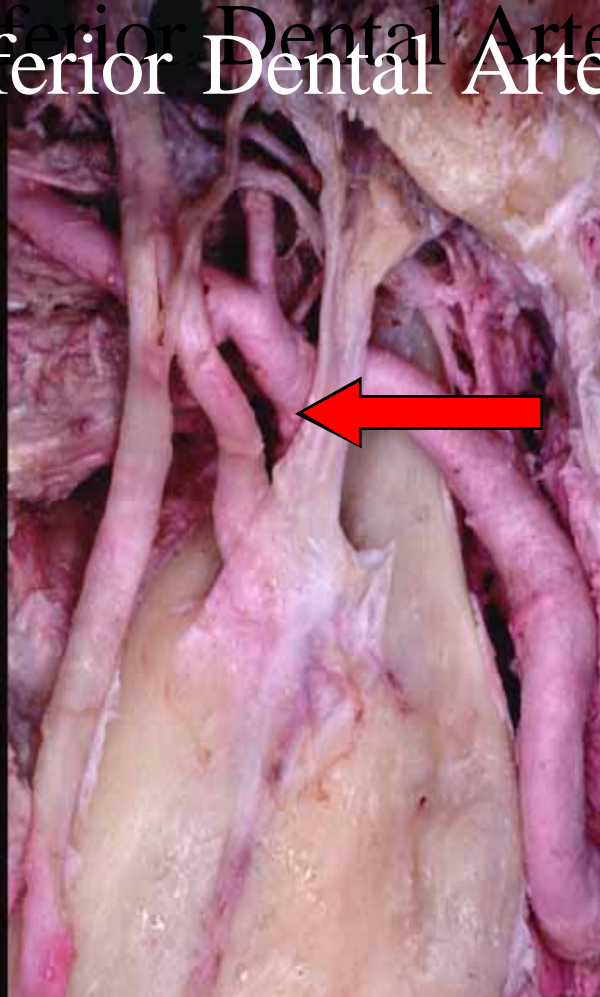

Middle Meningeal Artery



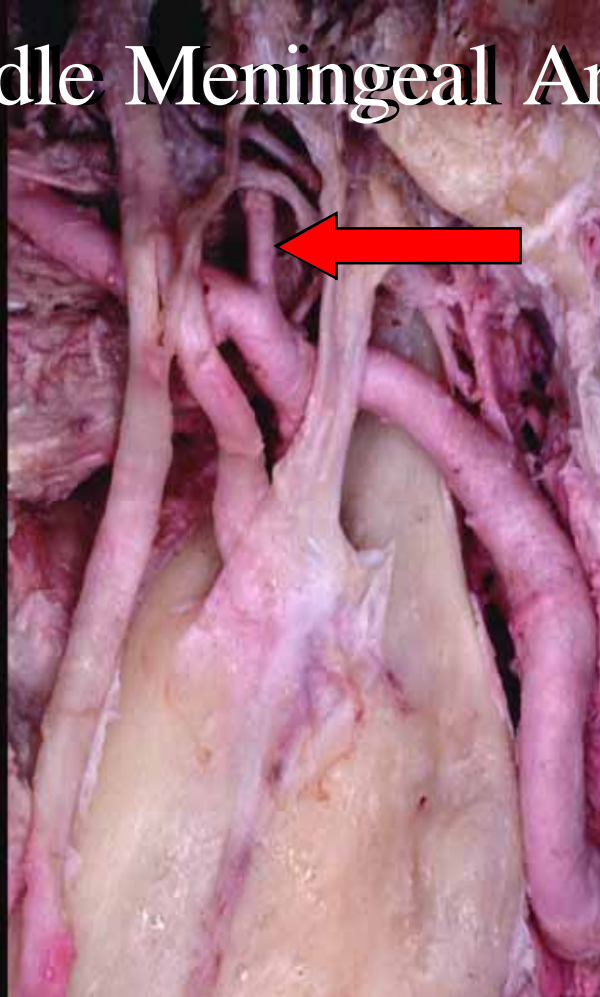

Maxillary Artery





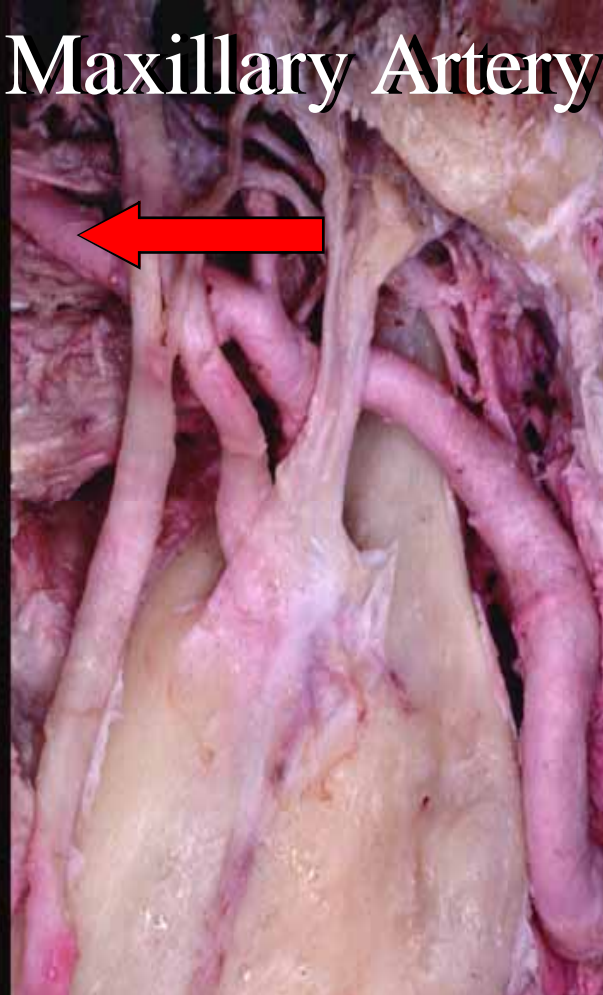

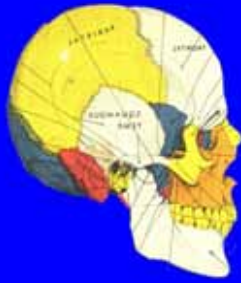

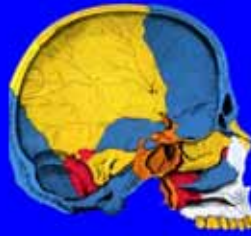

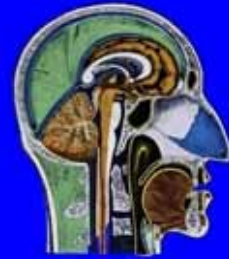

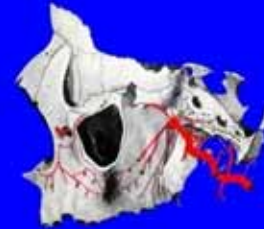

The End

