



Nerve Repositioning

Menu



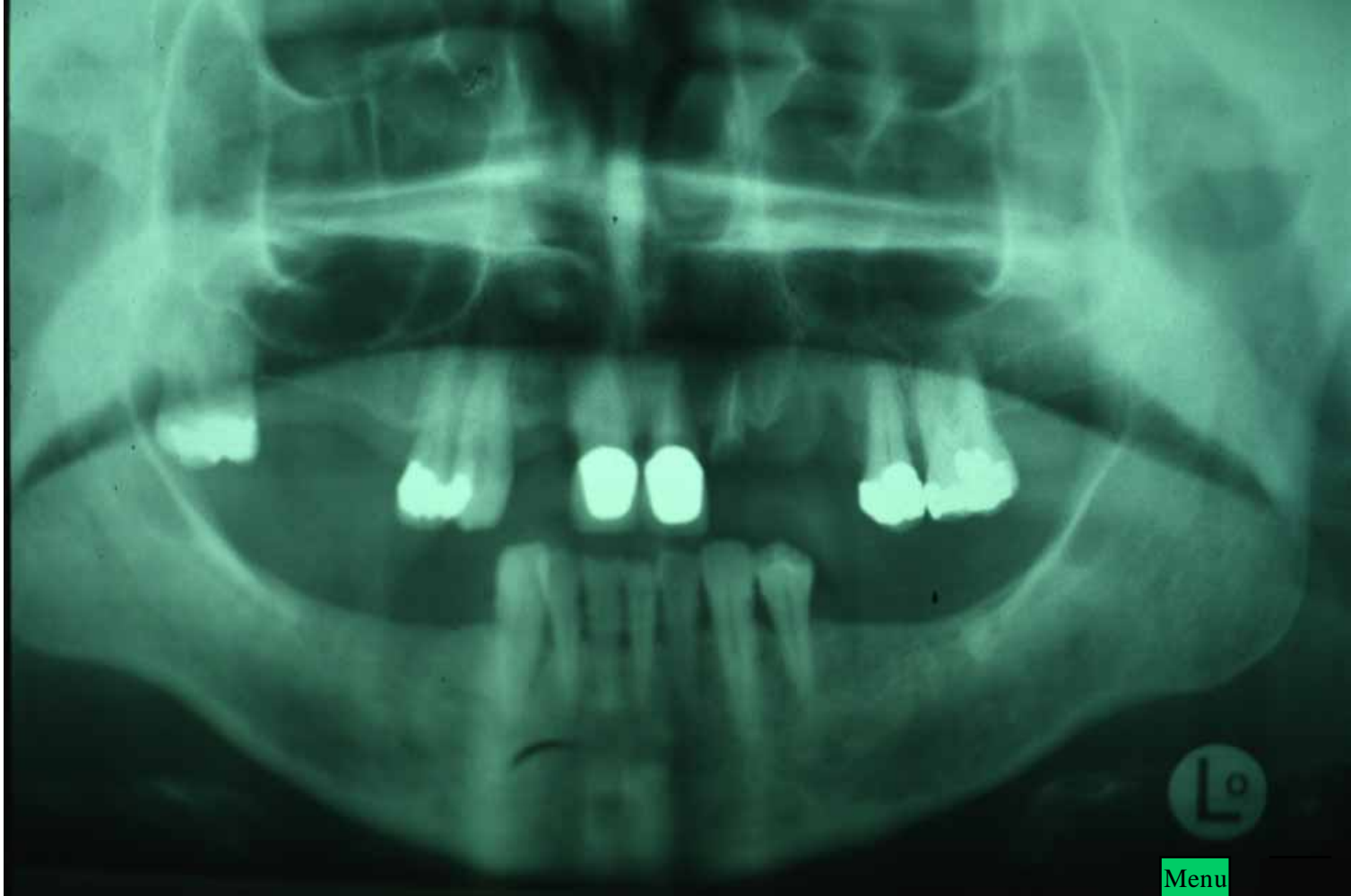

L

Menu



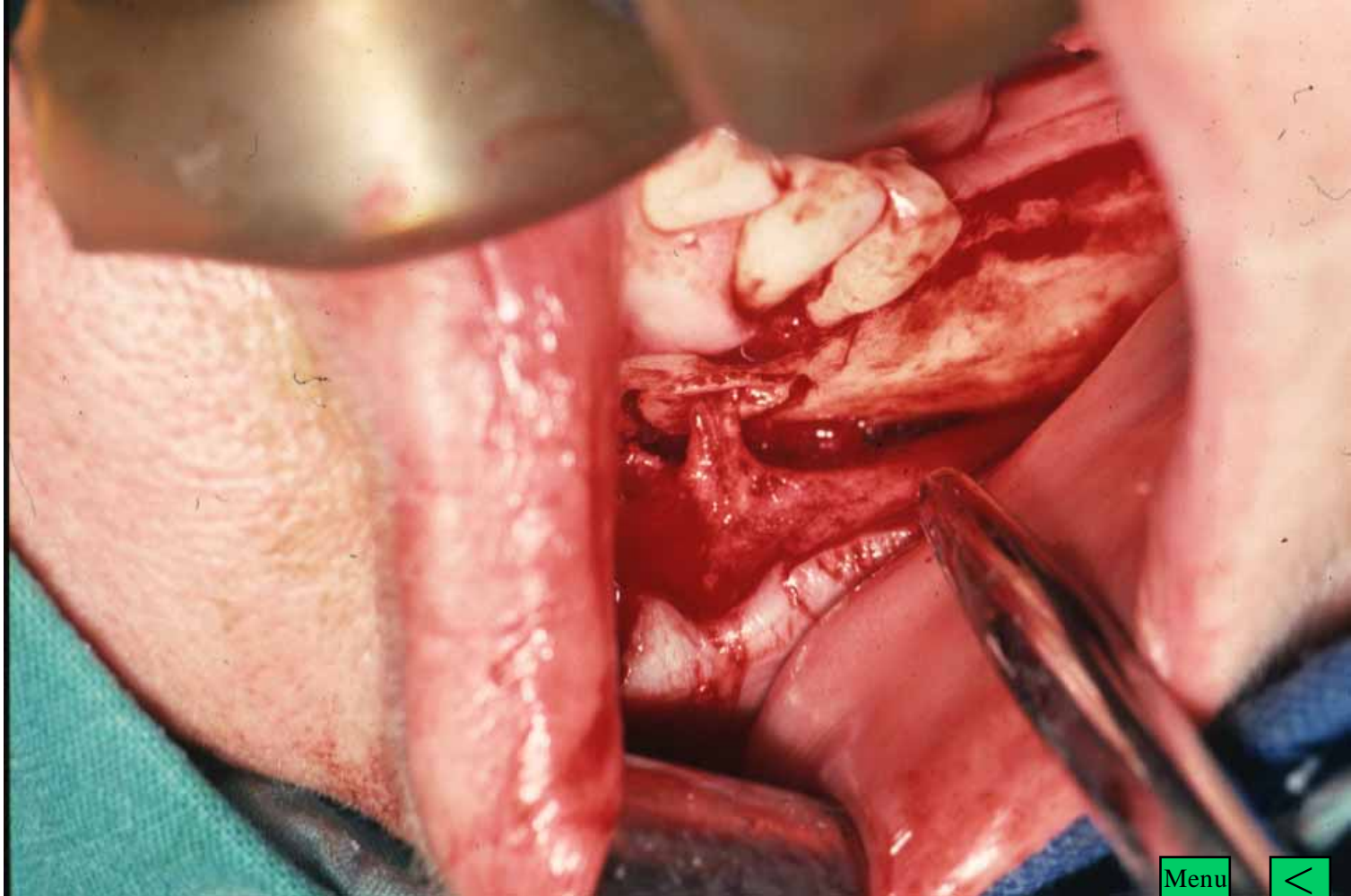

Menu





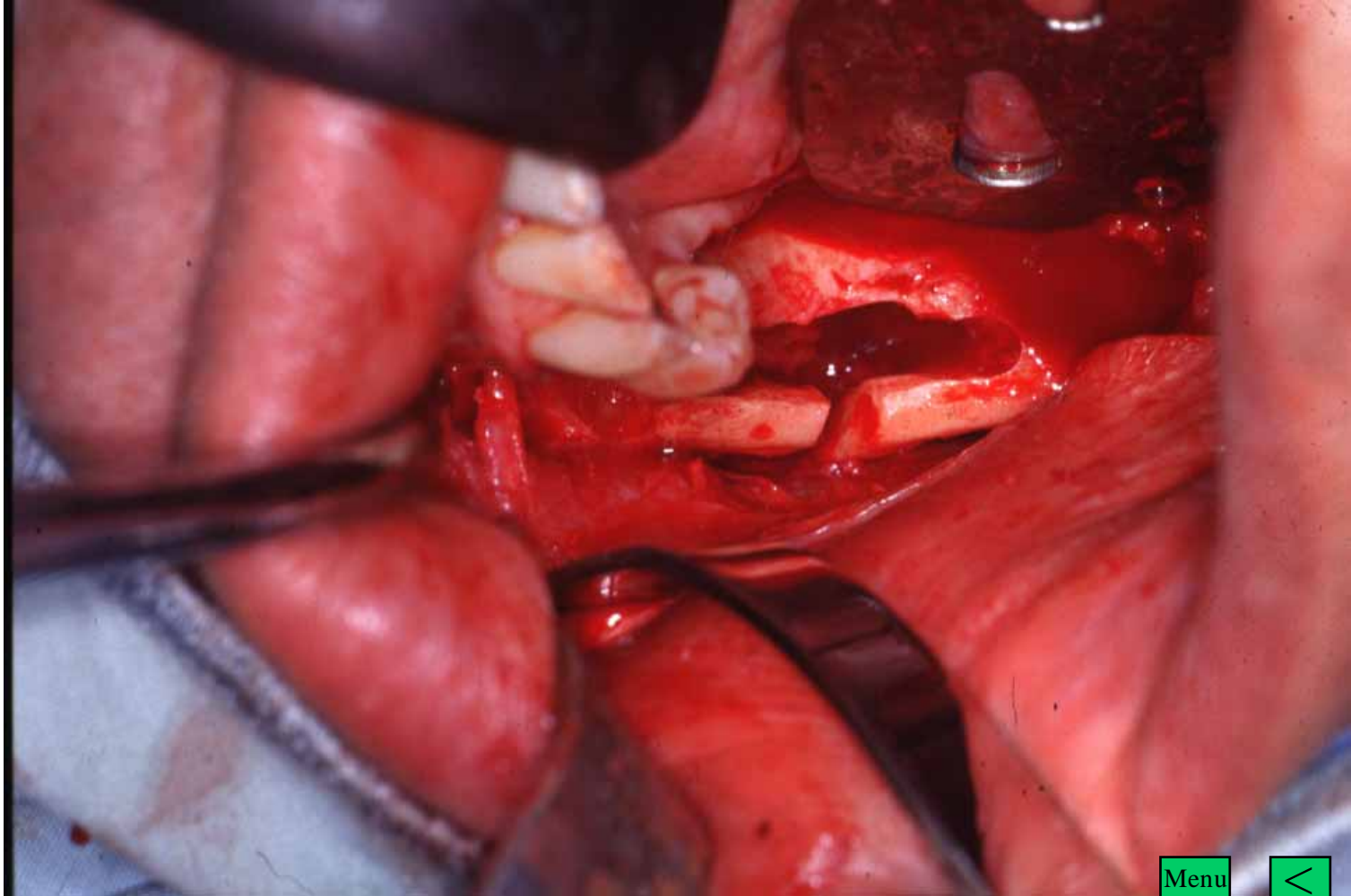

Menu

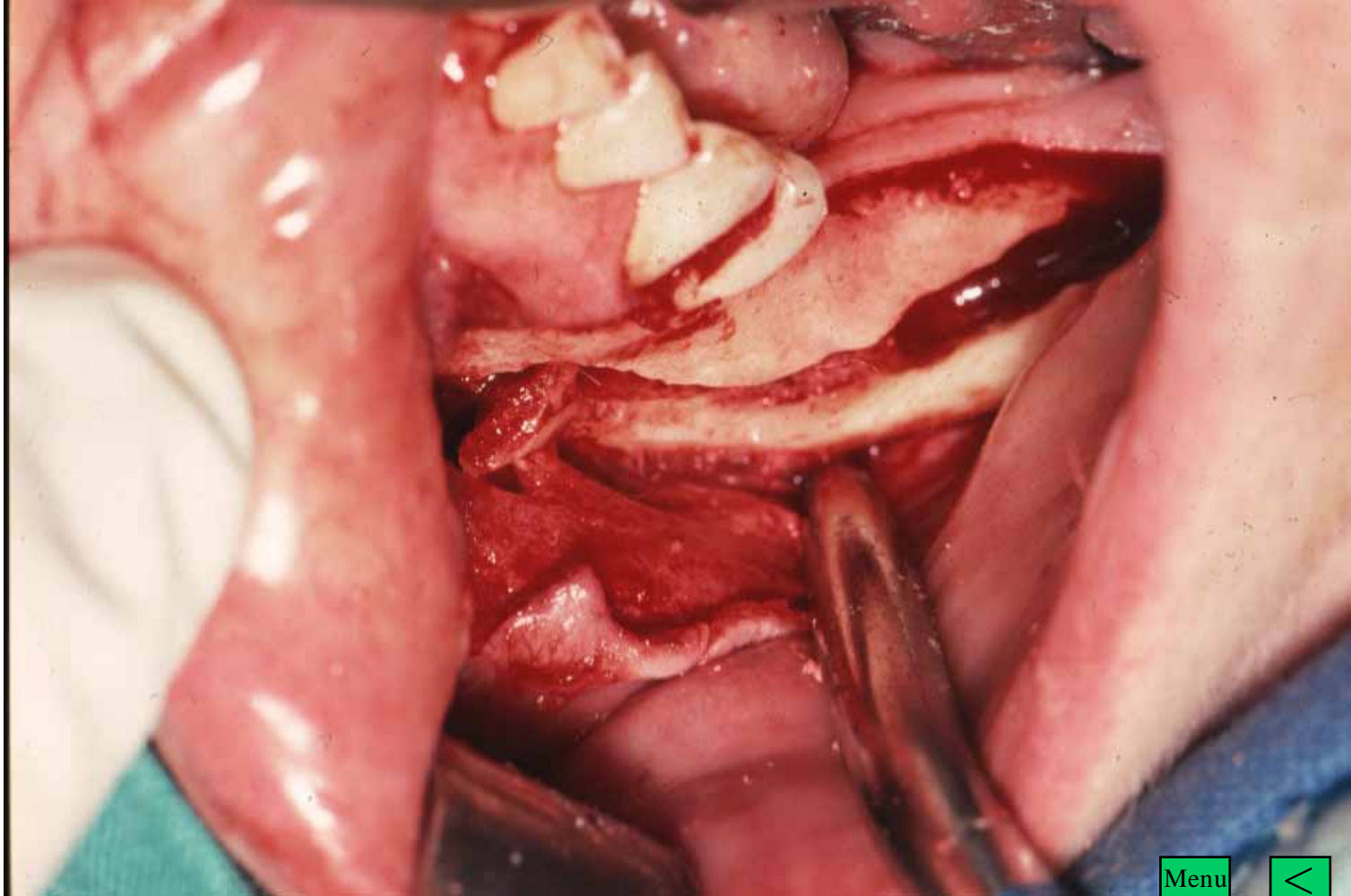

Menu

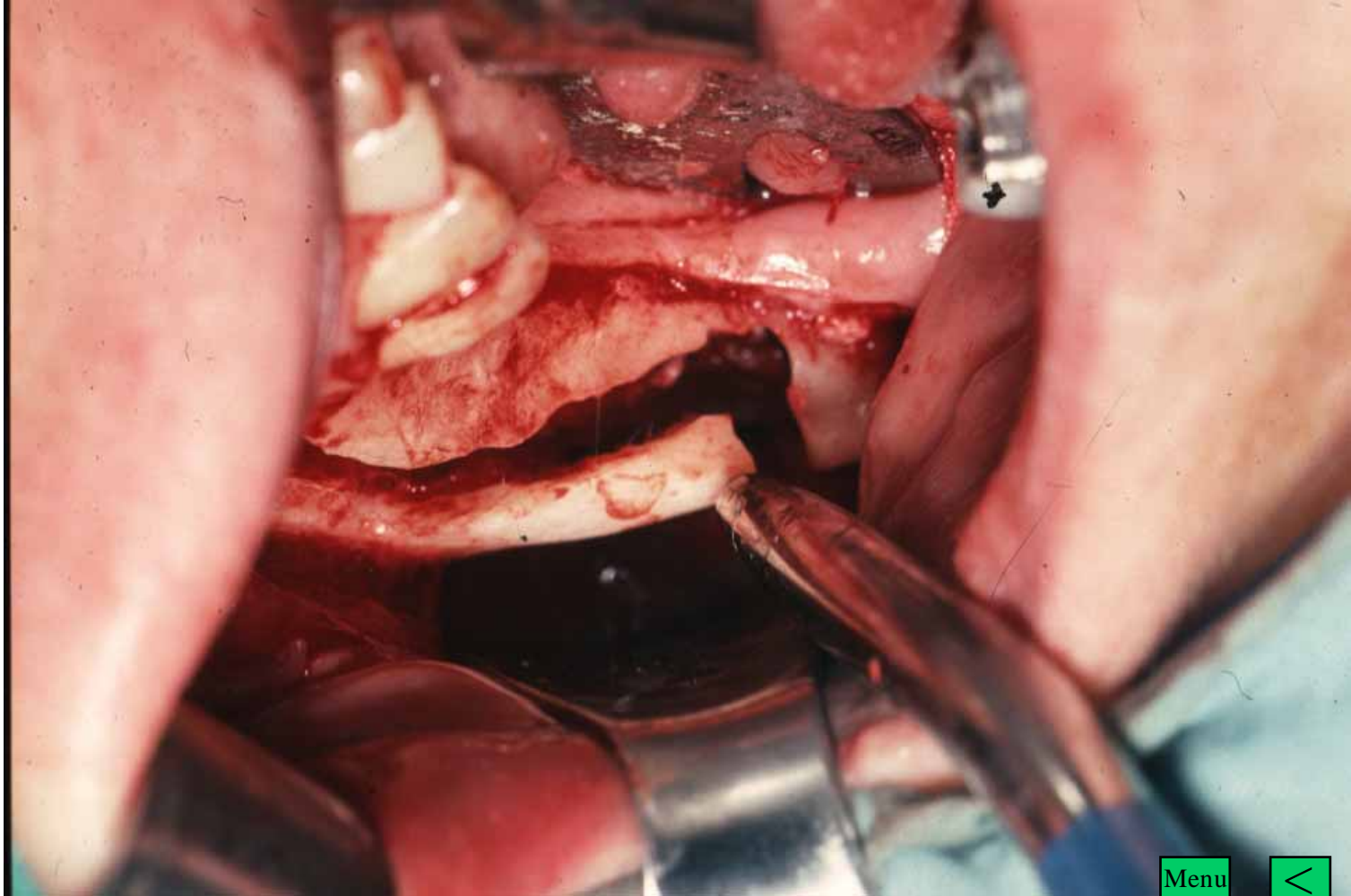

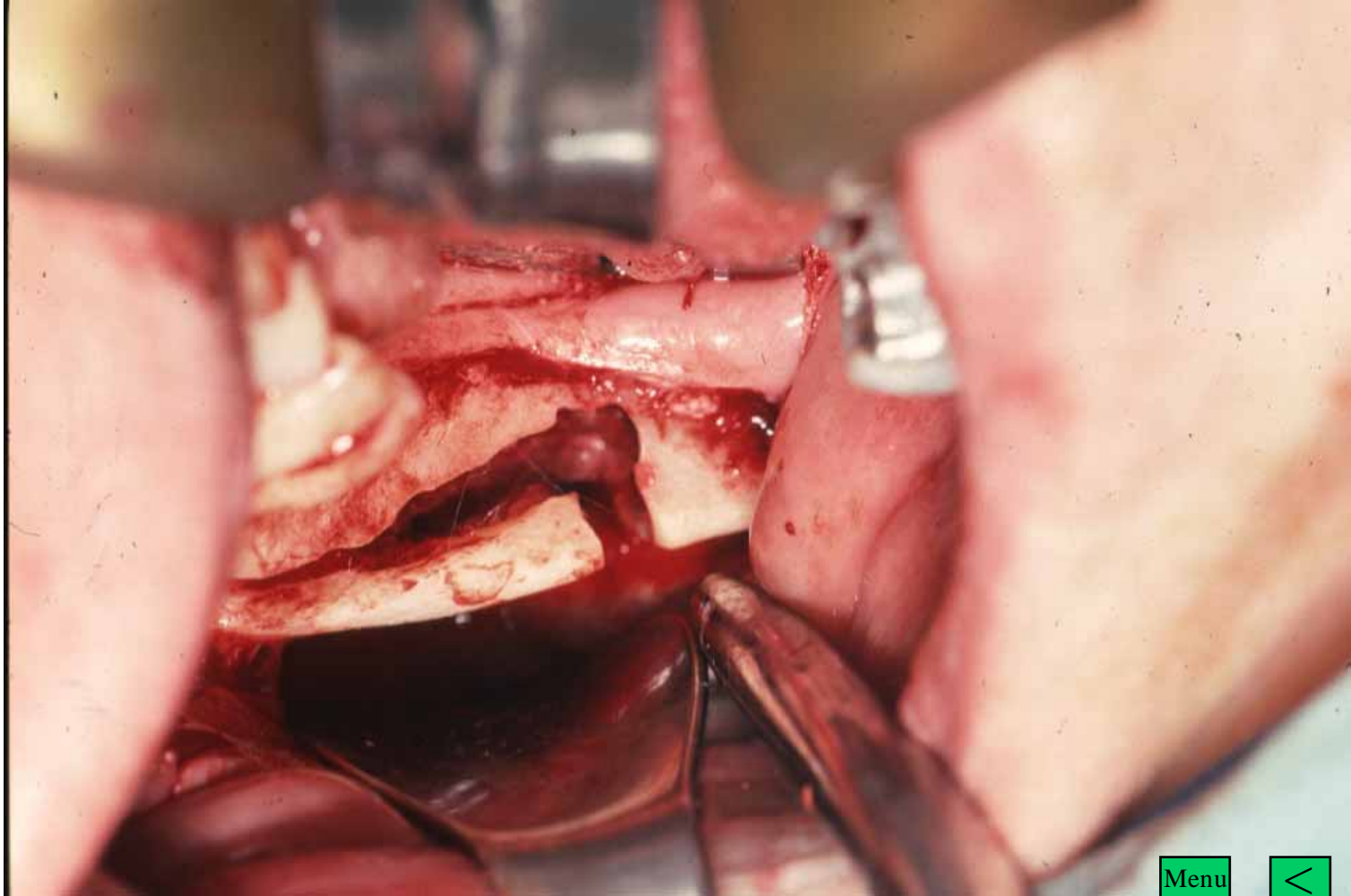

Menu





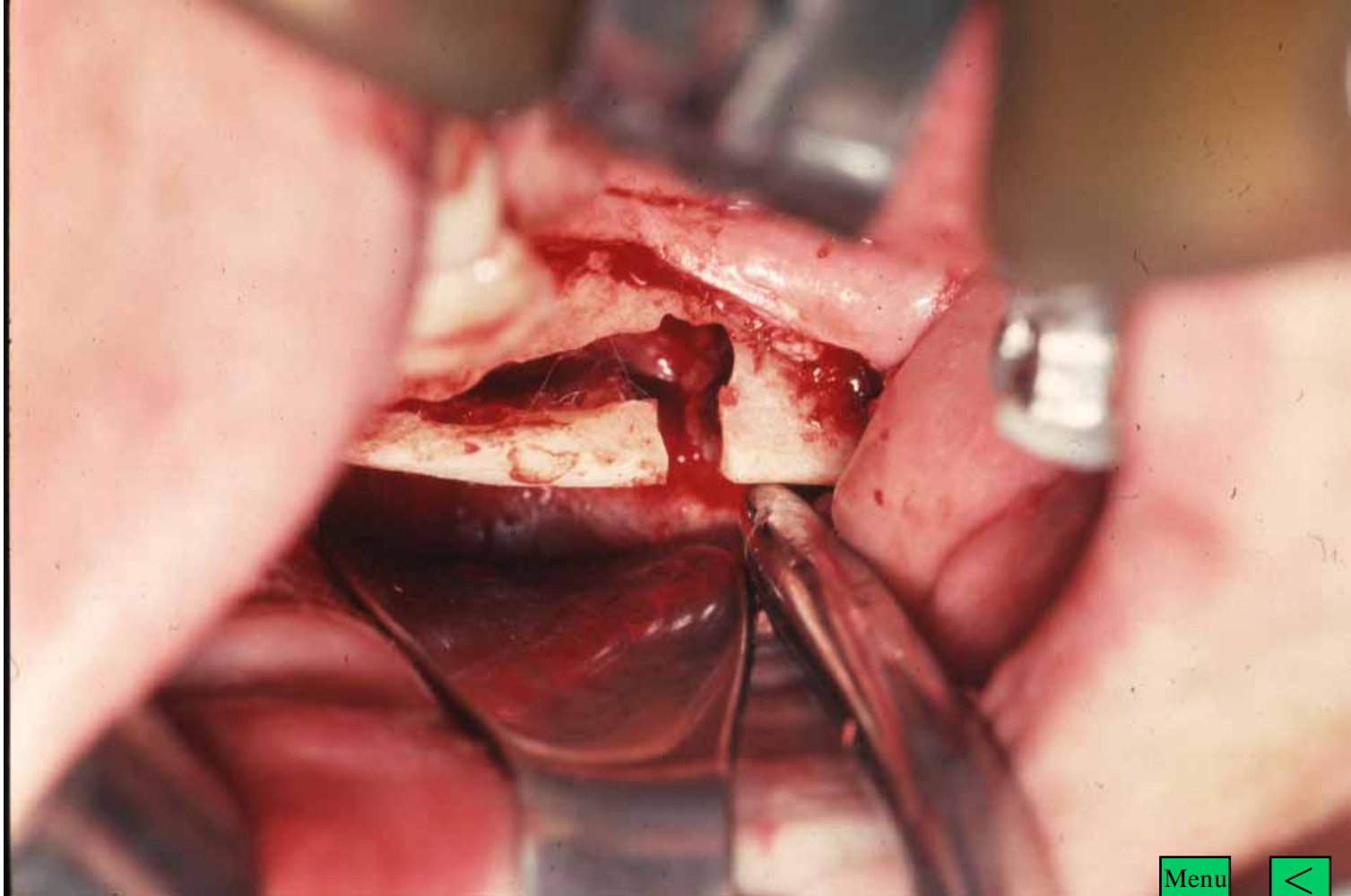

Menu





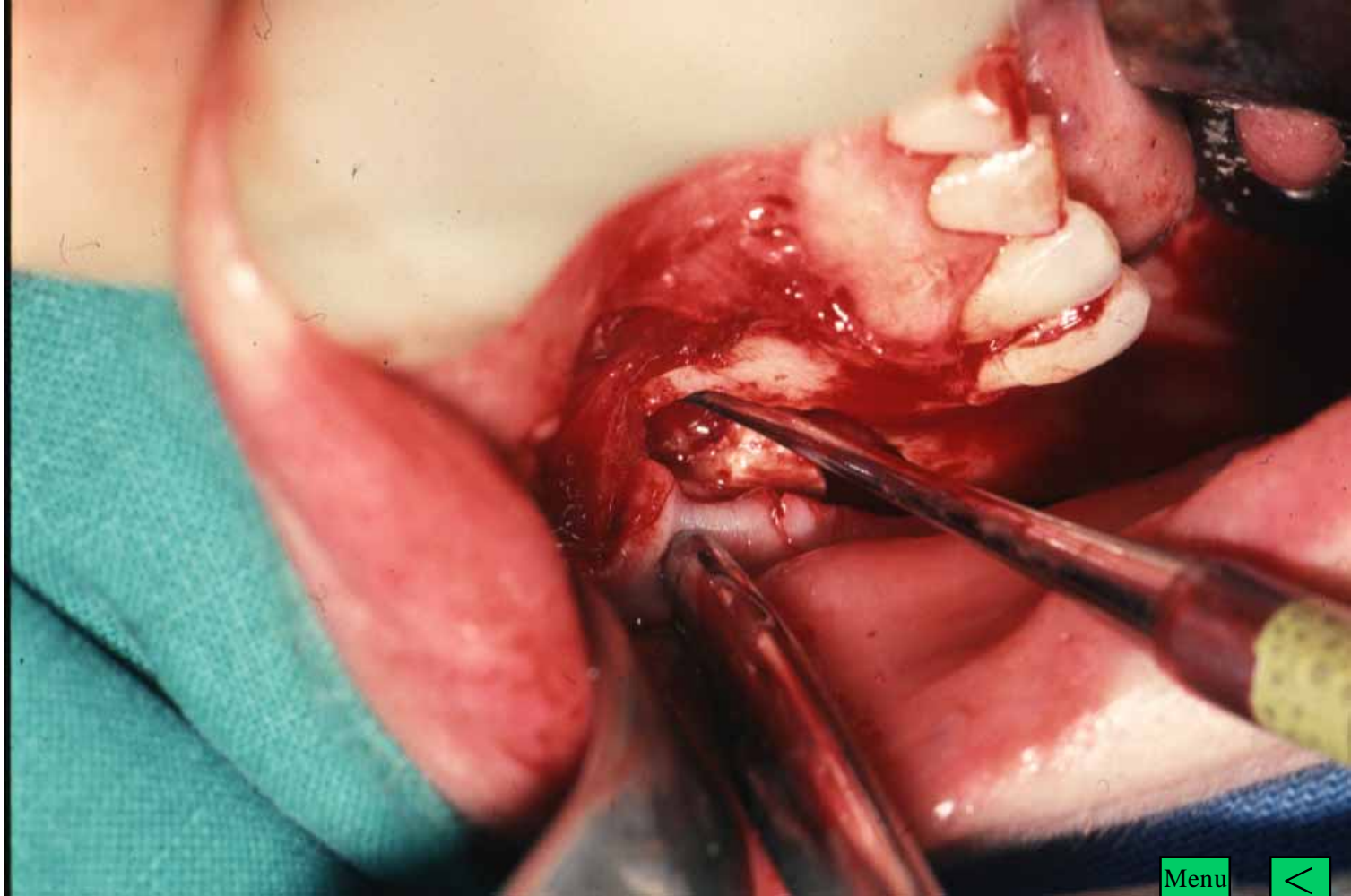

Menu

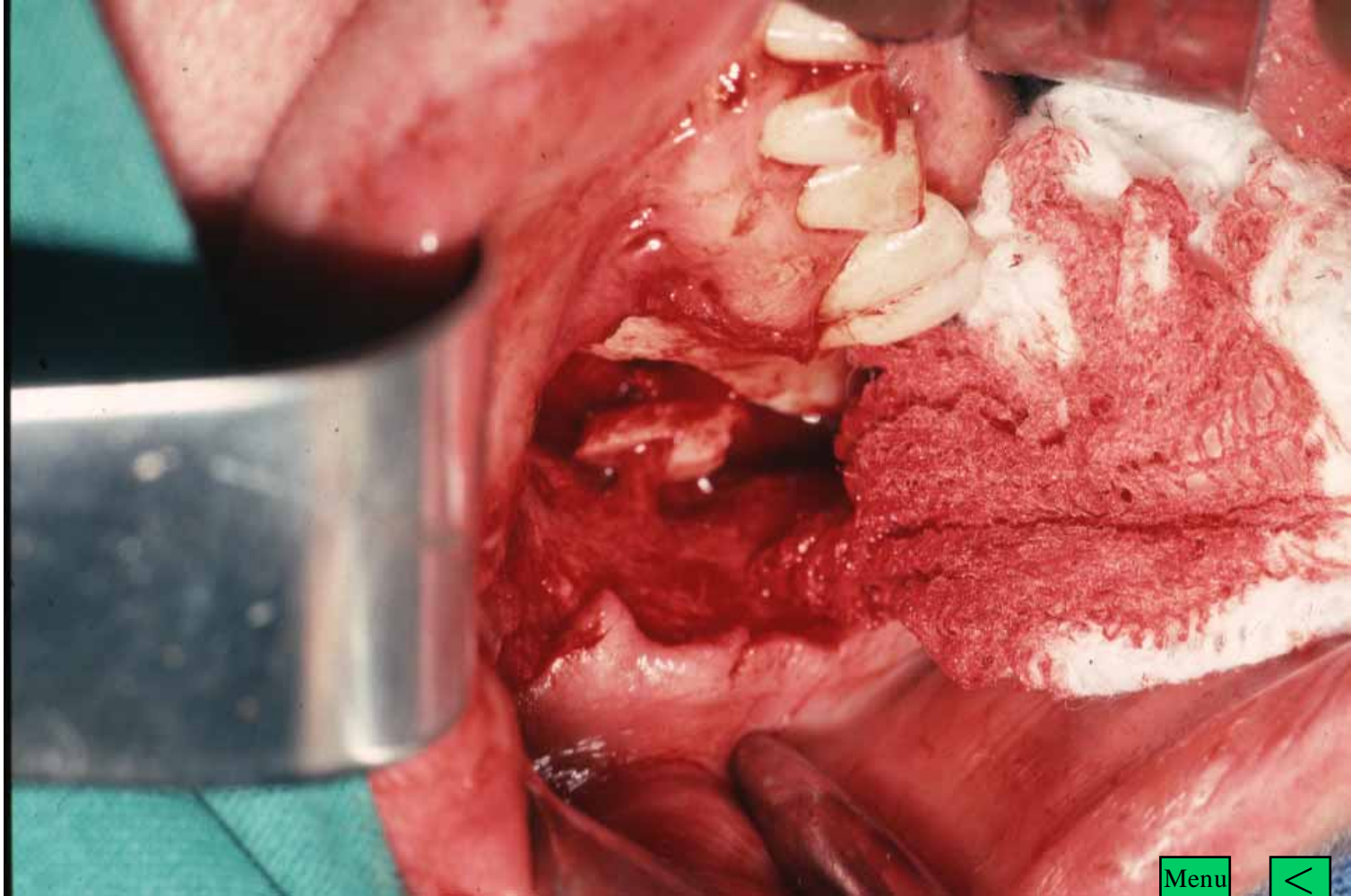

Menu





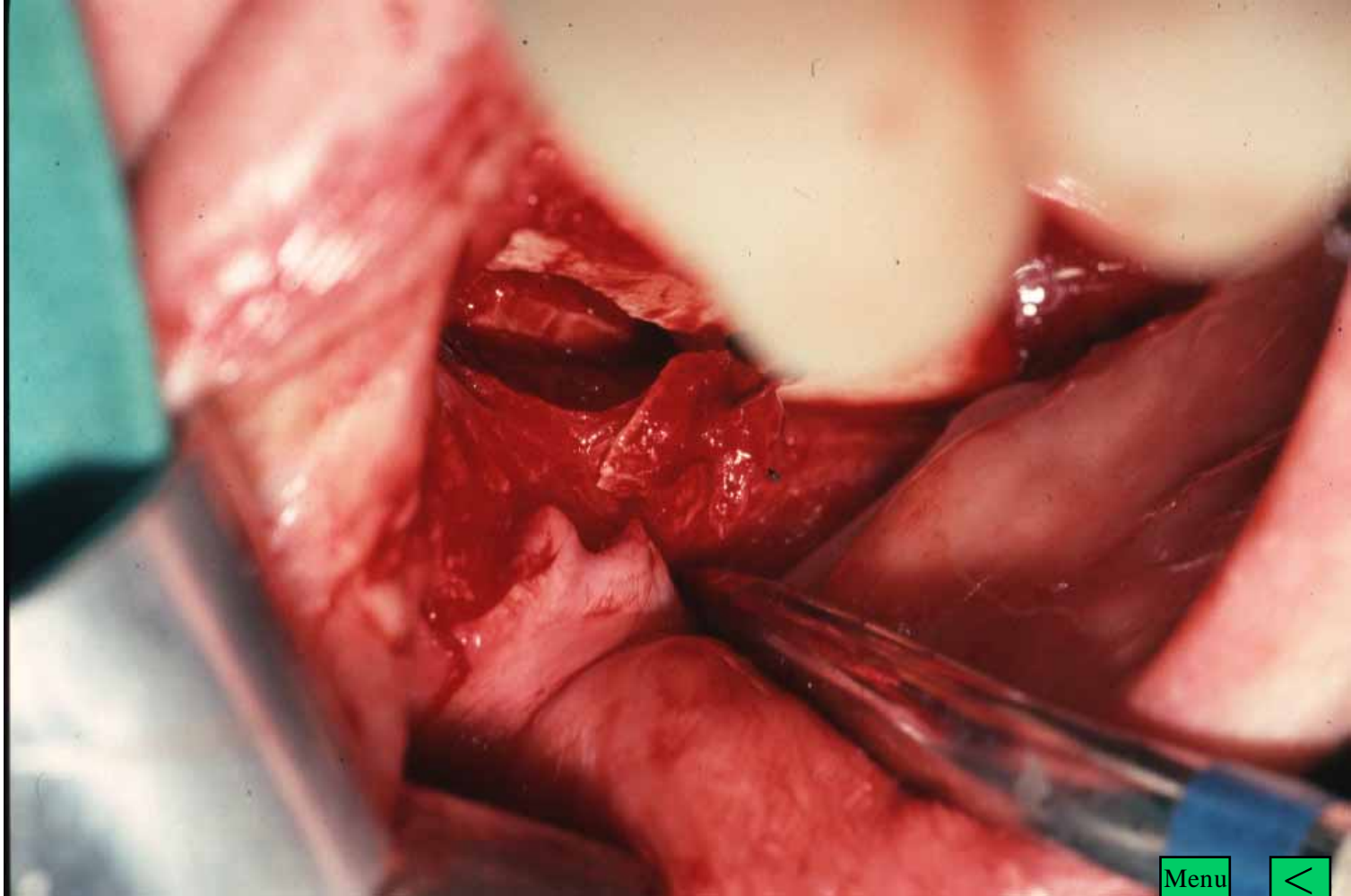

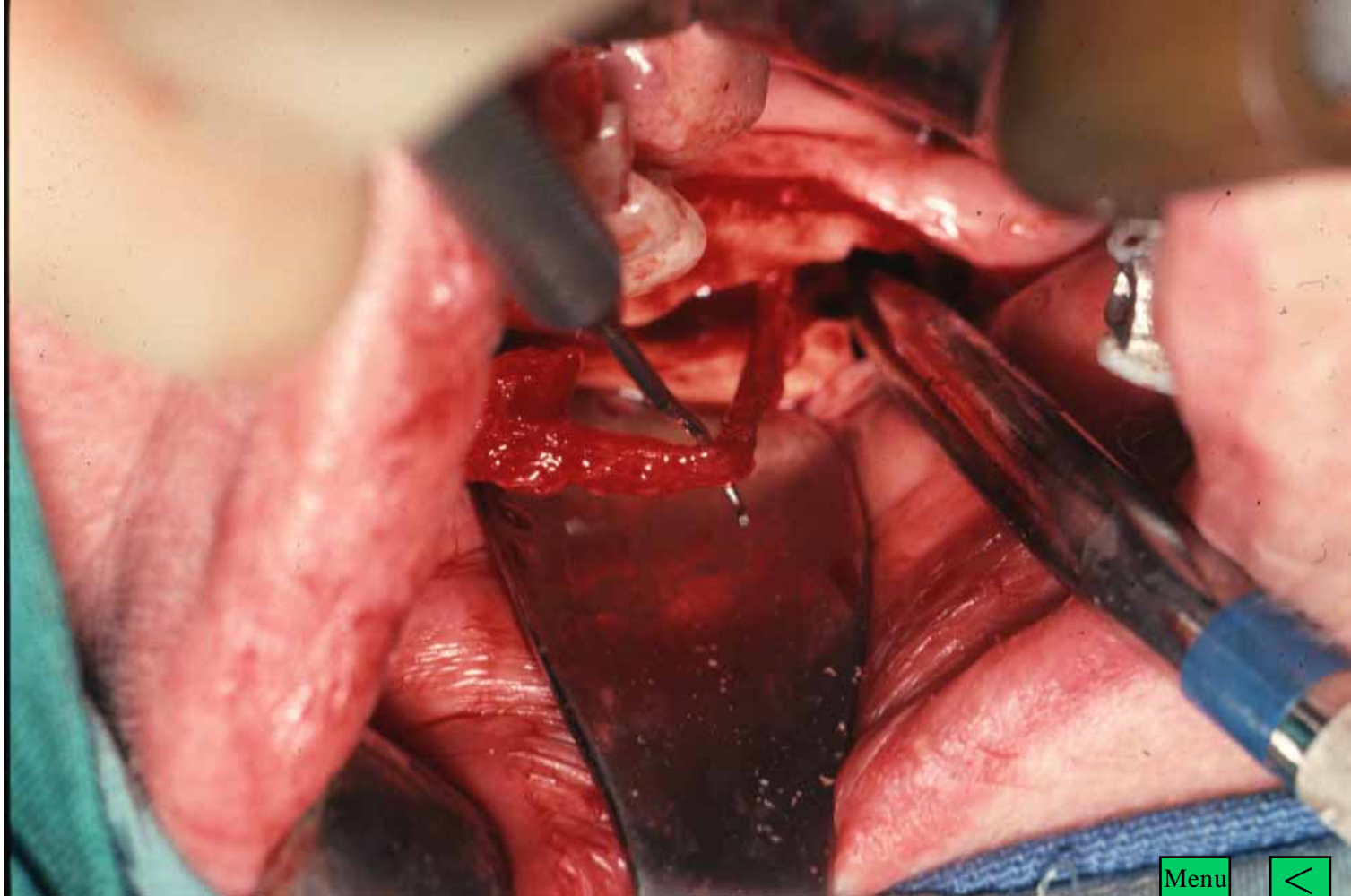

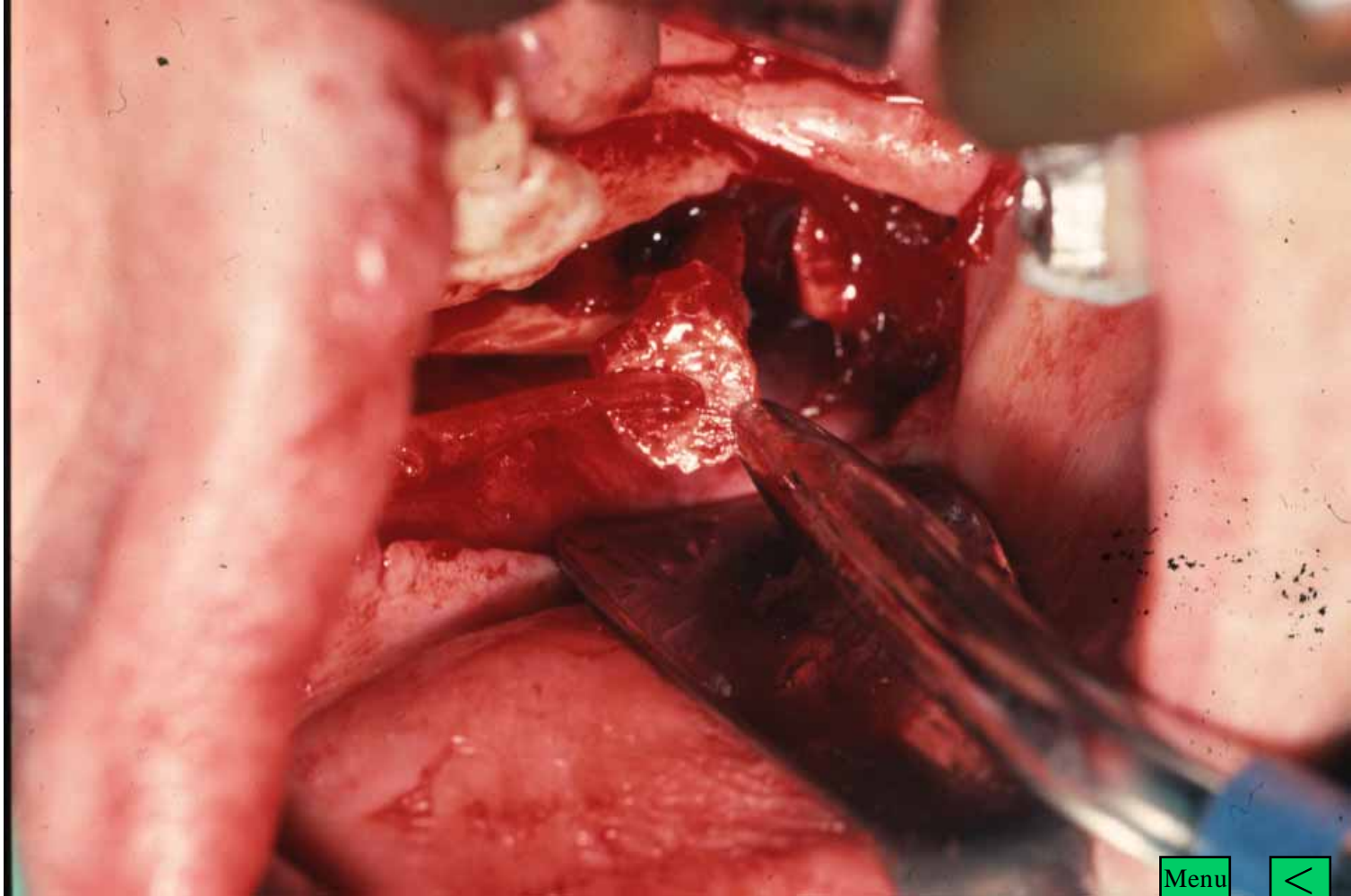

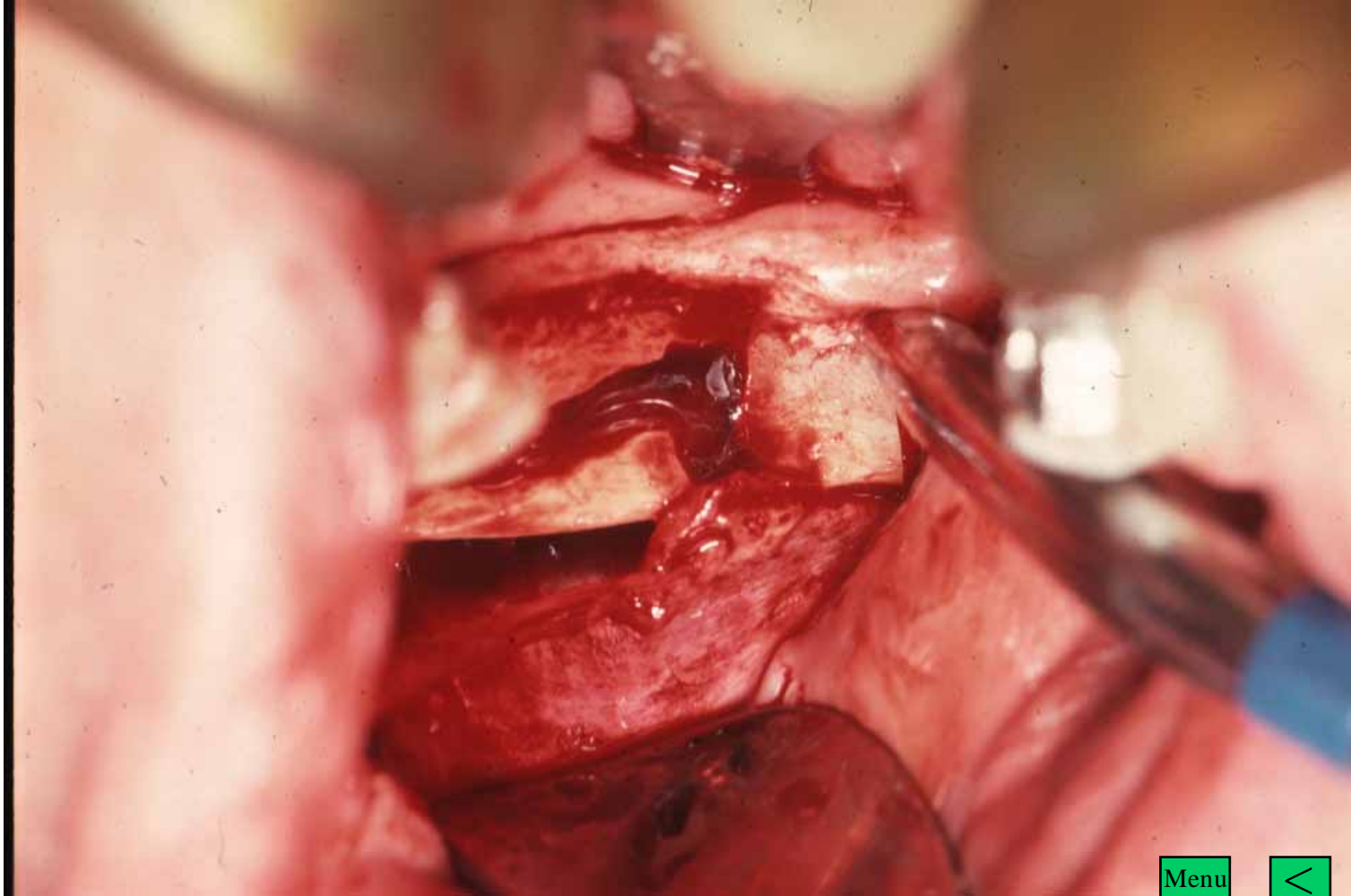

Menu

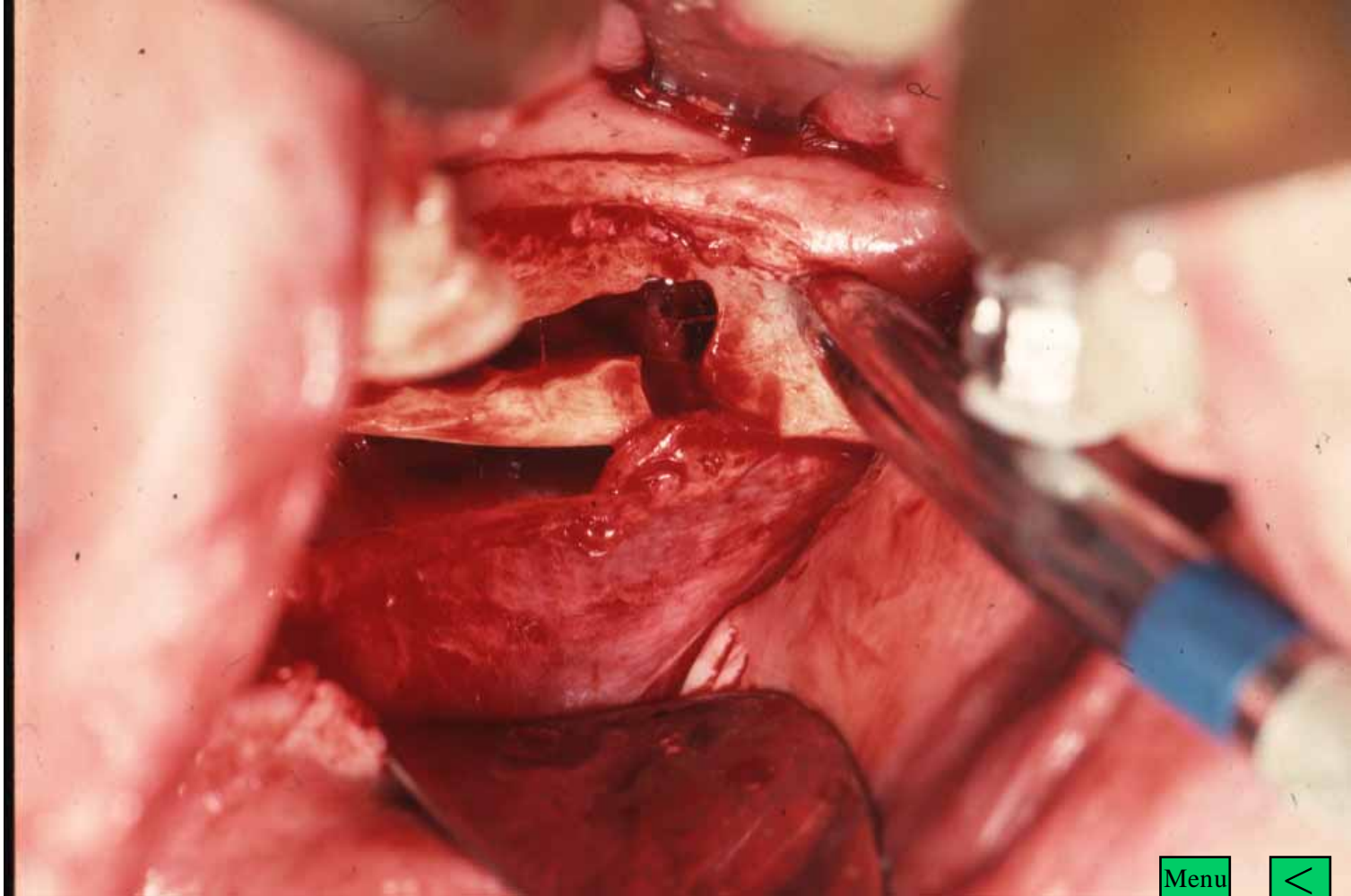

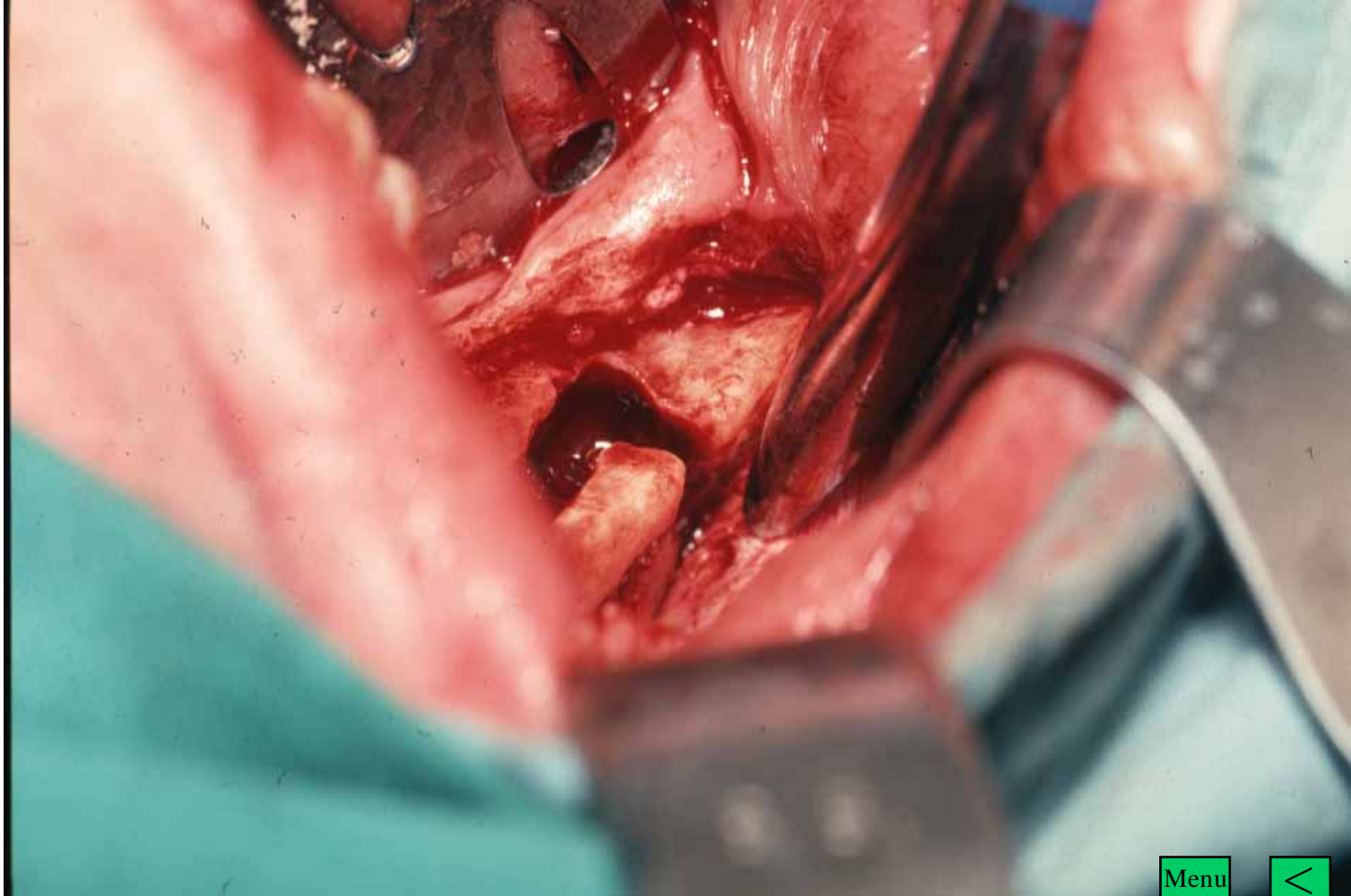

Menu





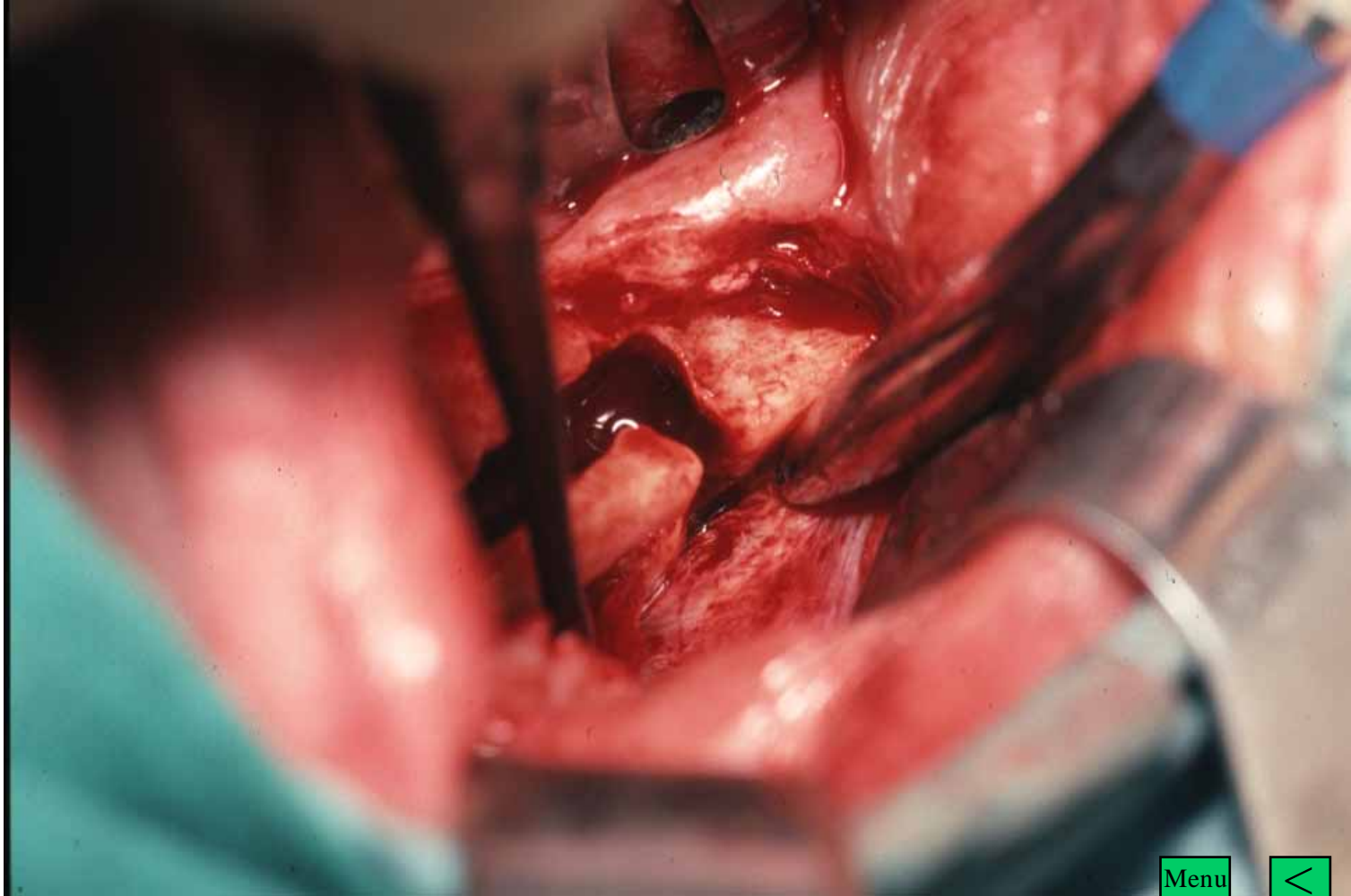

Menu





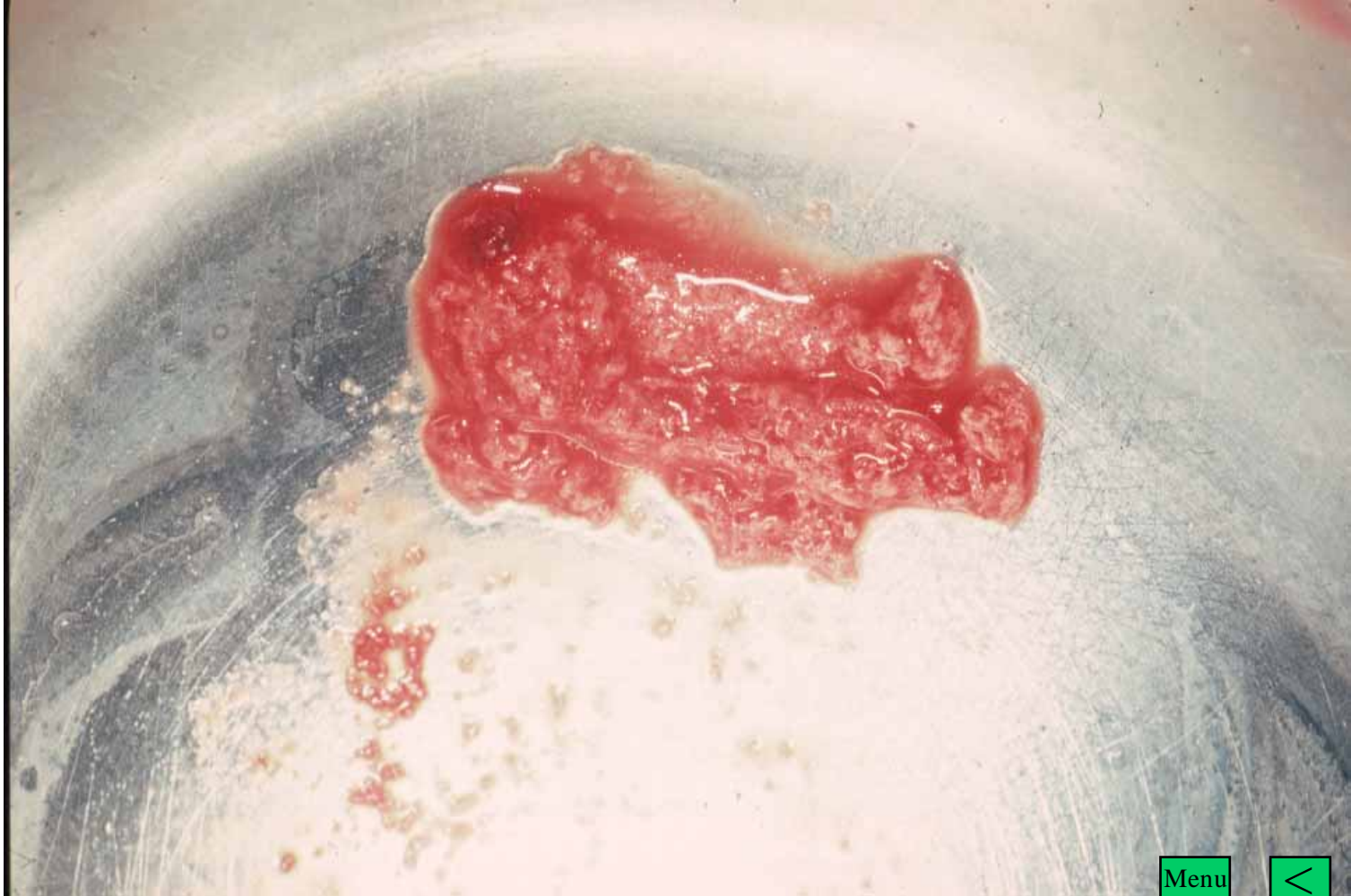

Menu





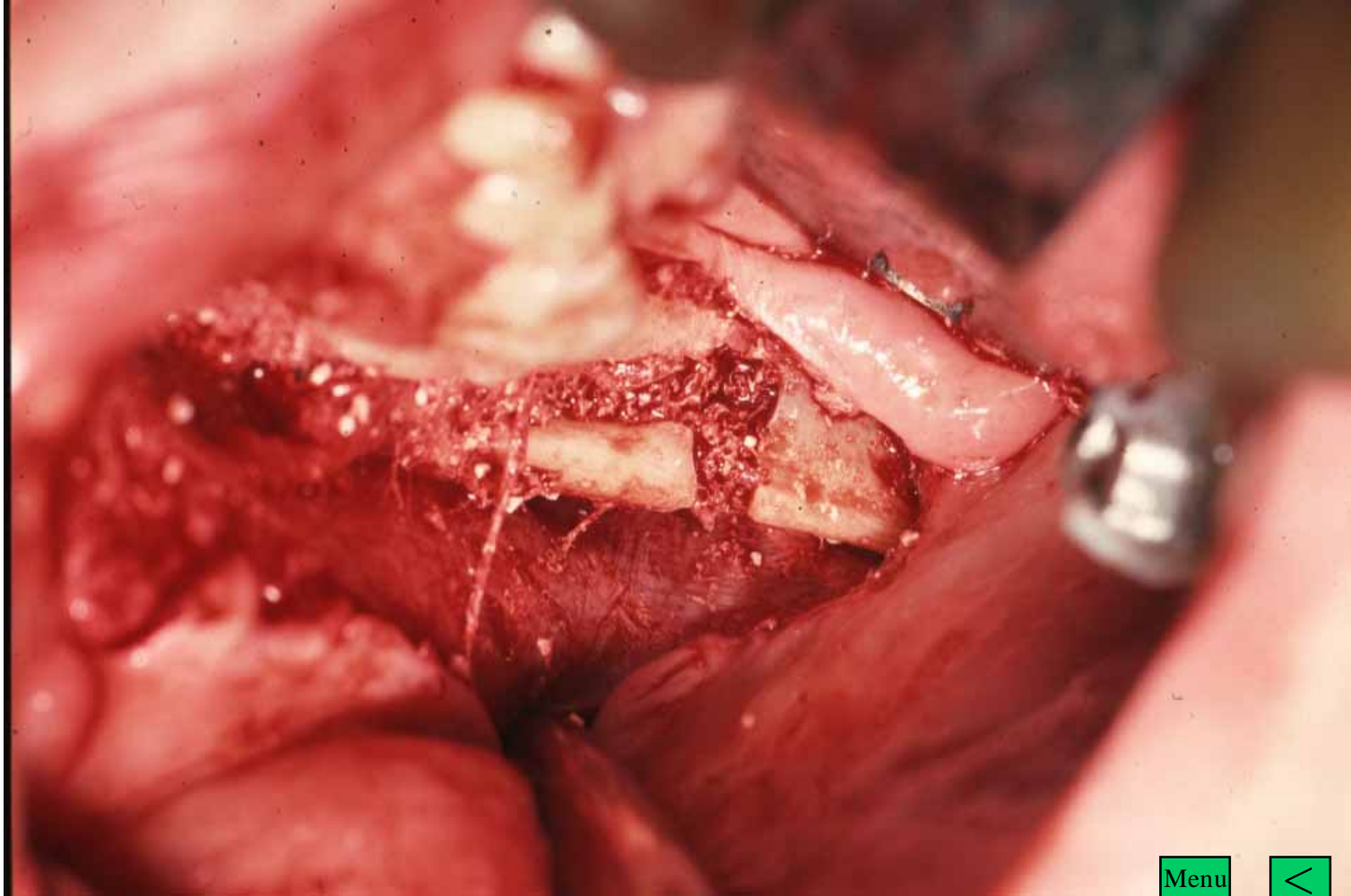

Menu





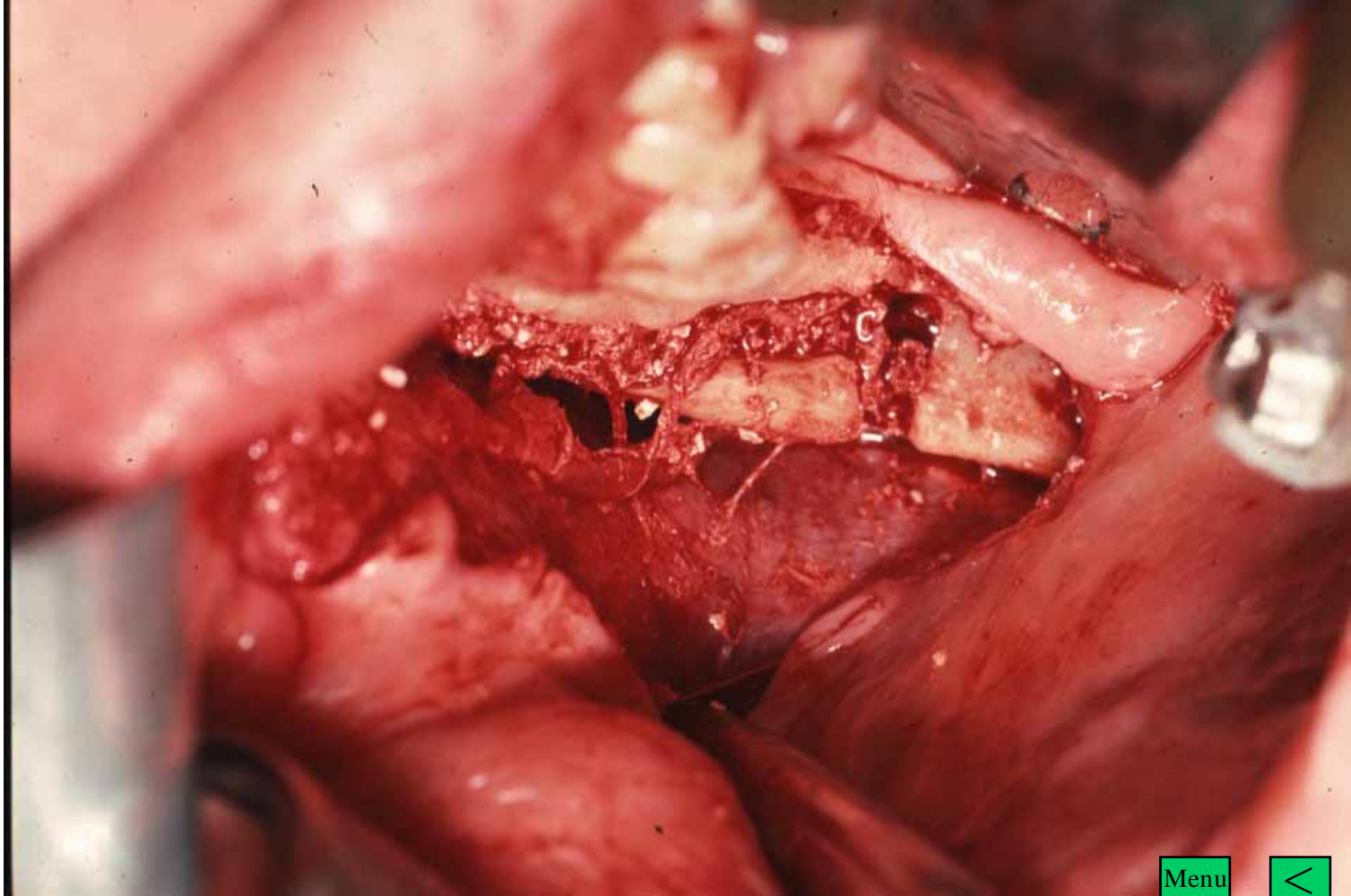

Menu





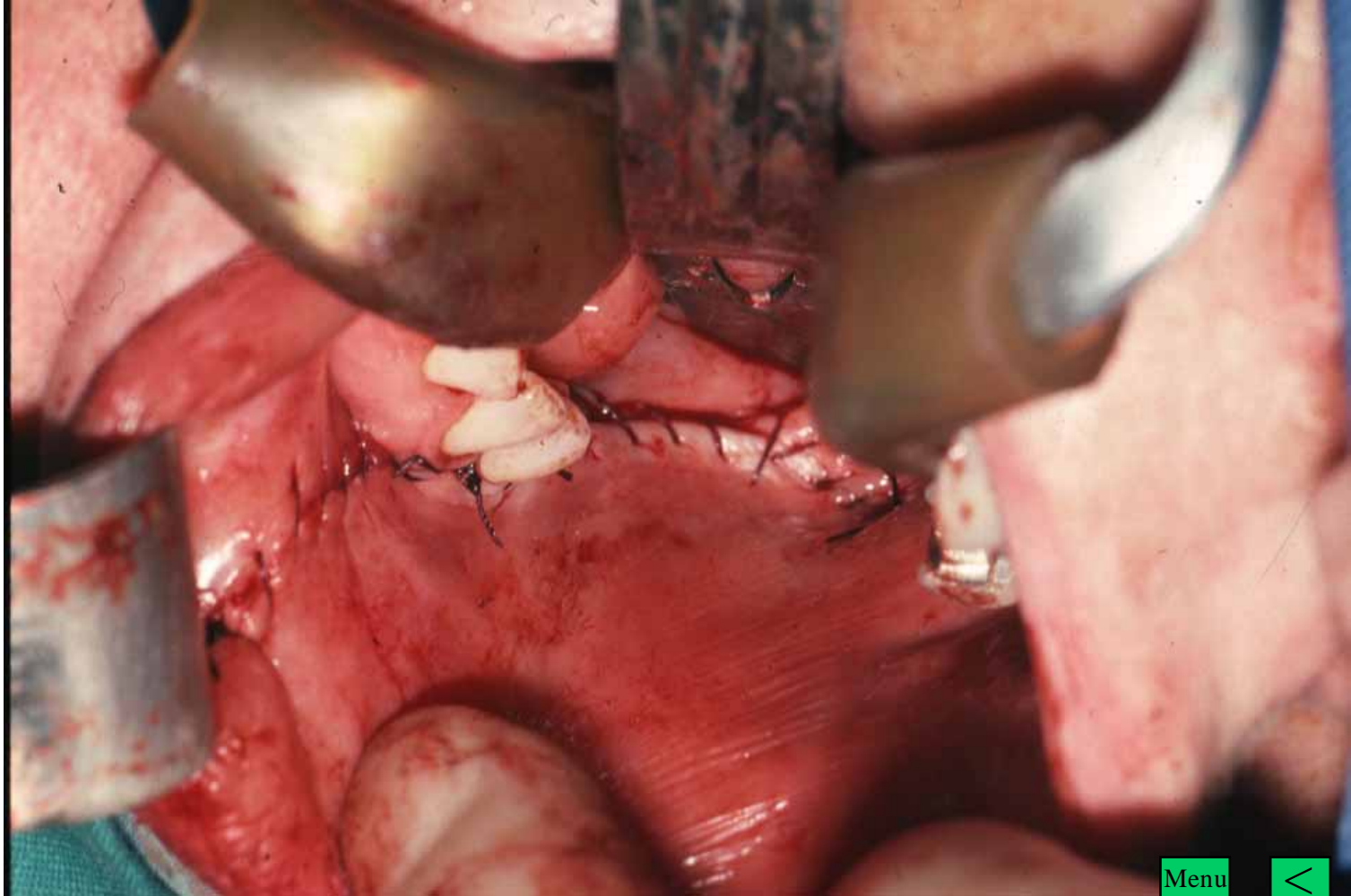

Menu



Post-operative X-ray

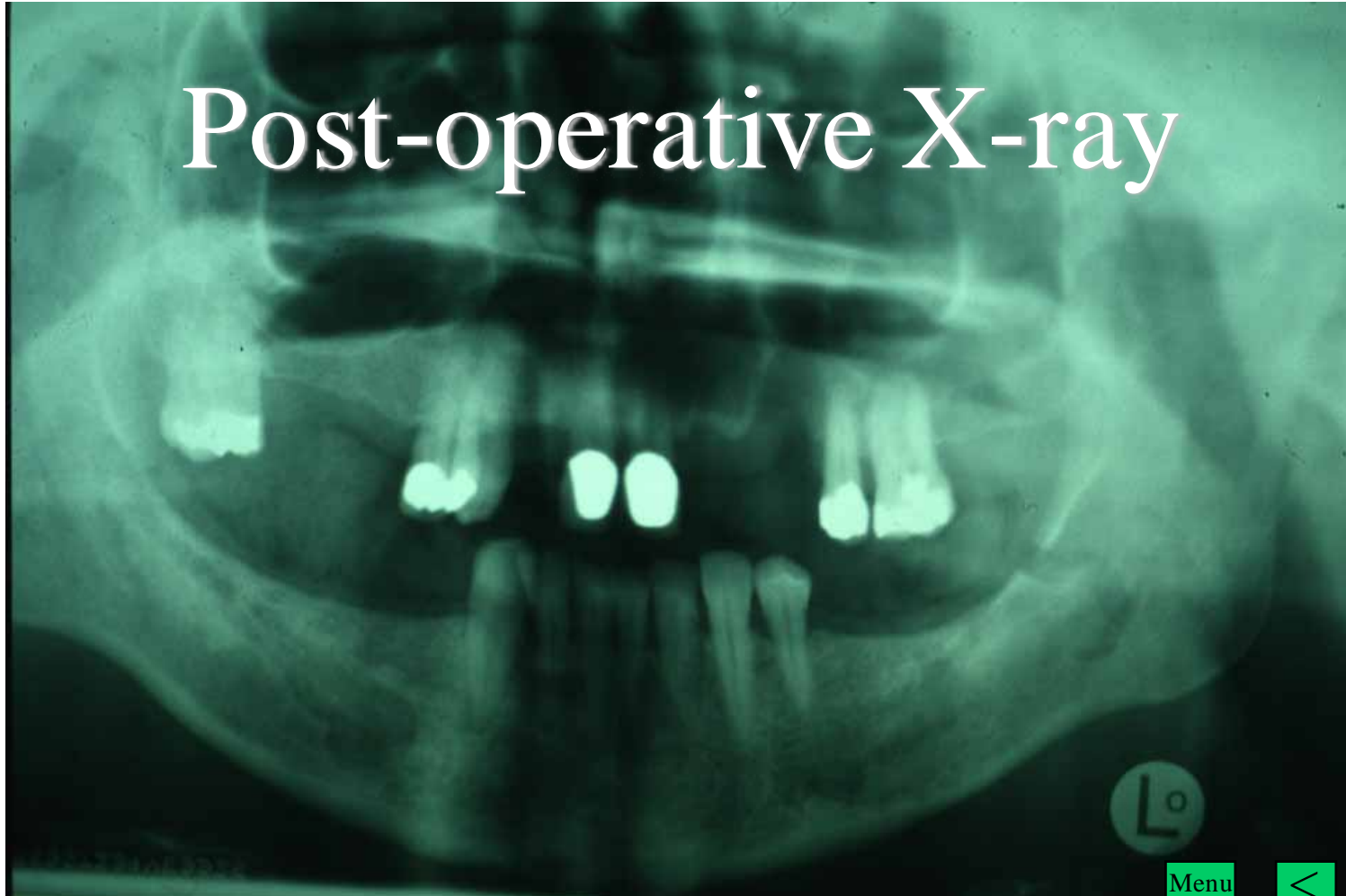

Removal of a Buried Root with Nerve Repositioning

Menu



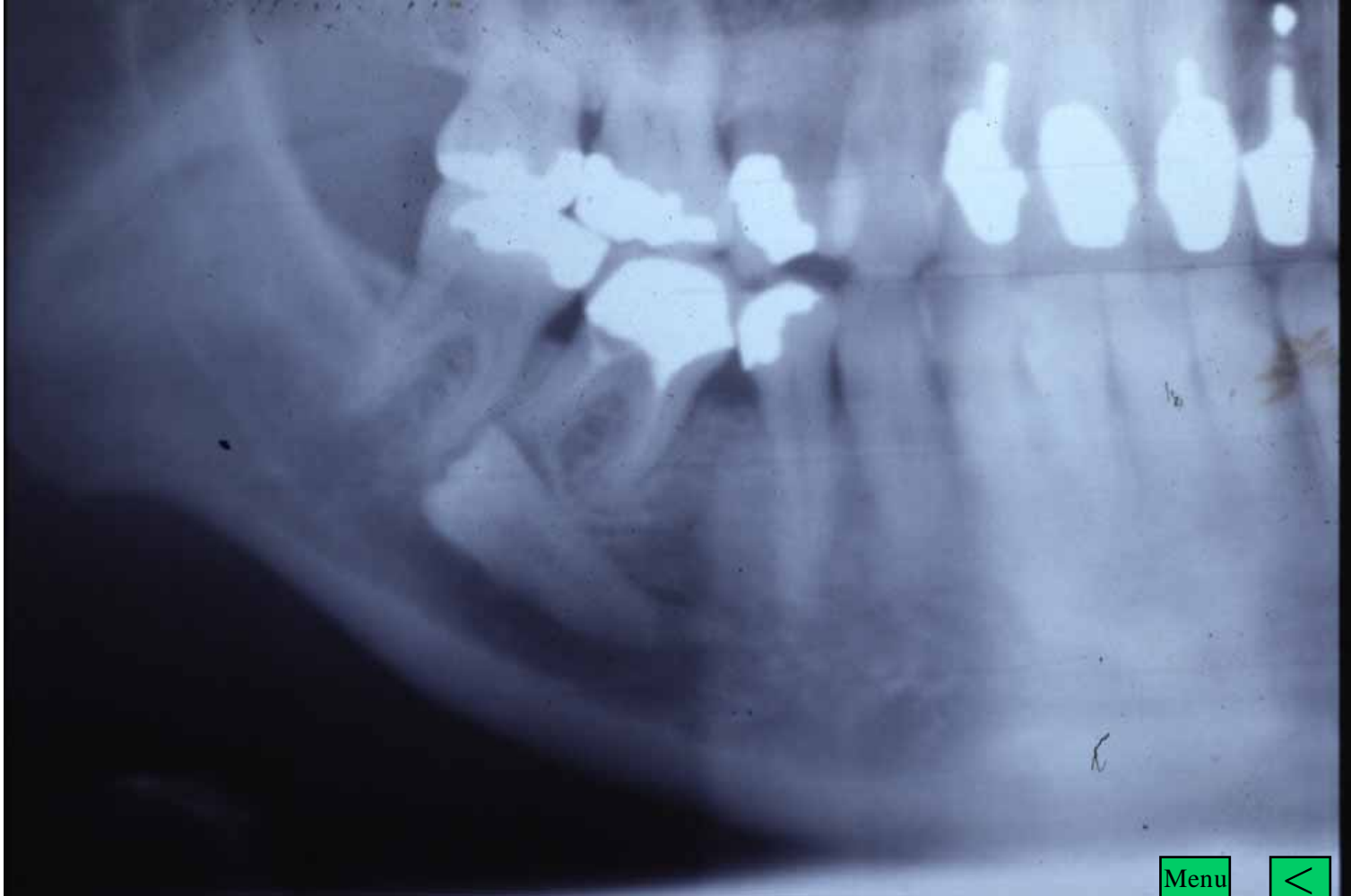

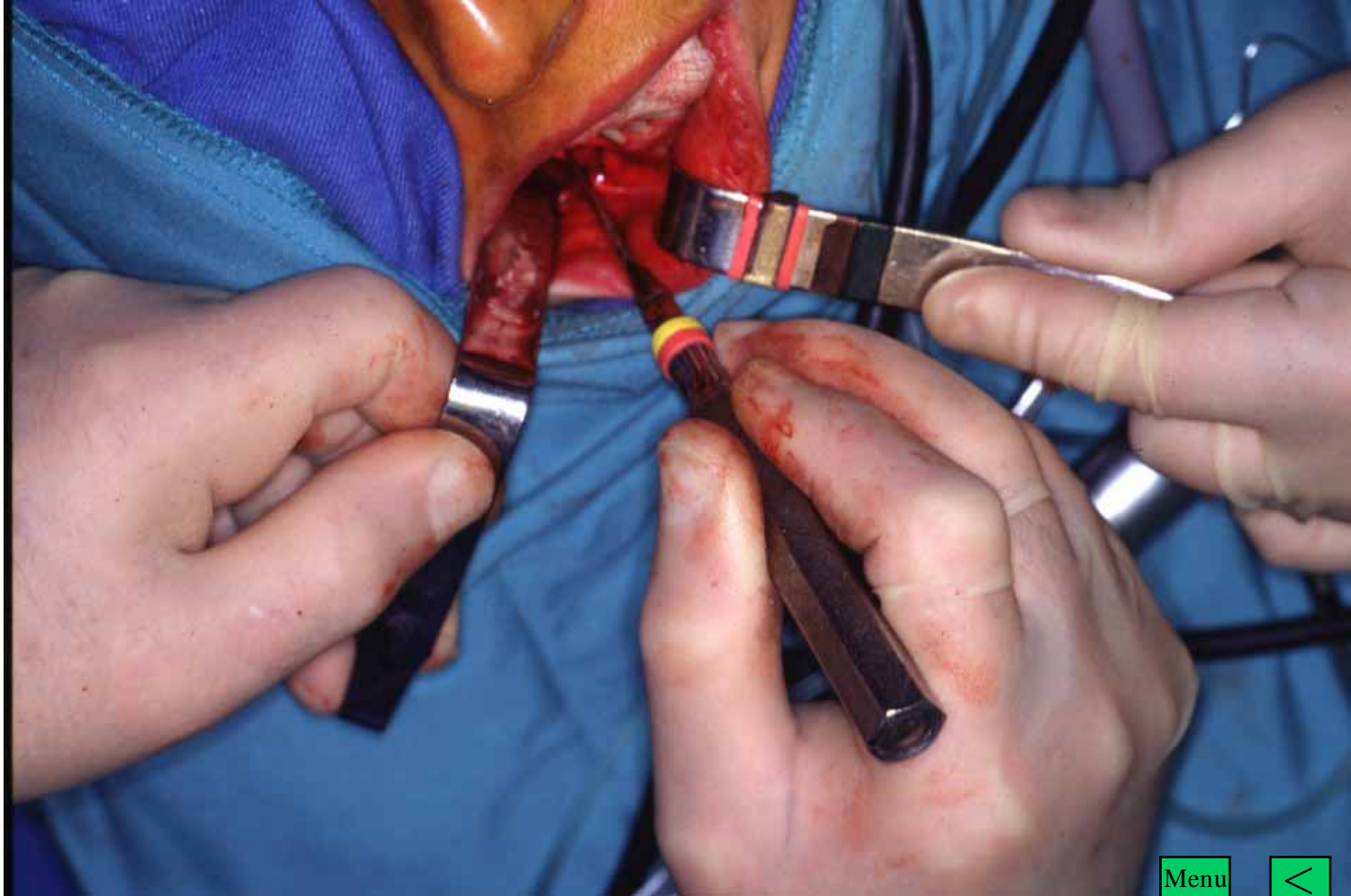

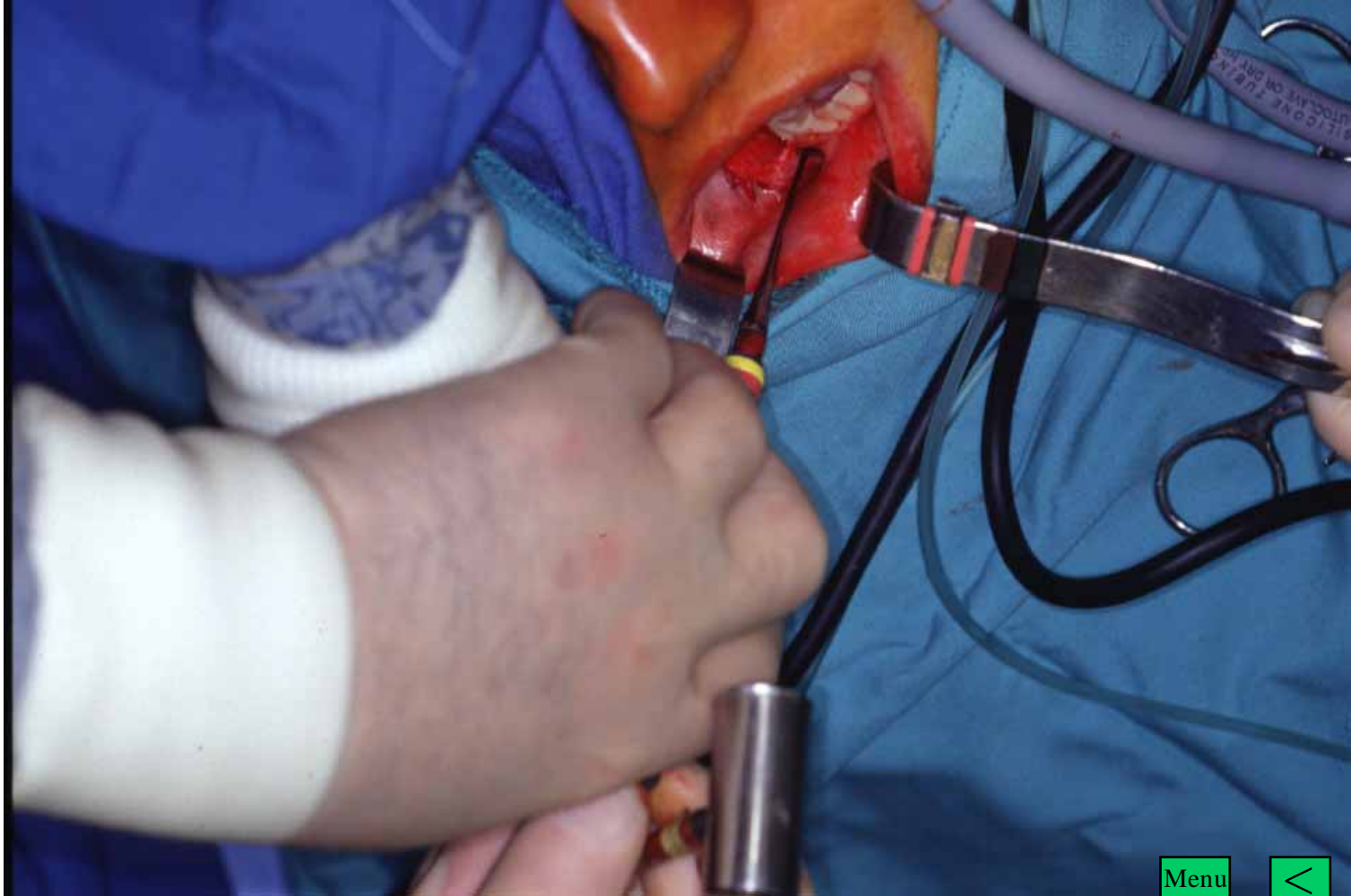

Menu





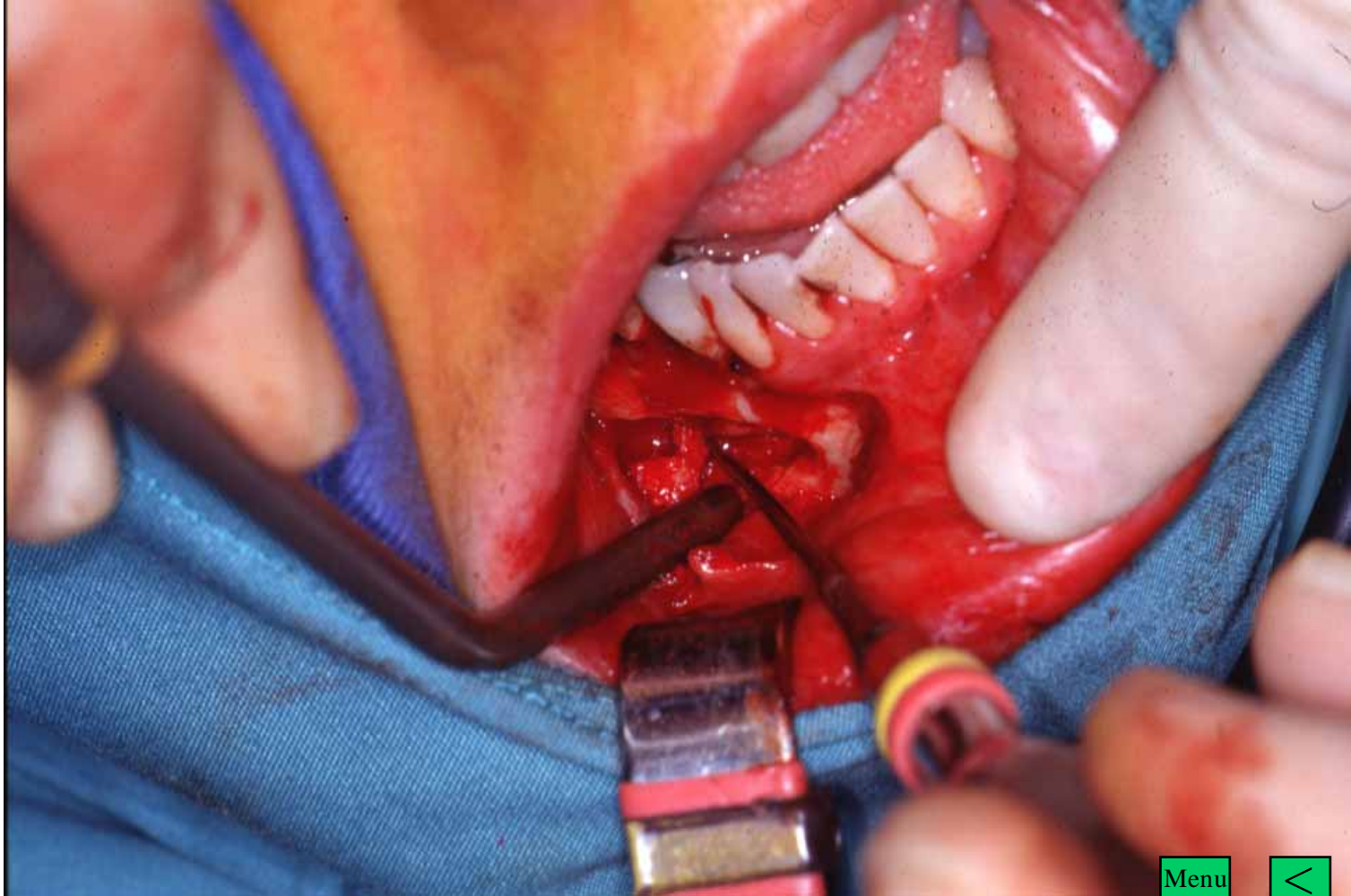

Menu





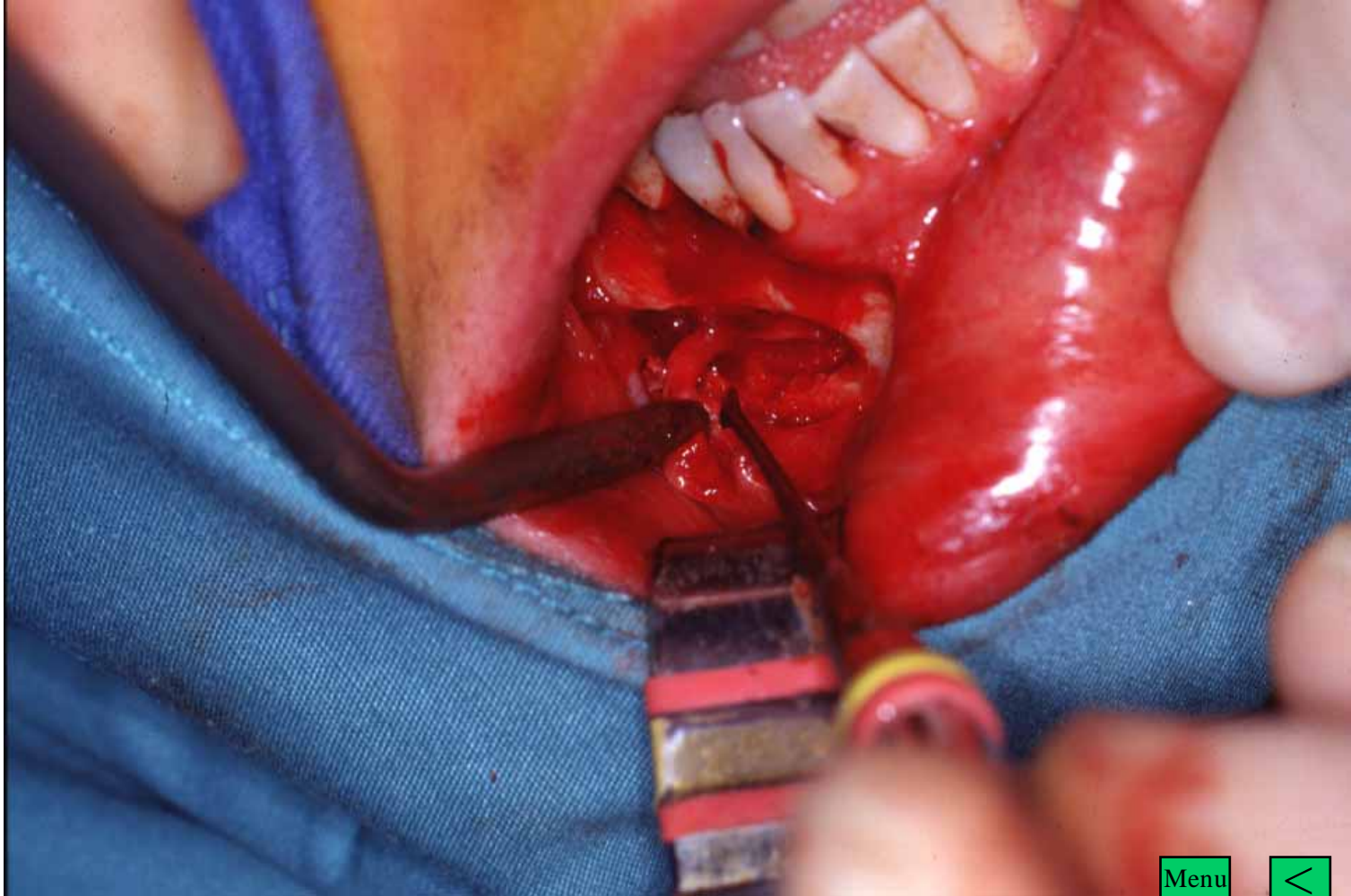

Menu





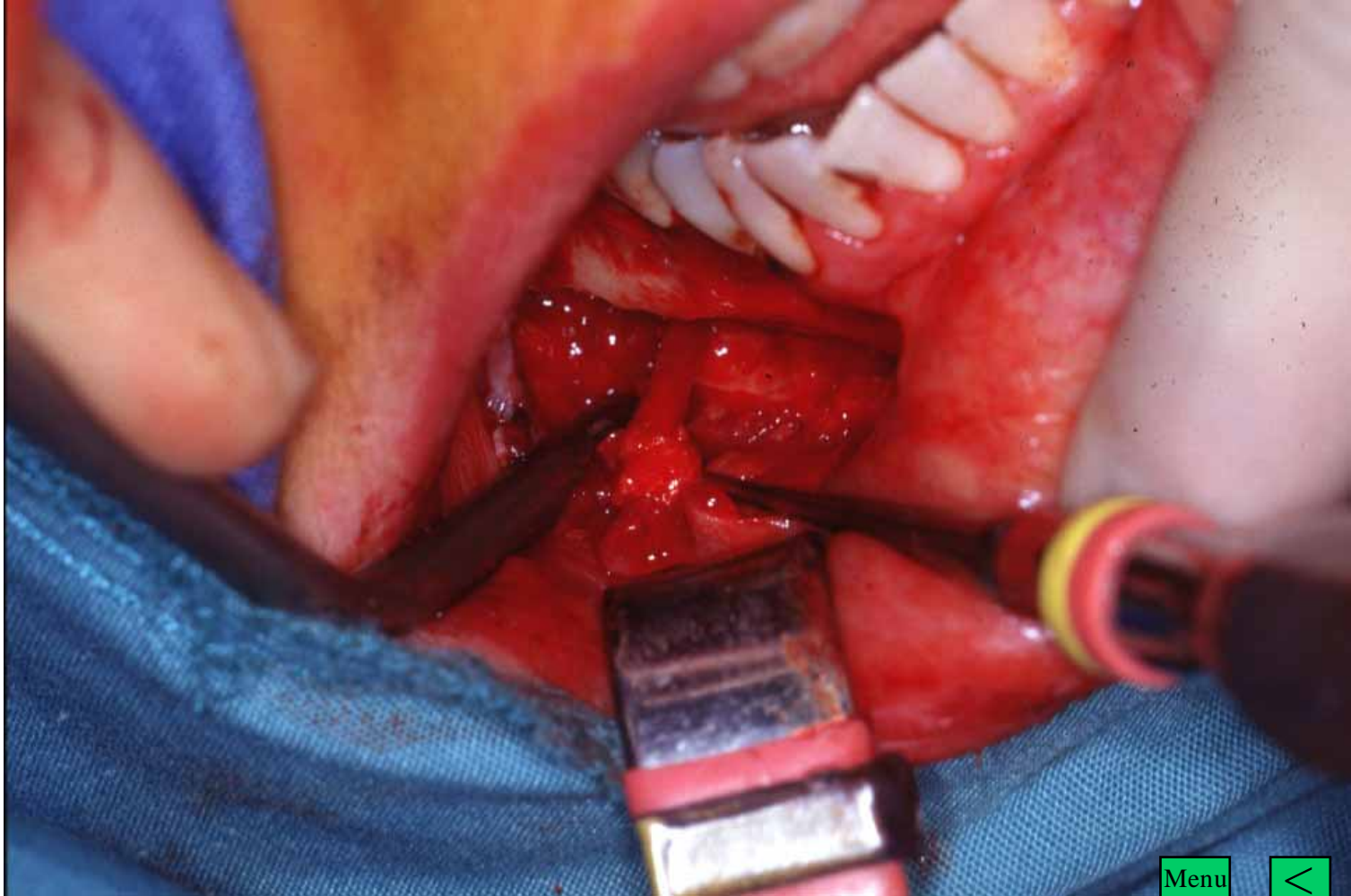

Menu





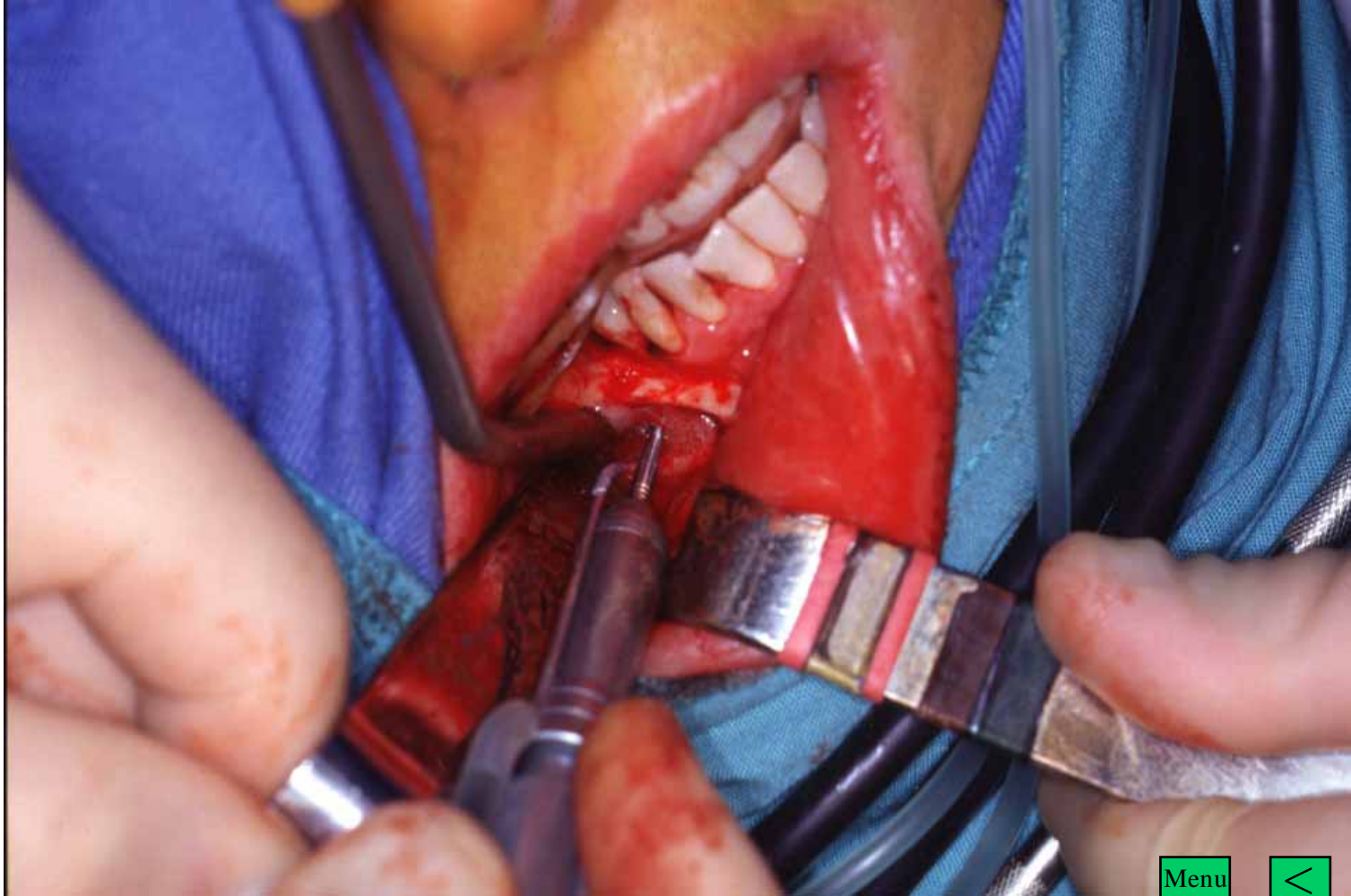

Menu





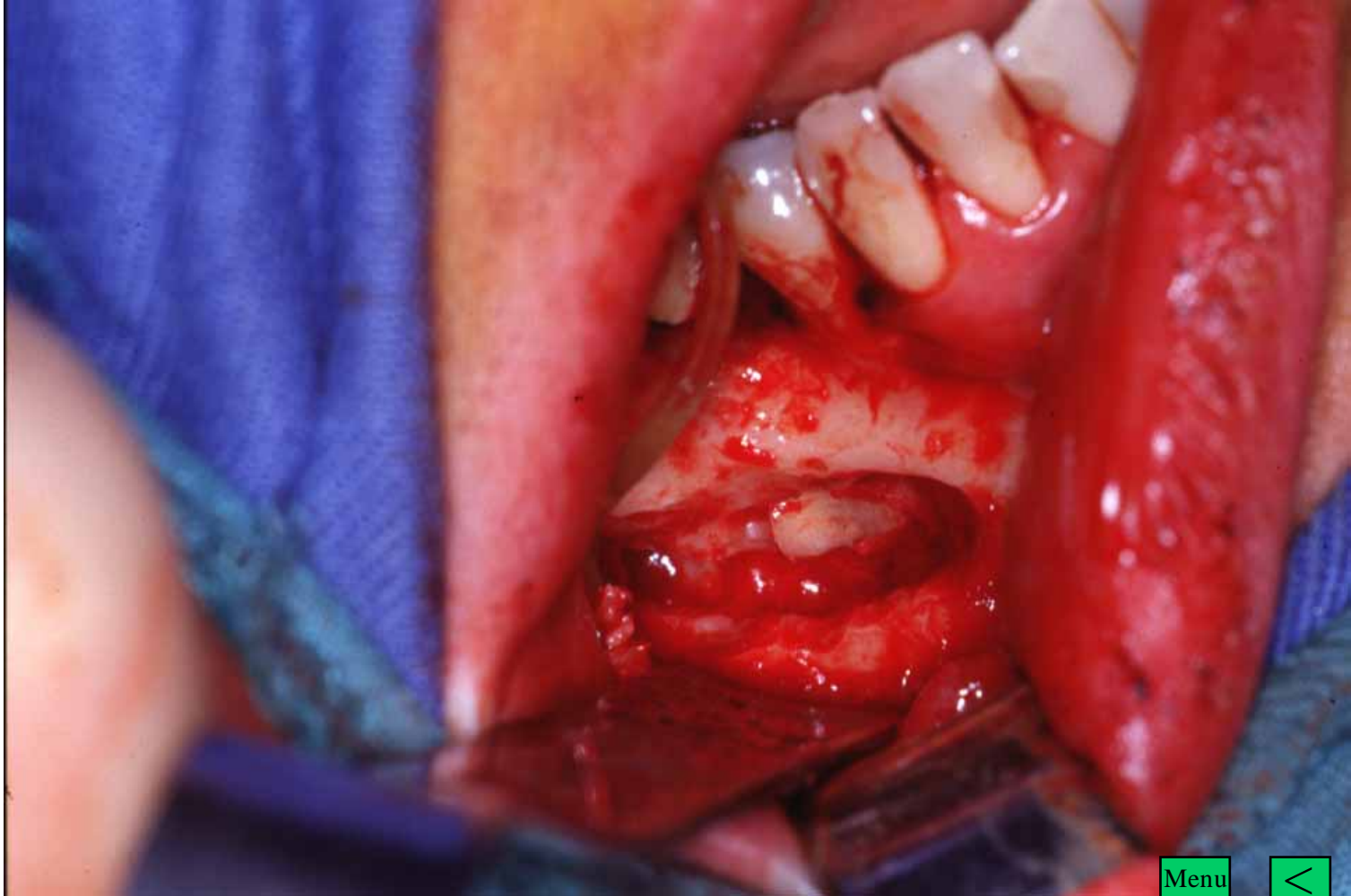

Menu





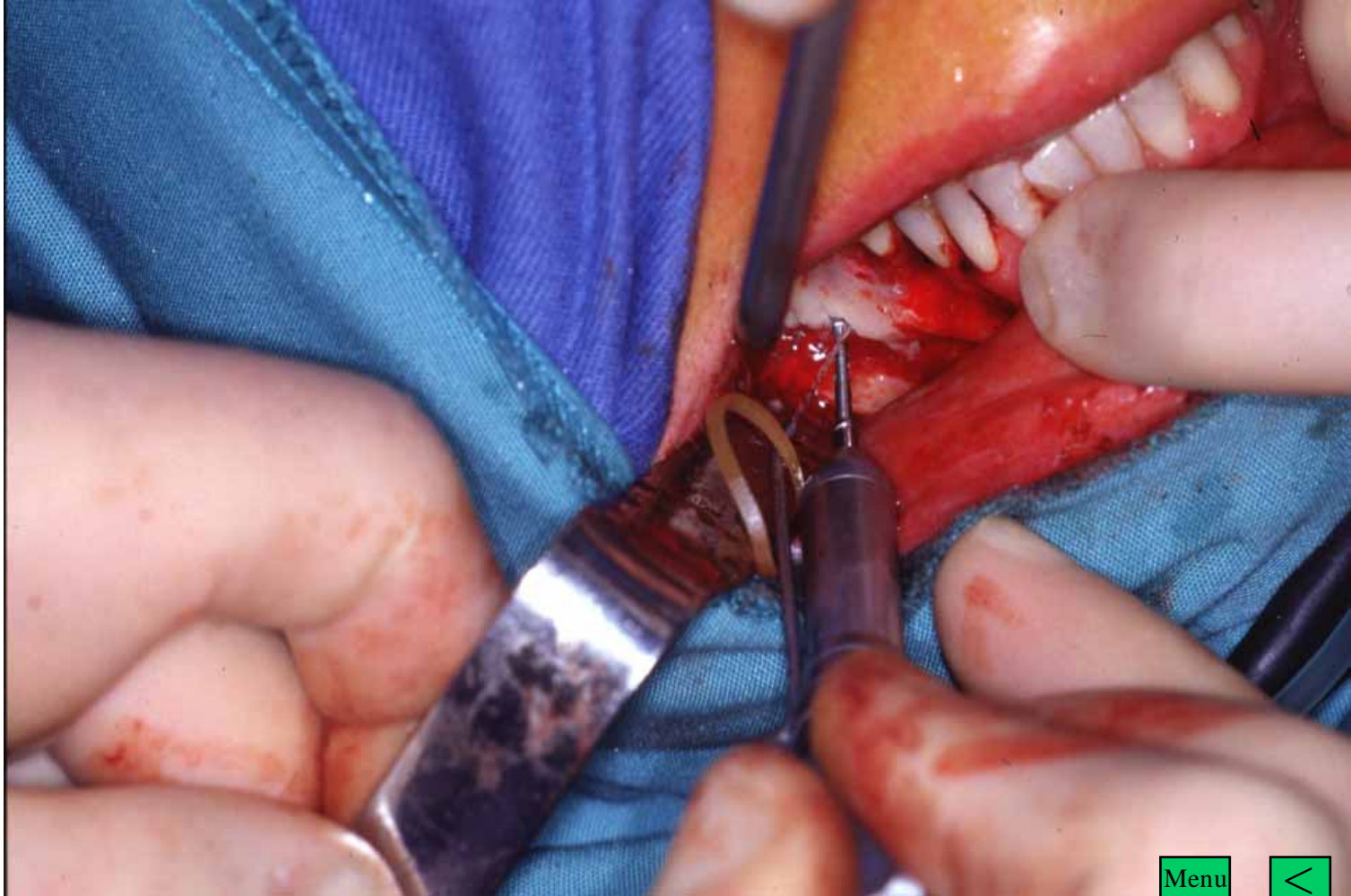

Menu





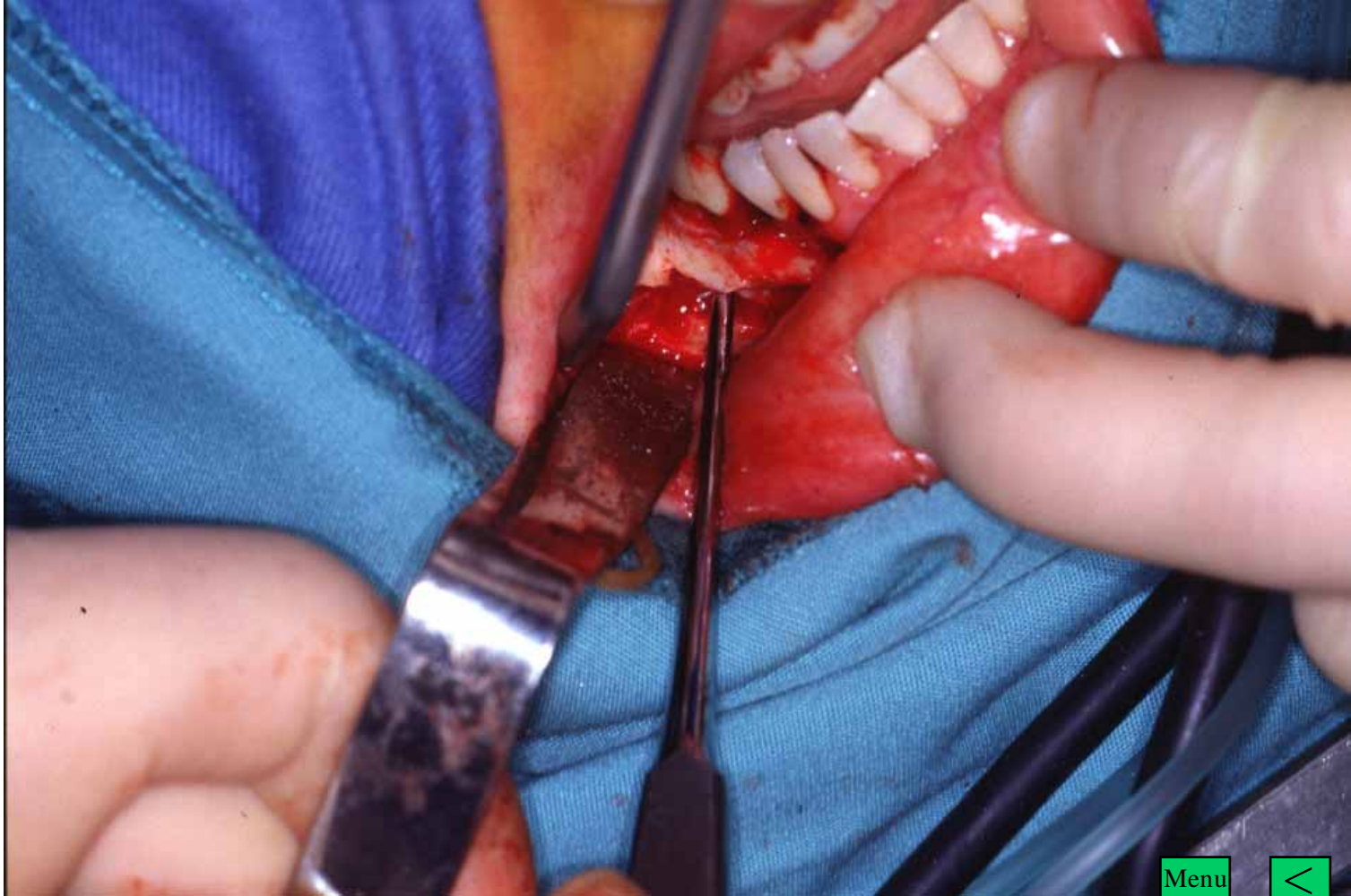

Menu





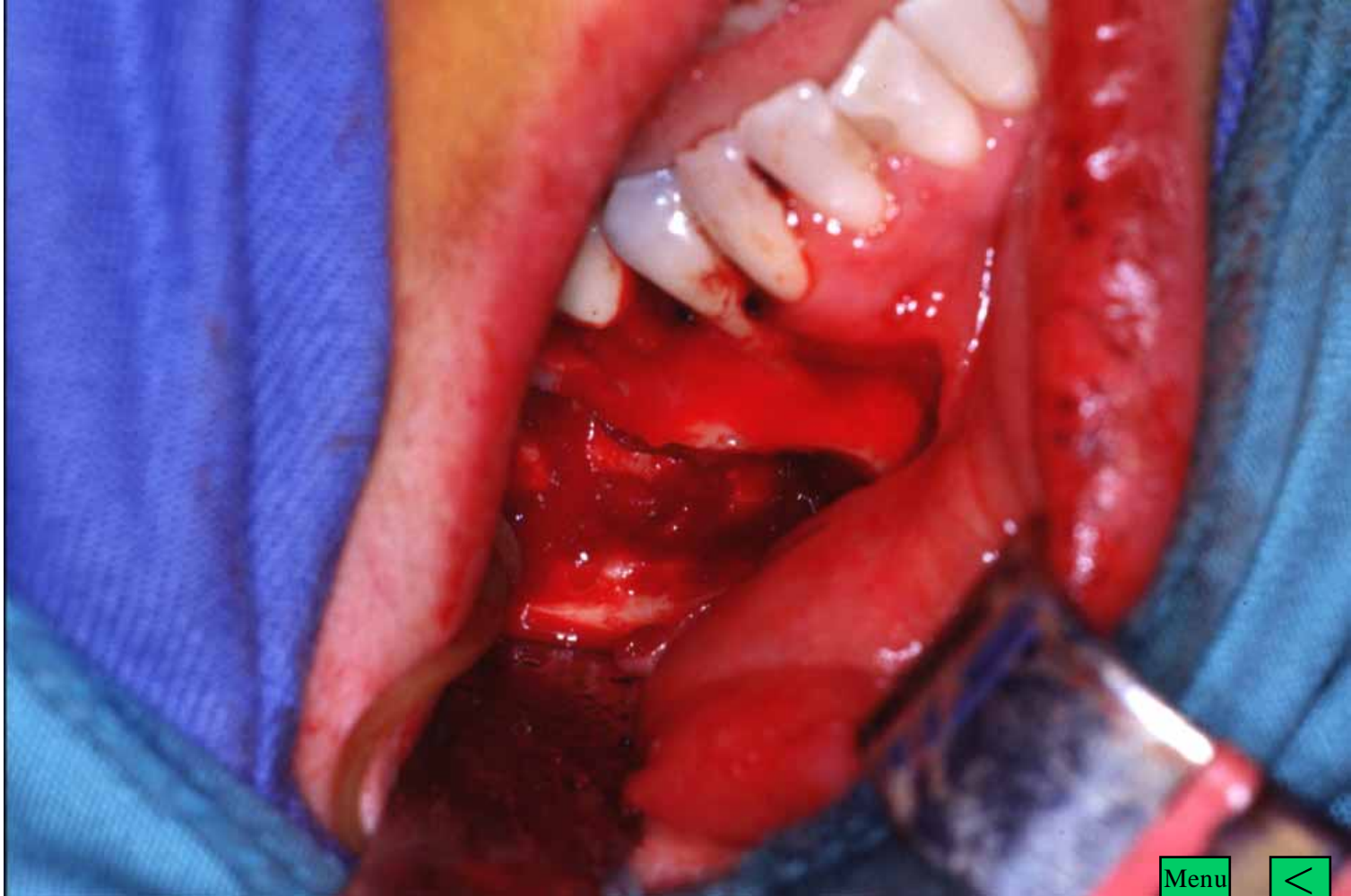

Menu





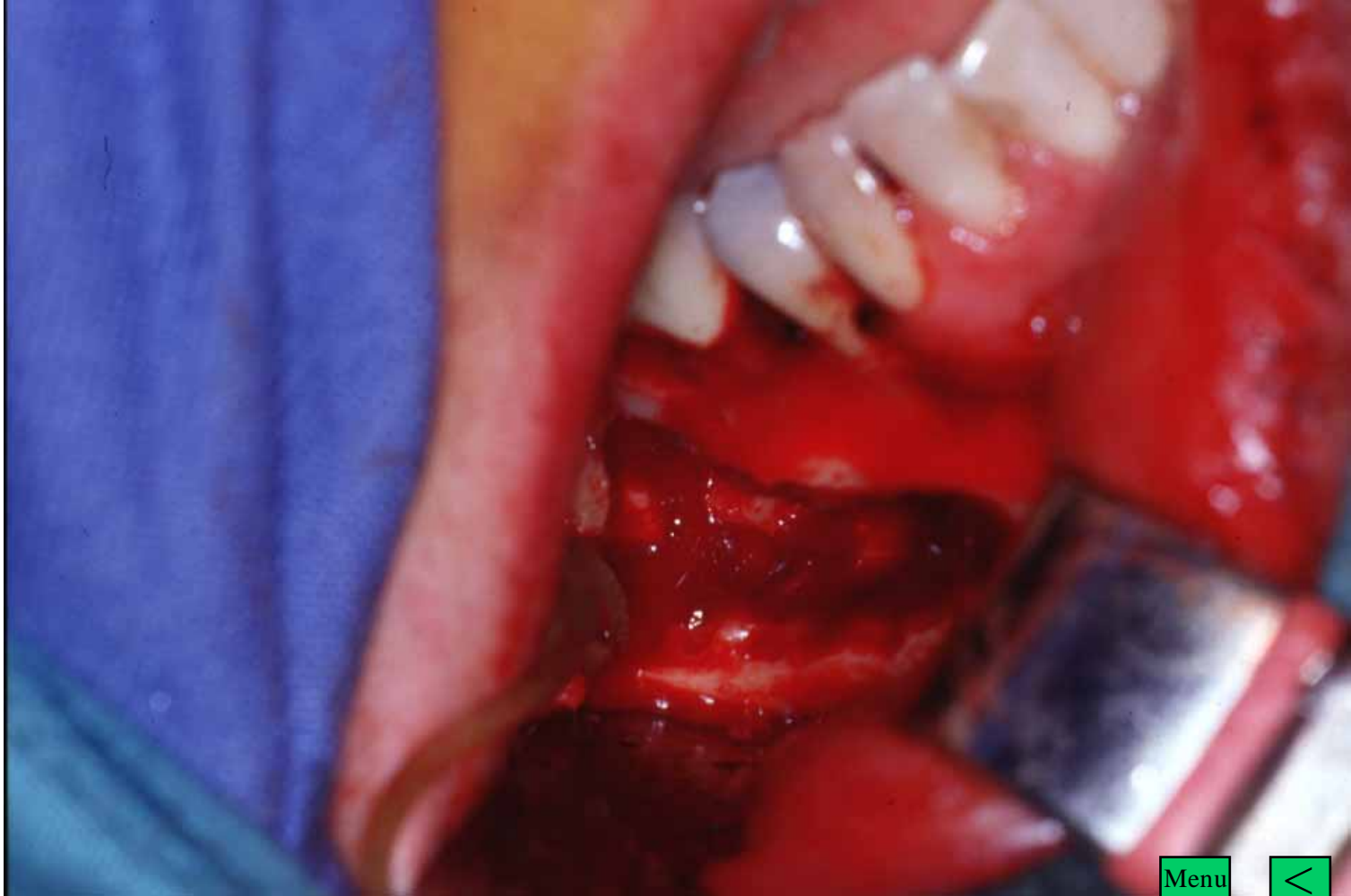

Menu





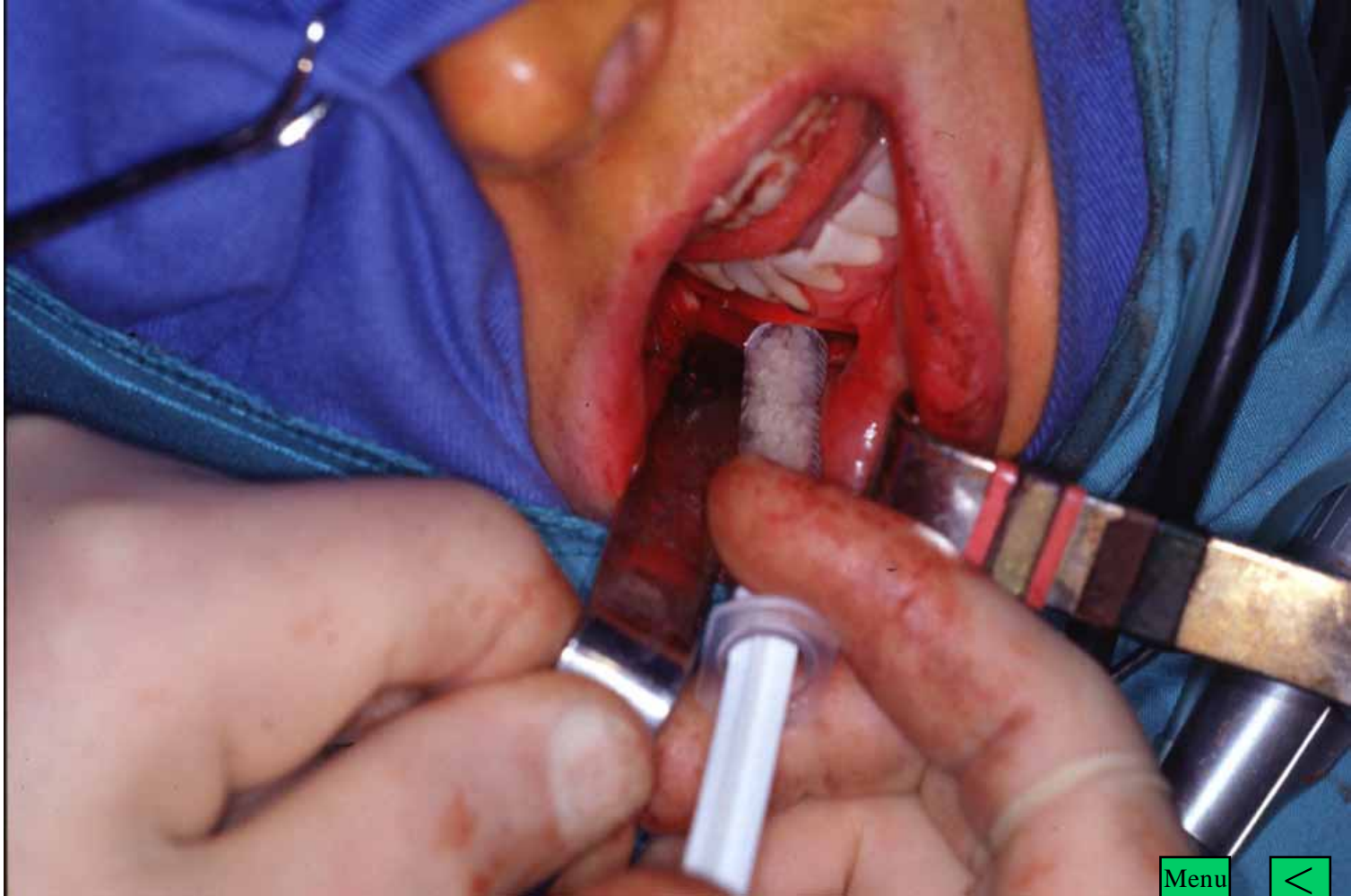

Menu





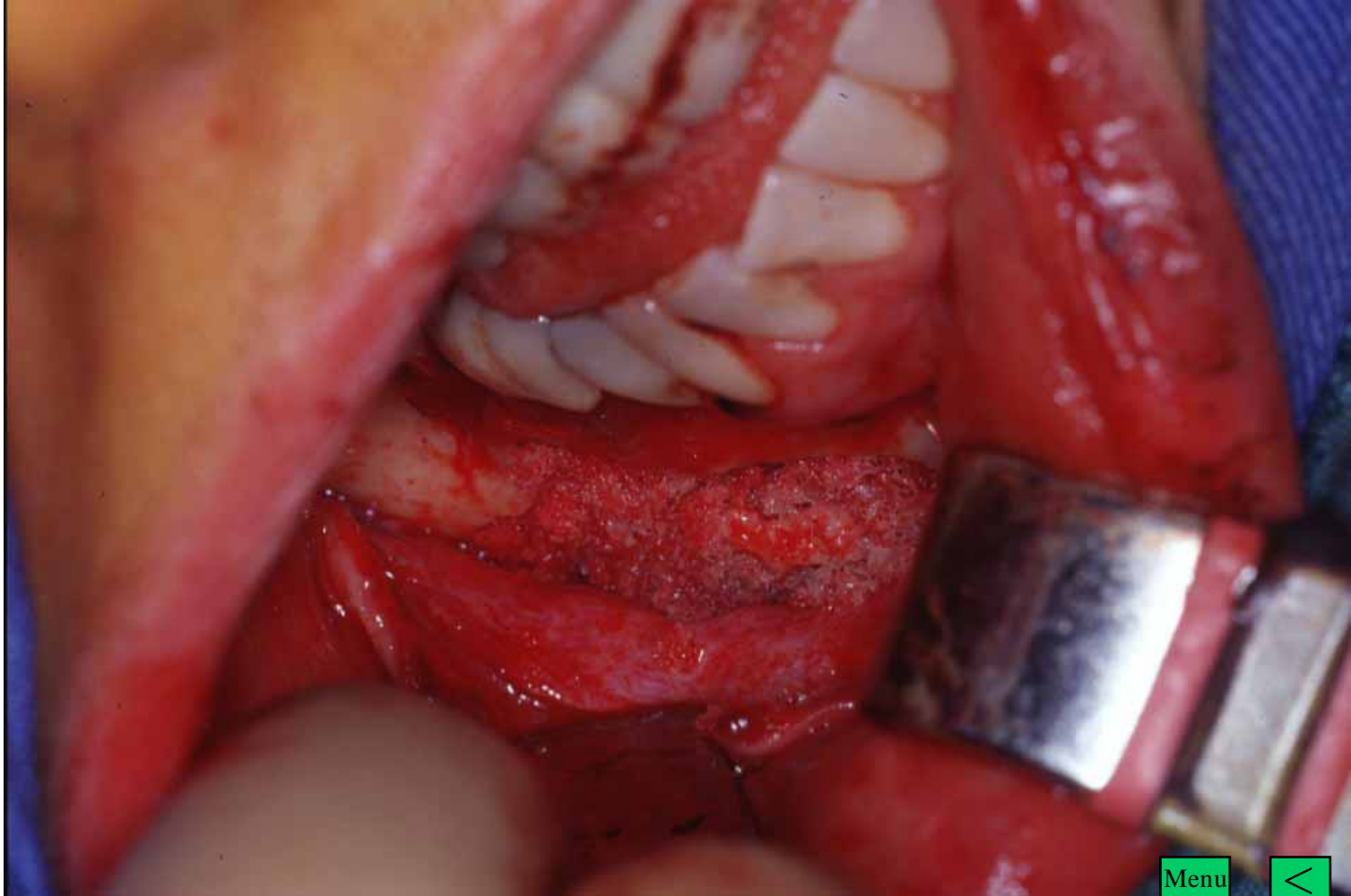

Menu





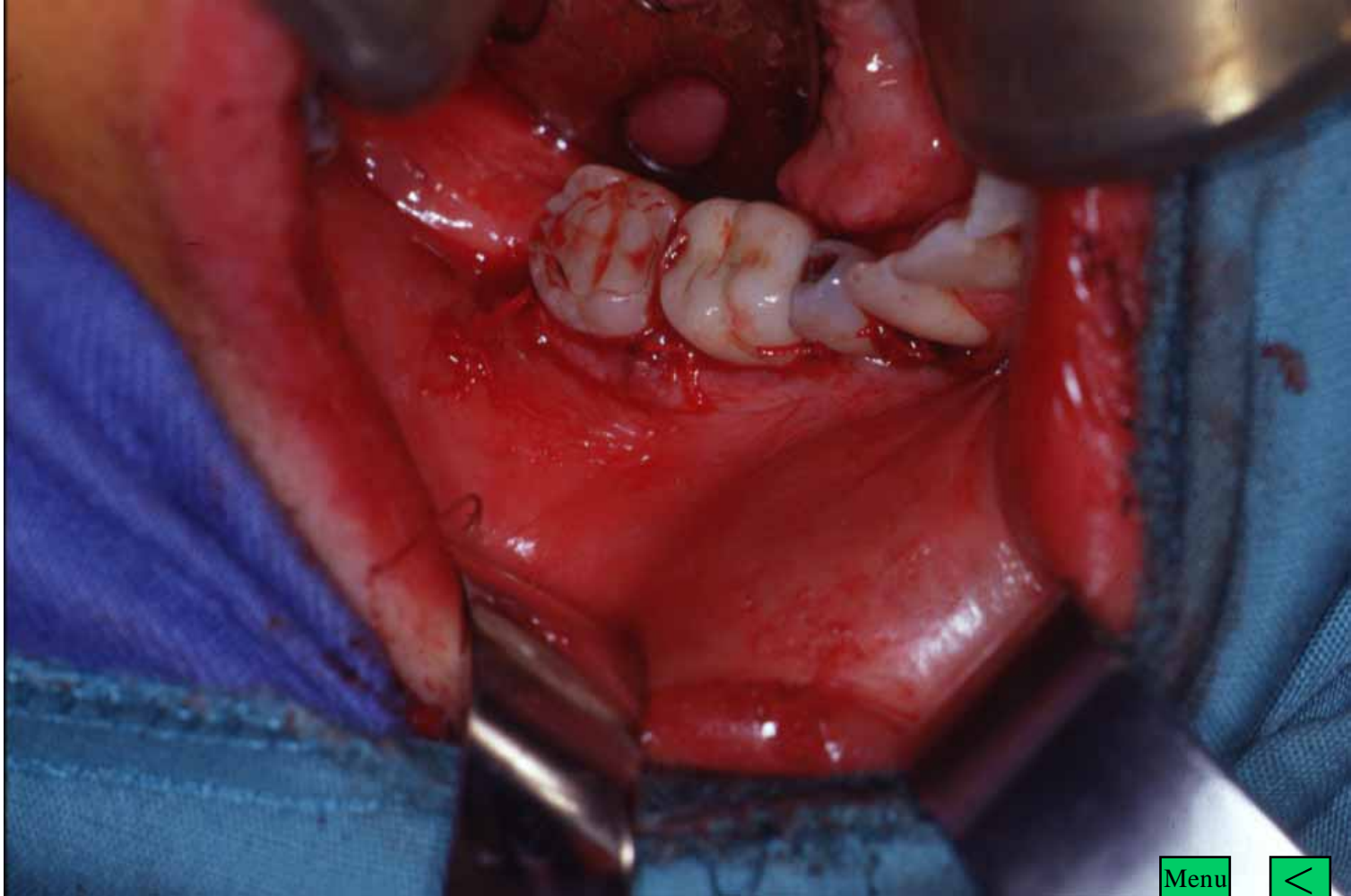

Menu





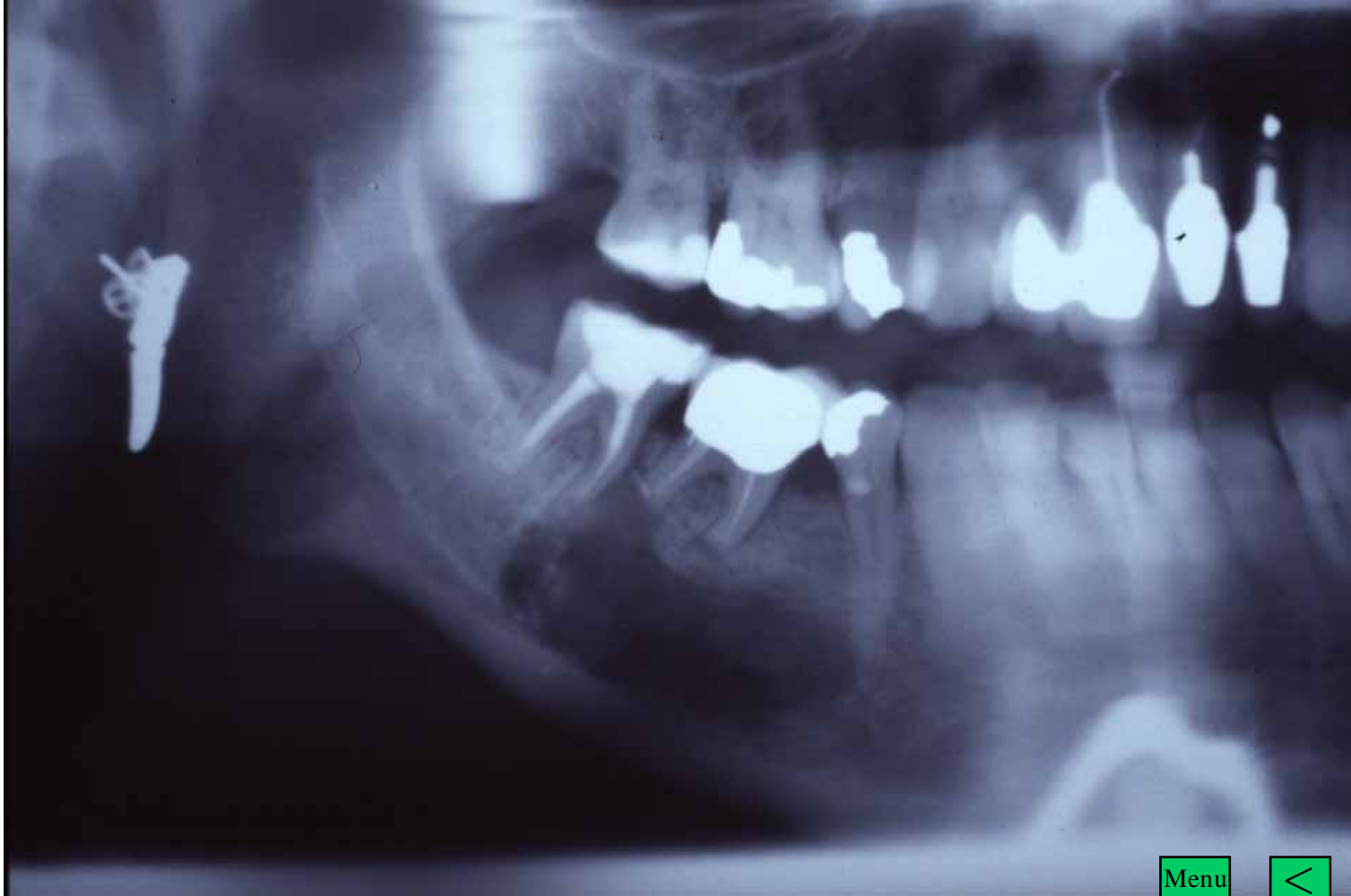

The End

Menu

