Sagittal Osteotomy & Nerve Repositioning

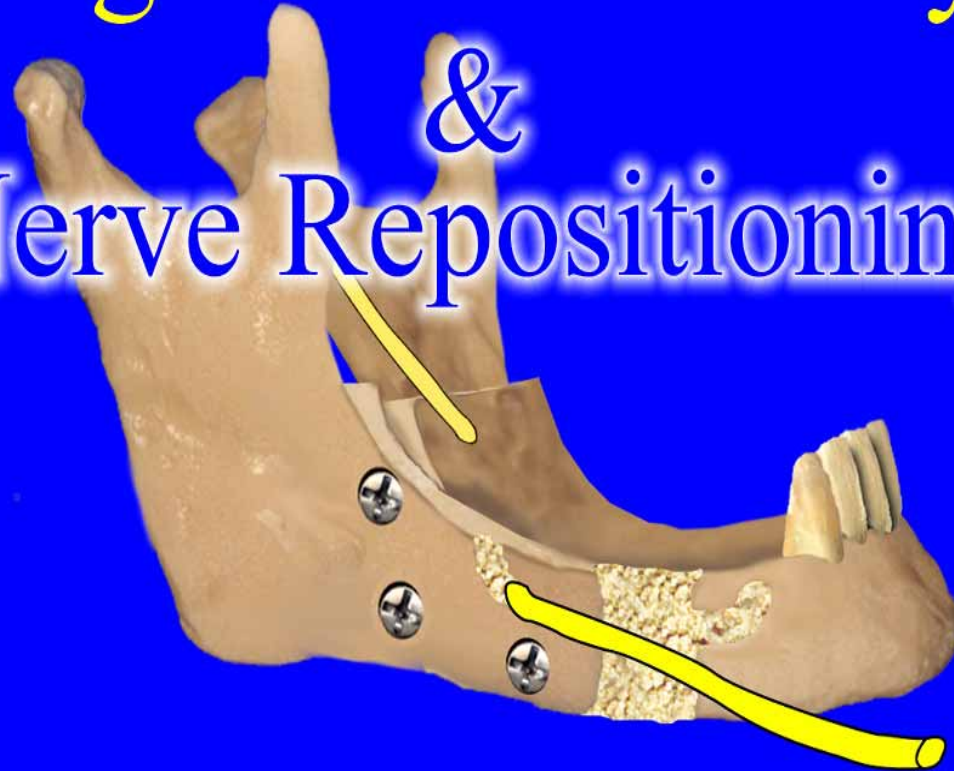

Menu

Crestal Cut



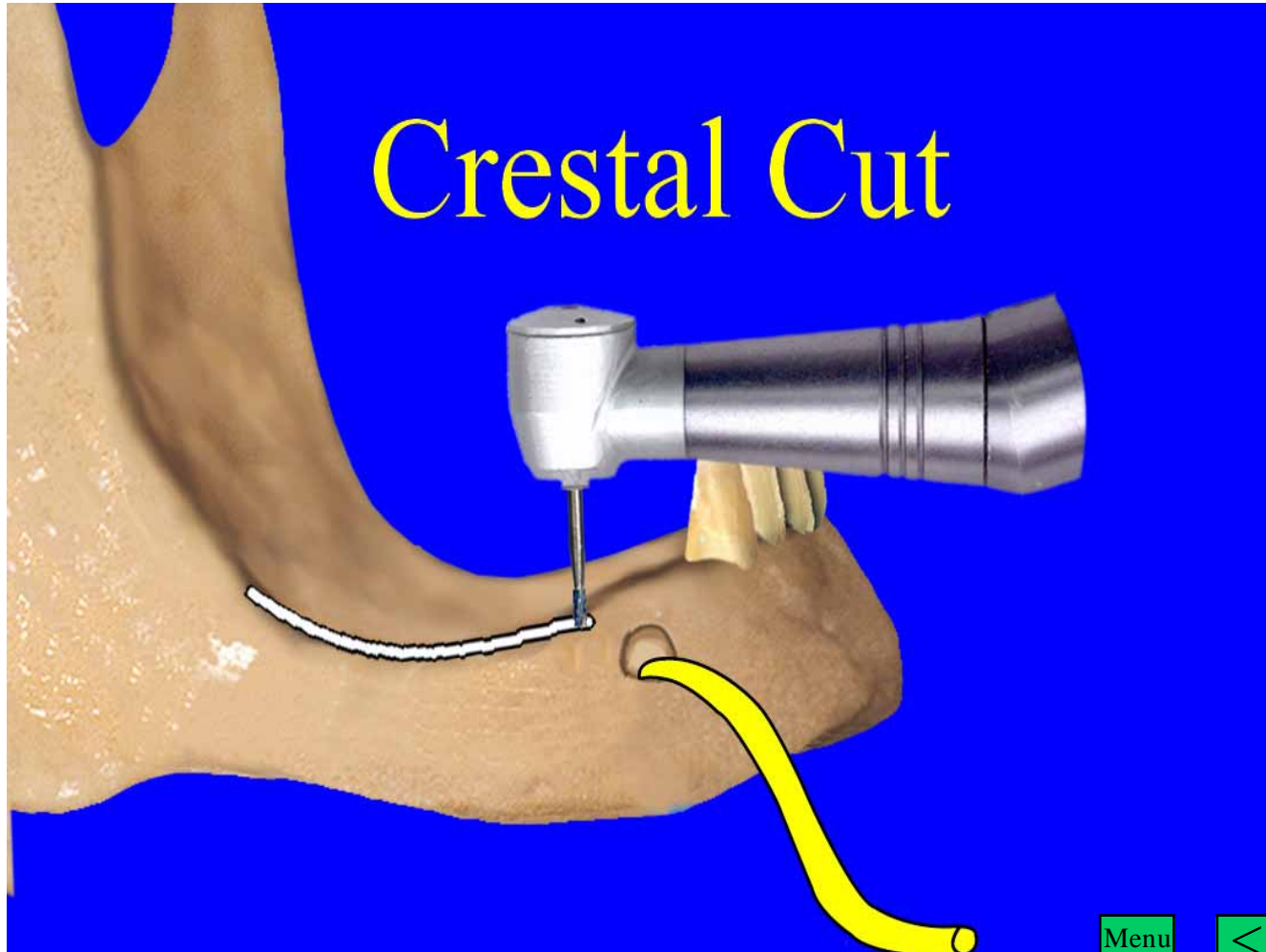

Lateral Cut



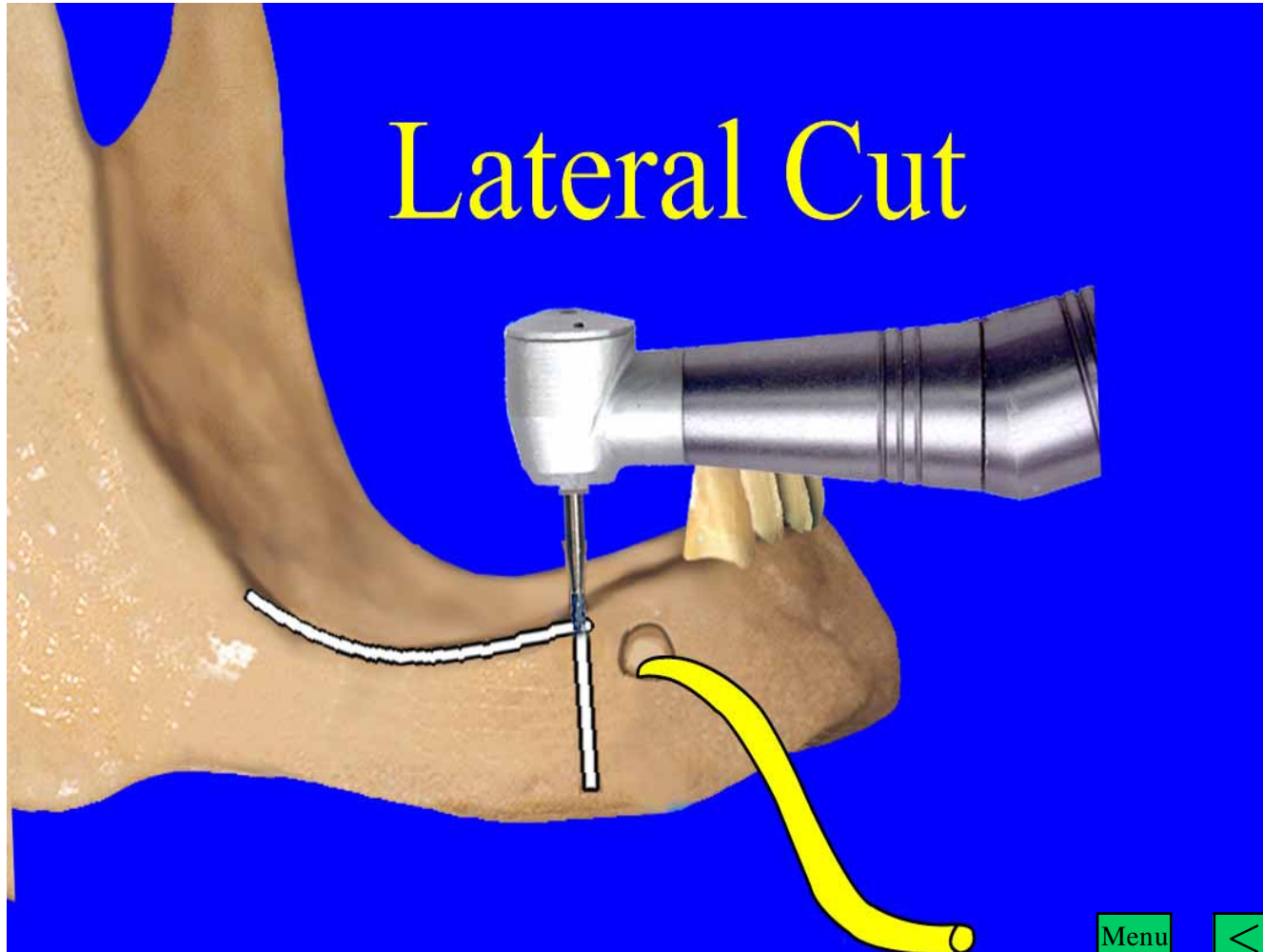

Sagittal Split



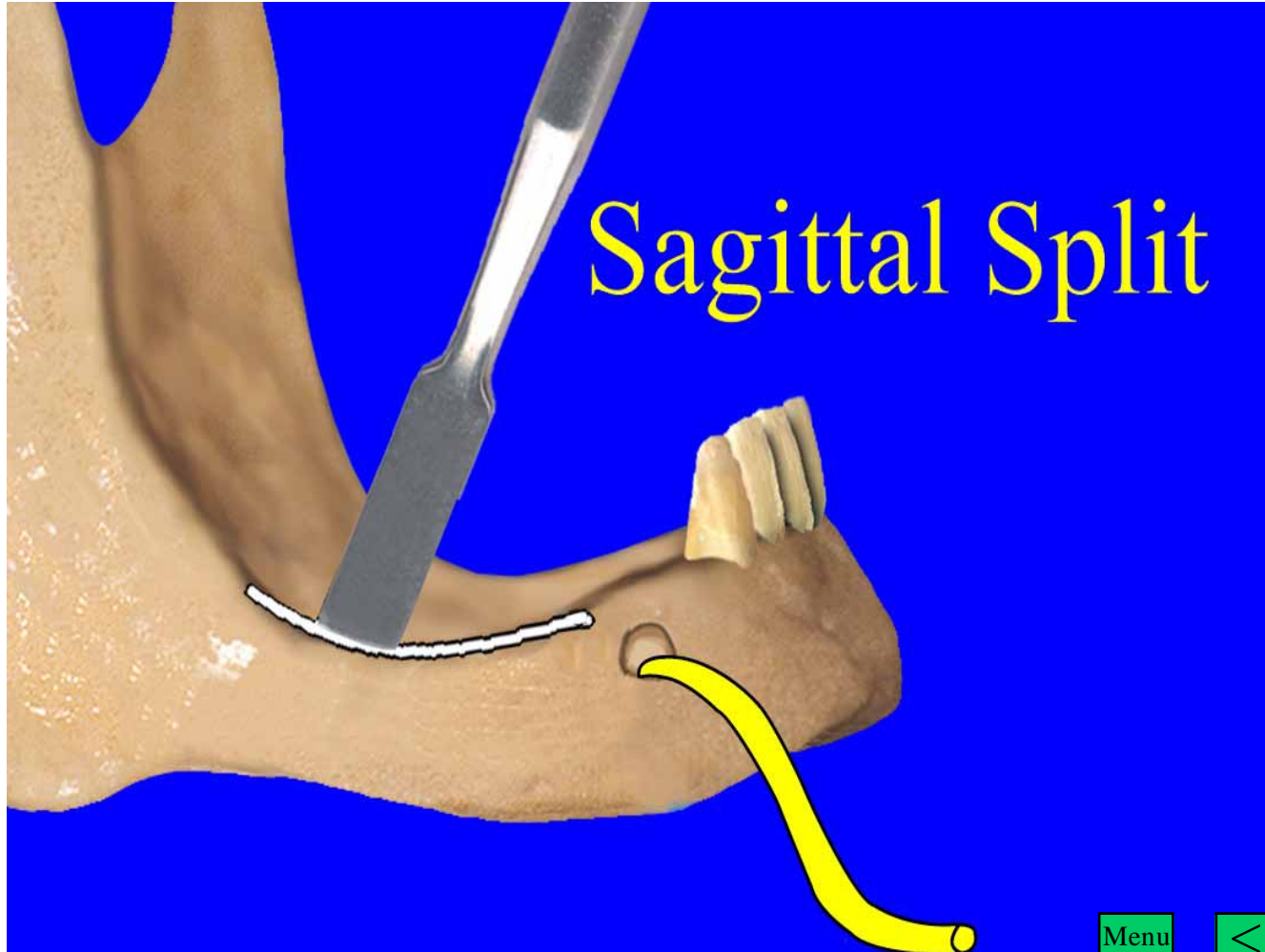

Canal Exposure



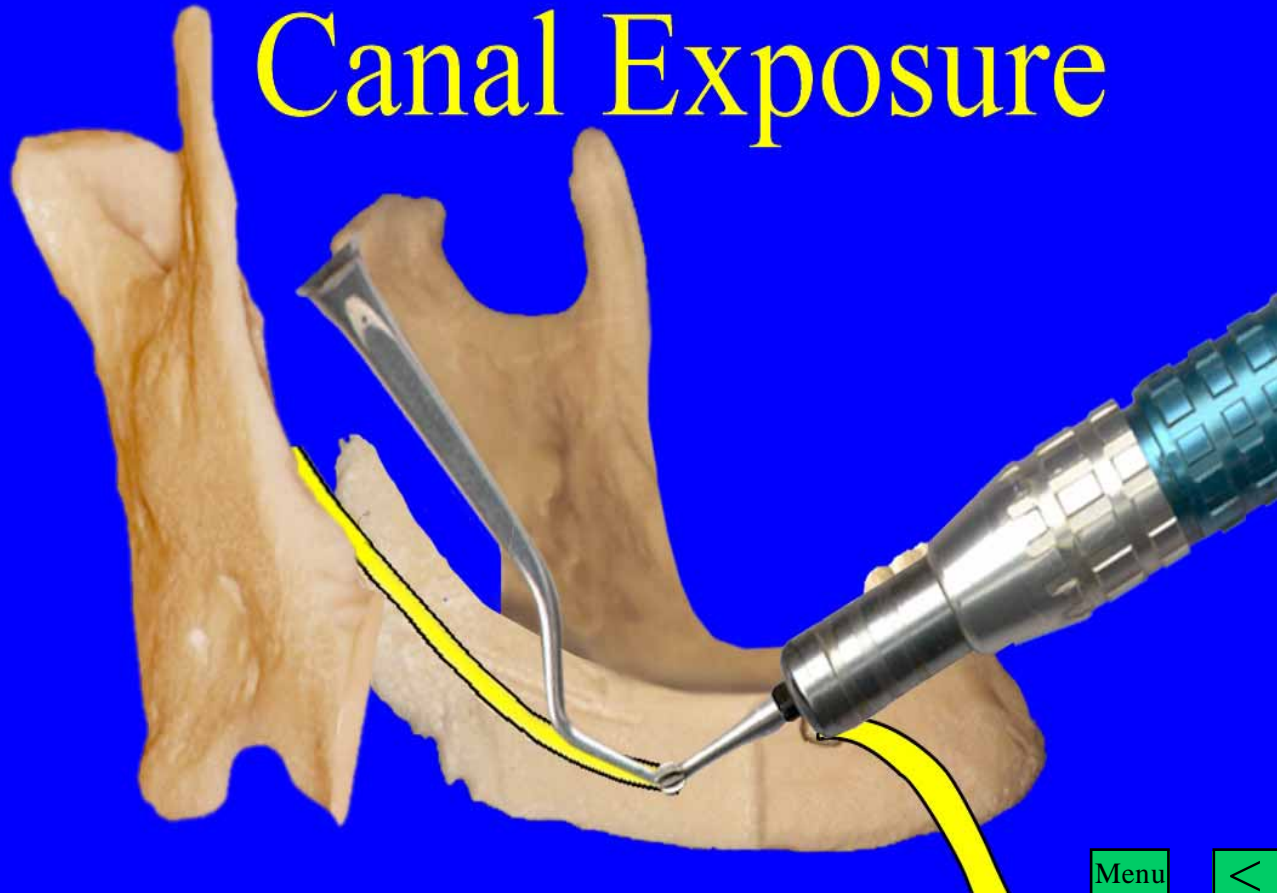

Menu

Doughnut Procedure

Alternative
Mental Nerve
Exposure



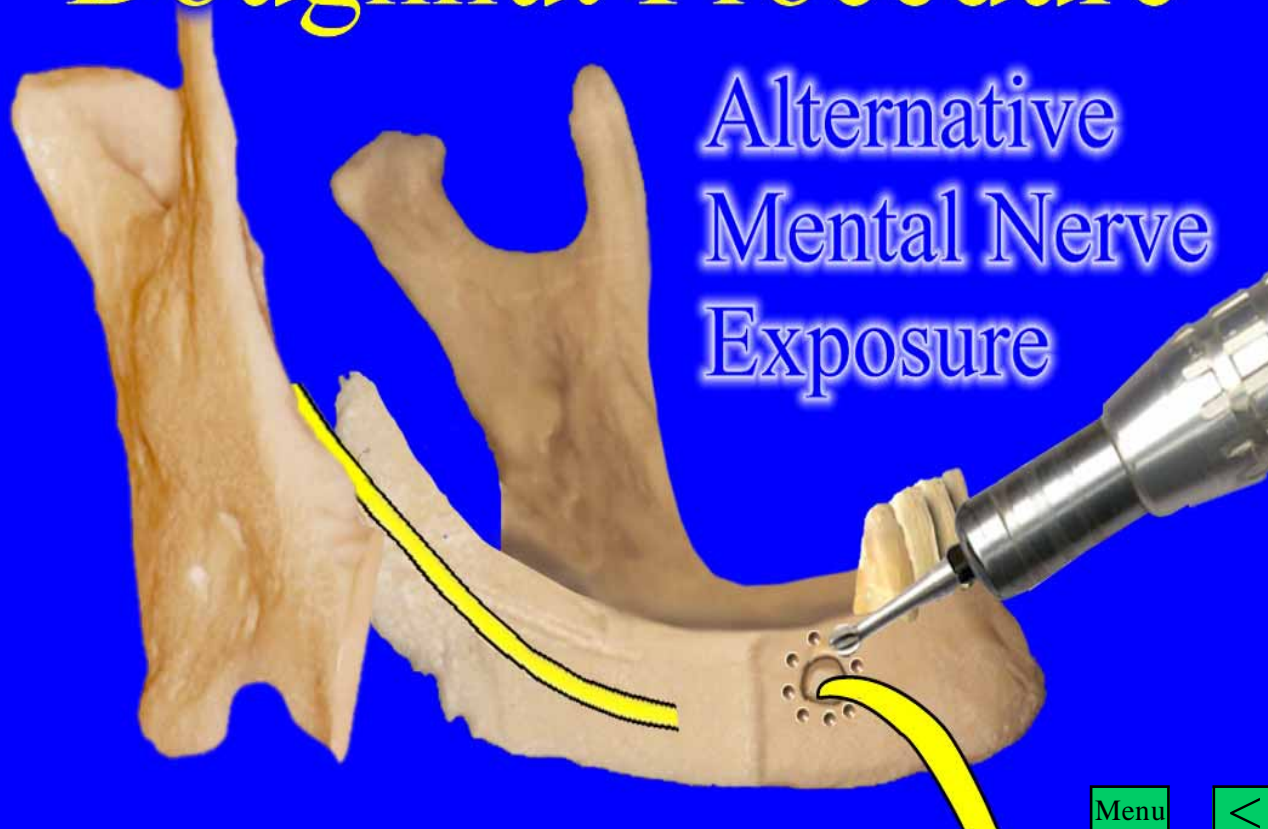

Doughnut Procedure



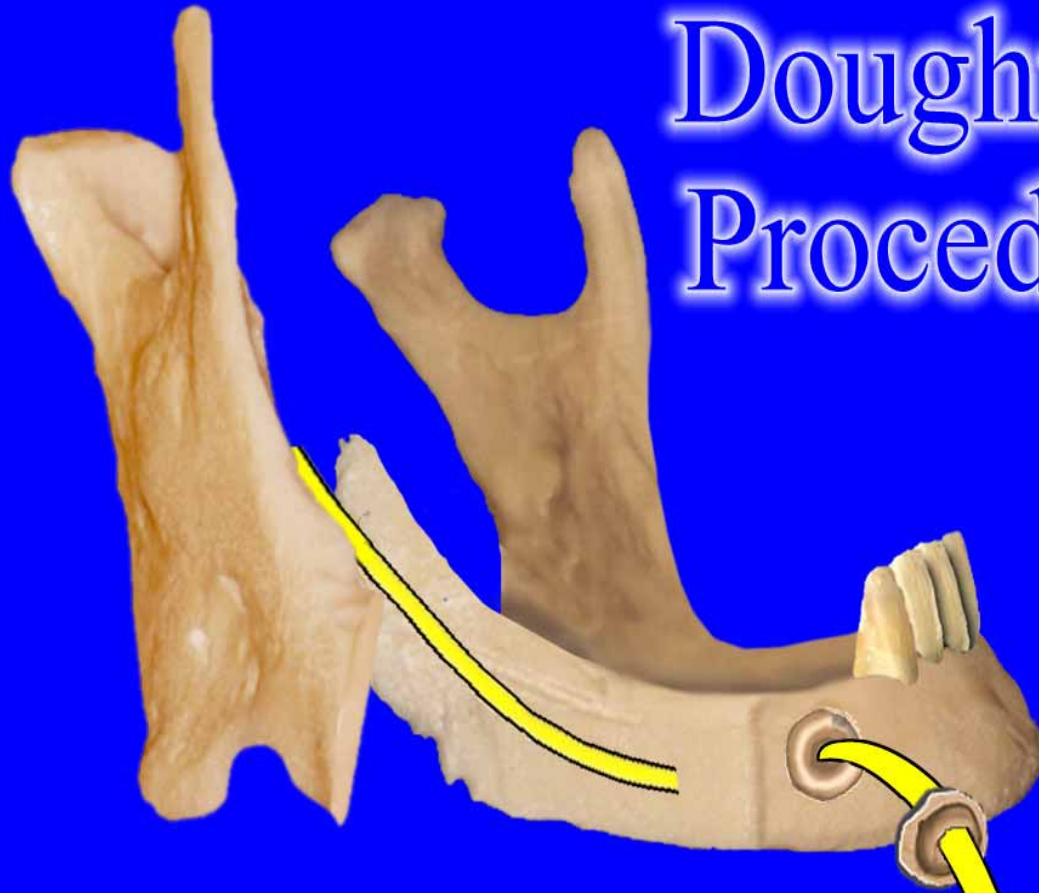

Menu



Bundle Exposed



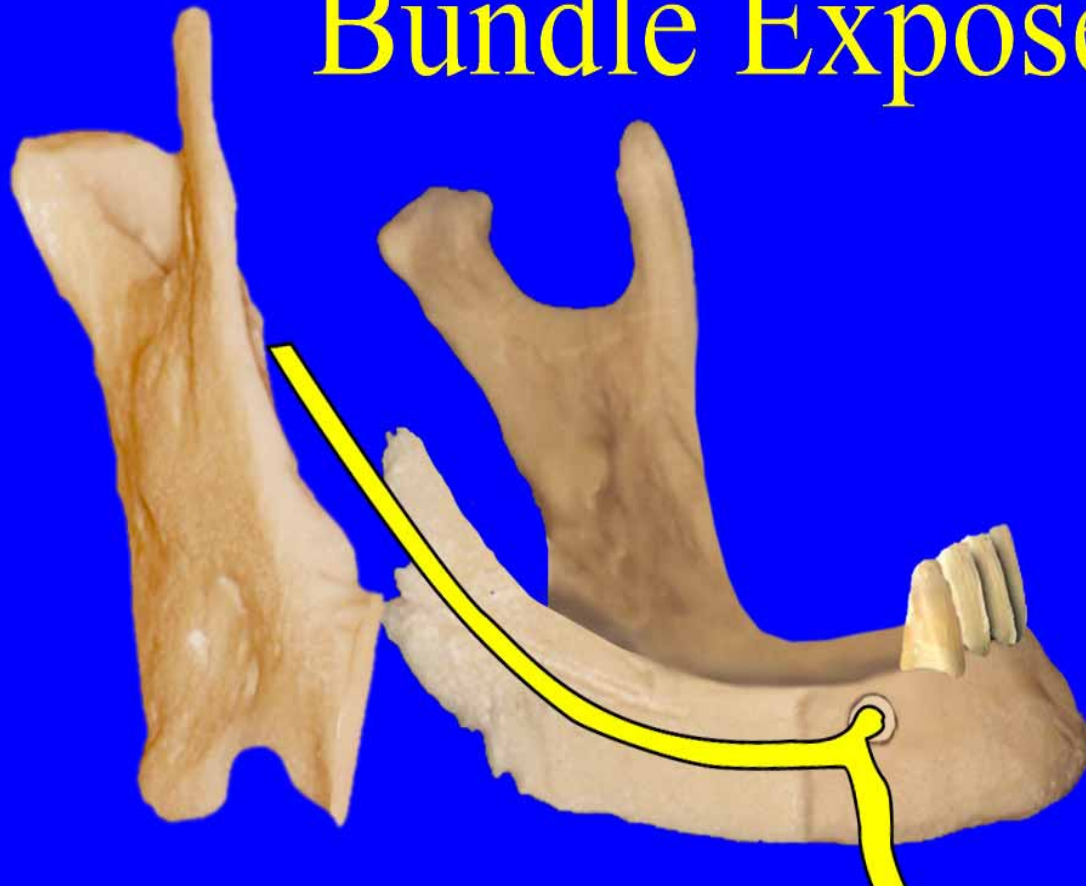

Menu



Cut Incisal Nerve



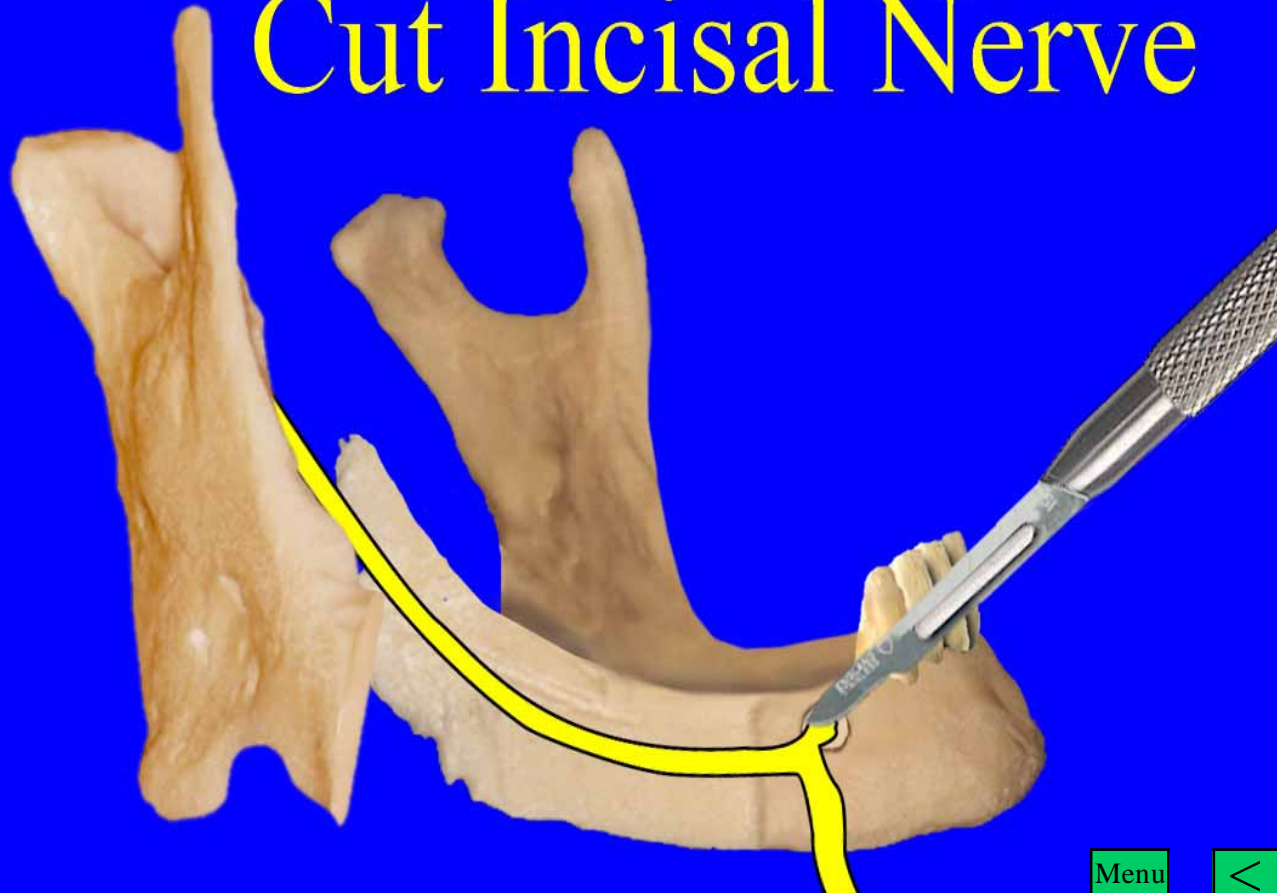

Menu



Bundle Removed



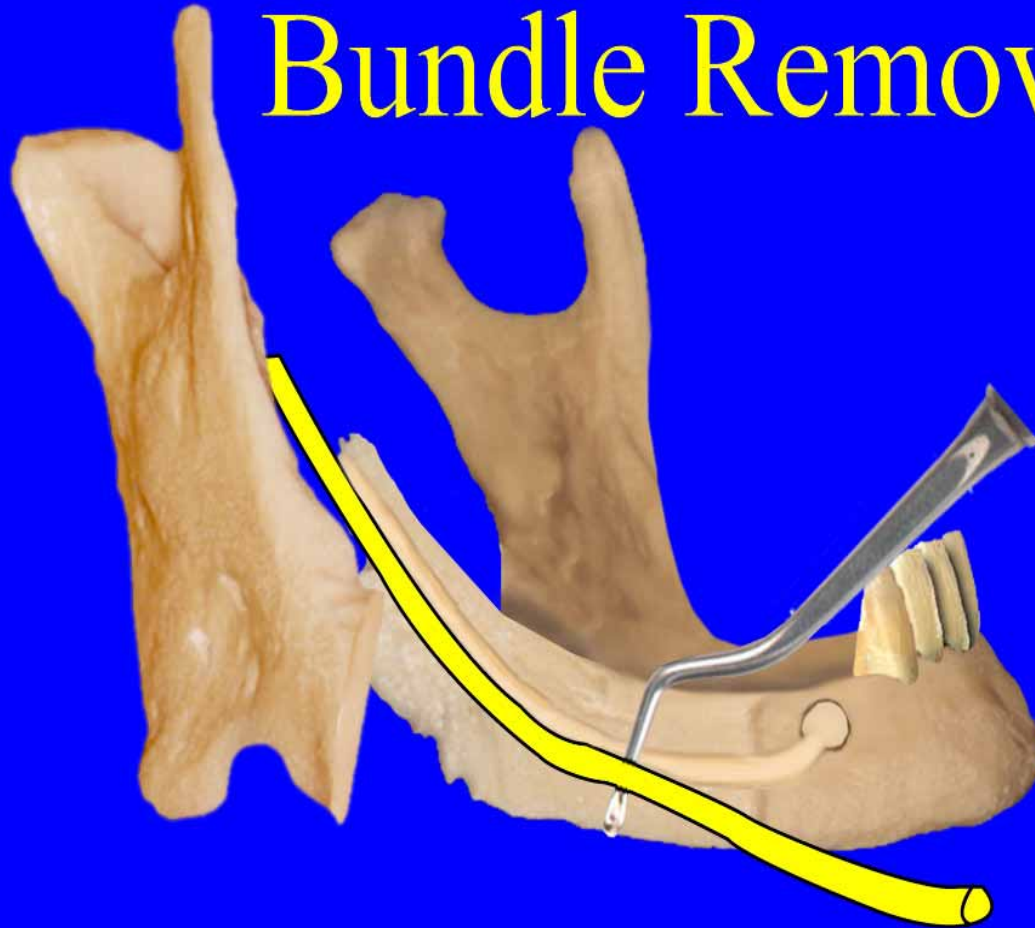

Menu



New Foramen



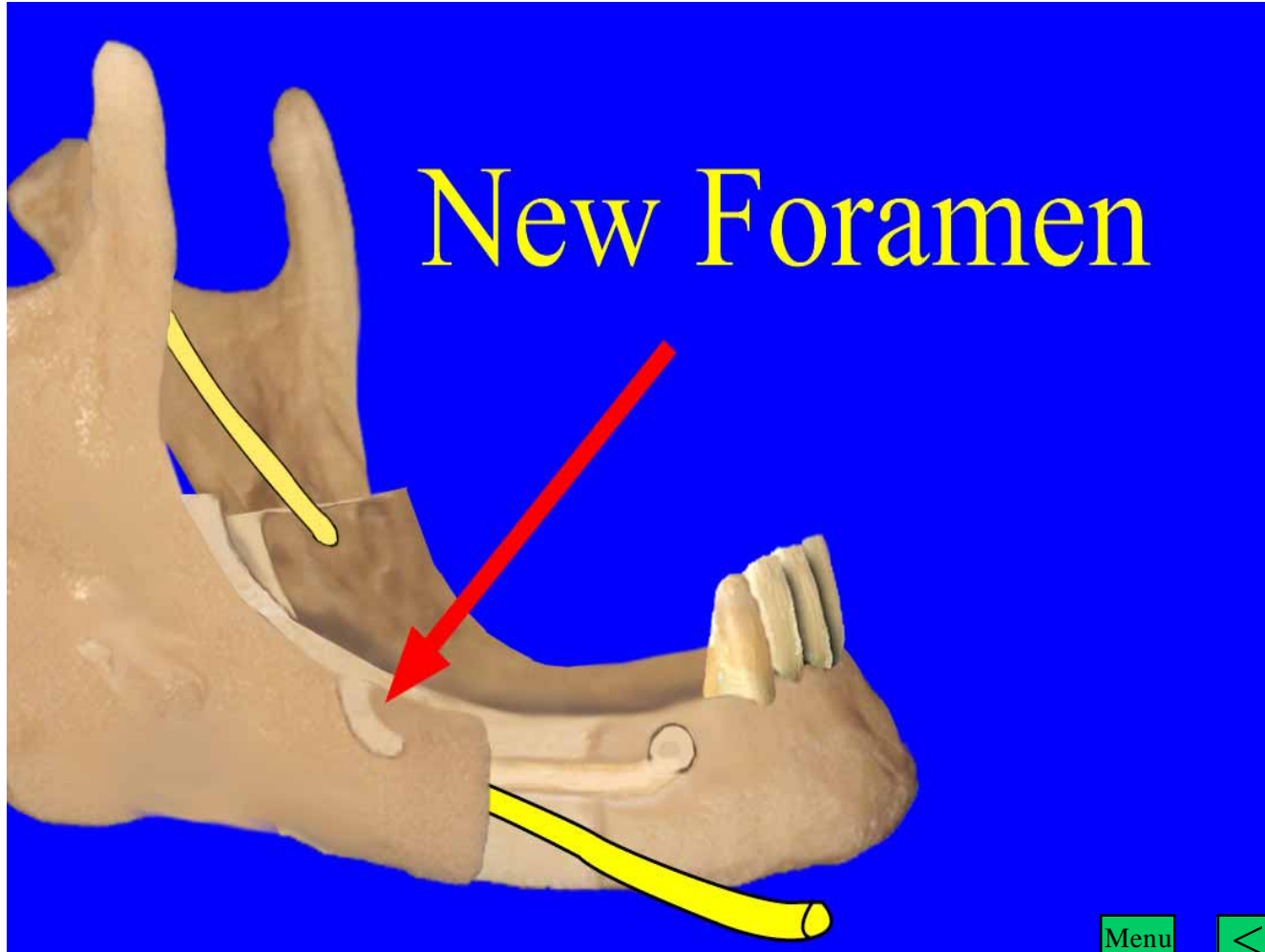

Menu



Bundle in New Foramen



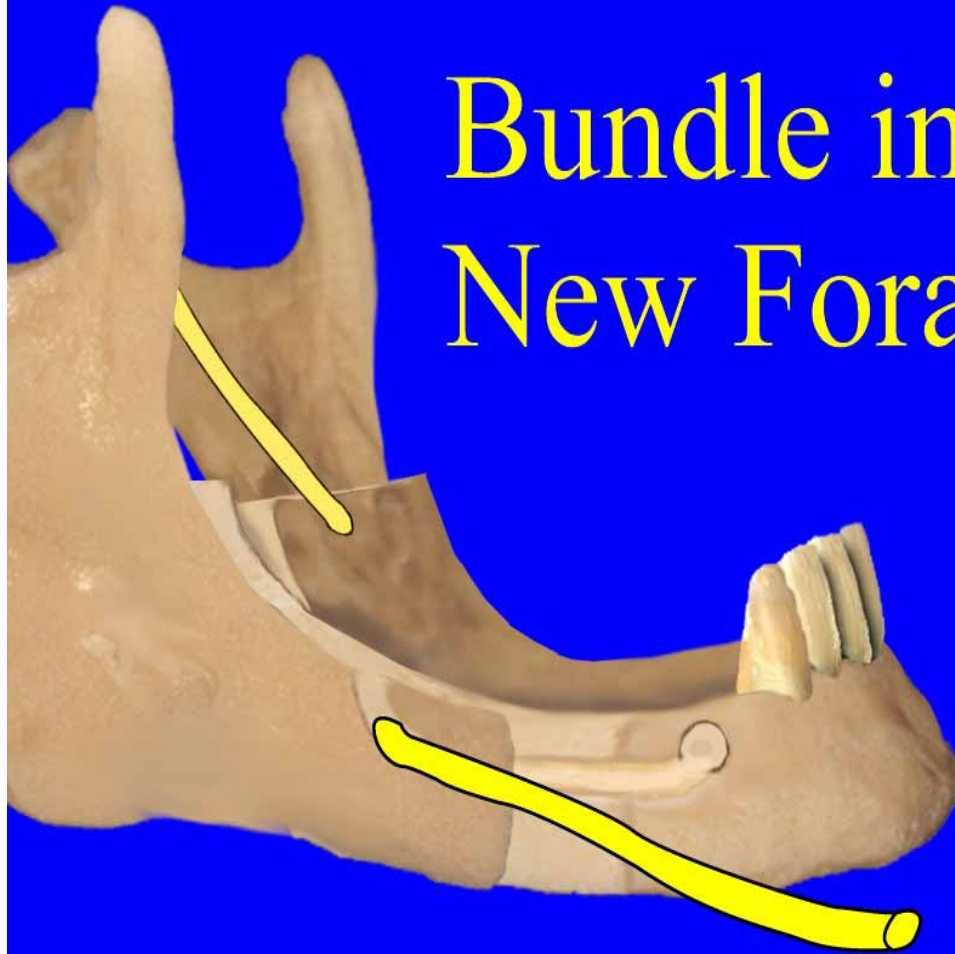

Menu



Irradiated Bone in Canal



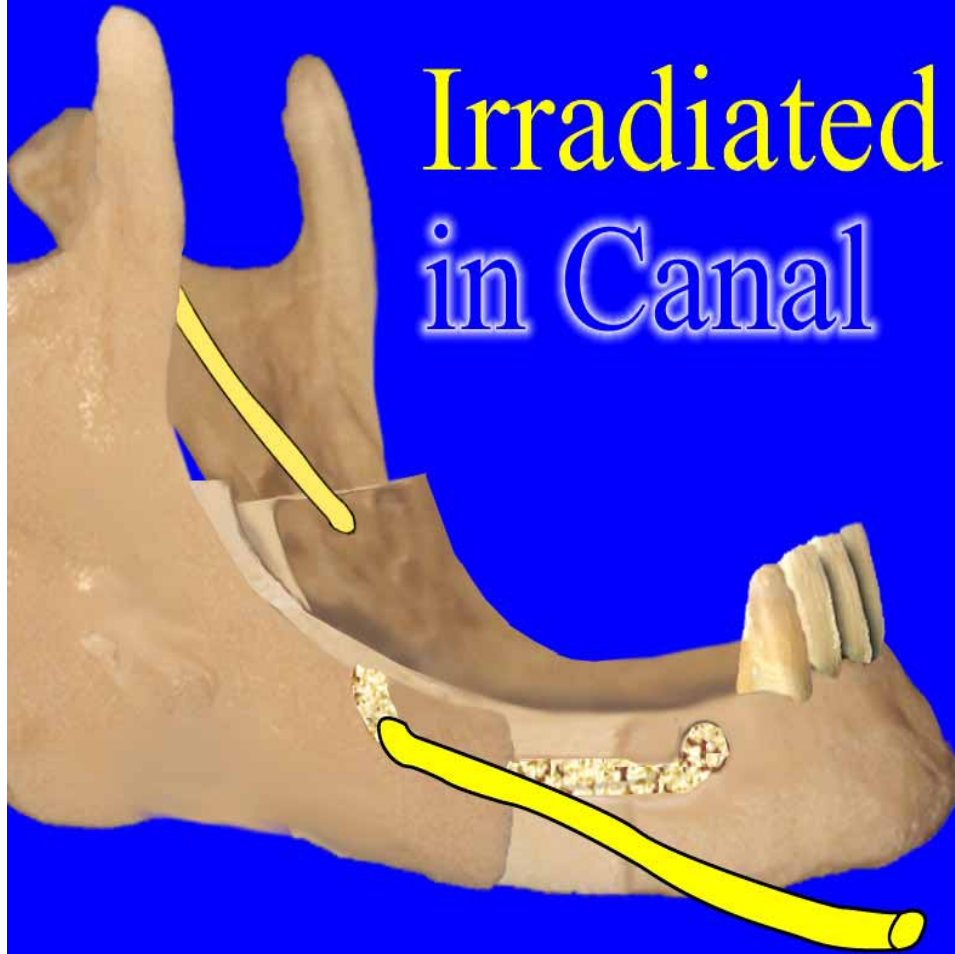

Menu



Bone Screws in place



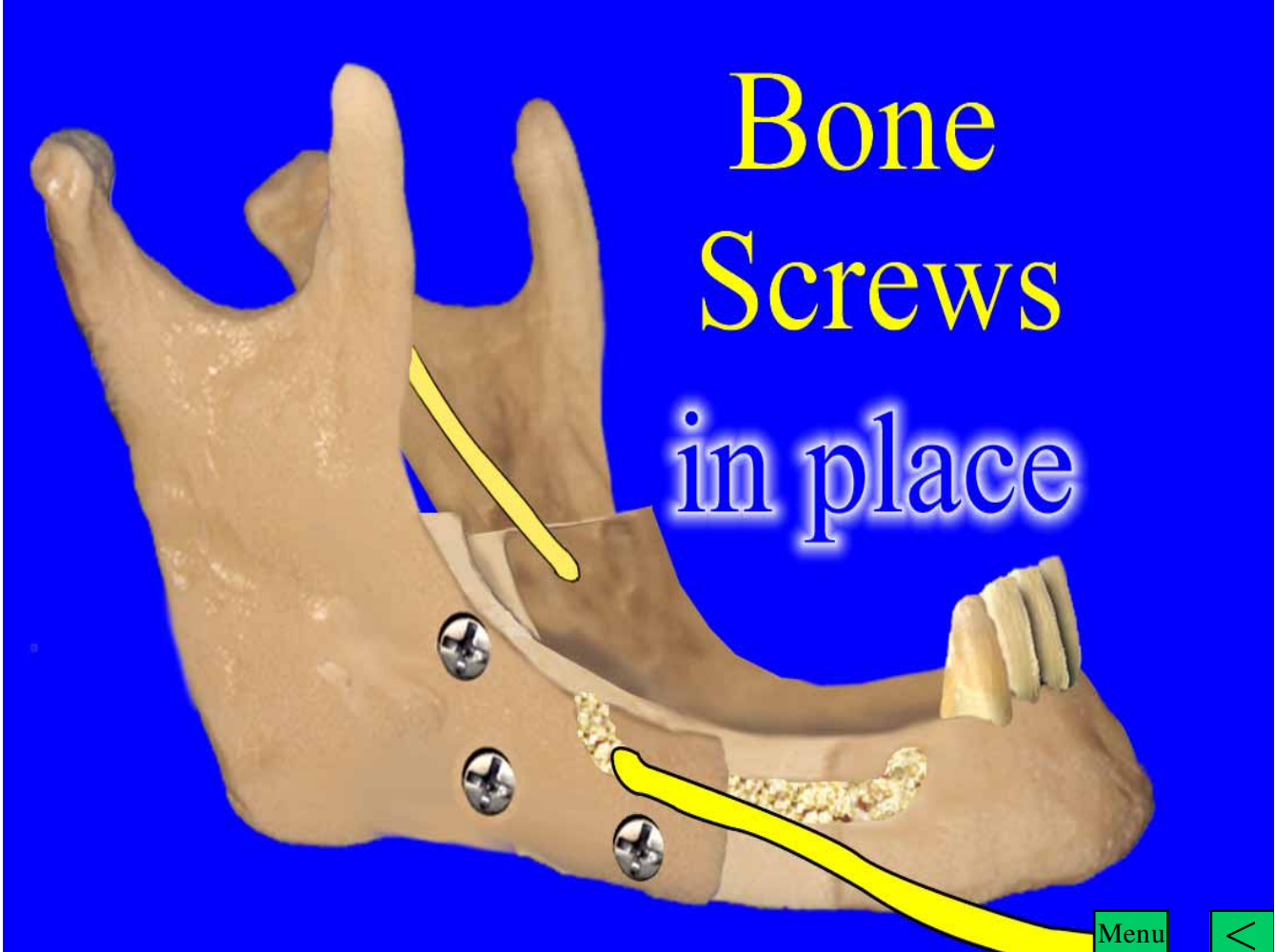

Irradiated Bone added



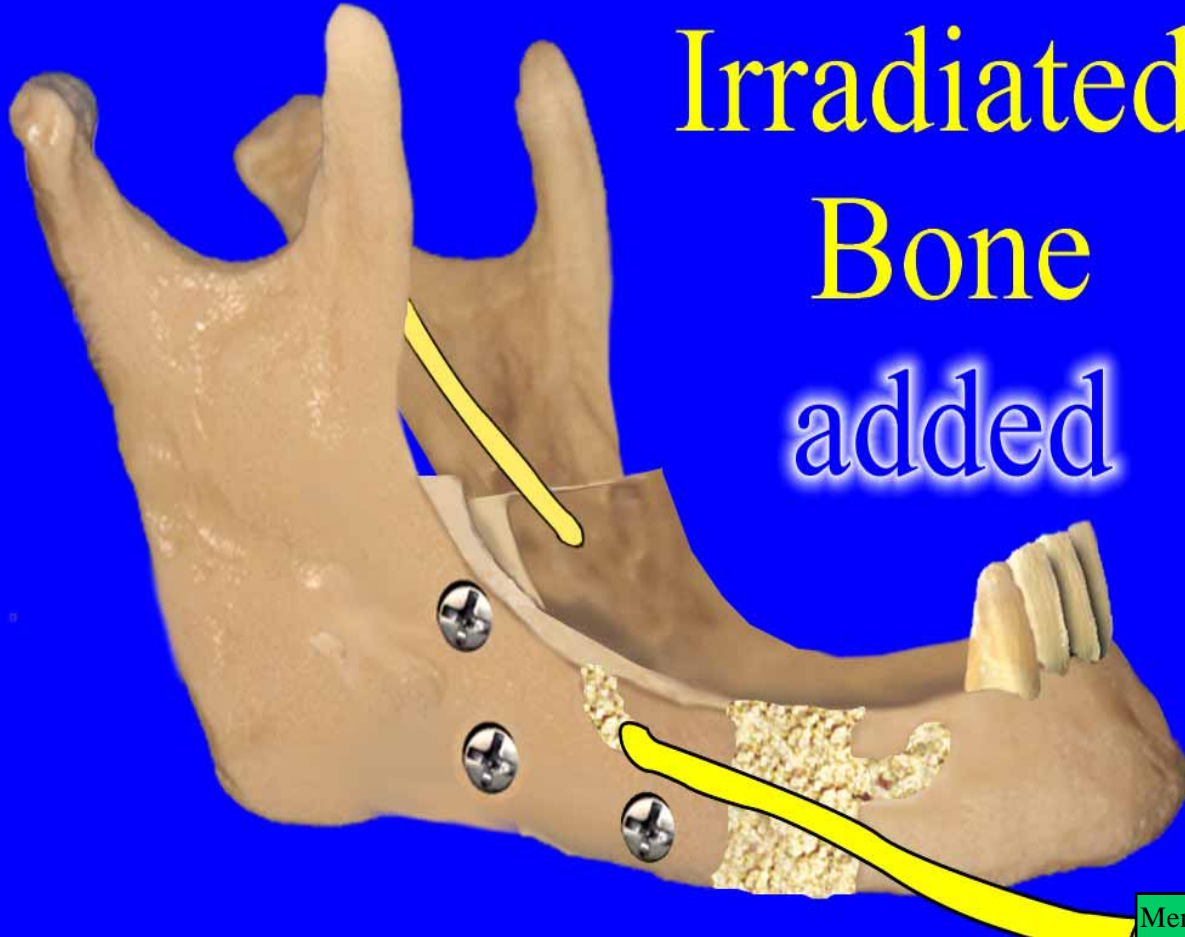

Menu



The End

Menu

