

Ramus Blade Placement



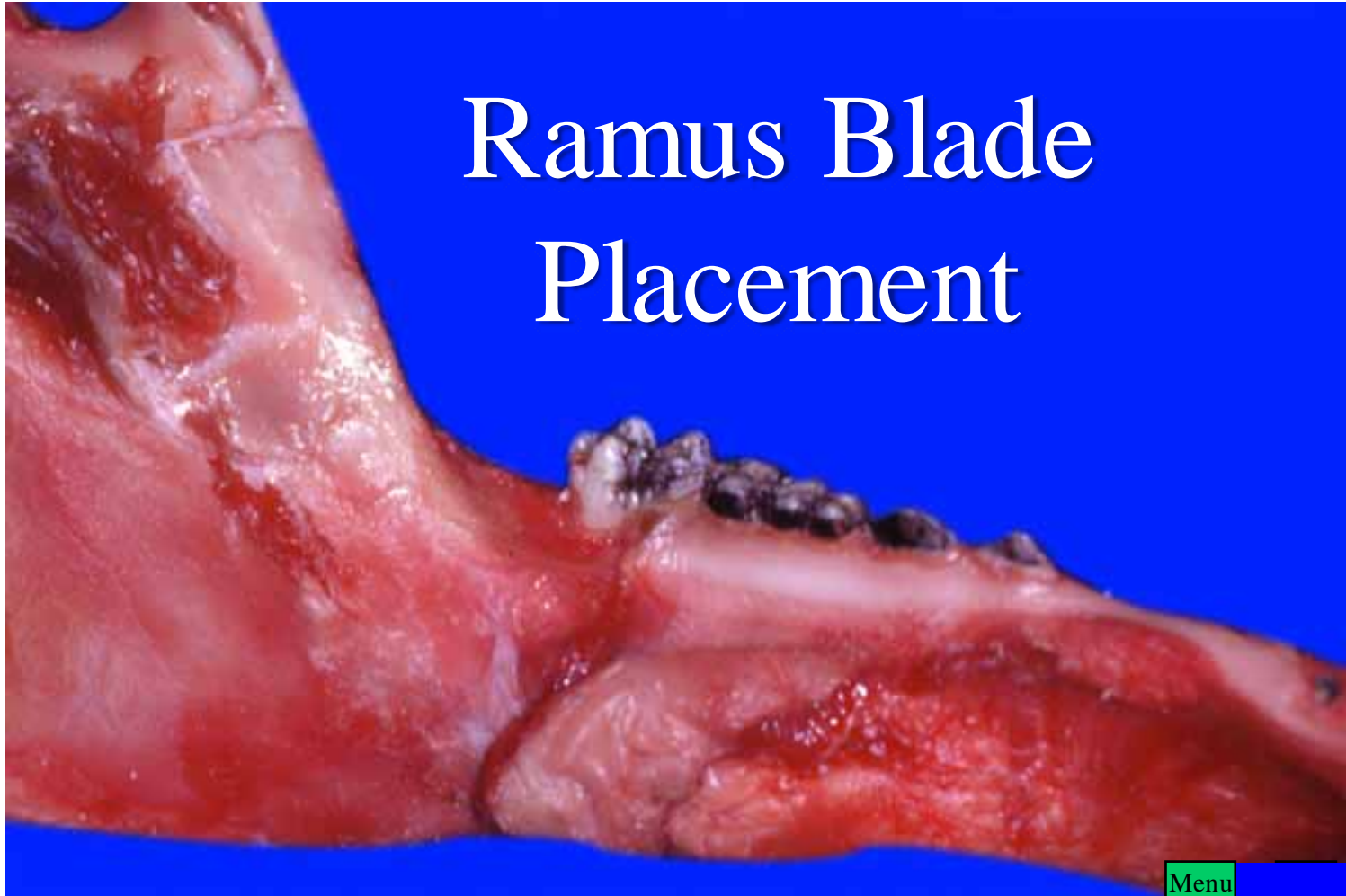

Menu

An anatomical photograph of a human mandible (lower jawbone) showing the teeth and surrounding soft tissue. The image is partially obscured by a blue rectangular overlay on the right side, which contains white text. The text reads: "Remove Last Molar Tooth before commencing".

Remove Last Molar
Tooth before
commencing

Menu





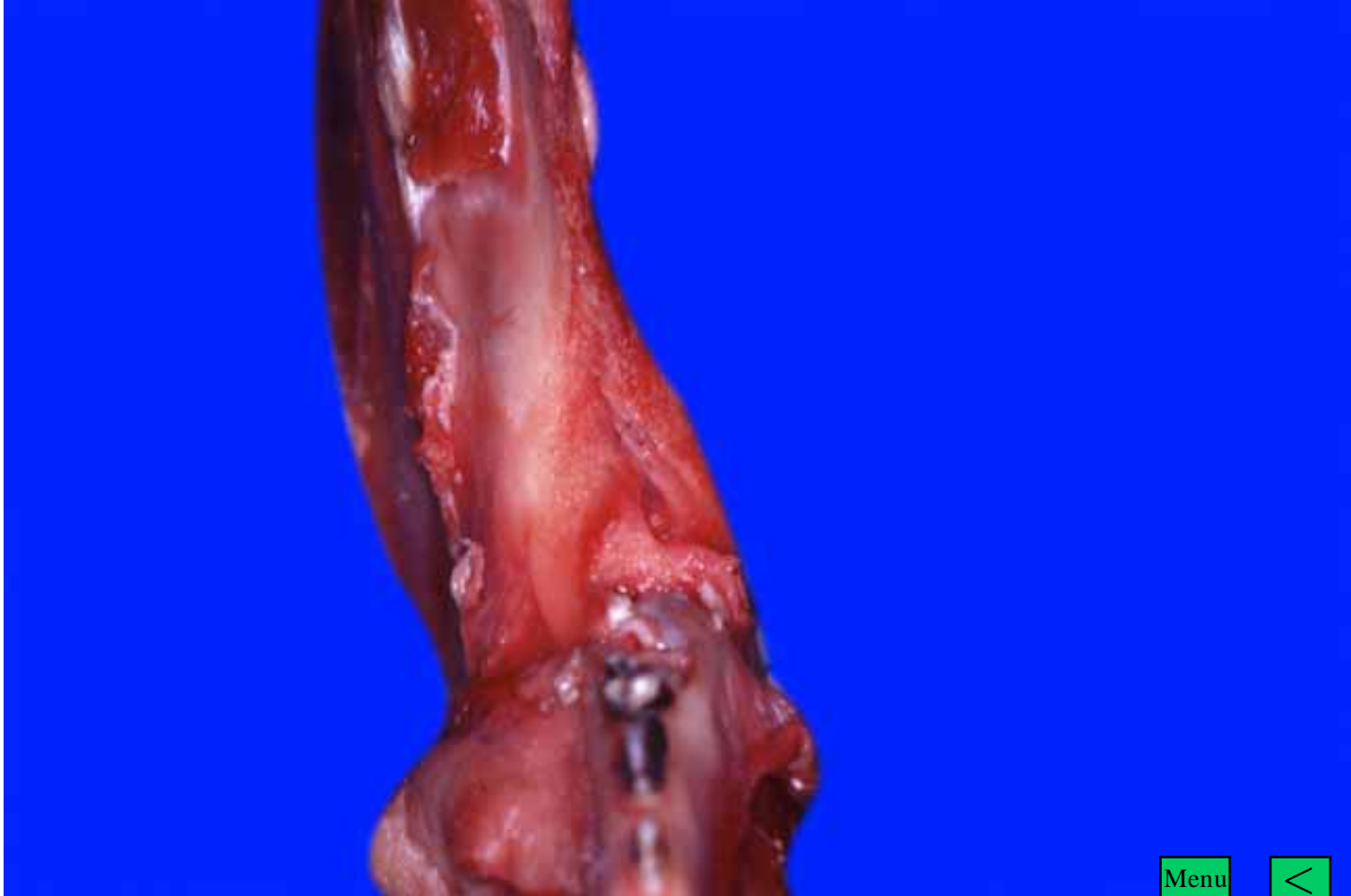

Menu





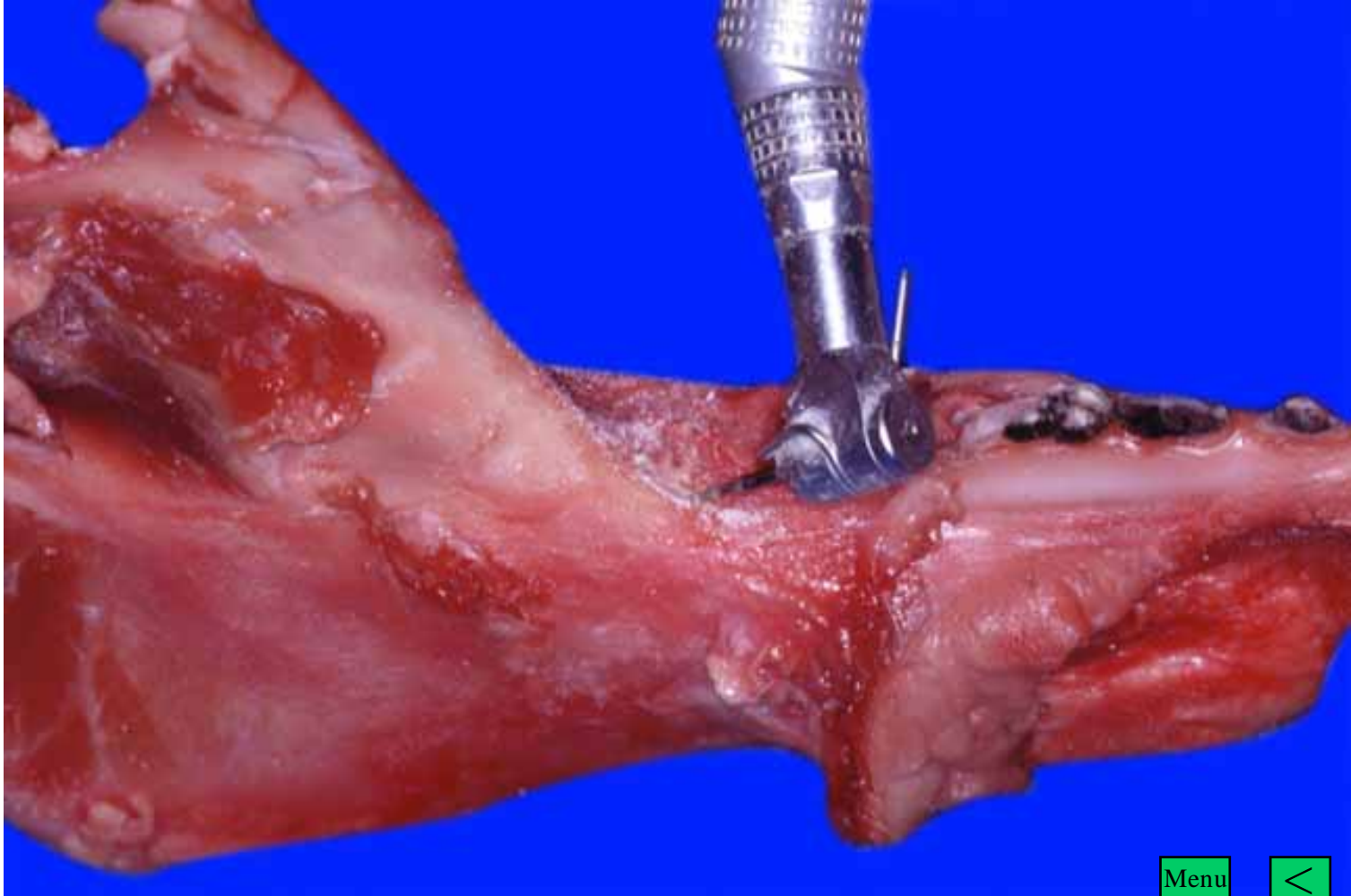

Menu

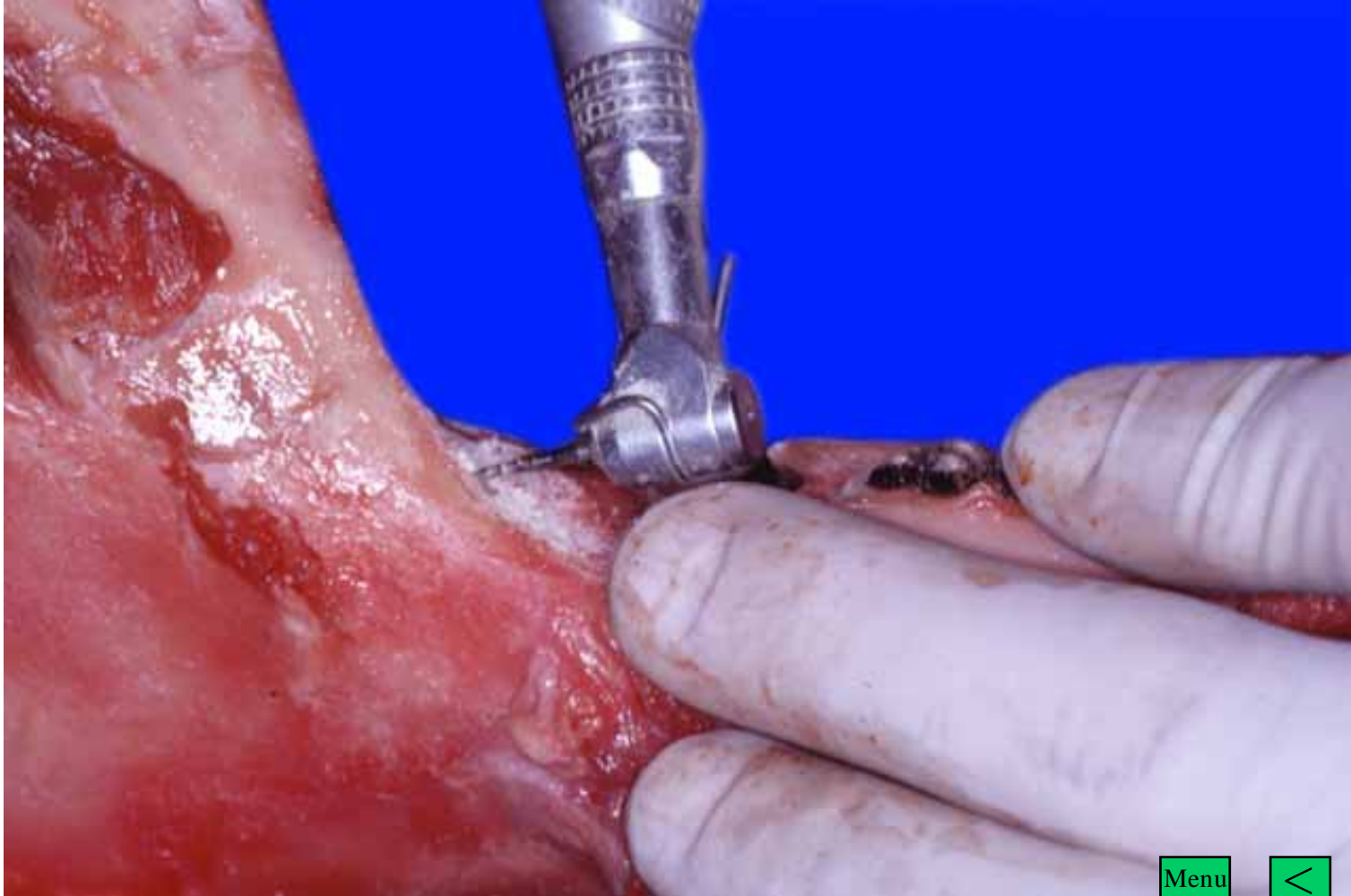

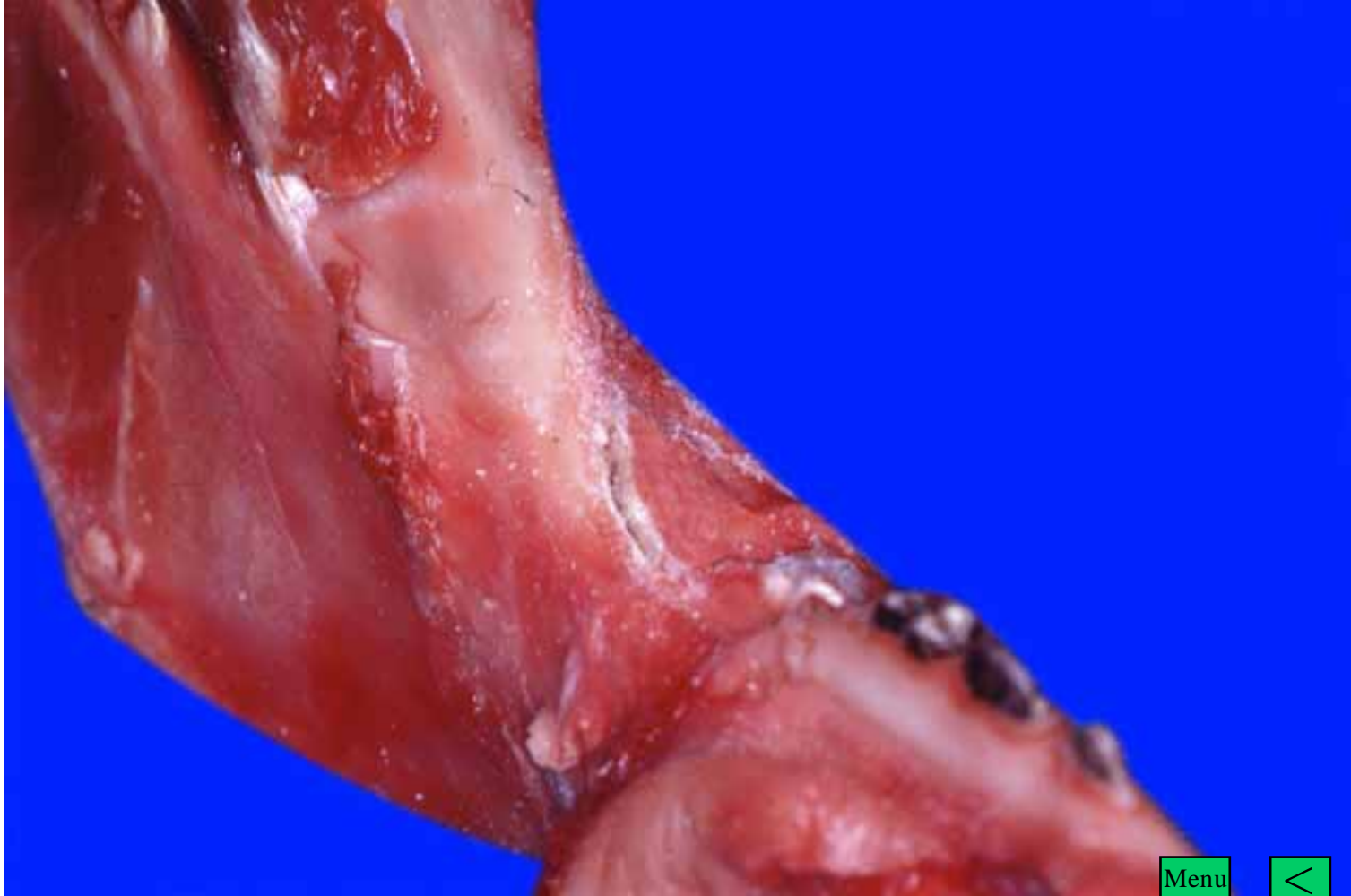

Menu

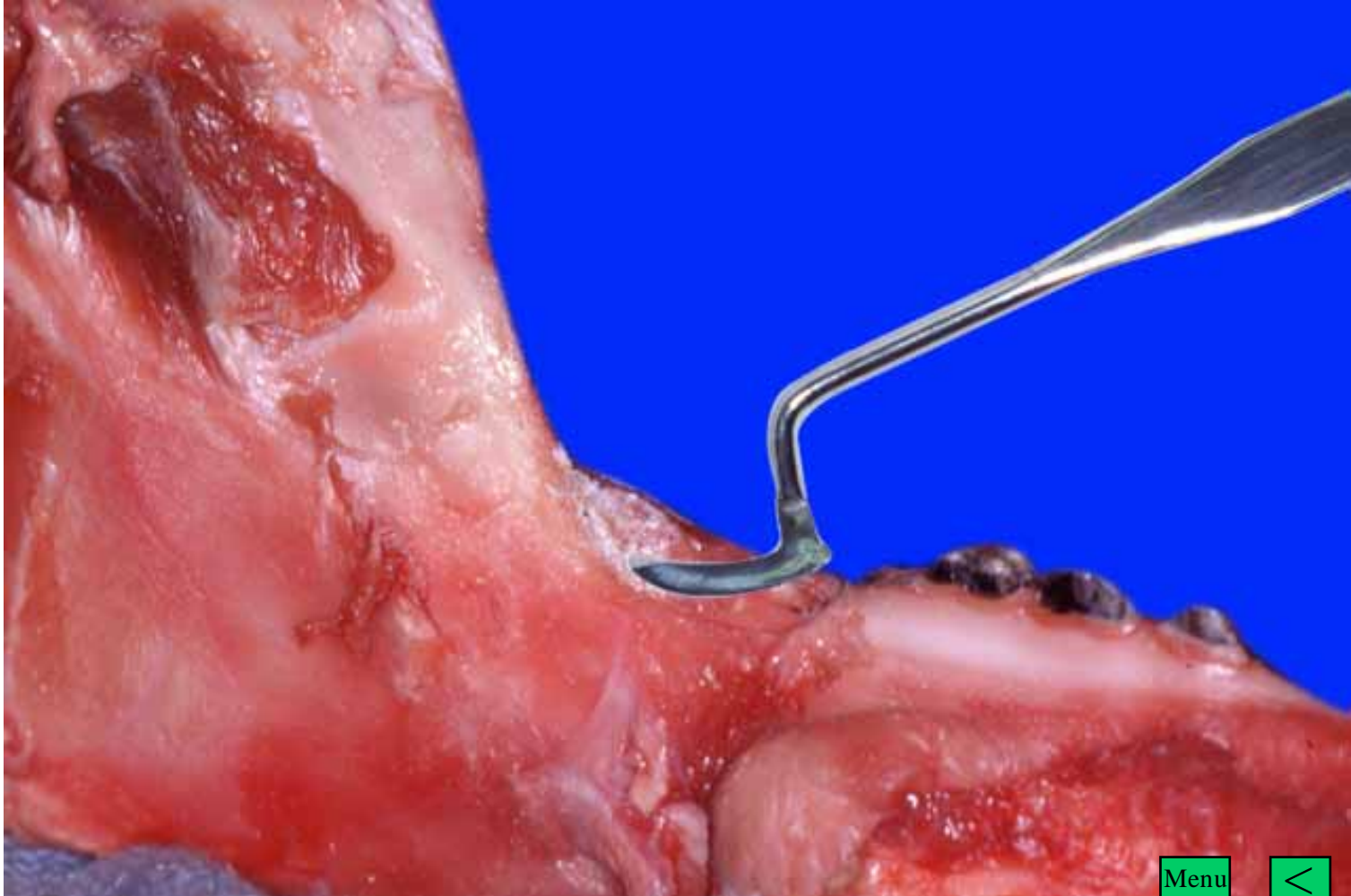

Menu

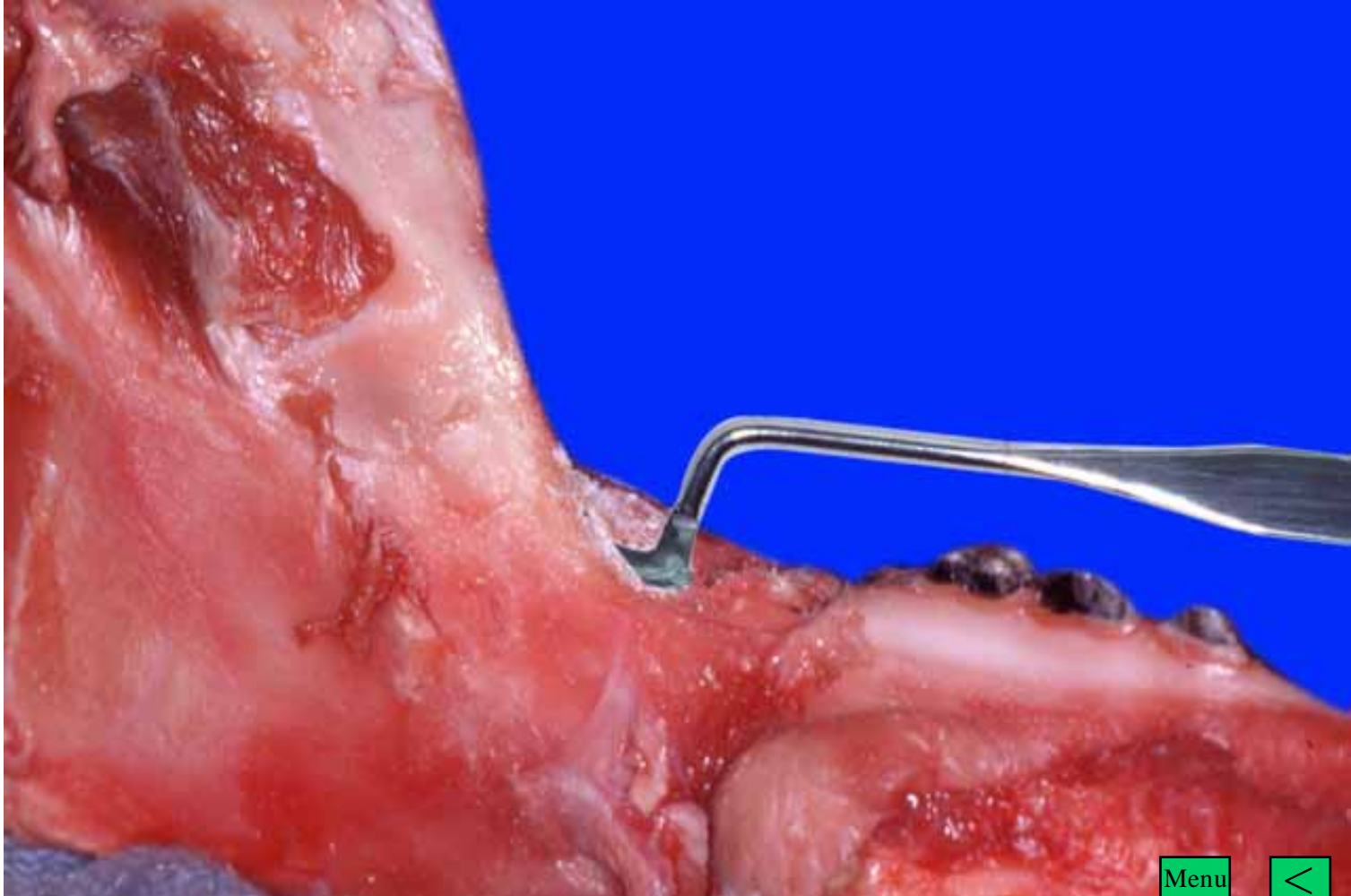

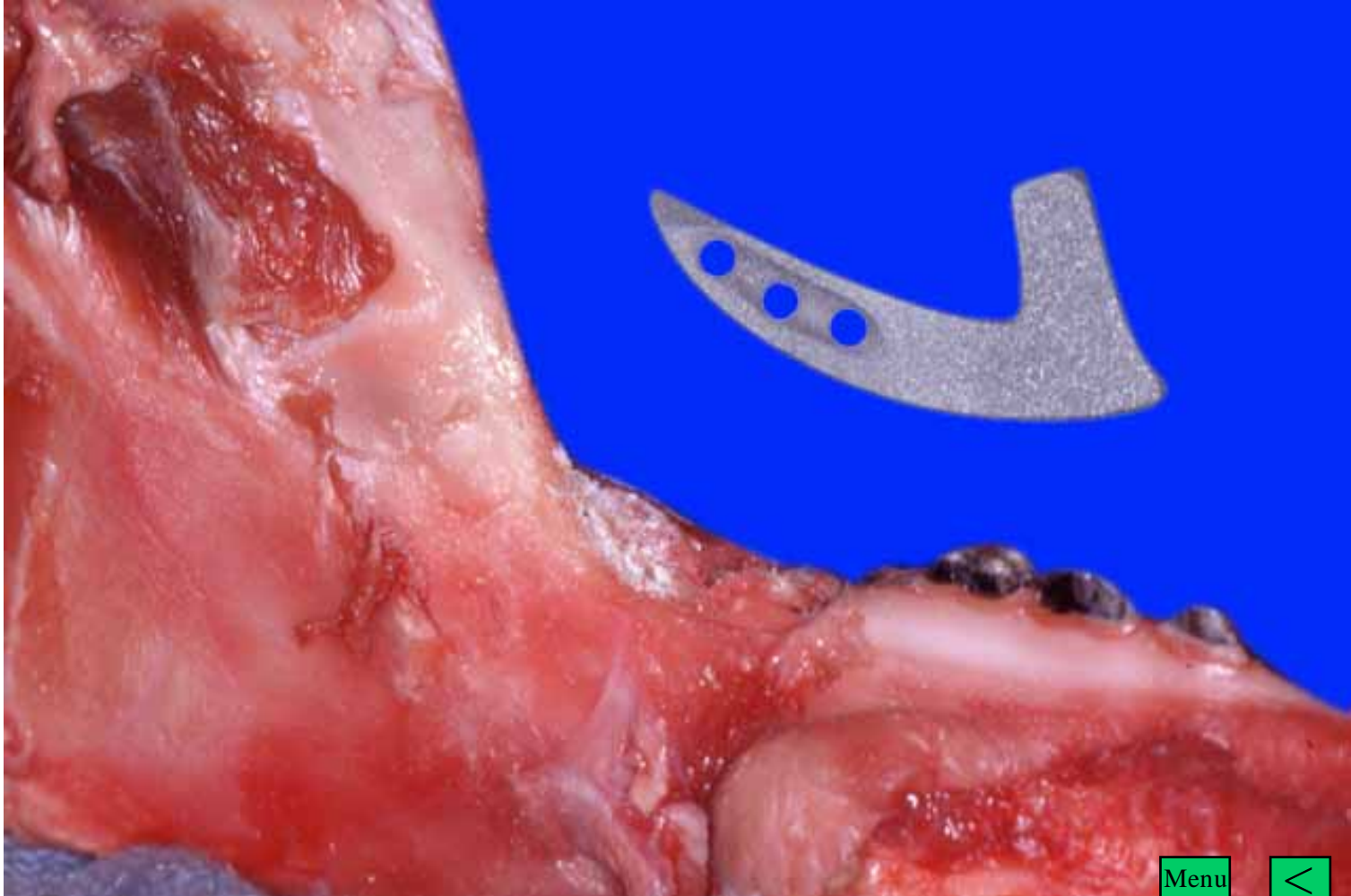

Menu





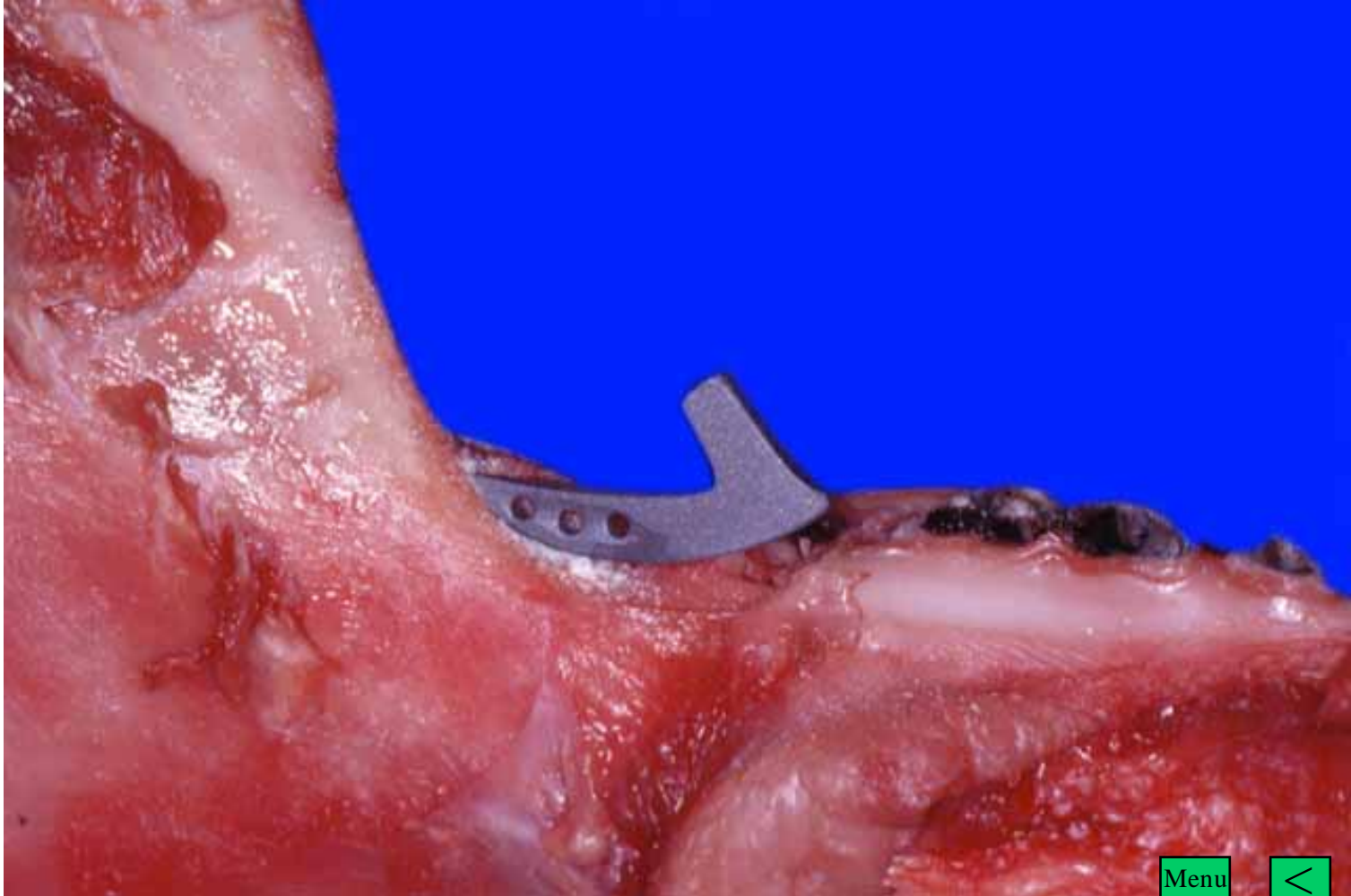

Menu





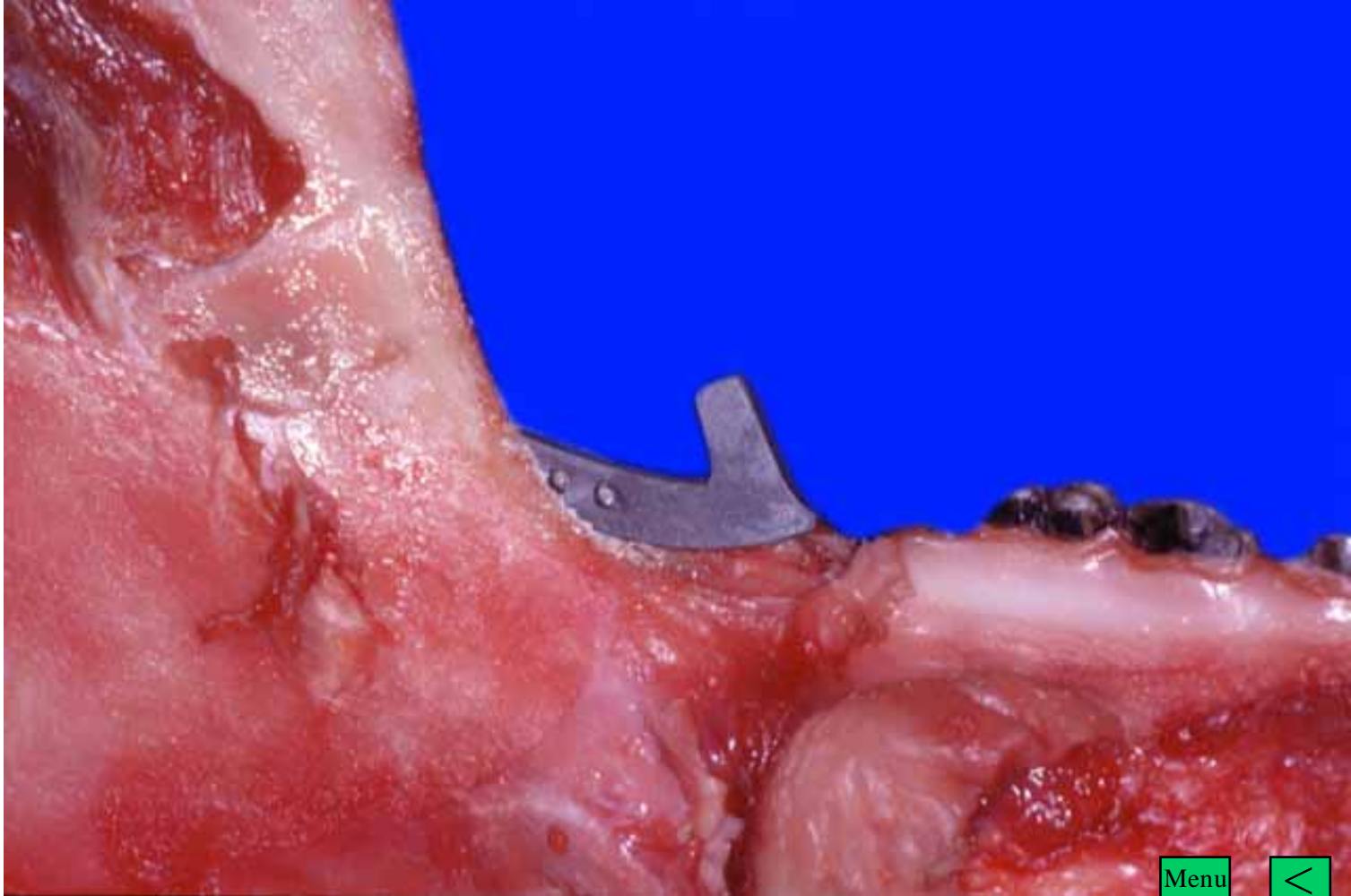

Menu





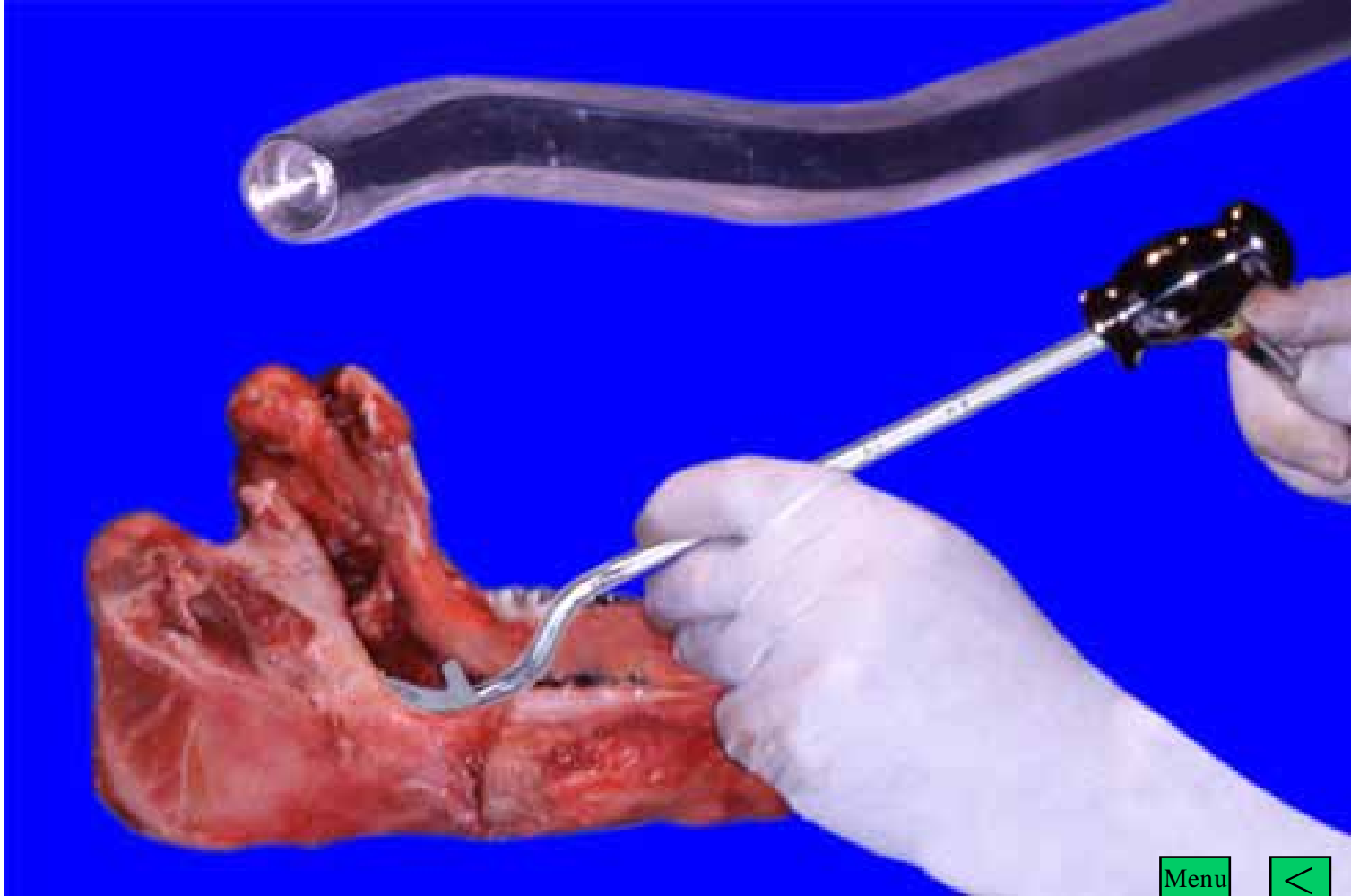

Menu





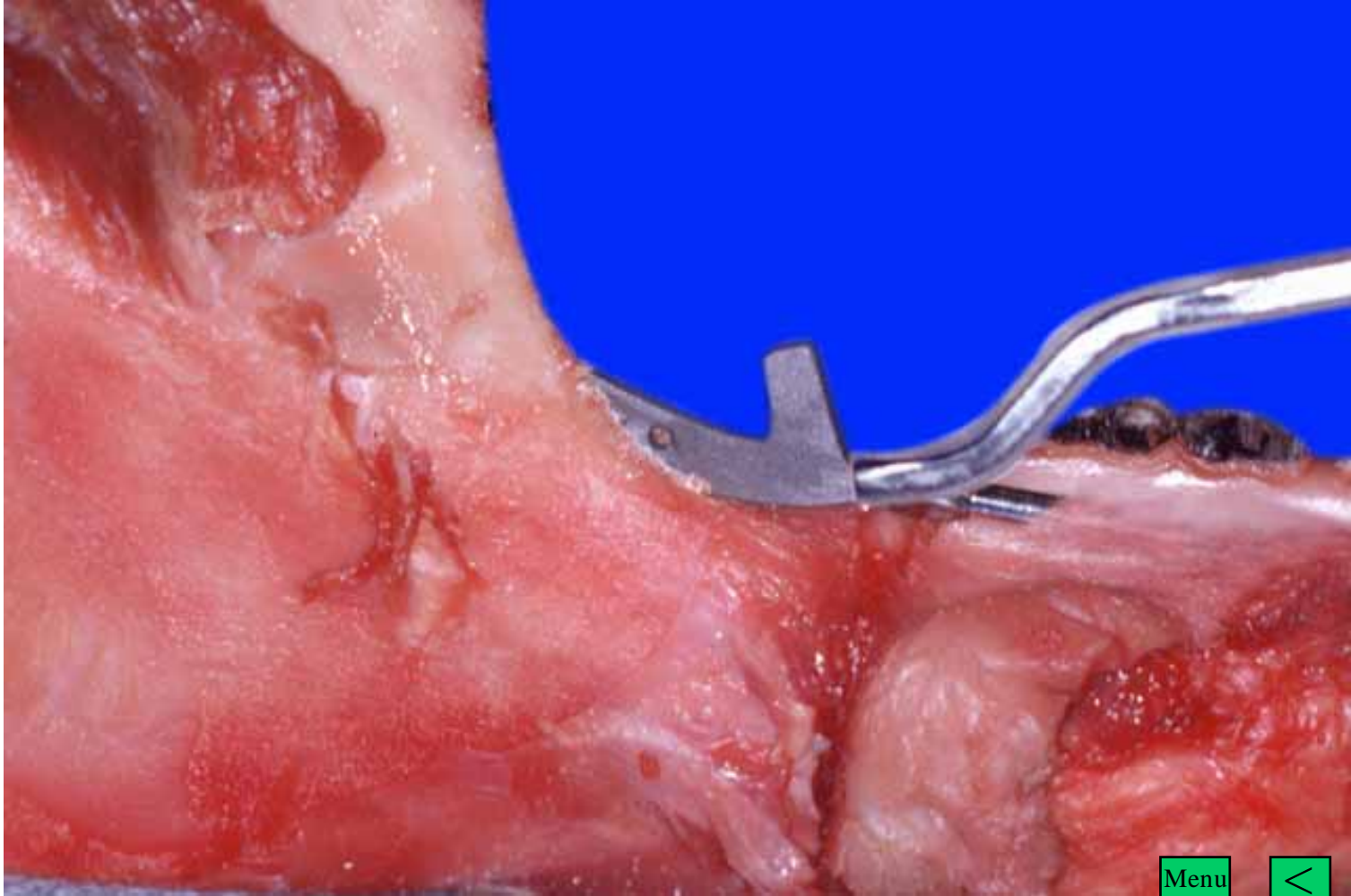

Menu





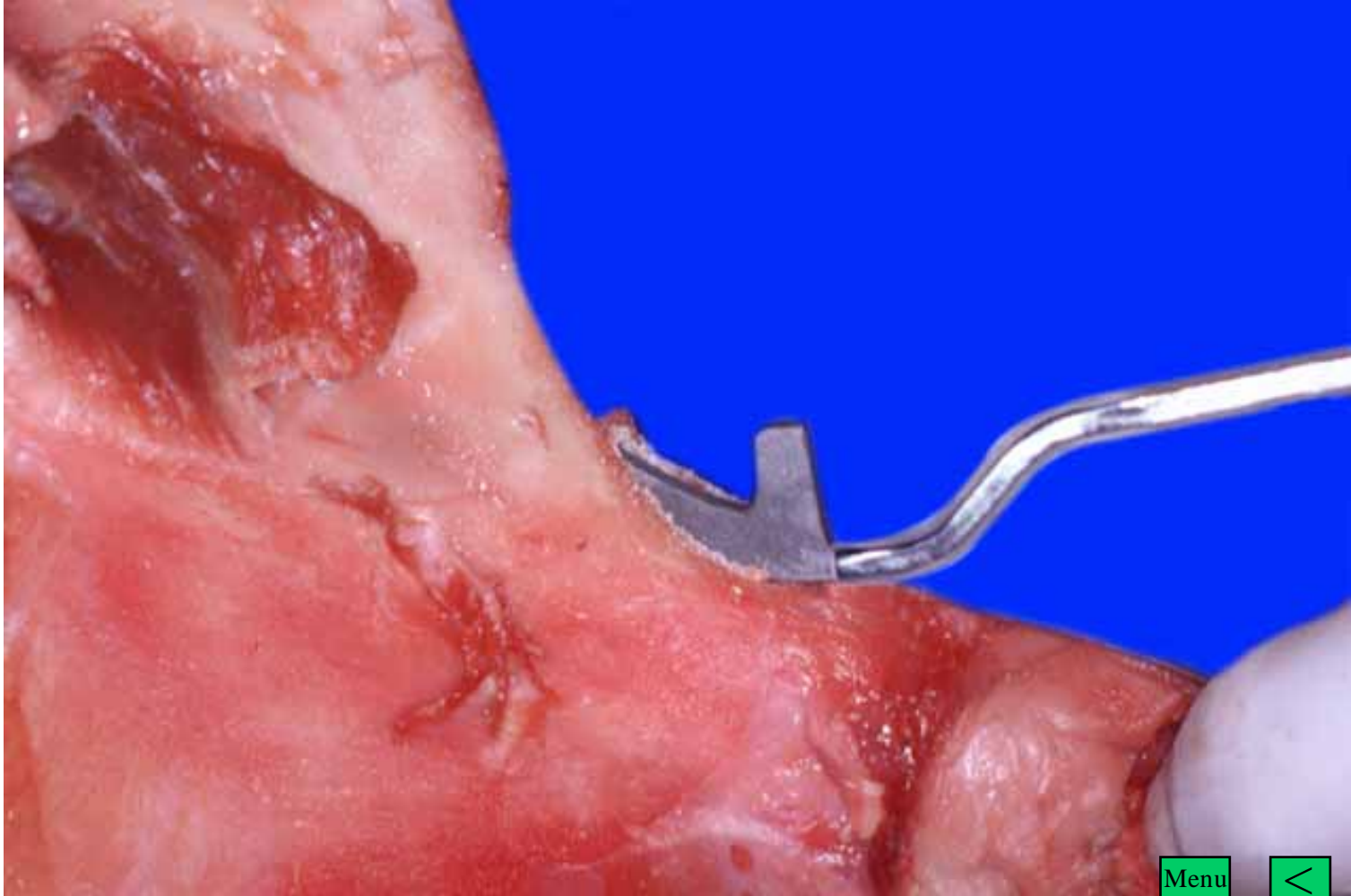

Menu





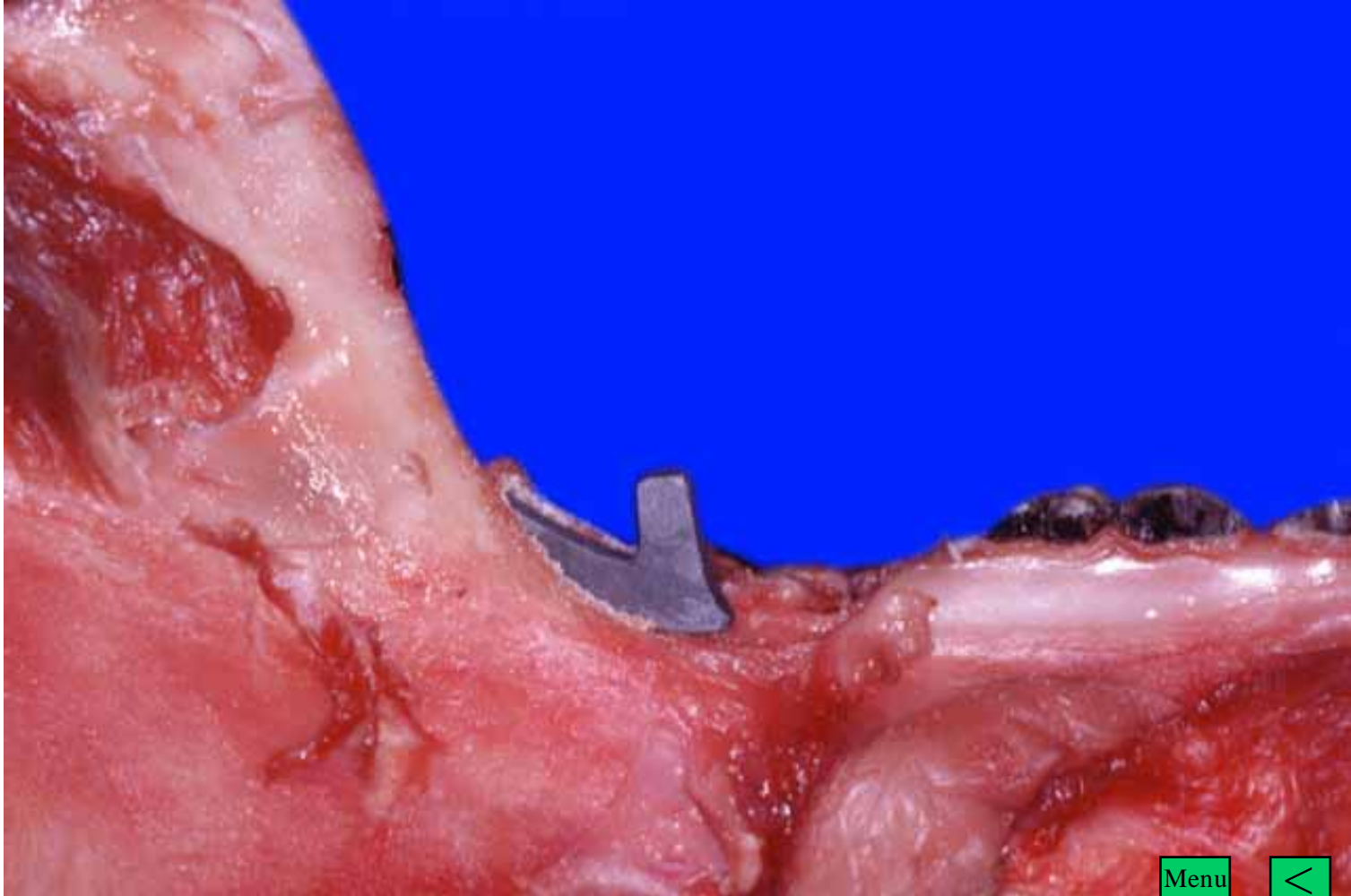

Menu





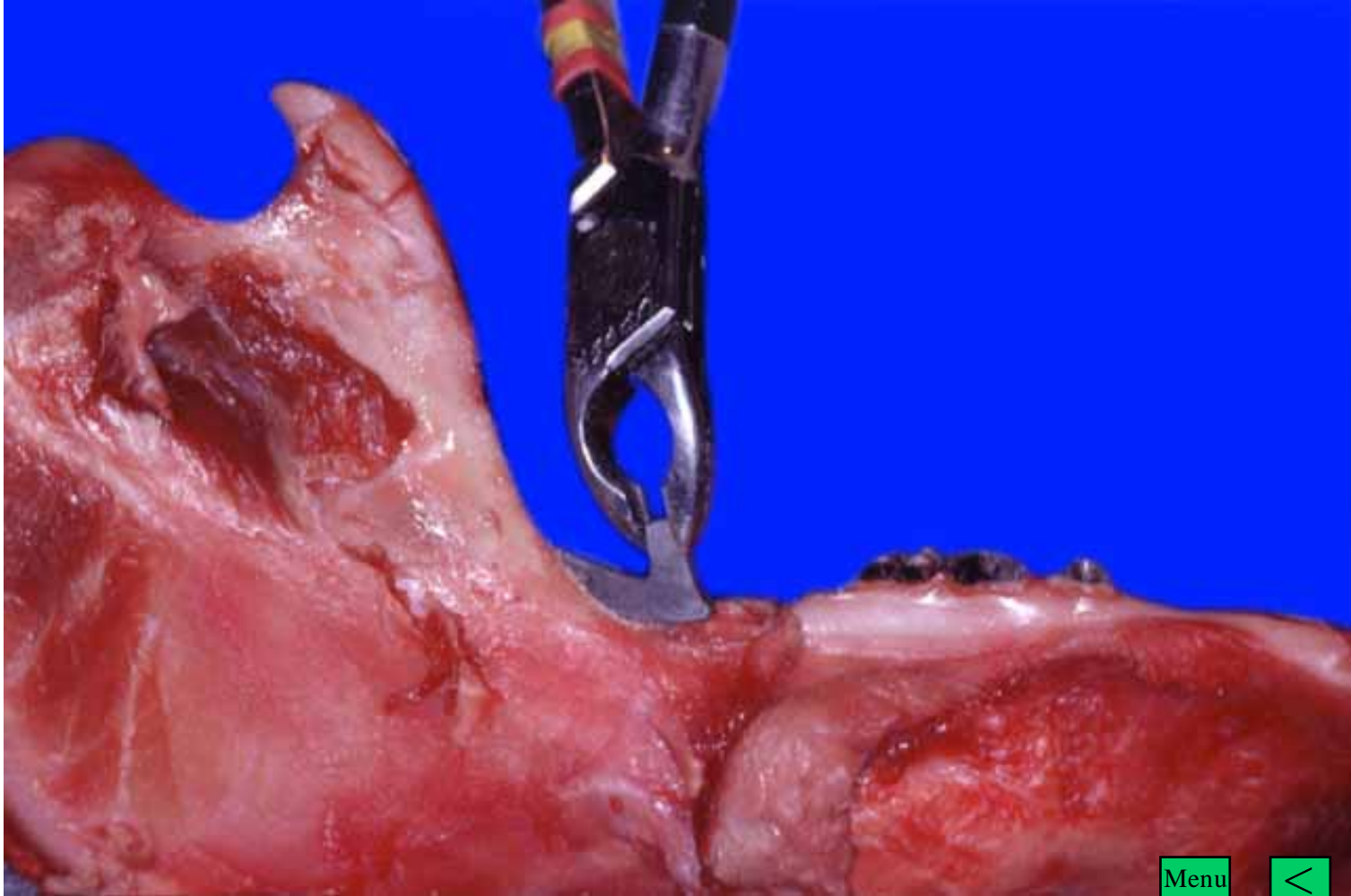

Menu





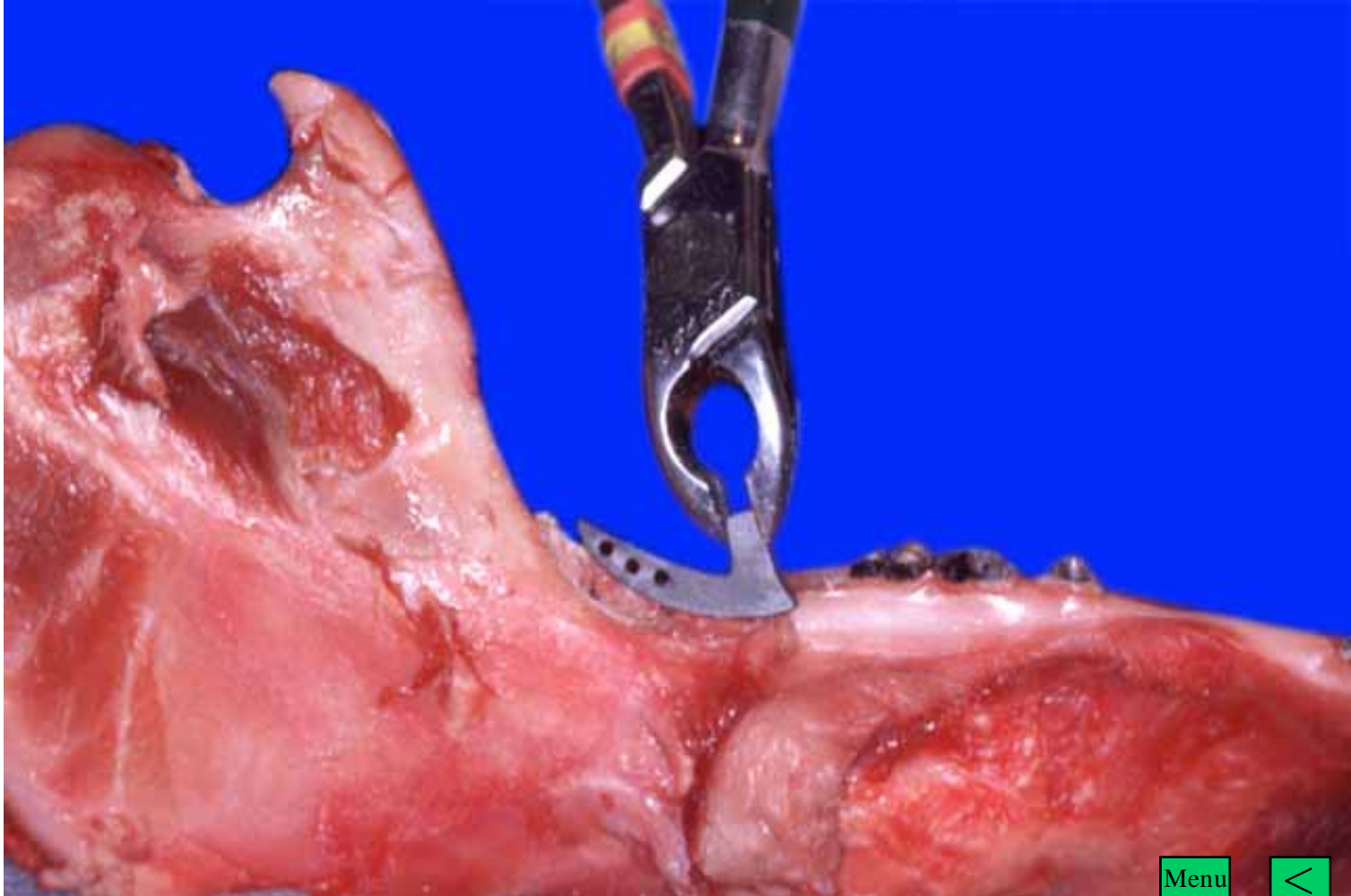

Menu

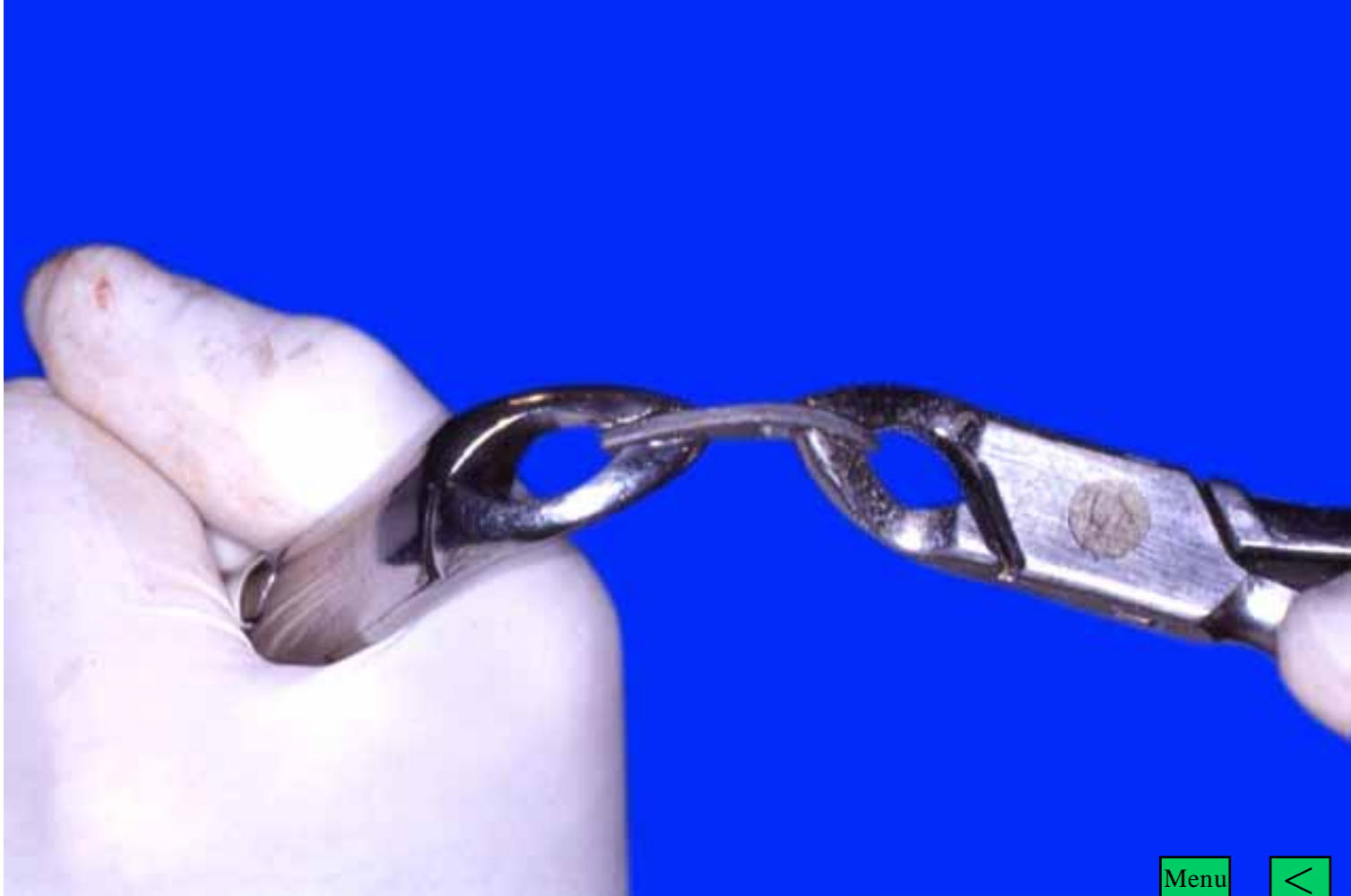

Menu

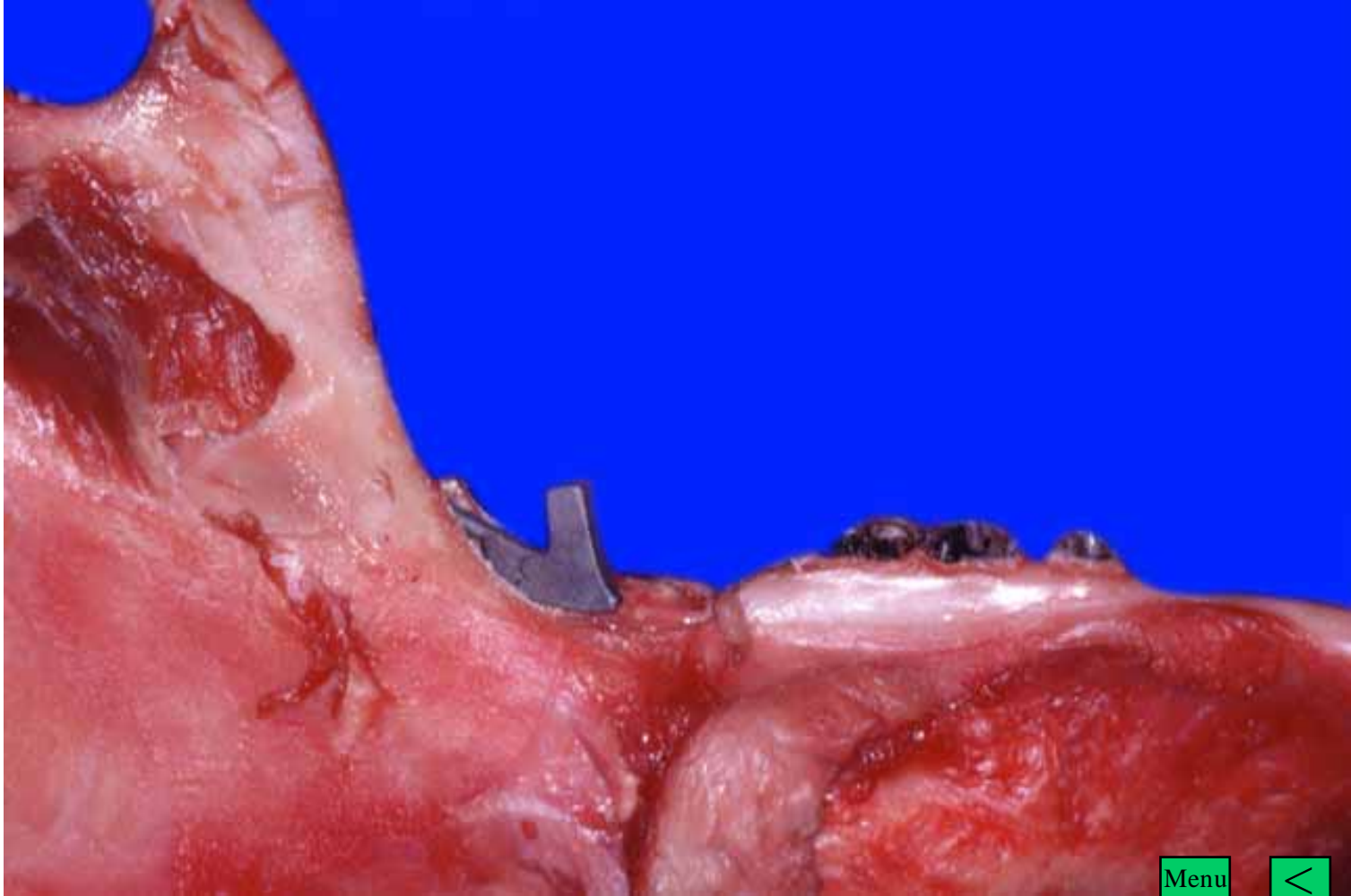

Menu





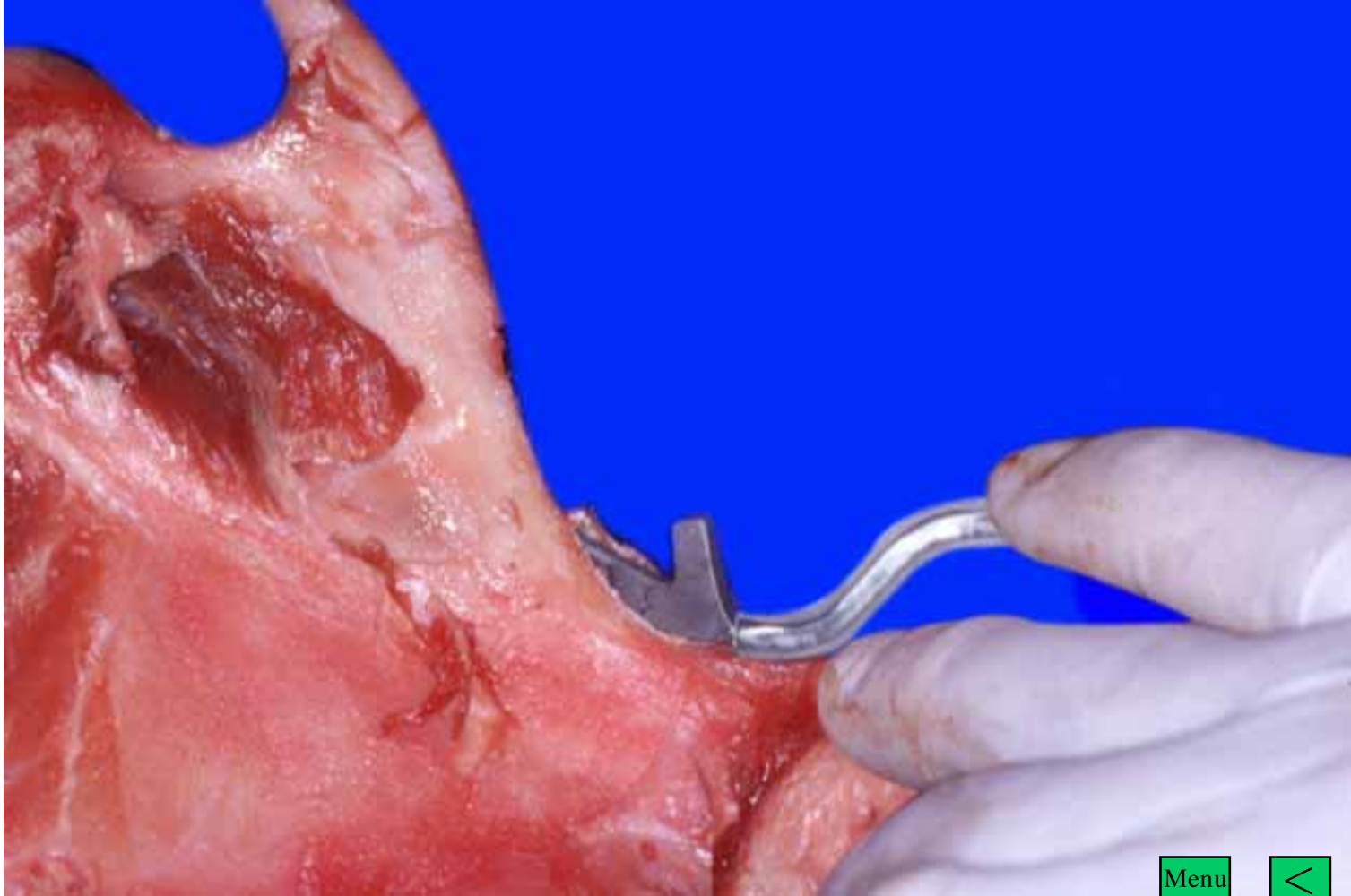

Menu





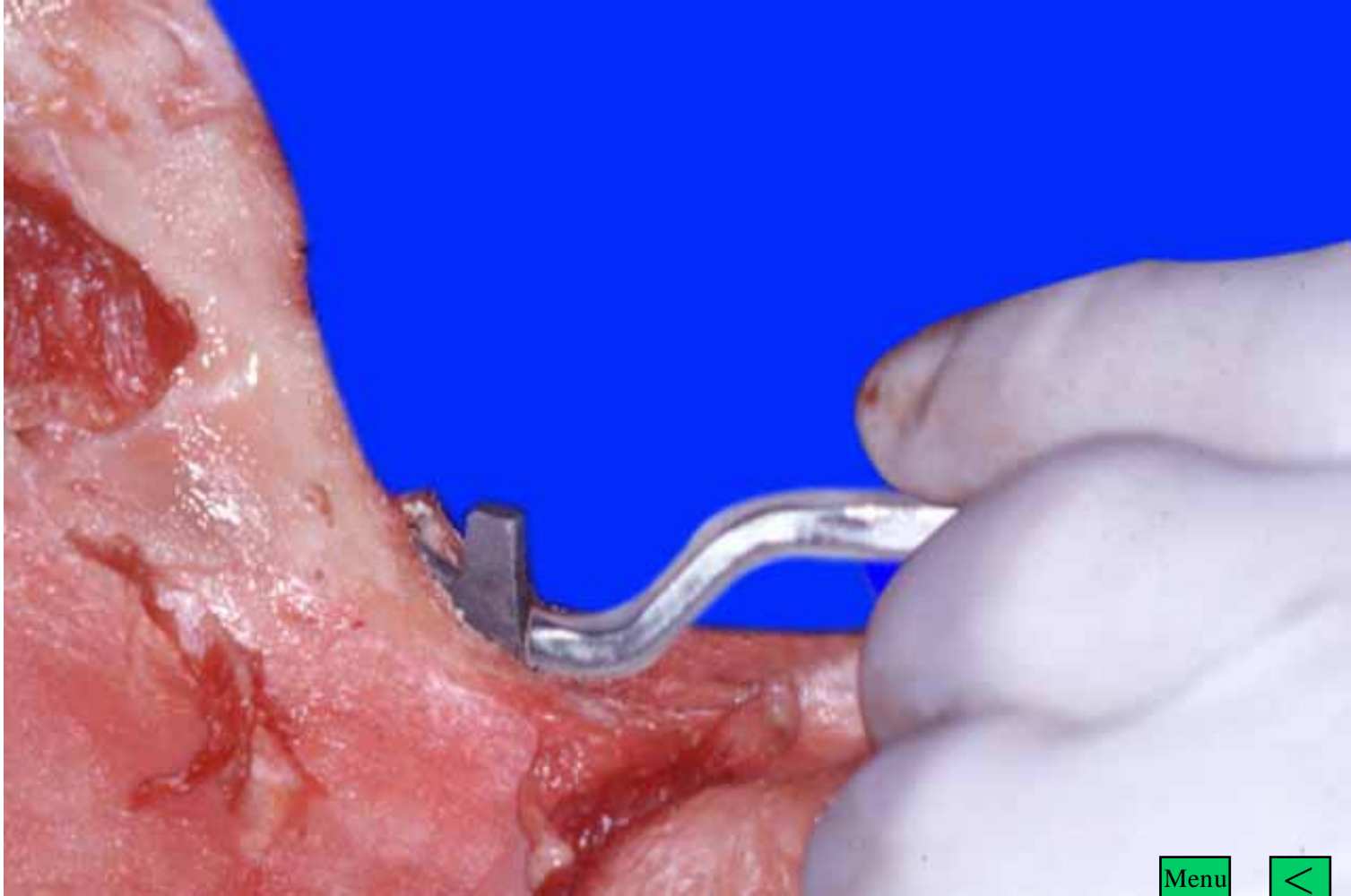

Menu





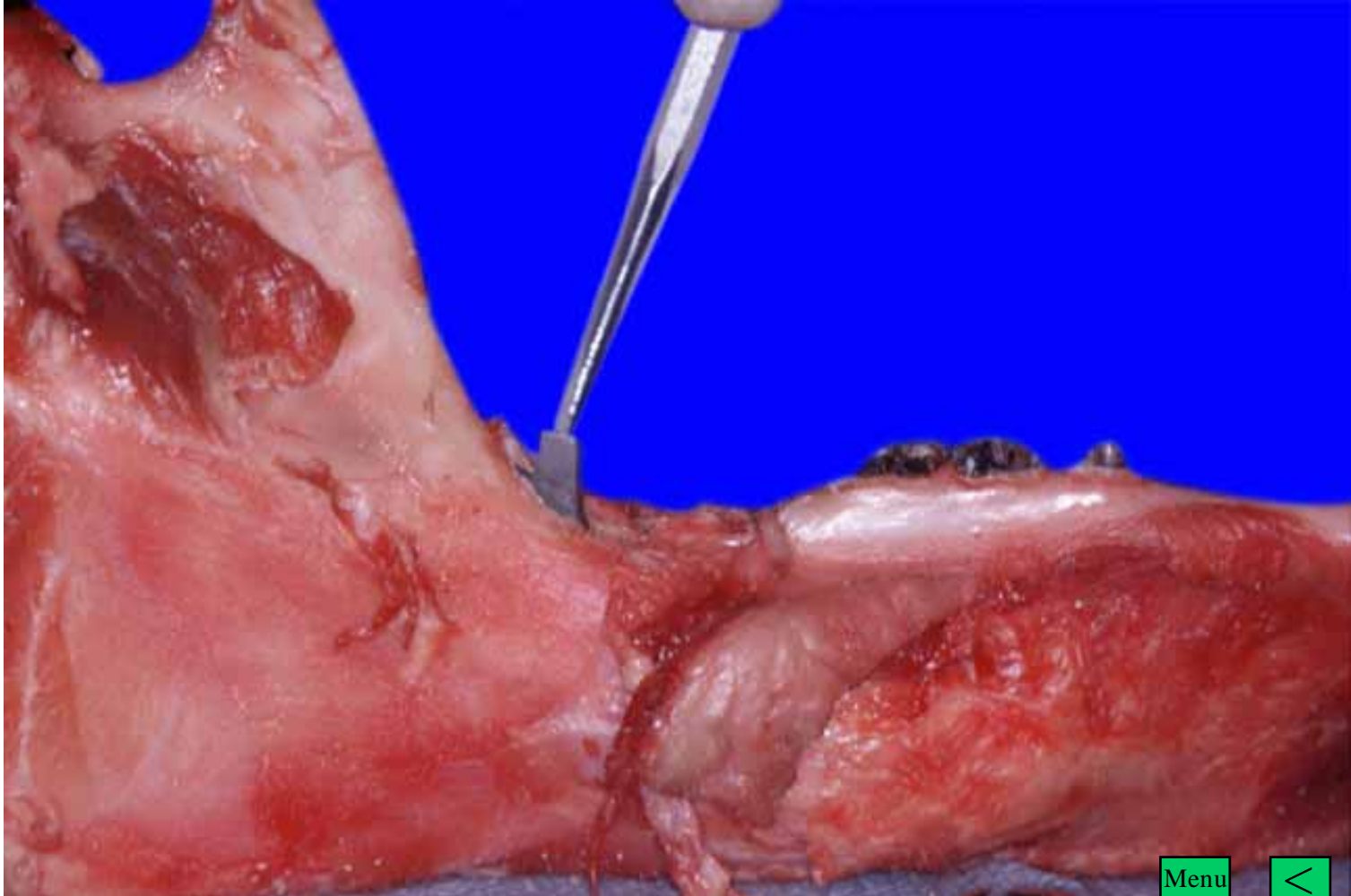

Menu





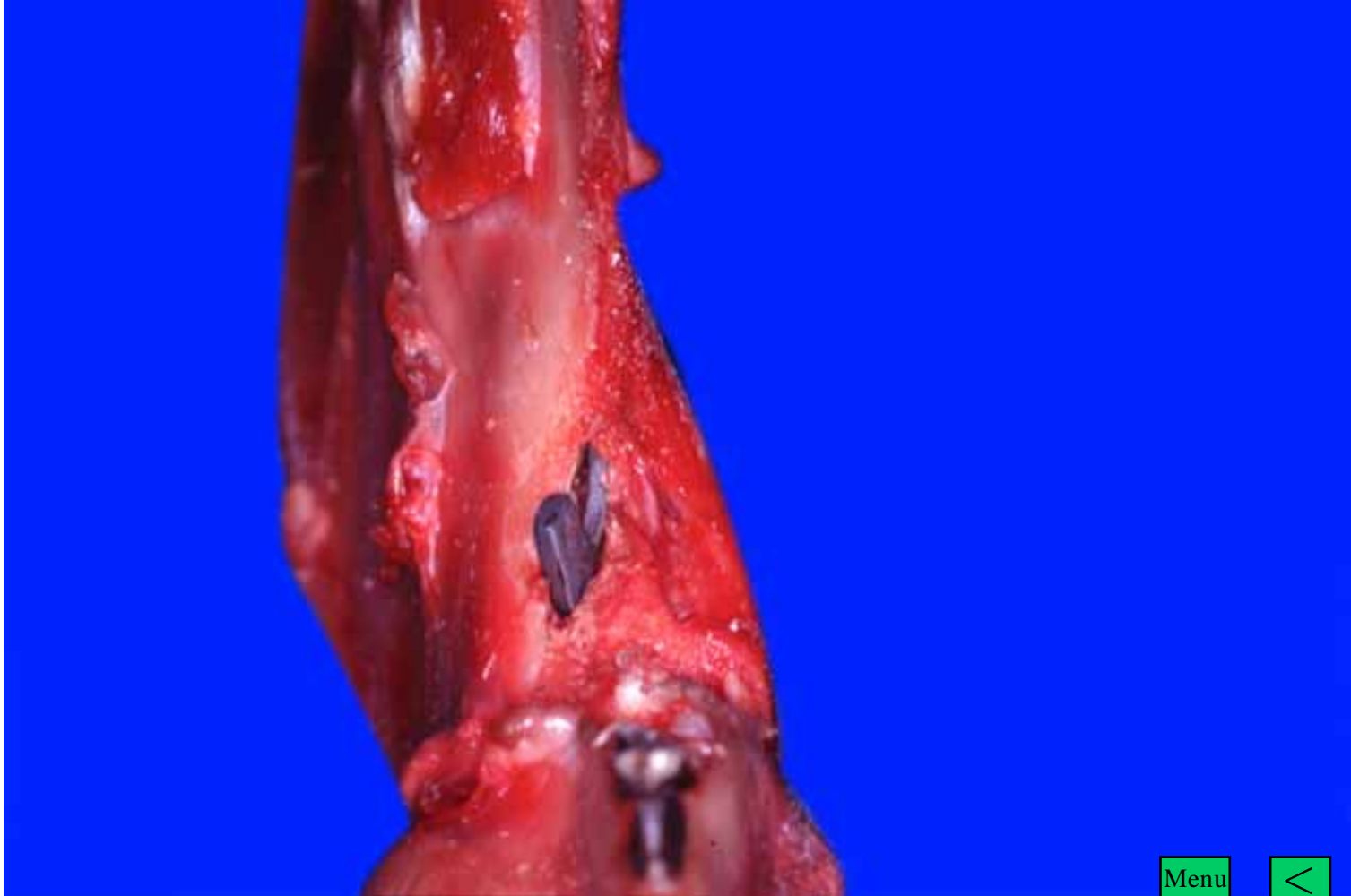

Menu







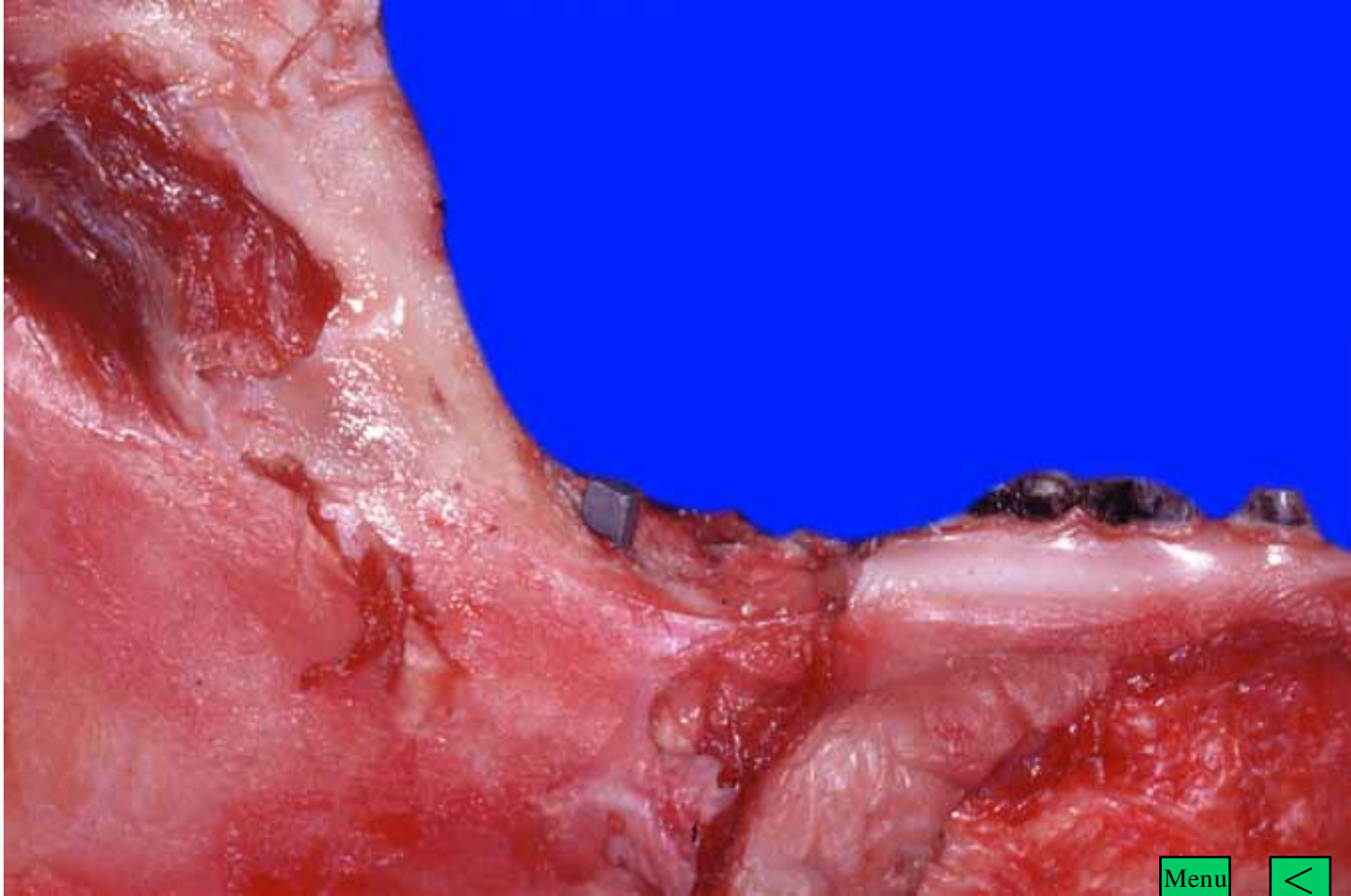

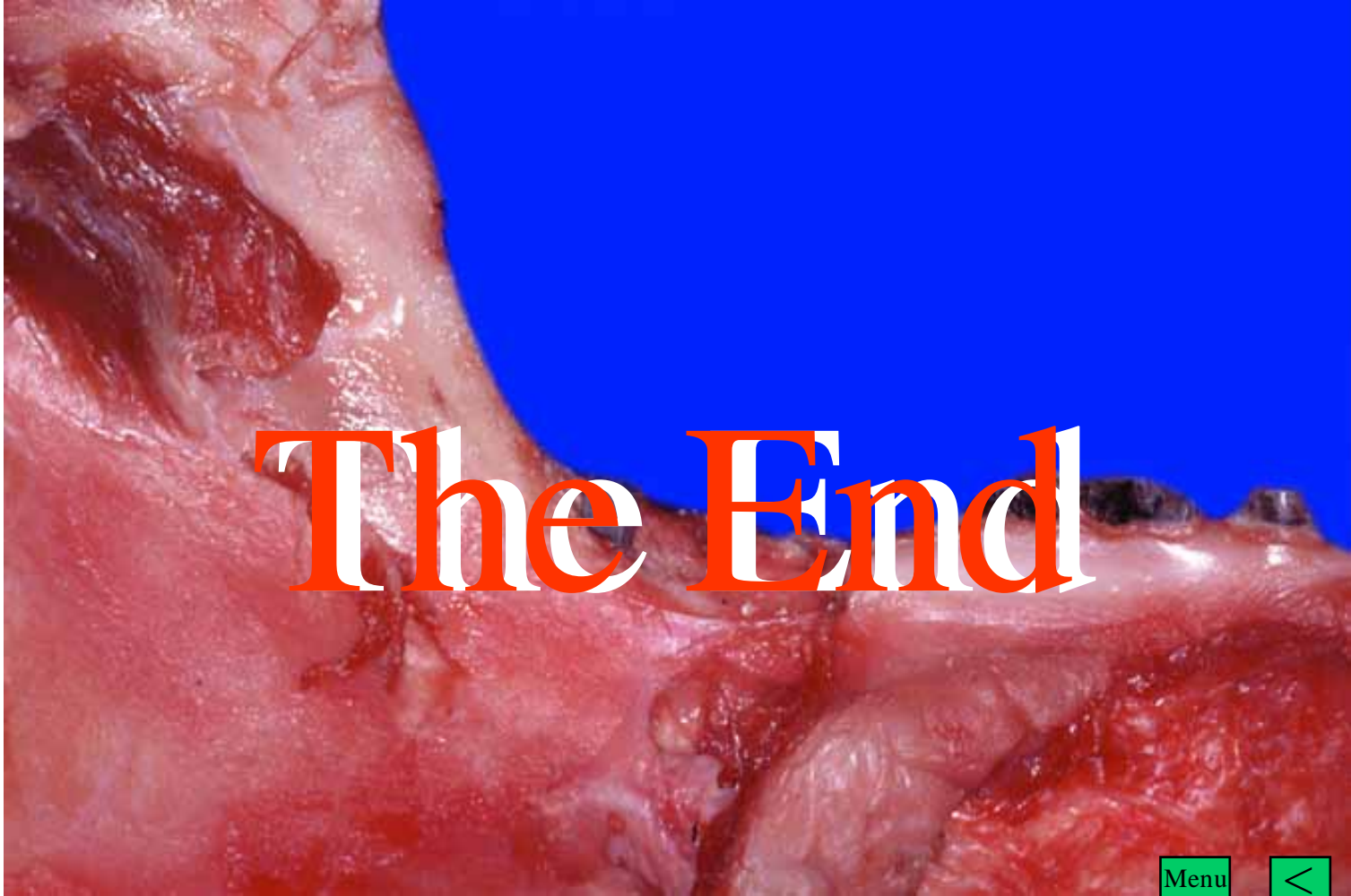

The End

Menu

